

# Aluminium in dermatology – Inside story of an innocuous metal

*Aravind Baskar Murthy, Vijayasankar Palaniappan, Kaliaperumal Karthikeyan*

Department of Dermatology, Venereology and Leprosy, Sri Manakula Vinayagar Medical College and Hospital, Madagadipet, Puducherry, India

## Abstract

Aluminium, the third most abundant element in the earth's crust, was long considered virtually innocuous to humans but has gained importance in the recent past. Aluminium is ubiquitous in the environment, with various sources of exposure like cosmetics, the food industry, occupational industries, the medical field, transport and electronics. Aluminium finds its utility in various aspects of dermatology as an effective haemostatic agent, anti-perspirant and astringent. Aluminium has a pivotal role to play in wound healing, calciphylaxis, photodynamic therapy and vaccine immunotherapy with diagnostic importance in Finn chamber patch testing and confocal microscopy. The metal also finds significance in cosmetic procedures like microdermabrasion and as an Nd:YAG laser component. It is important to explore the allergic properties of aluminium, as in contact dermatitis and vaccine granulomas. The controversial role of aluminium in breast cancer and breast cysts also needs to be evaluated by further studies.

**Keywords:** Allergen, alum, alumina, aluminium

## Introduction

Aluminium is the third most abundant element in the earth's crust, the unique properties of this lightweight metal (symbol: Al; atomic number: 13; weight: 26.98; density: 2.7 g/cm<sup>3</sup>) and its alloys make it a versatile and economical metal with various uses.<sup>1</sup> Despite its ubiquity, aluminium was long considered virtually innocuous to humans but has gained importance in the recent past. This review discusses the role of aluminium in various dermatological conditions and its use in diagnostic and therapeutic modalities.

### (I) Therapeutic applications of aluminium

#### 1) Anti-perspirant

Aluminium salts are effective antiperspirants used in the treatment of axillary and palmoplantar hyperhidrosis of all grades of severity. This aluminium-containing agent can be either prescription based or available over the counter

(OTC) whose differences are elucidated in Table 1. The mechanism of action of aluminium chloride hexahydrate (ACH) as an anti-perspirant is elucidated in Figure 1.<sup>2</sup> ACH is the most frequently used agent, starting at a lower concentration (10%) for palmar and axillary hyperhidrosis and at a higher concentration (20%) for plantar hyperhidrosis [Figure 2].<sup>3</sup> A prolonged administration of this agent is often needed to prevent recanalisation of injured eccrine duct epithelium, thereby providing a sustained hypohidrotic effect.<sup>4-6</sup> A randomised half-side trial for assessing the efficacy of aluminium chloride for plantar hyperhidrosis found that clinical score decreased by 38.9% at two weeks from baseline with an additional 7.9% reduction at 6 weeks.<sup>7</sup> According to a systematic review, the efficacy of aluminium chloride in axillary hyperhidrosis showed striking difference in Hyperhidrosis Disease Severity Scale (HDSS) response rates in two trials (33% and 72%).<sup>8</sup>

**How to cite this article:** Murthy AB, Palaniappan V, Karthikeyan K. Aluminium in dermatology – Inside story of an innocuous metal. *Indian J Dermatol Venereol Leprol.* 2024;90:755-62. doi: 10.25259/IJDVL\_188\_2023

**Corresponding author:** Dr. Vijayasankar Palaniappan, Department of Dermatology, Venereology and Leprosy, Sri Manakula Vinayagar Medical College and Hospital, Madagadipet, Puducherry, India. vijayasankarpalaniappan@gmail.com

**Received:** February, 2023 **Accepted:** July, 2023 **EPub Ahead of Print:** February, 2024 **Published:** October, 2024

**DOI:** 10.25259/IJDVL\_188\_2023 **PMID:** 38595024

This is an open-access article distributed under the terms of the Creative Commons Attribution-Non Commercial-Share Alike 4.0 License, which allows others to remix, transform, and build upon the work non-commercially, as long as the author is credited and the new creations are licensed under the identical terms.

**Table 1: Difference between over-the-counter (OTC) and prescription-based antiperspirants**

S.No	Features	OTC antiperspirant	Prescription based antiperspirant
1	Composition	Aluminium zirconium trichlorohydrate glycine complexes aluminium chloride hexahydrate (lower concentration upto 12.5%)	20% aluminium chloride in ethyl alcohol, 12% aluminium chloride in carbonate water, 6.25% aluminium tetrachloride
2	Irritation	Less irritation due to 80% less production of hydrochloric acid (HCl)	More irritation
3	Plug formation	Superficial plug formation in eccrine ducts	Deeper plug formation
4	Frequency of application	Daily application is needed	Every 1–2 days
5	Absorption in hairy regions	Unaffected	Decreased as the highly charged particles bind to anionic groups on hair surface



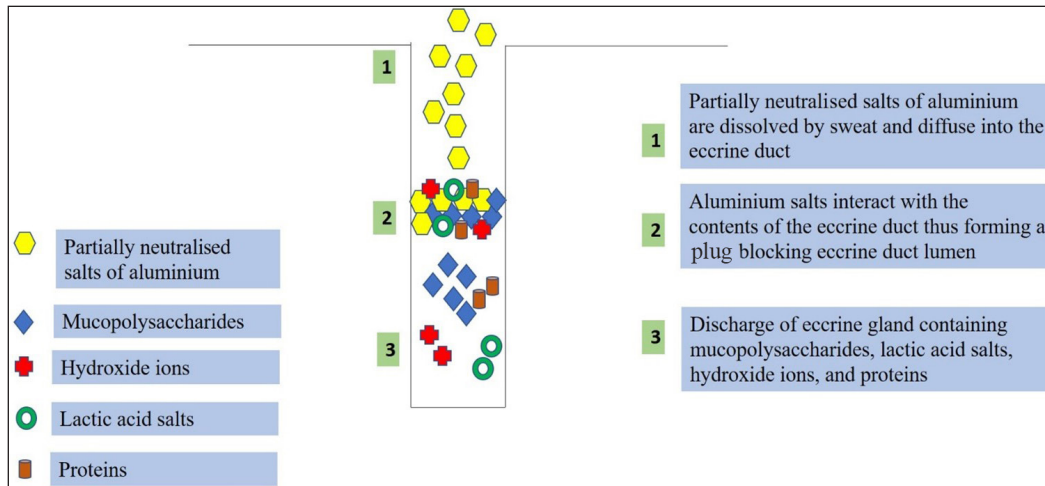

**Figure 1:** Mechanism of antiperspirant action of aluminium-based compounds.

Aluminium chloride ( $AlCl_3$ ) can also be added to iontophoresis to amplify the anhidrotic effect due to better penetration of aluminium salts into sweat glands.<sup>9</sup> The addition of 2% salicylic acid gel to 15% ACH has better efficacy and tolerability due to the keratolytic, antiperspirant and astringent properties of salicylic acid.<sup>10</sup>

Apart from hyperhidrosis, ACH can also be used for bromhidrosis, transient aquagenic keratoderma, trichomycosis axillaris, epidermolysis bullosa simplex, gustatory hyperhidrosis and local hyperhidrosis associated with eccrine naevi.<sup>11</sup> The adverse effects of using aluminium-based antiperspirants include pain, pruritus, hyperpigmentation, irritation, fissuring, scaling and pustules. Factors like high chloride content, low pH and anhydrous alcohol vehicles contribute significantly to the irritant effects of aluminium.<sup>12</sup> In mouse models, the use of  $AlCl_3$  as an antiperspirant has resulted in axillary granular parakeratosis. It was proposed to be due to aluminium-induced apoptosis resulting in keratinisation arrest at the granular layer of the epidermis.<sup>13</sup>

**2) Topical haemostatic agent**

Aluminium chloride ( $AlCl_3$ ) (20–40%) in isopropyl alcohol, ether or glycerol works as an effective chemical haemostatic agent, especially in minor dermatological procedures



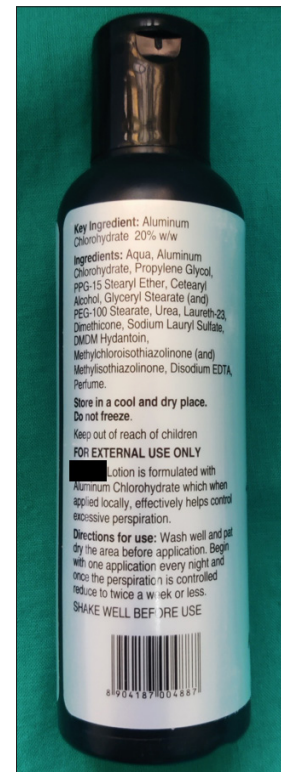

**Figure 2:** Prescription-based antiperspirant (20% aluminium chlorohydrate).

including skin biopsy. Low cost, easy utility and storage at room temperature attract its usage as a haemostatic agent.<sup>14,15</sup> The application of  $\text{AlCl}_3$  with a cotton-tipped applicator in a twisting motion perpendicular to the skin surface helps establish sufficient haemostasis.<sup>14</sup> The advantages of  $\text{AlCl}_3$  over Monsel solution and electrocautery for haemostasis include less pigmentation and less tissue charring, respectively. The mineral zeolite (microporous crystalline aluminosilicate) and clay minerals such as kaolin and smectite (a combination of octahedral aluminate sheets and tetrahedral silicate in a ratio of 1:1 and 2:1, respectively) have also been used as haemostatic agents.<sup>16–19</sup> The mechanisms of action of aluminium chloride, zeolite and clay minerals as topical haemostatic agents are depicted in Table 2.<sup>19,20</sup>

### 3) As an astringent

Aluminium acetate (Burow's solution) is prepared by combining aluminium sulphate, acetic acid, tartaric acid and calcium carbonate. It is an effective astringent and antiseptic used for exudative lesions like eczemas, pompholyx and tinea pedis, especially if vesiculation or maceration is present and for chronic exudative ear infections.<sup>21</sup> Aluminium, with a high degree of protein-precipitating properties, alters the ability of proteins to swell and hold water, and draws water out of the cell, leading to the drying up of exudative lesions.<sup>22,23</sup>  $\text{AlCl}_3$ , due to its astringent action, has proved efficacious even in post-surgical hypergranulation tissue by its ability to contract and retract the tissues.<sup>24</sup>

### 4) Bentonite in contact dermatitis and eczema

Bentonite (colloidal hydrated aluminium silicate) is an insoluble, odourless, white, yellow, pink or grey powder forming a homogenous, viscous gel or colloidal suspension mixed with 10 parts of water. It is incompatible with mineral acids and salts, thus displaying thixotropy.<sup>25</sup> It is reported to

be effective in hand eczema and diaper dermatitis by causing reduced percutaneous allergen absorption and skin barrier function improvement.<sup>26,27</sup>

### 5) Wound healing

Anodic aluminium oxide (AAO) is found to enhance wound healing by acting as a membrane for the firm attachment of cells aiding in the migration and proliferation of epithelial cells.<sup>28</sup>

### 6) As sanitizer for controlling transmission of COVID-19 (SARS-CoV-2)

Bentonite clays carrying a net negative charge and positive charge on edges with high cation exchange capacity act as an excellent adsorbent for SARS-CoV-2 preventing COVID-19 transmission.<sup>29</sup>

### 7) Role of aluminium in calciphylaxis and treatment of calcinosis cutis

A close relationship is observed between calcium phosphorus products in plasma and the tendency for ectopic calcification. Administration of aluminium hydroxide (2.8 g/100 mL- 15 to 20 mL four times a day) leads to the formation of insoluble aluminium phosphate, decreasing intestinal absorption of phosphorus and thereby reducing the calcium phosphorus product in plasma.<sup>30,31</sup> Aluminium hydroxide (1.8–2.4 g/day) has been used to treat idiopathic calcinosis cutis, calcinosis universalis, calcinosis associated with juvenile dermatomyositis, systemic sclerosis and systemic lupus erythematosus.<sup>32</sup> There are no accepted standard treatment protocols or algorithms for the use of aluminium hydroxide in calcinosis cutis, since the recommendations are based on individual case reports with a low quality of evidence.<sup>32</sup>

Weenig *et al.*, in a retrospective study, noted a fourfold increase in the risk of developing calcific uremic arteriopathy (CUA) with elevated serum aluminium levels (>25 ng/mL).<sup>33</sup> A case-control study conducted at the Mayo Clinic identified serum aluminium concentration as a significant factor for calciphylaxis in patients with end-stage renal disease.<sup>34</sup> The speculative causes of aluminium overload in calciphylaxis could be attributed to poor urinary excretion of aluminium, low serum transferrin levels resulting in competition for transferrin binding sites between iron and aluminium, and mobilisation of aluminium from bone stores due to high bone turnover in secondary hyperparathyroidism.<sup>35–37</sup>

### 8) Role in photodynamic therapy for cutaneous malignancies

Aluminium-chloride-phthalocyanine ( $\text{AlClPc}$ ), a second-generation photosensitising agent, is used for photodynamic therapy with the advantages of high photodynamic efficiency and low cutaneous photosensitivity.<sup>38,39</sup> Aluminium (III) phthalocyanine chloride tetra sulphonate ( $\text{AlPcS}_4\text{Cl}$ ) is another aluminium-based photosensitizer used.<sup>40</sup>

**Table 2: Mechanisms of action of aluminium based compounds as topical haemostatic agents**



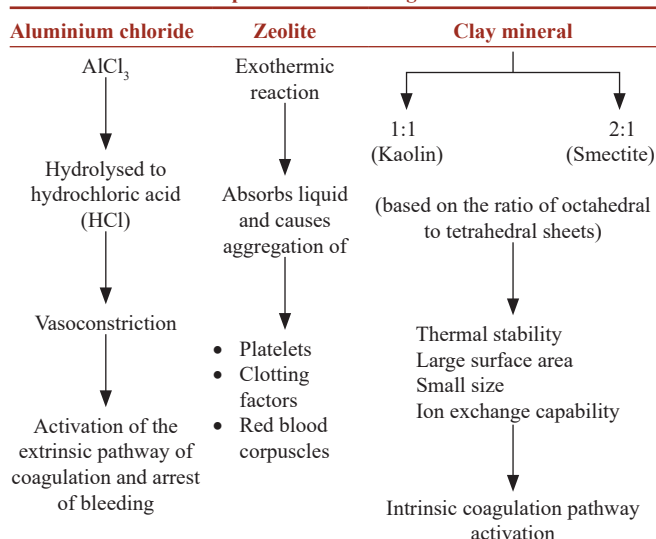

$\text{AlCl}_3$ : Aluminium chloride



### 9) Aluminium adsorbed allergen preparation for honey bee venom allergy

Venom immunotherapy (VIT), a type of allergen-specific immunotherapy or systemic allergen immunotherapy is a highly effective treatment for protecting honey bee venom (HBV) allergic patients from anaphylaxis. In this, aluminium hydroxide (75%) as an adjuvant is mixed with the honey bee venom extract, and the mixture is administered subcutaneously, which protects patients from developing systemic allergic symptoms if re-stung.<sup>41</sup> The injections are given in gradually increasing quantities of the allergen until immunological tolerance is achieved.<sup>42</sup> Comparative trials show that aluminium hydroxide adsorbed extracts are better tolerated than non-purified extracts, particularly in severe reactions.<sup>43</sup>

### 10) Nd YAG and Er Yag laser

Crystals of aluminium garnet and yttrium are doped with neodymium to produce Nd: YAG laser that is used for pigment removal and vascular lesions like telangiectasia, spider veins and hemangioma. Aluminium is a desirable laser host material due to its stability, hardness and optically isotropic nature.<sup>44</sup>

### 11) Aluminium oxide crystals for microdermabrasion

Aluminium oxide crystal microdermabrasion (AOCM) was initially developed in 1985 in Italy.<sup>45</sup> Aluminium oxide is the most commonly used abrasive in microdermabrasion because of its coarse, uneven surface and chemically inert nature [Figure 3]. AOCM has been found to enhance lipid barrier function through decreased transepidermal water loss (TEWL) and increased hydration in the stratum corneum. The bactericidal property of AOCM has the advantage of treating acne, as acne is associated with bacterial proliferation.<sup>46</sup> It has a lower propensity to cause bleeding and allergic contact dermatitis. The hazards associated with AOCM are pain, redness of the eyes, photophobia, epiphora, adherence of crystals to the cornea, and flares of herpes simplex infections.<sup>45</sup>

### 12) Topical antibiotic

French green clay, rich in iron-smectite, has been used for Buruli ulcers caused by *Mycobacterium ulcerans* due to its antibacterial properties. It is usually applied in a paste form to the ulcers, left for a week and reapplied again, resulting in wound debridement and regeneration of healthy tissue.<sup>17</sup> It was found that the pH and oxidation state buffered by the surfaces of clay minerals control the solution chemistry and redox related events occurring at the bacterial cell wall.<sup>17</sup>

### 13) Bentonite as a component of calamine lotion

During the preparation of calamine lotion, bentonite ( $\text{Al}_2\text{O}_3 \cdot 4\text{SiO}_2 \cdot x\text{H}_2\text{O}$ ) is added to the powders prior to the addition of water. The main function of bentonite in shake lotions like calamine is to act as a stabiliser/suspending agent.<sup>47</sup>



**Figure 3:** Aluminium oxide crystals used in microdermabrasion.

### 14) Aluminium in sunscreens

Aluminium is found to be a component of sunscreens, wherein they help in preventing the agglomeration of titanium dioxide particles. However, due to its pro-oxidant effect, it exaggerates the oxidative damage induced by the chronic use of sunscreens.<sup>48</sup>

### 15) Aluminium in friction blisters

A double-blind placebo-controlled trial found that the topical application of 20% ACH applied three times on three different days reduced friction blisters in those involved in hiking.<sup>49</sup> The mechanism proposed was reduced sweating by ACH decreases the friction between the skin and the contact surface, thereby reducing the incidence of friction blisters.<sup>49</sup>

The uses of aluminium in dermatology are summarised in Table 3.

### 16) Aluminium as an allergen

Contact with aluminium in the environment is inevitable due to the widespread use of aluminium metal as mentioned in Table 4. Aluminium was first identified as an allergen by Hall in 1944 among aircraft workers.<sup>50</sup> The “allergen of the year” award for 2022 has been awarded to aluminium by the American Contact Dermatitis Society (ACDS).<sup>1</sup> In a systematic review, the prevalence of aluminium contact allergy was found to be 5.6% and 0.4% in children and adults, respectively.<sup>51</sup> ACD to aluminium can present as eczematous dermatitis (localised in hands, legs, axilla or widespread systemic contact dermatitis).<sup>1</sup> A report of contact urticaria secondary to aluminium-containing coins has been reported.<sup>52</sup> The aluminium salts reported to have allergic potential include aluminium chloride

**Table 3: Uses of aluminium in dermatology**

S.No	Uses	Form of aluminium
1	Haemostatic agent	Aluminium chloride Zeolite (microporous crystalline aluminosilicate) Clay mineral (Kaolin and smectite group) – octahedral aluminate sheets and tetrahedral silicate
2	Antiperspirant	Aluminium chloride hexahydrate Aluminium zirconium trichlorohydrate gly Aluminium chloride in ethyl alcohol or carbonate water Aluminum tetrachloride Aluminium sesquichlorohydrate foam Aluminium lactate
3	Astringent (Burow's solution)	Aluminium acetate
4	Contact dermatitis	Bentonite (colloidal hydrated aluminium silicate)
5	Wound healing	Anodic aluminium oxide
6	As sanitizer for controlling COVID-19 transmission	Bentonite
7	Calciphylaxis and calcinosis cutis	Aluminium hydroxide
8	Photodynamic therapy for cutaneous malignancies	Aluminum-chloride-phthalocyanine Aluminium (III) phthalocyanine chloride tetrasulphonate
9	Venom immunotherapy for honey bee venom allergy	Aluminium hydroxide
10	Tattoo, pigment and hair removal	Nd YAG and Er YAG laser
11	Microdermabrasion	Aluminium oxide
12	Topical antibiotic	French green clay (Iron smectite)
13	Stabiliser for shake lotions like calamine lotion	Bentonite
14	Friction blisters	Aluminium chloride hexahydrate
15	Finn chamber (patch testing)	Aluminium chloride hexahydrate Aluminum hydroxide Aluminum sulphate Aluminum lactate Aluminum acetate Aluminum acetotartrate
16	Contrast agent in confocal microscopy	Aluminium chloride

Er:YAG: erbium-doped; yttrium aluminum and garnet, Nd:YAG: neodymium-doped; yttrium aluminum garnet

hexahydrate, aluminium lactate, alum, aluminium hydroxide, aluminium phosphate and aluminium acetotartrate.<sup>53</sup>

## 17) Granulomatous conditions

### a) Aluminium granuloma

Aluminium salts are used in various vaccines as adsorbents to enhance a specific and long-lasting immune response to antigens [Table 5]. The rationale behind using aluminium

**Table 4: Source of Aluminium exposure**

S.No	Source of aluminium exposure
1	Food industry Processed foods As aluminium foils for food packaging Drinking water As a food additive to prevent caking Colourant
2	Cosmetics (as abrasive, anticaking agent, absorbent, buffering agent, corrosion inhibitor, pH adjuster, bulking and opacifying agent) Antiperspirants Sunscreens Tooth paste
3	Occupations Mining Welding Scraping metal cycling Construction Sewage treatment Leather tanning Crude oil refining Cracking of petroleum Printing ink Pottery Cement and paints
4	Medical Antacids Haemodialysis Measuring radiation exposure Vaccines
5	Transport
6	Electronics
7	Fireproofing
8	Glass and ceramics
9	Fumigants and pesticides

as an adjuvant points out theories like “depot theory” (slow elimination of aluminium precipitated antigens) and “antigen targeting theory” (particulate nature of adjuvants favouring phagocytosis and subsequent activation).<sup>54</sup> Aluminium salts (aluminium hydroxide, aluminium phosphate and alum) are one of the few adjuvants formulated for the SARS-CoV-2 COVID vaccines. Alum binds with the receptor binding domain (RBD) of S-protein to induce the production of neutralising antibodies, thus offering protection against SARS-CoV-2.<sup>55</sup> Aluminium adjuvants mediate inflammation through two pathways, namely NLRP3 inflammasome and NLRP3 independent pathways leading to immune responses and cytokine production.<sup>56</sup> The subcutaneous administration of aluminium-containing vaccines is known to produce granuloma by either of the two mechanisms; i) delayed hypersensitivity reaction, and ii) non-allergic reaction to such as direct toxicity. It is estimated that around 1% of all vaccinated children develop vaccine granuloma which appears from 2 weeks and 13 months after injection and persists for an average of 4.6 years.<sup>51,57</sup>

Clinically, it may present as asymptomatic or pruritic erythematous subcutaneous nodules. Associated hypertrichosis and hyperpigmentation may be observed. The

**Table 5: Vaccines containing aluminium salts as adsorbents**

S.No	Vaccines containing aluminium as adjuvants
1	Diphtheria–Tetanus–acellular Pertussis vaccine (DTaP)
2	Diphtheria–Tetanus–Pertussis vaccine (DTP)
3	Haemophilus influenzae type b vaccine (Hib)
4	Meningococcal group C conjugate vaccines
5	Hepatitis A and B vaccines
6	Human papillomavirus vaccine
7	Malaria vaccines
8	Human hookworm vaccine
9	Anthrax vaccine
10	Rabies vaccine
11	Leishmaniasis vaccine
12	HIV vaccines
13	SARS-CoV-2 COVID vaccine

aluminium-containing Td vaccine has resulted in recurrent interconnected sterile abscesses.<sup>58</sup> The exacerbating factors for vaccine granuloma in children include infections, consumption of tin-foiled or canned food and the use of aluminium-containing sunscreens.<sup>57</sup> The aluminium granulomas can result in poor quality of life among children.<sup>59</sup> The various histopathological features observed in aluminium granuloma include necrobiotic granuloma with surrounding histiocytes, panniculitis, pseudolymphoma and granuloma annulare like patterns.<sup>60</sup>

#### b) Tattoo granuloma

Localised aluminium-induced delayed hypersensitivity granulomatous reactions in tattoos have been observed, proposed to be due to delayed type hypersensitivity.<sup>61</sup> Granulomatous reactions are observed in 26.3% of the patients getting tattooed.<sup>61,62</sup> Similar reactions following blepharopigmentation with aluminium-silicate have been reported.<sup>63</sup>

#### c) Foreign body granuloma

Aluminium is one of the inciting agents for foreign body granulomatous reactions in cutaneous sarcoidosis as evidenced by the electron probe microanalysis revealing aluminium peaks in the foreign bodies.<sup>64</sup>

### 18) Podoconiosis

Aluminium from the soil that penetrates the skin gets engulfed by the macrophages, resulting in inflammation and fibrosis of the vessel's lumen thereby blocking lymphatic drainage and resulting in podoconiosis.<sup>65,66</sup> A study conducted in the Great Rift Valley in Kenya found that aluminium at a concentration of 10303.82 mg/kg in the soil was significantly associated with the log of expected counts of podoconiosis cases.<sup>67</sup>

### 19) Uraemic pruritus

In patients undergoing haemodialysis, exposure to aluminium occurs with the water used for dialysate solution and aluminium-containing phosphate binders. Higher aluminium

levels in serum are more associated with uraemic pruritus.<sup>68</sup> A ten-fold increase in serum aluminium was associated with a 5.6 fold increase in the risk of developing uraemic pruritus.<sup>69</sup> Serum aluminium levels  $\geq 2$   $\mu\text{g/dL}$  were significantly associated with a greater risk of uraemic pruritus.<sup>69</sup>

### 20) Malignancies

The use of aluminium-containing antiperspirants in the axilla has been implicated in breast cysts and malignancies.<sup>70,71</sup> Aluminium by producing DNA alterations, epigenetic effects and interfering with the function of oestrogen receptors can predispose to breast malignancies in the upper outer quadrant.<sup>70</sup> The side effects of aluminium in Dermatology are summarised in Table 6.

## (II) Diagnostic applications

### 1) Finn chamber

Finn chamber made of aluminium is the most preferred test chamber system in patch testing [Figure 4].<sup>72</sup> The amount of aluminium released from an empty Finn chamber corresponds to a skin dose of 0.03% to 0.5% ACH applied in a plastic chamber.<sup>1</sup> Aluminium salts, including ACH, aluminium hydroxide, aluminium sulphate, aluminium lactate, aluminium acetate and aluminium acetotartrate, have been used for patch testing instead of elemental aluminium, with petrolatum as the predominant vehicle.<sup>53</sup> Studies suggest that patch testing with 10% ACH is better than 2% ACH to detect aluminium allergy, although 2% ACH is sufficient for patch testing in children younger than 7 to 8 years.<sup>73</sup> In a study analysing positive patch test results for elemental/metallic aluminium (empty Finn chamber) and 2% ACH in petrolatum in 366 children with vaccine-induced persistent itching nodules, it was found that 31% of children showed positive patch test to 2% ACH with a negative patch test to elemental aluminium.<sup>74</sup> Hence, patch testing with elemental/metallic

**Table 6: Side effects of aluminium in dermatology**

S.No	Disease
1	Allergic contact dermatitis (eczematous dermatitis)
2	Irritant contact dermatitis
3	Contact urticaria
4	Sterile abscesses
5	Pruritic subcutaneous nodules (vaccine granulomas)
6	Podoconiosis (Mossy foot)
7	Granuloma <ul style="list-style-type: none"> <li>- Vaccine granuloma</li> <li>- Tattoo granuloma</li> <li>- Foreign body granuloma</li> </ul>
8	Axillary granular parakeratosis
9	Nephrogenic pruritus
10	Hyperpigmentation
11	Hypertrichosis
10	Systemic diseases <ul style="list-style-type: none"> <li>- Breast cancer</li> <li>- Breast cyst</li> <li>- Alzheimer's disease</li> </ul>





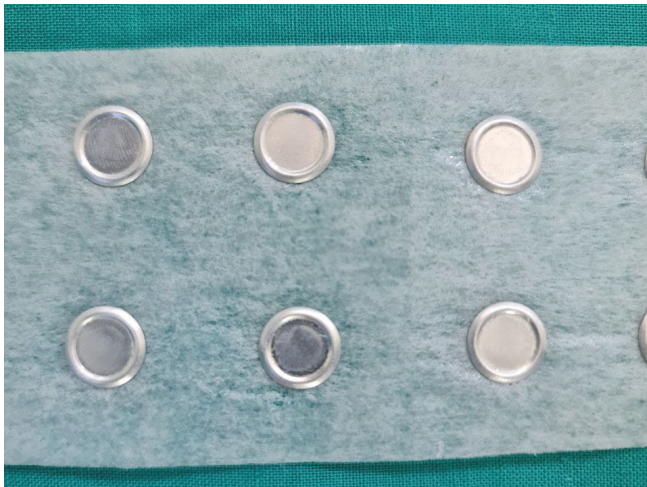

**Figure 4:** Finn chamber (containing aluminium salts as the predominant vehicle) used in patch testing.

aluminium (empty Finn chamber) is not recommended since it is less sensitive than 2% ACH in petrolatum to diagnose aluminium hypersensitisation.<sup>1</sup>

## 2) As a contrast agent for confocal microscopy

$AlCl_3$  is used as a contrast-enhancing agent in reflectance confocal microscopy (RCM). Tannous *et al.*, utilised 20%  $AlCl_3$  as a contrast-enhancing agent in RCM for performing Mohs micrographic surgery for basal cell carcinoma. The  $AlCl_3$ -stained tumour cells exhibited intensely bright nuclei with excellent contrast.<sup>75</sup> In a study by Flores *et al.*, it was found that in keratinocyte carcinomas, when  $AlCl_3$  was applied topically post-surgically to wounds, it provided a consistently enhanced contrast of tumour morphology at a cellular level.<sup>76</sup>

## Conclusion

The role of aluminium and its salts has gained importance over the past few years in various fields of medicine. Aluminium is a vintage metal that has potential applications in various diagnostic and therapeutic armamentariums in dermatology. The emergence of aluminium as an allergen and its use in cosmetic products require special concern for both producers and consumers.

**Declaration of patient consent:** Patient's consent not required as there are no patients in this study.

**Financial support and sponsorship:** Nil.

**Conflicts of interest:** There are no conflicts of interest.

**Use of artificial intelligence (AI)-assisted technology for manuscript preparation:** The authors confirm that there was no use of artificial intelligence (AI)-assisted technology for assisting in the writing or editing of the manuscript and no images were manipulated using AI.

## References

- Bruze M, Netterlid E, Siemund I. Aluminum-allergen of the year 2022. *Dermat Contact Atopic Occup Drug* 2022;33:10–5.
- Nawrocki S, Cha J. The etiology, diagnosis, and management of hyperhidrosis: A comprehensive review. *J Am Acad Dermatol* 2019;81:669–80.
- Solish N, Bertucci V, Dansereau A, Hong HCH, Lynde C, Lupin M. A comprehensive approach to the recognition, diagnosis, and severity-based treatment of focal hyperhidrosis: Recommendations of the Canadian Hyperhidrosis Advisory Committee. *Dermatol Surg Off Publ Am Soc Dermatol Surg AI* 2007;33:908–23.
- Hölzle E, Braun-Falco O. Structural changes in axillary eccrine glands following long-term treatment with aluminium chloride hexahydrate solution. *Br J Dermatol* 1984;110:399–403.
- Pariser DM, Ballard A. Topical therapies in hyperhidrosis care. *Dermatol Clin* 2014;32:485–90.
- Walling HW, Swick BL. Treatment options for hyperhidrosis. *Am J Clin Dermatol* 2011;12:285–95.
- Streker M, Reuther T, Hagen L, Kerscher M. Hyperhidrosis plantaris - A randomized, half-side trial for efficacy and safety of an antiperspirant containing different concentrations of aluminium chloride. *J Dtsch Dermatol Ges J Ger Soc Dermatol JDDG* 2012;10:115–9.
- Stuart ME, Strite SA, Gillard KK. A systematic evidence-based review of treatments for primary hyperhidrosis. *J Drug Assess* 10:35–50.
- Khademi Kalantari K, Zeinalzade A, Kobarfard F, Nazary Moghadam S. The effect and persistency of 1% aluminum chloride hexahydrate iontophoresis in the treatment of primary palmar hyperhidrosis. *Iran J Pharm Res IJPR* 2011;10:641–5.
- Woolery-Lloyd H, Valins W. Aluminum chloride hexahydrate in a salicylic acid gel: A novel topical agent for hyperhidrosis with decreased irritation. *J Clin Aesthetic Dermatol* 2009;2:28–31.
- Coulson IH, Wilson NJE. Disorders of the sweat glands. In: Griffiths CEM, Barker J, Bleiker T, Chalmers R, Creamer D, eds. *Rook's textbook of dermatology*. 9th ed. United Kingdom: Wiley Blackwell; 2016. p. 2455–73.
- Swaile DF, Elstun LT, Benzing KW. Clinical studies of sweat rate reduction by an over-the-counter soft-solid antiperspirant and comparison with a prescription antiperspirant product in male panelists. *Br J Dermatol* 2012;166:22–6.
- Fujii M, Kishibe M, Honma M, Anan T, Ishida-Yamamoto A. Aluminum chloride-induced apoptosis leads to keratinization arrest and granular parakeratosis. *Am J Dermatopathol* 2020;42:756–61.
- Palm MD, Altman JS. Topical hemostatic agents: A review. *Dermatol Surg*. 2008;34:431–45.
- Larson PO. Topical hemostatic agents for dermatologic surgery. *J Dermatol Surg Oncol* 1988;14:623–32.
- Shina A, Lipsky AM, Nadler R, Levi M, Benov A, Ran Y. Prehospital use of hemostatic dressings by the Israel Defense Forces Medical Corps: A case series of 122 patients. *J Trauma Acute Care Surg* 2015;79:204–9.
- Williams LB, Haydel SE. Evaluation of the medicinal use of clay minerals as antibacterial agents. *Int Geol Rev* 2010;52:745–70.
- Alam HB, Chen Z, Jaskille A, Querol RILC, Koustova E, Inocencio R. Application of a zeolite hemostatic agent achieves 100% survival in a lethal model of complex groin injury in Swine. *J Trauma* 2004;56:974–83.
- Achneck HE, Sileshi B, Jamiolkowski RM, Albala DM, Shapiro ML, Lawson JH. A comprehensive review of topical hemostatic agents: Efficacy and recommendations for use. *Ann Surg* 2010;251:217–28.
- Huang L, Liu GL, Kaye AD, Liu H. Advances in topical hemostatic agent therapies: A comprehensive update. *Adv Ther* 2020;37:4132–48.
- Sahoo AK, Mahajan R. Management of tinea corporis, tinea cruris, and tinea pedis: A comprehensive review. *Indian Dermatol Online J* 2016;7:77–86.
- Kayarkatte MN, Kharghoria G. Soaks and compresses in dermatology revisited. *Indian J Dermatol Venereol Leprol* 2023;89:313–6.
- Leyden JJ, Kligman AM. Aluminum chloride in the treatment of symptomatic athlete's foot. *Arch Dermatol* 1975;111:1004–10.
- Prado G., Nichols A. and Zaiac, M. Resolution of post-surgical hypergranulation tissue with topical aluminum chloride. *SKIN J Cutaneous Med* 2018;2:332–335.
- Goodman H. Bentonite. *Arch Dermatol Syphilol* 1944;49:264–5.
- Mahmoudi M, Adib-Hajbaghery M, Mashaieki M. Comparing the effects of Bentonite & Calendula on the improvement of infantile diaper dermatitis: A randomized controlled trial. *Indian J Med Res* 2015;142:742–6.
- Fowler JF. A skin moisturizing cream containing Quaternium-18-Bentonite effectively improves chronic hand dermatitis. *J Cutan Med Surg* 2001;5:201–5.

28. Parkinson LG, Giles NL, Adcroft KF, Fear MW, Wood FM, Poinern GE. The potential of nanoporous anodic aluminium oxide membranes to influence skin wound repair. *Tissue Eng Part A* 2009;15:3753–63.
29. Das P, Tadiakonda BV. Bentonite clay: A potential natural sanitizer for preventing neurological disorders. *ACS Chem Neurosci* 2020;11:3188–90.
30. Wang WJ, Lo WL, Wong CK. Calcinosis cutis in juvenile dermatomyositis: Remarkable response to aluminum hydroxide therapy. *Arch Dermatol* 1988;124:1721–2.
31. Nassim JR, Connolly CK. Treatment of calcinosis universalis with aluminium hydroxide. *Arch Dis Child* 1970;45:118–21.
32. Róbert L, Kiss N, Medvecz M, Kuroli E, Sárdy M, Hidvégi B. Epidemiology and treatment of calcinosis cutis: 13 years of experience. *Indian J Dermatol* 2020;65:105.
33. Weenig RH, Sewell LD, Davis MDP, McCarthy JT, Pittelkow MR. Calciophylaxis: Natural history, risk factor analysis, and outcome. *J Am Acad Dermatol* 2007;56:569–79.
34. Hayashi M, Suzuki T. Dyschromatosis symmetrica hereditaria. *J Dermatol* 2013;40:336–43.
35. DeVoto E, Yokel RA. The biological speciation and toxicokinetics of aluminum. *Environ Health Perspect* 1994;102:940–51.
36. Van Landeghem GF, D'Haese PC, Lamberts LV, De Broe ME. Competition of iron and aluminum for transferrin: The molecular basis for aluminum deposition in iron-overloaded dialysis patients?. *Exp Nephrol* 1997;5:239–45.
37. Rüter M, Abendroth K, Lehmann G, Stein G. Aluminum deposition in the bone of patients with chronic renal failure--detection of aluminum accumulation without signs of aluminum toxicity in bone using acid solochrome azurine. *Clin Nephrol* 2002;58:305–12.
38. Bicalho LS, Longo JPF, Cavalcanti CEO, Simioni AR, Bocca AL, Santos, M. et al. Photodynamic therapy leads to complete remission of tongue tumors and inhibits metastases to regional lymph nodes. *J Biomed Nanotechnol* 2013;9:811–8.
39. Jayme CC, Calori IR, Cunha EMF, Tedesco AC. Evaluation of aluminum phthalocyanine chloride and DNA interactions for the design of an advanced drug delivery system in photodynamic therapy. *Spectrochim Acta A Mol Biomol Spectrosc* 2018;201:242–8.
40. Crous A, Abrahamse H. Aluminium (III) phthalocyanine chloride tetrasulphonate is an effective photosensitizer for the eradication of lung cancer stem cells. *R Soc Open Sci* 8:210148.
41. Schiener M, Graessel A, Ollert M, Schmidt-Weber CB, Blank S. Allergen-specific immunotherapy of Hymenoptera venom allergy – also a matter of diagnosis. *Hum Vaccines Immunother* 2017;13:2467–81.
42. Moote W, Kim H, Ellis AK. Allergen-specific immunotherapy. *Allergy Asthma Clin Immunol* 2018;14:53.
43. Blank S, Etzold S, Darsow U, Schiener M, Eberlein B, Russkamp D. Component-resolved evaluation of the content of major allergens in therapeutic extracts for specific immunotherapy of honeybee venom allergy. *Hum Vaccines Immunother* 2017;13:2482–9.
44. Geusic JE, Marcos HM, Van Uitert, LG. Laser oscillations in Nd-doped yttrium aluminum, yttrium gallium and gadolinium garnets. *Appl Phys Lett* 1964;4:182–4.
45. Tsai RY, Wang CN, Chan HL. Aluminum oxide crystal microdermabrasion. A new technique for treating facial scarring. *Dermatol Surg Off Publ Am Soc Dermatol Surg Al* 1995;21:539–42.
46. Savardekar P. Microdermabrasion. *Indian J Dermatol Venereol Leprol* 2007;73:277–9.
47. Joy N. Calamine lotion. *J Skin Sex Transm Dis* 2022;4:83–6.
48. Nicholson S, Exley C. Aluminum: A potential pro-oxidant in sunscreens/sunblocks?. *Free Radic Biol Med* 2007;43:1216–7.
49. Knapik JJ, Reynolds K, Barson J. Influence of an antiperspirant on foot blister incidence during cross-country hiking. *J Am Acad Dermatol* 1998;39:202–6.
50. Hall AF. Occupational contact dermatitis among aircraft workers. *J Am Med Assoc* 1944;125:179–85.
51. Hoffmann, SS, Wennervaldt, M, Alinaghi, F, Simonsen, AB, Johansen, JD. Aluminium contact allergy without vaccination granulomas: A systematic review and meta-analysis. *Contact Dermatitis*. 2021;85:129–135.
52. Helgesen ALO, Austad J. Contact urticaria from aluminium and nickel in the same patient. *Contact Dermatitis* 1997;37:303–4.
53. Siemund I, Zimerson E, Hindsén M, Bruze M. Establishing aluminium contact allergy. *Contact Dermatitis* 2012;67:162–70.
54. Ghimire TR. The mechanisms of action of vaccines containing aluminum adjuvants: An in vitro vs in vivo paradigm. *Springer Plus* 2015;4:181.
55. Liang Z, Zhu H, Wang X, Jing B, Li Z, Xia X. Adjuvants for coronavirus vaccines. *Front Immunol* 2020;11:589833.
56. Hogenesch H. Mechanism of immunopotentiality and safety of aluminum adjuvants. *Front Immunol* 2013;3:406.
57. Hoffmann SS, Thyssen JP, Elberling J, Hansen KS, Johansen JD. Children with vaccination granulomas and aluminum contact allergy: Evaluation of predispositions, avoidance behavior, and quality of life. *Contact Dermatitis* 2020;83:99–107.
58. Kaya A, Kaya SY. A case of recurrent sterile abscesses following tetanus-diphtheria vaccination treated with corticosteroids. *BMC Infect Dis* 2021;21:53.
59. Gente Lidholm A, Bergfors E, Inerot A, Blomgren U, Gillstedt M, Trollfors B. Unexpected loss of contact allergy to aluminium induced by vaccine. *Contact Dermatitis* 2013;68:286–92.
60. Lam M, Patel AN, Leach IH. Nodule on the upper arm. *Clin Exp Dermatol* 2014;39:844–6.
61. McFadden N, Lyberg T, Hensten-Pettersen A. Aluminum-induced granulomas in a tattoo. *J Am Acad Dermatol* 1989;20:903–8.
62. Napolitano M, Megna M, Cappello M, Mazzella C, Patruno C. Skin diseases and tattoos: A five-year experience. *G Ital Dermatol Venereol*. 2018;153:644–8.
63. Schwarze HP, Giordano-Labadie F, Loche F, Gorguet MB, Bazex J. Delayed-hypersensitivity granulomatous reaction induced by blepharopigmentation with aluminum-silicate. *J Am Acad Dermatol* 2000;42:888–91.
64. Kim YC, Triffet MK, Gibson LE. Foreign bodies in sarcoidosis. *Am J Dermatopathol* 2000;22:408–12.
65. Davey G, Tekola F, Newport MJ. Podoconiosis: Non-infectious geochemical elephantiasis. *Trans R Soc Trop Med Hyg* 2007;101:1175–80.
66. Visser BJ, Korevaar DA, van der Zee J. A 24-year-old ethiopian farmer with burning feet. *Am J Trop Med Hyg* 2012;87:583.
67. Muli J, Gachohi J, Kagai J. Soil iron and aluminium concentrations and feet hygiene as possible predictors of Podoconiosis occurrence in Kenya. *PLoS Negl Trop Dis* 2017;11:e0005864.
68. Cannata-Andía JB, Fernández-Martín JL. The clinical impact of aluminium overload in renal failure. *Nephrol Dial Transplant*. 2002;17:9–12.
69. Hsu CW, Weng CH, Chan MJ, Lin-Tan DT, Yen TH, Huang WH. Association between serum aluminum level and uremic pruritus in hemodialysis patients. *Sci Rep* 2018;8:17251.
70. Darbre PD. Underarm cosmetics are a cause of breast cancer. *Eur J Cancer Prev*. 2001;10:389–93.
71. Harvey PW, Darbre P. Endocrine disrupters and human health: Could oestrogenic chemicals in body care cosmetics adversely affect breast cancer incidence in women? *J Appl Toxicol JAT* 2004;24:167–76.
72. Rosholm Comstedt L, Dahlin J, Bruze M, Hedberg Y, Matura M, Svedman C. Patch testing with aluminium Finn Chambers could give false-positive reactions in patients with contact allergy to aluminium. *Contact Dermatitis* 2021;85:407–14.
73. Bergfors E, Inerot A, Falk L, Nyström U, Trollfors B. Patch testing children with aluminium chloride hexahydrate in petrolatum: A review and a recommendation. *Contact Dermatitis* 2019;81:81–8.
74. Gente Lidholm A, Inerot A, Gillstedt M, Bergfors E, Trollfors B. Comparison of reactivity to a metallic disc and 2% aluminium salt in 366 children, and reproducibility over time for 241 young adults with childhood vaccine-related aluminium contact allergy. *Contact Dermatitis* 2018;79:26–30.
75. Tannous Z, Torres A, González S. In vivo real-time confocal reflectance microscopy: A noninvasive guide for Mohs micrographic surgery facilitated by aluminum chloride, an excellent contrast enhancer. *Dermatol Surg*. 2003;29:839–46.
76. Flores ES, Cordova M, Kose K, Phillips W, Rossi A, Nehal K. Intraoperative imaging during Mohs surgery with reflectance confocal microscopy: Initial clinical experience. *J Biomed Opt* 2015;20:61103.