

# Neonatal lupus erythematosus presenting as raccoon eyes

A newborn girl presented with multiple, symmetric, erythematous papules and plaques on the forehead, nose, periorbital and malar areas [Figure 1]. Haematological evaluation revealed thrombocytopenia and abnormal liver function, though her echocardiogram and neurosonogram were normal. There was no evidence of Toxoplasmosis, Rubella, Cytomegalovirus, and Herpes simplex (TORCH) infections. Other causes of raccoon eyes in newborns like birth trauma and haematological coagulopathies were ruled out. The

mother exhibited Raynaud’s phenomenon, photosensitivity, and a hyperpigmented plaque on the palate. An antinuclear antibody (ANA) profile test for both mother and newborn showed strong positivity for anti-U1SnRNP antibodies, while anti-Ro and anti-La antibodies were negative. Based on these findings, a diagnosis of neonatal lupus erythematosus was made, featuring the classical raccoon eye appearance and the presence of anti-U1SnRNP antibodies. Her cutaneous lesions nearly resolved after six weeks.



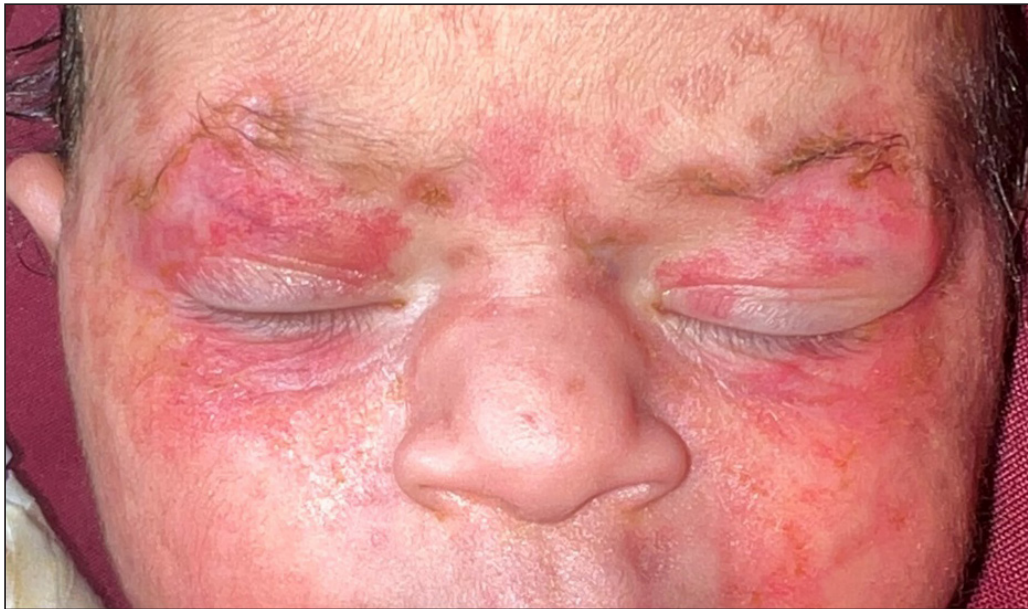

**Figure 1:** Multiple, discrete, and confluent, erythematous papules and plaques distributed on the bilateral malar area, periorbital area, and the nose.

**Declaration of patient consent:** The authors certify that they have obtained all appropriate patient consent.

**Financial support and sponsorship:** Nil.

**Conflicts of interest:** There are no conflicts of interest.

**Use of artificial intelligence (AI)-assisted technology for manuscript preparation:** The authors confirm that there was no use of artificial intelligence (AI)-assisted technology for assisting in the writing or editing of the manuscript and no images were manipulated using AI.

<sup>1</sup>Department of Paediatrics, Aster Hospital, Al Qusais, Dubai, United Arab Emirates, Departments of <sup>2</sup>Dermatology, and <sup>3</sup>Paediatrics, Yenepoya Medical College Hospital, Derlakatte, Mangalore, India.

**Corresponding author:** Dr. Malcolm Pinto, Department of Dermatology, Yenepoya Medical College Hospital, Derlakatte, Mangalore, India. malcolmpinto@gmail.com

*Sejal Jaison<sup>1</sup>, Safeera Abdul Khadar<sup>2</sup>, Honnani Krishnamurthy Mithun<sup>3</sup>, Malcolm Pinto<sup>2</sup>*

**How to cite this article:** Jaison S, Khadar SA, Mithun HK, Pinto M. Neonatal lupus erythematosus presenting as raccoon eyes. Indian J Dermatol Venereol Leprol. 2025;91:270. doi: 10.25259/IJDVL\_397\_2024

**Received:** March, 2024 **Accepted:** August, 2024 **Epub Ahead of Print:** September, 2024 **Published:** February, 2025

**DOI:** 10.25259/IJDVL\_397\_2024 **PMID:** 39361840

This is an open-access article distributed under the terms of the Creative Commons Attribution-Non Commercial-Share Alike 4.0 License, which allows others to remix, transform, and build upon the work non-commercially, as long as the author is credited and the new creations are licensed under the identical terms.