Table 2: Outcomes of spironolactone courses after hyperkalemia

1 1	
	n (%)
Spironolactone therapy stopped because of hyperkalemia	9 (10.7%)
Spironolactone therapy stopped because of other symptoms* or illness	3 (3.6%)
Spironolactone therapy stopped at the patient request	2 (2.4%)
The therapeutic dose of spironolactone was lowered because of hyperkalemia, and continued medication at a lower dose	10 (11.9%)
Repeat labs were ordered and potassium level was normalised, continued spironolactone therapy	20 (23.8%)
Repeat labs ordered but not performed, continued spironolactone therapy	3 (3.6%)
No change in spironolactone therapy and no additional labs were performed	37 (44.0%)

^{*}Breast pain, menstrual irregularities

Potassium measurements are recommended in older patients and those taking high daily dosages.

Ethical approval: The research/study was approved by the Institutional Review Board at Weill Cornell Medicine Institutional Review Board, number 19-11021077, dated 5/25/2021.

Declaration of patient consent: Patient's consent not required as there are no patients in this study.

Financial support and sponsorship: This investigation was supported by the National Center for Advancing Translational Sciences (NCATS) grant # UL1-TR-002384 of the Clinical and Translational Science Center at Weill Cornell Medical College.

Conflicts of interest: There are no conflicts of interest.

Use of artificial intelligence (AI)-assisted technology for manuscript preparation: The authors confirm that there was no use of AI-assisted technology for assisting in the writing or editing of the manuscript and no images were manipulated using AI.

Rachel C Hill, Yu Wang¹, Bilal Shaikh², Paul J Christos², Shari R Lipner³

Weill Cornell Medical College, New York, ¹Department of Dermatology, Wake Forest School of Medicine, Wake Forest, NC, ²Division of Biostatistics, Department of Population Health Sciences, Weill Cornell Medicine, New York, ³Department of Dermatology, Weill Cornell Medicine, New York, United States.

Corresponding author:

Dr. Shari R Lipner, Department of Dermatology, Weill Cornell Medicine, New York, United States. shl9032@med.cornell.edu

References

- Plovanich M, Weng QY, Mostaghimi A. Low usefulness of potassium monitoring among healthy young women taking spironolactone for acne. JAMA Dermatol 2015;151:941

 –4.
- Plante J, Robinson I, Elston D. The need for potassium monitoring in women on spironolactone for dermatologic conditions. J Am Acad Dermatol 2022;87:1097–9.
- Thiede RM, Rastogi S, Nardone B, Sadowsky LM, Rangel SM, West DP, et al. Hyperkalemia in women with acne exposed to oral spironolactone: A retrospective study from the RADAR (Research on Adverse Drug Events and Reports) program. Int J Womens Dermatol 2019;5:155–7.
- Wang Y, Lipner SR. Retrospective analysis of adverse events with spironolactone in females reported to the United States food and drug administration. Int J Womens Dermatol 2020;6:272–6.
- Barbieri JS, Shin DB, Wang S, Margolis DJ, Takeshita J. The clinical utility of laboratory monitoring during isotretinoin therapy for acne and changes to monitoring practices over time. J Am Acad Dermatol 2020;82:72-9.

Prurigo pigmentosa: A retrospective study of 11 patients

Dear Editor,

Prurigo pigmentosa (PP) is a rare inflammatory dermatosis predominantly affecting young women. Its pathogenesis remains unclear. In the last decade, low-carb and keto diets have gained popularity, possibly increasing the number of PP cases. In this study, we retrospectively analysed 11 PP patients treated at a tertiary hospital between March 2010 and September 2020. PP was diagnosed using the criteria

adapted by Boer *et al.*² Clinically, PP presents as pruritic urticarial papules, papulovesicles, and vesicles arranged in reticular pattern and distributed symmetrically on the back, neck, and chest. Lesions involute in a matter of days, leaving behind reticular pigmentation. Histopathologically, prurigo pigmentosa begins with a superficial perivascular infiltrate of neutrophils. Shortly after, neutrophils are scattered in dermal papillae and then sweep rapidly through the epidermis in which

How to cite this article: Liu Y, Li J, Zhou G, Wang J, Chen X, Chen S, *et al.* Prurigo pigmentosa: A retrospective study of 11 patients. Indian J Dermatol Venereol Leprol. 2024;90:661-5. doi: 10.25259/IJDVL 751 2023

Received: July, 2023 Accepted: February, 2024 EPub Ahead of Print: June, 2024 Published: August, 2024

DOI: 10.25259/IJDVL 751 2023 PMID: 39152890 Supplementary available on: https://doi.org/10.25259/IJDVL 751 2023

This is an open-access article distributed under the terms of the Creative Commons Attribution-Non Commercial-Share Alike 4.0 License, which allows others to remix, tweak, and build upon the work non-commercially, as long as the author is credited and the new creations are licensed under the identical terms.

_	Table 1: Characteristics of the patients								
Pt.	Age/Sex/ Race	Duration	Symptoms	Potential trigger	Clinical features	Histopathological findings	Treatment and follow-up		
1	16/female/ Chinese	1 month	Not mentioned	Dieting	Reticular, erythematous plaques and reticular hyperpigmented areas on the chest	Epidermal hyperkeratosis, parakeratosis, prominent acanthosis, edema in the papillary dermis, nuclear dust, one enlarged hair follicle with a neutrophil abscess and surrounding lymphocytes, neutrophils and eosinophils	Tetracycline orally 500 mg twice daily. Slight residual pigmentation on the chest after 3 months of follow-up.		
2	19/female/ Chinese	1 month	Pruritic	Ketogenic diet	Pruritic, erythematous papules, excoriations, and marked reticular hyperpigmentation on the neck, upper back, and chest	Epidermal hyperkeratosis, intercellular edema, basal cell degeneration, perivascular lymphohistiocytic and neutrophilic infiltrate, and nuclear dust	Tetracycline orally 500 mg twice daily. Recovered without residual pigmentation after 1 month of follow-up.		
3	9/male/ Chinese	3 months	Pruritic	Low-carb diet	Pruritic, reticular, erythematous plaques and reticular hyperpigmented areas on the chest	Epidermal hyperkeratosis, mild parakeratosis, prominent acanthosis, infiltration of lymphocytes and individual eosinophils in the entire dermis	Carbohydrate diet. Residual reticular hyperpigmentation after 1 year of follow-up.		
4	18/male/ Chinese	1.5 months	Pruritic	Ketogenic diet	Severe pruritic, erythematous macules and reticular hyperpigmentation on the chest	Epidermal focal hypokeratosis, prominent acanthosis, infiltration of mononuclear cells in the superficial dermis	Tetracycline orally 500 mg twice daily. Followed up for 8 months by phone; residual reticular hyperpigmentation on the chest.		
5	18/female/ Chinese	4 years	NG	Fasting for 15 h per day	Erythematous macules and reticulate hyperpigmentation on the forehead, neck, upper back and chest	Epidermal slight hyperkeratosis, prominent acanthosis, individual dyskeratosis, basal cell degeneration, slight mononuclear cell migration, slight perivascular infiltration of mononuclear cells, and pigmentophages	Tetracycline orally 500 mg twice daily. Followed up for >3 months. Post-inflammatory hyperpigmentation resolved without any treatment.		
6	31/male/ Chinese	4 years	NG	Low-carb diet	Erythematous macules and reticular hyperpigmentation on the back and chest	Epidermal hyperkeratosis, parakeratosis, focal intercellular edema, basal cell degeneration, slight mononuclear cell migration, slight perivascular infiltration of mononuclear cells	Carbohydrate diet. Tetracycline orally 500 mg twice daily. Lost to follow-up.		
7	24/female/ Chinese	2 years	Pruritic	None	Severe pruritic, erythematous macules and reticular hyperpigmentation on the back and chest	Epidermal mononuclear cell migration, mild infiltrate of lymphocytes, neutrophils, and a few eosinophils in the dermal papillae and perivascular areas, scattered pigment granules	Tetracycline orally 500 mg twice daily. Lost to follow-up.		
8	31/female/ Chinese	1 year	Pruritic	Ketogenic diet	Severe pruritic, erythematous macules and reticular hyperpigmentation on the back	Epidermal hyperkeratosis, parakeratosis, irregular epidermal thickening, necrosis of superficial keratinocytes, intercellular edema, lymphocyte migration, basal cell degeneration, perivascular infiltrate of lymphohistiocytic cells and neutrophils, and nuclear dust	Diet modification. Minocycline 50 mg bid. Lost to follow-up.		
9	19/male/ Chinese	1 month	Pruritic	Low-carb diet, protein supplement	Erythematous macules and reticular hyperpigmentation on the back and chest	Epidermal hyperkeratosis, prominent acanthosis, perivascular infiltration of lymphocytes and individual eosinophils in the superficial dermis	Doxycycline 100 mg bid. Followed up for 3 months by phone. Slight residual reticular hyperpigmentation on the chest and back.		
10	26/male/ Chinese	10 days	Pruritic	Low-carb diet	Erythematous macules and reticular hyperpigmentation on the back and chest	Epidermal hyperkeratosis, prominent acanthosis, perivascular infiltration of lymphocytes, and individual eosinophils in the superficial dermis	Minocycline 50 mg bid and carbohydrate diet, which rapidly resolved the symptoms. The patient was followed up for 7 months and had pigmentation for 3 months.		
11	35/female/ Chinese	1 month	NG	Low-carb diet	Erythematous macules and reticular hyperpigmentation on the back and chest	Mild epidermal acanthosis, superficial perivascular infiltrate, neutrophilic exocytosis, occasional apoptotic keratinocytes, and superficial perivascular lymphocytic infiltrate in the upper dermis	Minocycline 50 mg bid. Lost to follow-up.		

NG: Not Given

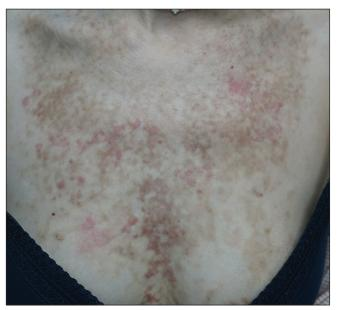

Figure 1a: Erythematous papules and plaques with reticular hyperpigmentation on the upper chest (patient 7).

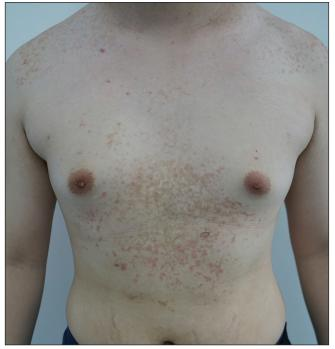

Figure 1c: Erythematous macules and reticular hyperpigmentation on the chest (patient 9).

spongiosis, ballooning, and necrosis are accompaniments, eosinophils and lymphocytes come to predominate over neutrophils in a dermal infiltrate that assumes a patchy lichenoid pattern. Intraepidermal vesiculation follows in spongiosis and ballooning and, sometimes, subepidermal vesiculation occurs at the dermo-epidermal junction.

The etiology and pathogenesis of PP are unclear until now. The chronic and recurrent nature of PP and good therapeutic effect of doxycycline in PP means that PP is idiopathic inflammatory

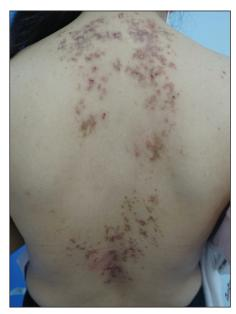

Figure 1b: Erythematous macules and reticular hyperpigmentation on the back (patient 8).

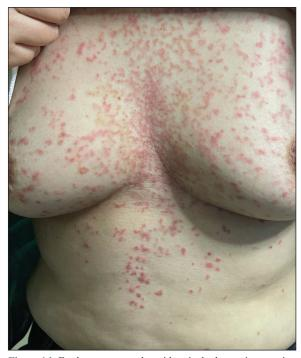

Figure 1d: Erythematous papules with reticular hyperpigmentation on the chest and abdomen (patient 10).

dermatitis. Acetyl-CoA acyltransferase 1 (ACAT1) is a key enzyme catalysing mitochondrial ketone body production. ACAT1 plays a catalytic role in ketolysis, ketogenesis, and fatty acid oxidation.³ Vasostatin-1 suppresses the inflammatory macrophage (M1) phenotype and lipopolysaccharide-induced IL-6 secretion via nuclear factor-κB in macrophages, which suppresses oxidised low-density lipoprotein-induced foam cell formation associated with ACAT-1 and CD36 down regulation in macrophages.⁴ IL-8 is a major chemoattractant for neutrophilic activation and regulation, and also promotes normal

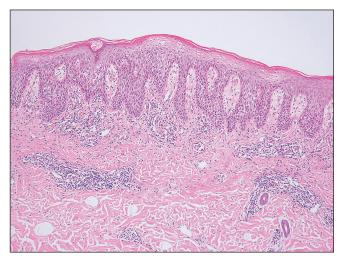

Figure 2a: Patient 8: Epidermal hyperkeratosis, parakeratosis, irregular epidermal thickening, necrosis of superficial keratinocytes, intercellular edema, lymphocyte migration, basal cell degeneration, perivascular infiltrate of lymphohistiocytic cells and neutrophils, and nuclear dust (Haematoxylin and Eosin, 100x).

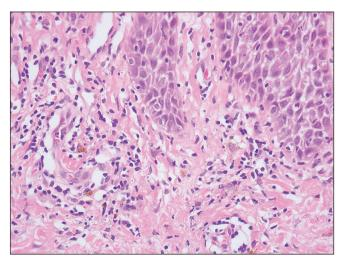

Figure 2b: Patient 8: Epidermal hyperkeratosis, parakeratosis, irregular epidermal thickening, necrosis of superficial keratinocytes, intercellular edema, lymphocyte migration, basal cell degeneration, perivascular infiltrate of lymphohistiocytic cells and neutrophils, and nuclear dust (Haematoxylin & Eosin, 400x).

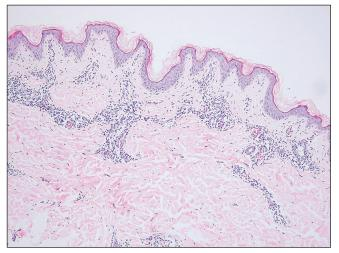

Figure 2c: Patient 9: Epidermal hyperkeratosis, prominent acanthosis, perivascular infiltration of lymphocytes and individual eosinophils in the superficial dermis (Haematoxylin & Eosin stain, 100x).

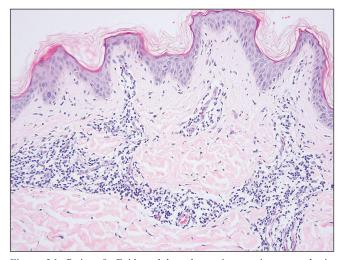

Figure 2d: Patient 9: Epidermal hyperkeratosis, prominent acanthosis, perivascular infiltration of lymphocytes and individual eosinophils in the superficial dermis (Haematoxylin & Eosin stain, 200x).

T cell expression.¹ So, we hypothesised that ACAT1, IL-8 and IL-6 may be involved in the pathogenesis of PP. Their clinicopathological features are presented in Table 1, and Figures 1 and 2. None of the patients had systemic diseases (e.g., diabetes). We aimed to determine whether ACAT1 is related to PP and corroborate the roles of IL-6 and IL-8 in the clinicopathological features of PP in an ethnic Chinese population.

The median age at the time of PP diagnosis was 22.3 years (range: 9–35 years); the female-to-male ratio being 6:5. The diagnostic delay ranged from 10 days to 4 years. Most patients responded well to doxycycline and tetracycline, leaving residual pigmentation. Immunohistochemistry (IHC) revealed slightly elevated lesional IL-6 and IL-8 expression in PP relative to control skin samples from eczema patients (P > 0.05). The PP and control groups were matched for age, sex, and lesion site. All the slices were matched in the three

groups before IHC. All PP skin samples were negative for ACAT1 compared to controls [Supplementary Table 1 and Supplementary Figure 1].

PP was first described by Nagashima in 1978. Its precise etiology and pathogenesis remain unclear but may involve dietary modification. PP has been associated with fasting, dieting (especially ketogenic diets), diabetes mellitus, conditions that increase ketone body production, mechanical irritation, sweating, and emotional stress.⁵ In our series, the association with diet was striking, and a history of dietary changes prior to PP development was obtained in 80% of patients.

Resolution of PP has been reported with dietary modification (as in patients 3, 6, and 8 in our series) or with treatment for dehydration.⁵ Antibiotics that affect neutrophil chemotaxis, including minocycline and doxycycline, are usually effective.

Colchicine may be of therapeutic benefit,⁶ and narrow-band ultraviolet-B therapy may be an alternative treatment.⁷

Ketosis may play a major role in the pathogenesis of PP.⁵ Urine ketone levels were measured in 4 patients in this study, all of whom had levels of 4 +. A study¹ has reported that IL-6 is strongly expressed in PP skin lesions, but this could not be confirmed in our patients. ACAT1 deficient mice develop severe skin xanthomas and abnormal accumulation of subcutaneous cholesterol, which suggests the importance of ACAT in maintaining cholesterol metabolism.⁸ Studies on the specific roles of ACAT-1, IL-6, and IL-8 in PP are lacking. In our study, all PP lesions were negative for ACAT1, implying that the null hypothesis is probably not true.

Differential diagnoses like confluent and reticulated papillomatosis, contact dermatitis, urticaria, erythema multiforme, dermatitis herpetiformis, and medication-induced rashes should be excluded, since the progression of PP in three stages is typical and biopsy can easily diagnose PP.

More research is necessary for understanding the mechanism of PP including the role of genetics, and the causal relevance of anecdotal associations. The rarity of PP makes it difficult to perform large-scale studies, which are warranted for its deeper understanding. Owing to the small sample size, we failed to conduct a stratified analysis of the diet. Because of the retrospective study design, we could not collect data on urine ketone levels, nor could we analyse the relationship between ketones and PP.

We conclude that PP is easily misdiagnosed. IL-6 plays an important role in PP skin lesions, but ACAT1 may not be involved in its pathogenesis.

Ethical approval: This study was approved by the Ethics Committee of Shandong Provincial Institute of Dermatology and Venereology and was conducted according to the principles of the Declaration of Helsinki. The approve date was on Sep12, 2020 and the approval No. is 20200912KYKTKS003.

Declaration of patient consent: The authors certify that they have obtained all appropriate patient consent.

Financial support and sponsorship: This work was funded by the National Natural Science Foundation of China (81903230), Shandong Provincial Medical and Health Science and Technology Development Plan (202004120262).

Conflicts of interest: There are no conflicts of interest.

Use of artificial intelligence (AI)-assisted technology for manuscript preparation: The authors confirm that there was no use of artificial intelligence (AI)-assisted technology for assisting in the writing or editing of the manuscript and no images were manipulated using AI.

Yongxia Liu, Jinghui Li¹, Guizhi Zhou, Jianwen Wang, Xuechao Chen, Shengli Chen, Xianmei Lu, Qing Yang¹, Na Wang¹

Departments of Pathology, ¹Dermatology, Hospital for Skin Diseases, Shandong First Medical University, Jinan, Shandong, China.

Corresponding author:

Dr. Na Wang,

Department of Dermatology, Hospital for Skin Diseases, Shandong First Medical University, Jinan, Shandong Province, P.R. China. kathy1112.hi@163.com

References

- Lu PH, Hui RC, Yang LC, Yang CH, Chung WH. Prurigo pigmentosa: A clinicopathological study and analysis of associated factors. Int J Dermatol 2011;50:36–43.
- Böer A, Misago N, Wolter M, Kiryu H, Wang XD, Ackerman AB. Prurigo pigmentosa: A distinctive inflammatory disease of the skin. Am J Dermatopathol 2003;25:117–29.
- Goudarzi A. The recent insights into the function of ACAT1: A possible anti-cancer therapeutic target. Life Sci 2019;232:116592.
- Sato Y, Watanabe R, Uchiyama N, Ozawa N, Takahashi Y, Shirai R, et al. Inhibitory effects of vasostatin-1 against atherogenesis. Clin Sci (Lond) 2018;132:2493–507.
- Shahrigharahkoshan S, AlHalees Z, Pehr K. Ketogenic diet-induced prurigo pigmentosa: Arising association. Int J Dermatol 2022;61:779–82.
- Xu M, Wu N, Du Q, Zhou Z, Deng D, Liu Y. Crisaborole: An emerging therapy for prurigo pigmentosa. J Eur Acad Dermatol Venereol 2022;36:e441–e443.
- Jang MS, Suh KS, Kwon DI, Jung JH, Seong SH, Lee KH, et al. Successful treatment with narrowband ultraviolet B phototherapy in prurigo pigmentosa. J Eur Acad Dermatol Venereol 2021;35:e796–e798.
- Dove DE, Su YR, Swift LL, Linton MF, Fazio S. ACAT1 deficiency increases cholesterol synthesis in mouse peritoneal macrophages. Atherosclerosis 2006;186:267–74.