

Acute graft rejection following bilateral cadaveric hand transplant

Dear Editor,

A 31-year-old man presented with diffuse raised scaly lesions and oedema on the transplanted limbs for a month, five years after a bilateral cadaveric hand transplant. His post-transplant immunosuppressive regimen, consisting of oral prednisolone, tacrolimus, and mycophenolate mofetil (MMF), was compromised by multiple lapses in adherence over several months and irregular follow-up. Cutaneous examination revealed multiple violaceous papules and plaques with diffuse scaling, along with well-to-ill-defined keratotic plaques on bilateral palms [Figure 1a]. All fingernails were dystrophic with haemorrhagic crusting over the fingertips. Dermoscopy of skin lesions revealed Wickham's striae with intervening areas of normal skin [Figure 1b]. A forearm biopsy revealed hyperkeratosis, acanthosis, apoptotic keratinocytes, lymphocyte exocytosis, and basal vacuolar degeneration. In addition, there was a band-like lichenoid infiltrate of lymphocytes and eosinophils at the dermo-epidermal junction [Figures 2a and 2b] and perivascular and peri-adnexal regions, as well as squamous metaplasia of eccrine ducts. Immunohistochemistry was

strongly positive for CD3+ [Figure 2c] and CD8+ in the inflammatory infiltrate, weakly positive for CD4+, negative for CD20+ [Figure 2d], and non-contributory for C4d+. The severity of allograft rejection was classified as Grade 3 based on histological findings. The findings indicated acute graft rejection due to immunosuppression noncompliance, which resolved with pulse intravenous methylprednisolone (500 mg) twice daily for three days, after which he was maintained on tacrolimus, 1 mg in the morning and 0.5 mg at night, along with MMF 1 g twice daily [Figure 3].

Hand transplantation, especially using cadaveric donors, has emerged as a viable option for patients with upper limb loss. However, acute graft rejection poses a substantial risk, potentially compromising graft survival and function. Acute graft rejection involves immune-mediated damage to the transplanted tissue. The skin is particularly vulnerable due to its immunogenic properties, which makes detecting and managing rejection crucial. It typically occurs within weeks to months post-transplantation and is characterised by T-cell and antibody-mediated responses against donor antigens. Outcomes from hand transplants performed worldwide

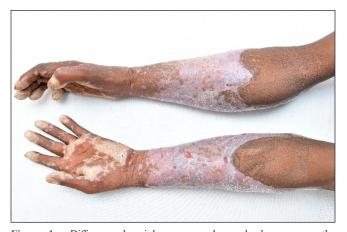

Figure 1a: Diffuse scaly violaceous papules and plaques over the transplanted area involving the bilateral forearm and palms.

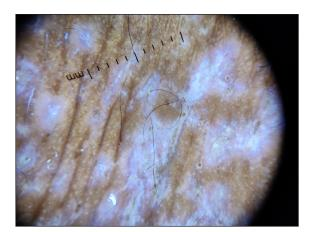

Figure 1b: Dermoscopy (DL4, 10× magnification, polarised mode) of violaceous papules on the forearm revealed Wickham's striae characterised by fine, whitish reticular lines.

How to cite this article: Ramar SY, Logamoorthy R, Srinivas BH, Chandrashekar L. Acute graft rejection following bilateral cadaveric hand transplant. Indian J Dermatol Venereol Leprol. doi: 10.25259/IJDVL 71 2025

Received: January, 2025 Accepted: February, 2025 Epub Ahead of Print: April, 2025

DOI: 10.25259/IJDVL 71 2025

This is an open-access article distributed under the terms of the Creative Commons Attribution-Non Commercial-Share Alike 4.0 License, which allows others to remix, transform, and build upon the work non-commercially, as long as the author is credited and the new creations are licensed under the identical terms.

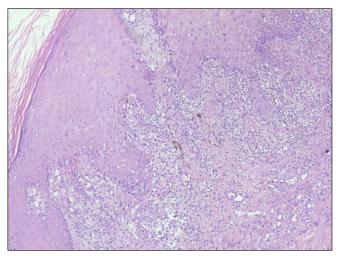

Figure 2a: Section shows hyperkeratosis of the epidermis with interface dermatitis at the dermo-epidermal junction (Haematoxylin & eosin, 100x).

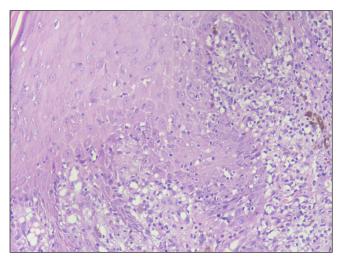

Figure 2b: Basal cell vacuolation and lymphocytic infiltrate at the dermoepidermal junction (Haematoxylin and eosin, 400x).



Figure 2c: Positive immunohistochemical staining for CD3, highlighting the dermal infiltrate of T-lymphocytes (40x).

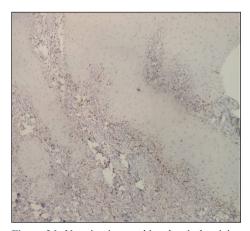

Figure 2d: Negative immunohistochemical staining for CD20, indicating the absence of B-lymphocytes within the infiltrate (40x).

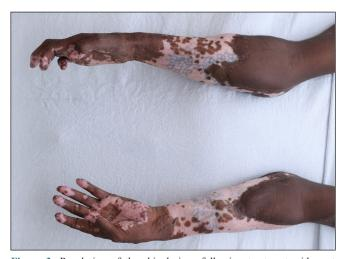

Figure 3: Resolution of the skin lesions following treatment with post inflammatory pigmentation.

showed that acute skin rejection typically affects the dorsal and volar areas of the forearm and wrist. This involvement can be either patchy and localised or diffuse and uniform. The contributing groups have collectively observed a total of 34 rejection episodes in patients transplanted at their respective centers.²⁻⁵ The skin's high immunogenicity, due to potent antigen-presenting cells like Langerhans cells and keratinocytes, contributes to this high incidence. The visible nature of hand transplants facilitates early detection and frequent biopsies, leading to a higher reported incidence of acute rejection compared to other organ transplants. In addition to classical rejection, some patients experienced an atypical form of rejection characterised by a desquamative palmar rash and nail dystrophy. This novel rejection pattern was associated with mechanical stress to the palms, potentially triggering and sustaining an immune response.^{6,7} In conclusion, acute graft rejection remains a formidable challenge in hand transplantation, necessitating vigilant monitoring and proactive management strategies. Our case underscores the consequences of non-compliance with immunosuppressive therapy and emphasises the need for comprehensive patient care to ensure long-term graft survival and functional outcomes. Further research into the mechanisms underlying atypical rejection patterns and tailored therapeutic approaches is essential for improving patient outcomes in hand transplantation.

Declaration of patient consent: The authors certify that they have obtained all appropriate patient consent.

Financial support and sponsorship: Nil.

Conflicts of interest: There are no conflicts of interest.

Use of artificial intelligence (AI)-assisted technology for manuscript preparation: The authors confirm that there was no use of artificial intelligence (AI)-assisted technology for assisting in the writing or editing of the manuscript and no images were manipulated using AI.

Sree Yazhini Ramar¹, Ramamoorthy Logamoorthy¹, Bheemanathi Hanuman Srinivas², Laxmisha Chandrashekar¹

Departments of ¹Dermatology, and ²Pathology, Jawaharlal Institute of Postgraduate Medical Education & Research, Puducherry, India

Corresponding author:

Dr. Laxmisha Chandrashekar, Department of Dermatology, Jawaharlal Institute of Postgraduate Medical Education & Research, Puducherry, India. laxmishac@gmail.com

References

- 1. Siemionow M. Face, upper extremity, and concomitant transplantation: Evolution of a discipline. Transplantation 2012;93:105-11.
- Lanzetta M, Petruzzo P, Margreiter R, Dubernard JM, Schuind F, Breidenbach W, et al. The international registry on hand and composite tissue transplantation. Transplantation 2005;79:1210-4.
- Jones JW, Gruber SA, Barker JH, Breidenbach WC. Successful hand transplantation—one-year follow-up. N Engl J Med 2000;343:468-73.
- Schneeberger S, Ninkovic M, Piza-Katzer H, Gabl M, Hussl H, Rieger M, et al. Status 5 years after bilateral hand transplantation. Am J Transplant 2006;6:834-41.
- Schneeberger S, Ninkovic M, Gabl M, Ninkovic M, Hussl H, Rieger M, et al. First forearm transplantation: Outcome at 3 years. Am J Transplant 2007;7:1753-62.
- Wells MW, Rampazzo A, Papay F, Gharb BB. Two decades of hand transplantation: A systematic review of outcomes. Ann Plast Surg 2022;88:335-44.
- Schneeberger S, Gorantla VS, van Riet RP, Lanzetta M, Vereecken P, van Holder C, et al. Atypical acute rejection after hand transplantation. Am J Transplant 2008;8:688-96.