

# Successful treatment of capillary malformation with foam sclerotherapy

#### **Problem**

Capillary malformations are successfully treated with pulse dye laser (PDL) But as it is very expensive, most dermatology clinics/ institutes don't have it. PDL is out of reach for patients due to high cost per session and multiple sessions are generally required to treat vascular lesions. As a result, majority of the patients have to spend rest of their lives coping with psychological stress and cosmetic anxiety.

# **Solution**

To overcome this difficulty, we used a 3% polidocanol foam formulation as a sclerosing agent for the treatment of capillary malformation [Figure 1]. Polidocanol (synthetic detergent-like substance) disrupts endothelial vessels, causing clotting and inflammation, resulting in closure. It is efficacious, safe, and cost-effective. The preparation involved combining 2 mL of 3% polidocanol with air and 6 mL of sterile water using a 3-way cannula and a 10 mL syringe. The resulting solution was transferred into a 1 mL insulin syringe and intradermally

injected into the anaesthetised (2% lignocaine cream for 45 minutes) capillary malformation. After injecting 0.3 mL of the solution, the erythema blanches with an approximate size of 1-2 cm<sup>2</sup>, indicative of successful sclerosing of capillary vessels [Video 1]. Subsequently, injections were administered at 1–2 cm<sup>2</sup> intervals, totaling 4–6 mL of solution per session. Sessions were repeated every four weeks for three sessions, with no recurrence observed at two months follow-up post-treatment. The advantages of using 3% polidocanol as a sclerosing agent include its readily availability, costeffectiveness, and ease of administration with minimal side effects. There was a low risk of scarring, edema, pain, ulceration, thrombosis, and transient blindness with this modest dose of injection compared to the higher dose used in varicose vein treatment.<sup>1,2</sup> With its innovative technique of sclerotherapy coupled with its low cost, simplicity, and safety profile, it can yield results comparable to those of a laser [Figure 2, Video 1].

Video 1: "Demonstration of intralesional 3% polidocanol".

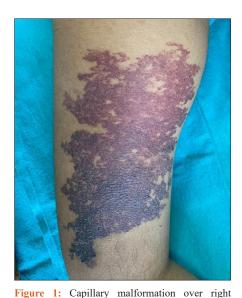

overgrowth arm.

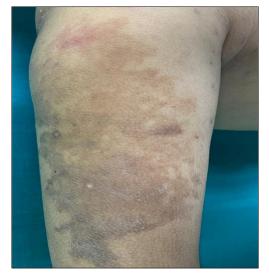

Figure 2: Hyperpigmentation after three sessions of foam sclerotherapy at a monthly interval.

**How to cite this article:** Paul D, Snehal A, Singh S. Successful treatment of capillary malformation with foam sclerotherapy. Indian J Dermatol Venereol Leprol. 2025;91:275-6. doi: 10.25259/IJDVL 170 2024

Received: February, 2024 Accepted: May, 2024 EPub Ahead of Print: July, 2024 Published: February, 2025

DOI: 10.25259/IJDVL 170 2024 PMID: 39152849 Video available on: https://doi.org/10.25259/IJDVL 170 2024

This is an open-access article distributed under the terms of the Creative Commons Attribution-Non Commercial-Share Alike 4.0 License, which allows others to remix, transform, and build upon the work non-commercially, as long as the author is credited and the new creations are licensed under the identical terms.

Declaration of patient consent: The authors certify that they have obtained all appropriate patient consent.

Financial support and sponsorship: Nil.

Conflicts of interest: There are no conflicts of interest.

Use of artificial intelligence (AI)-assisted technology for manuscript preparation: The authors confirm that there was no use of artificial intelligence (AI)-assisted technology for assisting in the writing or editing of the manuscript and no images were manipulated using AI.

# Debopriya Paul<sup>1</sup>, Aditi Snehal<sup>1</sup>, Suvesh Singh<sup>1</sup>

<sup>1</sup>Department of Dermatology and Venereology, All India Institute of Medical Sciences, Patna.

### Corresponding author:

Dr. Suvesh Singh, Department of Dermatology and Venereology, All India Institute of Medical Sciences, Patna. suveshsingh2658@gmail.com

# References

- Mishra M, Singh G, Gaur A, Tandon S, Singh A. Role of sclerotherapy in management of vascular malformation in the maxillofacial region: Our experience. Natl J Maxillofac Surg 2017;8:64–9.
- Li N, Li J, Huang M, Zhang X. Efficacy and safety of polidocanol in the treatment of varicose veins of lower extremities: A protocol for systematic review and meta-analysis. Medicine (Baltimore) 2021;100:e24500.