

Gaucher disease with severe congenital ichthyosiform erythroderma in two siblings

Dear Editor,

Gaucher disease (GD) is a rare, autosomal recessive, lysosomal disorder caused by the accumulation of glucosylceramides, resulting in diverse clinical presentations. We report two young Indian siblings with severe congenital ichthyosis and systemic complications related to type 2 GD.

A three-year-old child (patient 1) presented with peeling skin for 1-month of age, along with a history of seizures, fever, loose stools, decreased feeding and activity, frequent hospitalisations due to recurrent infections, multiple blood transfusions and failure to thrive. There was no history of collodion membrane at birth and consanguinity in the parents. The developmental milestones were delayed.

On general examination, the child had pallor, coarse facies, microcephaly, stunting and severe malnutrition. Cutaneous examination revealed ichthyosiform scaling, generalised desquamation and fissuring of skin over the whole body. Nails were thickened and dystrophic. Oral and genital mucosae were normal. Clinical examination suggested congenital ichthyosiform erythroderma (CIE) [Figures 1a and 1b].

Ophthalmological examination revealed ectropion and bilateral corneal opacities [Figure 1c]. Musculoskeletal examination revealed arthrogryposis, hypotonia and spasticity. The remaining systemic examination was normal. Hepatosplenomegaly was absent. The patient had reduced haemoglobin (4.8 g/dl) with normal liver/kidney function tests. Magnetic resonance imaging (MRI) of the brain showed

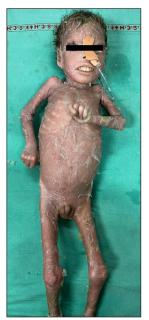

Figure 1a: Patient 1, Generalised ichthyosis with desquamation and fissuring and arthrogryposis.

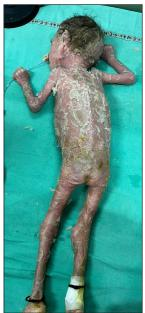

Figure 1b: Ichthyosiform, yellow-brown coarse scales with desquamation of skin over the back.

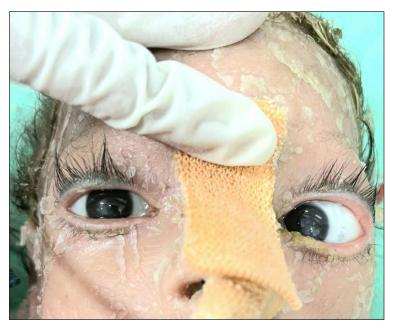

Figure 1c: Ectropion and visible corneal opacities in bilateral eyes.

How to cite this article: Mendiratta V, Bansal A, Jain A. Gaucher disease with severe congenital ichthyosiform erythroderma in two siblings. Indian J Dermatol Venereol Leprol. doi: 10.25259/IJDVL 1176 2024

Received: August, 2024 Accepted: December, 2024 Epub Ahead of Print: February, 2025

DOI: 10.25259/IJDVL_1176_2024

This is an open-access article distributed under the terms of the Creative Commons Attribution-Non Commercial-Share Alike 4.0 License, which allows others to remix, transform, and build upon the work non-commercially, as long as the author is credited and the new creations are licensed under the identical terms.

subacute haemorrhaging in bilateral ventricles along with pontocerebellar hypoplasia. Whole abdomen ultrasonography was unremarkable. Histopathological examination of the skin was consistent with CIE [Figure 2a, 2b]. Whole genomic sequencing of the patient's blood sample depicted heterozygous missense variation (c.1448T>C) in exon 10 of the glucocerebrosidase (GBA) gene that led to substitution from leucine to proline at codon 483 (p.Leu483Pro), likely pathogenic variant suggestive of GD.

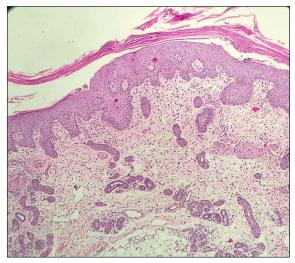

Figure 2a: Histopathological examination (Haematoxylin & eosin, $100\times$) shows hyperkeratosis and irregular acanthosis of the epidermis. Dermis shows mild perivascular lymphocytic infiltrate with melanin incontinence.

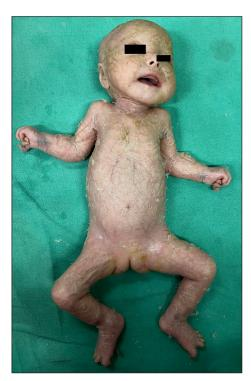

Figure 3a: Patient 2 – Generalised lamellar ichthyosis with fissuring of skin in folds, flexion contractures of upper and lower limbs, arthrogryposis and palmoplantar keratoderma.

The younger sibling of the above patient (patient 2), a three-month-old female, presented with similar cutaneous and systemic complaints since 1.5 months of age along with fever, cough, feeding difficulties and delayed developmental milestones. On general examination, pallor, microcephaly and severe stunting were evident. Cutaneous findings were similar to the elder child [Figures 3a and 3b]. Abdominal palpation revealed hepatomegaly 3 cm below and splenomegaly 2 cm below the respective costal margins. Musculoskeletal

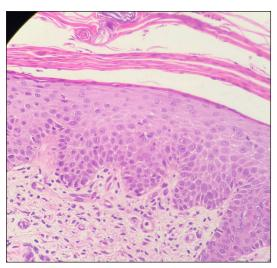

Figure 2b: Histopathological examination (Haematoxylin & eosin, 400×) shows lamellar hyperkeratosis with parakeratosis and exocytosis of neutrophils and lymphocytes.

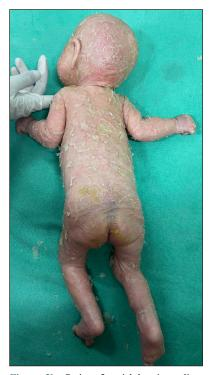

Figure 3b: Patient 2 – ichthyotic scaling, desquamation of skin over lower limbs.

examination revealed reduced power (MRC grading 3/5) in bilateral upper and lower limbs with hypotonia. The rest of the systemic examination was normal. Investigations revealed reduced haemoglobin (6.8 g/dl), raised total leucocyte count (26,000/mm³) and hypoproteinaemia. Other investigations were normal. The skin biopsy findings were consistent with CIE. The younger child expired after a few days due to aspiration pneumonia and the older sibling was started on treatment with systemic antibiotics, topical emollients and antibiotic ointments. Parents were advised genetic counselling for the disease.

GD is the most common lysosomal storage disorder resulting from deficiency of the GBA enzyme due to mutation of the GBA1 gene, located on chromosome 1 (1q21). There are three subsets of the disease. Type 1 GD is the non-neuronopathic form, while type 2 GD and type 3 GD are the neuronopathic forms. The phenotypes of GD are summarised in Table 1. Type 2 GD (acute, infantile form) is a rare sub-type of GD. It

usually appears within two years of age, progresses rapidly, and death may occur by 3-4 years of age.3 The perinatal lethal (PNL) form of type 2 GD Table 1 is associated with onset in-utero, extending to 3 months of age and may lead to death within 3 months. Our 2nd patient presented with similar findings. The non-perinatal lethal form of type 2 GD presents relatively late, till the age of two years with visceral and/or neurologic symptoms and microscopic skin changes (immature lamellar membranes), similar to our first patient.⁴ The individuals homozygous for GBA1 pathogenic variant c.1448T>C (p.Leu483Pro) (earlier known as L444P) present with severe disease and often with neurologic complications such as earlier onset and worsening of Parkinson's disease.² In the Indian spectrum, c.1448T>C is reportedly the most recurrent mutation, followed by D409H in patients of GD.5 The homozygosity for the complex allele L444P alongside E326 K mutation (c.1093G>A, exon 8) or heterozygosity for another allele such as P182L can be associated with severe PNL forms.6

	Table 1: Distinguishing	features of various clinical subsets of Gaucher disease	
	Type 1	Type 2	Type 3
Age of onset	10-20 years of age	Infant to early childhood (3–6 months of age)	Childhood/adolescence
Cutaneous manifestations	Diffuse pigmentation/tanning/ yellow-bronze pigmentation	Collodion baby/ichthyosis	Uncommon
Central nervous system involvement	Absent	Present	Present
Bone involvement	Present	Absent	Present
Hepatosplenomegaly	Present	Present	Present
Other features	Mucocutaneous bleeding (epistaxis/gingival bleeding/ menorrhagia) may be present.	Neck rigidity/opisthotonus, bulbar signs (swallowing difficulty), oculomotor paralysis (bilateral fixed strabismus). Perinatal lethal form: non-immune hydrops foetalis (dies in utero), pulmonary hypoplasia, pancytopenia, arthrogryposis, microcephaly, secondary progressive bulbar syndrome, dysmorphic facial features and severe neurological condition	Gradual cognitive regression, calcification of cardiac valves/aorta
Disease prognosis	Varies from mild to severe	Worst prognosis	Slowly progressive, becomes severe later in childhood.
Histology changes	No epidermal abnormality	Dense hyperkeratosis, epidermal hyperplasia, inflammatory infiltrate consisting of lymphocytes and histiocytes – localised to the superficial epidermis	No epidermal abnormality
Stratum corneum – glucosylceramide to ceramide ratio	No change from normal	Increased	No change from normal
Laboratory investigations			
1) Angiotensin-converting enzyme	Increased in plasma of affected patients		
2) Beta-glucocerebrosidase activity assay	Direct assessment of enzyme responsible for disease		
3) Bone marrow aspirate	Visualisation of Gaucher cells in bone marrow		
4) Haematological tests	Anaemia and thrombocytopenia – hallmark features		
5) Liver function test	Hepatic dysfunction related to liver infiltration is common		
Imaging-			
1) Ultrasonography abdomen	Hepatosplenomegaly, splenic infarcts		
2) X-ray findings	Lytic lesions, osteopenia, osteonecrosis, medullary infarcts, Erlenmeyer-flask deformity, endosteal scalloping.		
3) MRI Brain	Cerebral atrophy, dural thickening in cases with neuronal involvement.		

The PNL phenotypic type of GD is sporadic and has only been mentioned in a single case report by Aggarwal *et al.* from India, who found a heterozygous mutation of the RecNcil allele (missense mutation of three genes, namely, L444P, A456P and V460V) in both the parents of the foetus with gross intrauterine anomalies.⁷

This case report emphasises that severe ichthyosis in association with systemic complications may indicate GD. Genetic testing helps in the identification of this metabolic disorder and clears up the path for appropriate genetic counselling for future pregnancies.

Declaration of patient consent: The authors certify that they have obtained all appropriate patient consent.

Financial support and sponsorship: Nil.

Conflicts of interest: There are no conflicts of interest.

Use of artificial intelligence (AI)-assisted technology for manuscript preparation: The authors confirm that there was no use of artificial intelligence (AI)-assisted technology for assisting in the writing or editing of the manuscript and no images were manipulated using AI.

Vibhu Mendiratta¹, Aanchal Bansal¹, Ashna Jain¹

¹Department of Dermatology, Venereology and Leprosy, Lady Hardinge Medical College and Hospital, New Delhi, India.

> Corresponding author: Dr. Aanchal Bansal,

Department of Dermatology, Venereology and Leprosy, Lady Hardinge Medical College and Hospital, New Delhi, India. aanchal.bansal.ab125@gmail.com

Reference

- Castillon G, Chang SC, Moride Y. Global incidence and prevalence of Gaucher disease: A targeted literature review. J Clin Med 2022;12:85.
- Hughes DA, Pastores GM. Gaucher disease. In: Adam MP, Feldman J, Mirzaa GM, Pagon RA, Wallace SE, Amemiya A, editors. GeneReviews. Seattle (WA): University of Washington, Seattle; 1993–2024. Hughes DA, Pastores GM. Gaucher disease. In: Adam MP, Feldman J, Mirzaa GM, et al, GeneReviews®. Seattle (WA). University of Washington, Seattle. 2000:1993-2024.
- Mignot C, Gelot A, Bessières B, Daffos F, Voyer M, Menez F, et al. Perinatal-lethal Gaucher disease. Am J Med Genet A 2003;120A: 338-44.
- Gupta N, Oppenheim IM, Kauvar EF, Tayebi N, Sidransky E. Type 2 Gaucher disease: Phenotypic variation and genotypic heterogeneity. Blood Cells Mol Dis 2011;46:75-84.
- Bisariya V, Mistry PK, Liu J, Chaudhari MR, Gupta N, Kabra M. The mutation spectrum in Indian patients with Gaucher disease. Genome Biol 2011;12:P26.
- Chabás A, Gort L, Díaz-Font A, Montfort M, Santamaría R, Cidrás M, et al. Perinatal lethal phenotype with generalized ichthyosis in a type 2 Gaucher disease patient with the [L444P;E326K]/P182L genotype: Effect of the E326K change in neonatal and classic forms of the disease. Blood Cells Mol Dis 2005;35:253-8.
- Aggarwal S, Jain SJ, Bhowmik AD, Tandon A, Dalal A. Molecular studies on parents after autopsy identify recombinant GBA gene in a case of Gaucher disease with ichthyosis phenotype. Am J Med Genet A 2015;67:2858-60.