Mingwang Zhang, Jian Li, Xiaofang Zhou, Lian Zhang, Huan Wang, Zhifang Zhai

Department of Dermatology, Southwest Hospital, Army Medical University, Chongqing, China

Corresponding authors:

Dr. Huan Wang and Zhifang Zhai, Department of Dermatology, Southwest Hospital, Army Medical University, Chongqing, China. wanghuan20061228@163com and zhaizf1004@163.com

References

- 1. Bardach H. Perforating lichen nitidus. J Cutan Pathol 1981;8:111-6.
- Banse-Kupin L, Morales A, Kleinsmith DA. Perforating lichen nitidus. J Am Acad Dermatol 1983;9:452–6.
- Itami A, Ando I, Kukita A. Perforating lichen nitidus. Int J Dermatol 1994;33:382–4.
- Yoon TY, Kim JW, Kim MK. Two cases of perforating lichen nitidus. J Dermatol 2006;33:278–80.
- 5. Arrue I, Arregui MA, Saracibar N, Soloeta R. [Perforating lichen nitidus on an atypical site]. Actas Dermosifiliogr 2009;100:429–31.

- Vijaya B, Manjunath GV. Perforating lichen nitidus. Indian J Pathol Microbiol 2010;53:162–3.
- Zussman J, Smart CN. Perforating lichen nitidus. Am J Dermatopathol 2015;37:406–8.
- ZHANG Qian LY, LI Chun-ying. Palm perforated type of lichen nitidus. J Clin Dermatol 2015;44:231–2.
- Martinez-Mera C, Herrero-Moyano M, Capusan TM, Urquía Renke A, Sánchez-Pérez J. Dermoscopy of a perforating lichen nitidus. Australas J Dermatol 2018;59:61–2.
- LeWitt T, Quan VL, Yazdan P, Zhou XA. Perforating lichen nitidus. JAAD case reports 2021;8:4–8.
- Li X-Q, Chen X, Li B, Du J, Hong Y-S, Zhang J-Z, et al. Dermoscopy of perforating lichen nitidus: A case report. Chin Med J (Engl) 2020;133:2135–6.
- Qian G, Wang H, Wu J, Meng Z, Xiao C. Different dermoscopic patterns of palmoplantar and nonpalmoplantar lichen nitidus. J Am Acad Dermatol 2015;73:e101–e103.
- Dai H, Jiang H-Y, Xu A-E. In vivo reflectance confocal microscopy for evaluating seborrheic keratosis, verruca plana, syringoma and lichen nitidus. Skin Res Technol 2021;27:272–6.
- Shah H, Tiwary AK, Kumar P. Transepidermal elimination: Historical evolution, pathogenesis and nosology. Indian J Dermatol Venereol Leprol 2018;84:753–7.

Dermoscopic and in vivo reflectance confocal microscopic features of endogenous ochronosis

Dear Editor,

Endogenous ochronosis (EO) is a rare hereditary metabolic disease caused by the decreased activity of the enzyme, homogentisate 1,2 dioxygenase. Bluish-grey discoloration of the skin and mucosa is typically seen in this disorder.¹ The features of ochronosis by in vivo reflectance confocal microscopy (RCM) have scarcely been reported and that too, in only the exogenous type. The present case demonstrates the clinical features, dermoscopic findings, RCM findings and the response to the treatment in a case of EO. We were unable to find any previous reports of RCM features of EO.

A 49-year-old male presented with pigmented skin lesions on his ears and pain and limitation of movement in both knees since five years. There was no history of intake of systemic drugs or topical medications. There were bluish-grey nodules seen on both the auricles [Figures 1a and 1b] and yellowishbrown discoloration of the conjunctivae [Figures 1c and 1d]. The left knee was swollen and had a limited range of motion [Figure 1e]. The magnetic resonance imaging and X-ray of the knee revealed osteophytic degenerative changes [Figure 1f]. Liver and kidney function tests, complete blood count, and rheumatoid factor were within normal limits. ANA was positive at a titer of 1/160. The patient's urine darkened after two hours of exposure to the air. The level of homogentisic acid detected in urine or blood could not be evaluated for technical reasons. The homozygous mutation was detected in the HGD gene (exon 10, c.731_749del p.Thr244ArgfsTer30). Renal or cardiovascular involvement was not detected.

Dermoscopic examination of the ear lesions revealed a homogeneous brown to grey-blue pigmentation and linear vessels on a pinkish background [Figure 2a and 2b]. On reflectance confocal microscopy (Vivascope 3000; CALIBER ID, Rochester, NY, USA), the epidermis exhibited a normal honeycombed pattern with inflammatory and dendritic cells. The dermo-epidermal junction had a normal ridged pattern with normal-edged papillae. The dermis had hypo-refractile irregular, disorganised dark areas of different shapes and sizes [Figures 3a and 3b]. There were thin irregular collagen fibres with increased inflammatory cells and vessels between these dark areas. There were no atypical cells.

How to cite this article: Ulusoy FD, Yaman B, Ceylan C, Karaarslan I. Dermoscopic and in vivo reflectance confocal microscopic features of endogenous ochronosis. Indian J Dermatol Venereol Leprol. 2024;90:646-9. doi: 10.25259/IJDVL_935_2022

Received: October, 2022 Accepted: June, 2022 EPub Ahead of Print: July, 2023 Published: August, 2024

DOI: 10.25259/IJDVL_935_2022 **PMID:** 37609733

This is an open-access article distributed under the terms of the Creative Commons Attribution-Non Commercial-Share Alike 4.0 License, which allows others to remix, tweak, and build upon the work non-commercially, as long as the author is credited and the new creations are licensed under the identical terms.

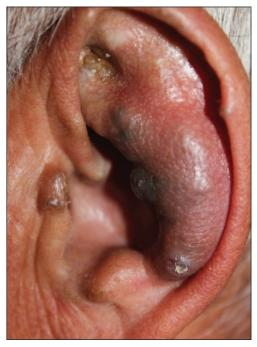

Figure 1a: Bluish-grey nodular lesions on the left auricle.

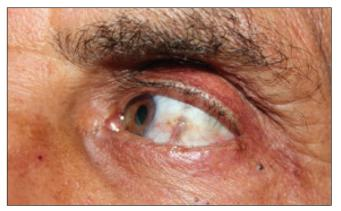

Figure 1c: Yellow-brown discoloration in left conjunctiva.

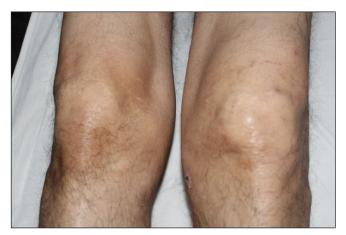

Figure 1e: Swelling of the left knee joint.

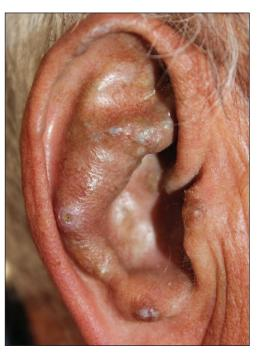

Figure 1b: Bluish-grey nodular lesions on the right auricle.

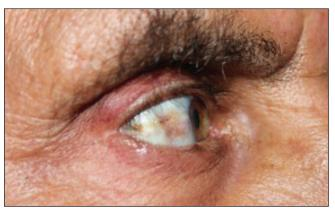

Figure 1d: Yellow-brown discoloration in right conjunctiva.

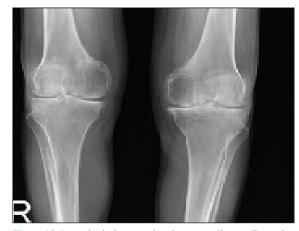

Figure 1f: Osteophytic degenerative changes on direct radiography.

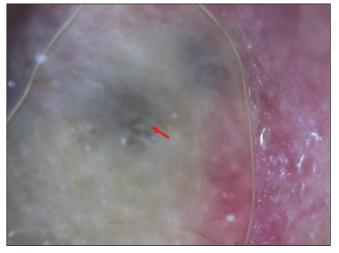

Figure 2a: Homogeneous brown to grey-blue pigmentation (red arrow) (Dermlite DL4, polarised light).

Histopathological examination revealed both small and large, numerous, yellowish brown, oval to round amorphous acellular substances (ochre pigment) in the reticular dermis along with increased vascularization and inflammatory cell infiltrates. Small amorphous deposits were seen very close to the flattened epidermis in some areas [Figures 3c and 3d]. A-low protein diet and nitisinone treatment (30 mg/day) were given. No progression was seen during the ensuing six-month period.

Dermoscopic findings of EO have been reported in only two cases, which included pseudo-network and partial occlusion of the follicular openings on the face and bluish-grey and white globular areas on the acral region.^{1,2} In the present

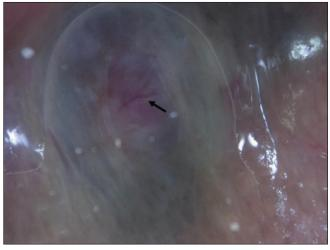

Figure 2b: Linear vessels on the pinkish background (black arrow) (Dermlite DL4, polarised light).

case, homogeneous brown to blue-grey pigmentation and linear vessels on a pinkish background were the dermoscopic features on the ears.

Evaluating only the superficial layers of the skin including the superficial dermis may be a major limitation of RCM in cases of EO with deep deposits. However, it may be possible to demonstrate deposits close to the surface. This possibility has been shown clearly in the present case; ochre pigment was observed as hypo-refractile, irregular, disorganized dark areas with different shapes and sizes at the dermal level on RCM. In the literature, available data on RCM findings of ochronosis are based on observations in some cases of exogenous ochronosis. In exogenous ochronosis, brown-grey

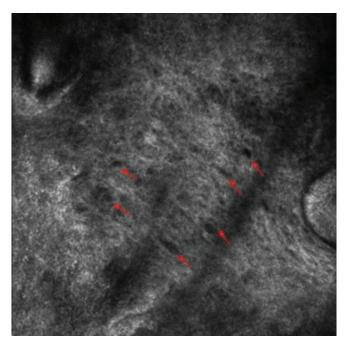

Figure 3a: Oval dark spaces between irregular collagen fibers at lower magnification (red arrow).

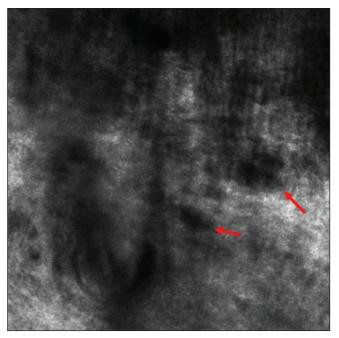

Figure 3b: Oval dark spaces between irregular collagen fibers at higher magnification (red arrow).

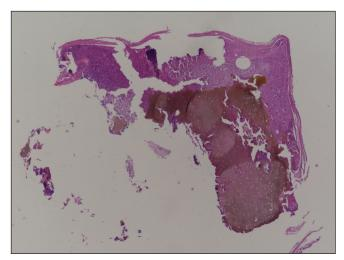

Figure 3c: Yellowish brown amorphous material in the dermis; increased vascularity and inflammatory cell infiltrates (H&E, 40x).

reticulated macules with grey-black coarse spots are seen on the skin, most commonly on the malar regions of the patients treated for melasma with topical hydroquinone.³ In these cases, the accumulation is expected to be small and superficial.⁴⁻⁷ Dark, well-defined, round-to-oval and bananashaped spaces in the papillary and middle dermis were the reported features on RCM.⁴⁻⁶

Dermoscopy and RCM are particularly important in considering the clinical differential diagnoses of bluish-grey nodularlesions. Inthiscase, themultiple symmetrical lesions on the ears suggest a possible diagnosis of EO. The differential diagnosis of a single bluish-grey nodule may include, besides EO, nodular melanoma, melanoma metastasis, blue nevus, pigmented basal cell carcinoma, and skin appendageal tumors. With the typical dermoscopic findings, it may be possible to differentiate between these entities. However, in a solitary lesion of EO, the diagnosis of ochronosis could be more convincing by demonstrating the deposits in the dermis and excluding the differentials demonstrating atypical cells.

In conclusion, RCM may be helpful in the diagnosis of EO with very superficial deposits, as seen in the present case. However, it must be noted that RCM findings should be taken in tandem with the suggestive clinical features and the diagnosis still needs to be confirmed by histopathology.

Declaration of patient consent: The authors certify that they have obtained all appropriate patient consent.

Financial support and sponsorship: Nil.

Conflicts of interest: There are no conflicts of interest.

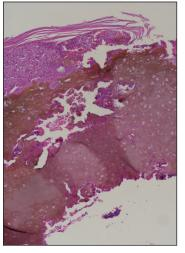

Figure 3d: Yellowish brown amorphous material in the dermis; increased vascularity and inflammatory cell infiltrates (H&E, 100x).

Fatmagul Dirican Ulusoy, Banu Yaman¹, Can Ceylan², Isil Karaarslan²

Mardin Educational and Research Hospital Dermatology Clinic, Mardin, Turkey, ¹Departments of Dermatology, ²Pathology, Medical Faculty, Ege University, Izmir, Turkey

Corresponding author:

Dr. Fatmagul Dirican Ulusoy, Department of Dermatology, Mardin Educational and Research Hospital Dermatology Clinic, Mardin, Turkey. fgdirican@hotmail.com

References

- Ankad BS, Reshme AS, Nikam BP. Endogenous ochronosis: A dermoscopic view. Int J Dermatol 2019;58:e175–e178.
- Sánchez-Martínez EM, García-Briz MI, Moneva-Léniz LM, Gegúndez-Hernández H, Pose-Lapausa P, Mateu-Puchades A. Endogenous ochronosis: When clinical suspicion prevails over histopathology. *Dermatol Online J* 2019;25:13030/qt5q2763pj.
- Bhattar PA, Zawar VP, Godse KV, Patil SP, Nadkarni NJ, Gautam MM. Exogenous ochronosis. *Indian J Dermatol* 2015;60:537–43.
- Gil I, Segura S, Martínez-Escala E, Lloreta J, Puig S, Vélez M, et al. Dermoscopic and reflectance confocal microscopic features of exogenous ochronosis. Arch Dermatol 2010;146:1021–5.
- 5. Cinotti E, Labeille B, Douchet C, Cambazard F, Perrot JL; groupe imagerie cutanée non invasive de la Société française de dermatologie. Apport de la dermoscopie et de la microscopie confocale par réflectance dans le diagnostic d'ochronose exogène [Role of dermoscopy and reflectance confocal microscopy as an aid in the diagnosis of exogenous ochronosis]. Ann Dermatol Venereol 2016;143:318–20.
- Constantin MM, Bucur S, Serban DE, Caruntu C, Orzan OA, Constantin T. Dermoscopic and laser confocal features of an exogenous ochronosis case. *G Ital Dermatol Venereol* 2020;155:367–8.
- Kulandaisamy S, Thappa DM, Gupta D. Exogenous ochronosis in melasma: A study from South India. *Pigment International* 2014;1:17–22.