### Declaration of patient consent

The authors certify that they have obtained all appropriate patient consent.

Financial support and sponsorship

Nil.

### Conflict of interest

There are no conflicts of interest.

## Ankang Gu, Junqing Jiang<sup>1</sup>, Faku Ma, Litao Zhang<sup>1</sup>

Departments of Pathology, 'Dermatology, Tianjin Academy of Traditional Chinese Medicine Affiliated Hospital, Tianjin, China.

> Corresponding author: Prof. Litao Zhang,

Department of Dermatology, Tianjin Academy of Traditional Chinese

Medicine Affiliated Hospital, Tianjin, China, zhanglitao@medmail.com.cn

### References

- Gu W, Miller S, Chiu CY. Clinical metagenomic next-generation sequencing for pathogen detection. Annu Rev Pathol 2019;14:319–38. 10.1146/annurev-pathmechdis-012418-012751
- Holden IK, Kehrer M, Andersen AB, Wejse C, Svensson E, Johansen IS. Mycobacterium marinum infections in Denmark from 2004 to 2017: A retrospective study of incidence, patient characteristics, treatment regimens and outcome. Sci Rep 2018;8:6738.
- Aubry A, Chosidow O, Caumes E, Robert J, Cambau E. Sixty-three cases of Mycobacterium marinum infection: Clinical features, treatment, and antibiotic susceptibility of causative isolates. Arch Intern Med 2002;162:1746–52.
- Aubry A, Mougari F, Reibel F, Cambau E. Mycobacterium marinum. Microbiol Spectr 2017;5
- Huang J, Jiang E, Yang D, Wei J, Zhao M, Feng J, et al. Metagenomic next-generation sequencing versus traditional pathogen detection in the diagnosis of peripheral pulmonary infectious lesions. Infect Drug Resist 2020;13:567–76.

# Comparison of oral itraconazole given for two days plus topical tacrolimus versus topical tacrolimus for maintenance treatment of seborrheic dermatitis in Vietnam

Dear Editor,

The efficacy of a combined treatment with topical tacrolimus and oral itraconazole has not been investigated in Vietnamese patients with moderate or severe seborrheic dermatitis. In this study, we assessed the effectiveness of a combination therapy with oral itraconazole and topical tacrolimus in the treatment of moderate or severe seborrheic dermatitis. Then we compared the effectiveness of two maintenance therapies in patients who did or did not receive additional maintenance treatment with oral itraconazole from week 5.

The sample size was calculated using World Health Organization's formula for comparative studies, assuming that the rate of complete or good improvement in the group who did and did not receive maintenance therapy with oral itraconazole is 90 and 50%, respectively. In order to obtain 80% power at 0.05 level of significance, a sample size of 62 patients was required. The inclusion criteria included a diagnosis of moderate to severe seborrheic dermatitis and

age ≥18 years. Exclusion criteria included prior treatment (2-week topical and 4-week systemic treatment) for seborrheic dermatitis and allergy to oral itraconazole or tacrolimus.

In the first week, all 62 patients were treated with oral itraconazole (200 mg/day) (Figure 1). At week 5, the patients were randomly allocated to two groups by assigning equal number of ballots to each group and drawing a ballot for each patient. Group 1 underwent maintenance therapy with oral itraconazole (200 mg/day for the first two days of the next three months) while group 2 did not. Throughout the study, all patients in the two groups were treated with topical tacrolimus once at night daily or once at night twice weekly if the symptoms improved. They were also instructed to use a shampoo containing a nonsteroidal anti-inflammatory agent with anti-fungal properties and moisturizer.

Four clinical parameters, i.e., erythema, scaling, burning and itching were assessed using the 4-point Shemer scale<sup>2</sup> where 0 = absent, 1 = mild, 2 = moderate, 3 = severe. The total

How to cite this article: Do HTT, Le TV, Kanekura T. Comparison of oral itraconazole given for two days plus topical tacrolimus versus topical tacrolimus for maintenance treatment of seborrheic dermatitis in Vietnam. Indian J Dermatol Venereol Leprol 2023;89:748-50

Received: March, 2022 Accepted: November, 2022 EPub Ahead of Print: March, 2023 Published: August, 2023

DOI: 10.25259/IJDVL\_319\_2022 PMID: 37067129

This is an open-access article distributed under the terms of the Creative Commons Attribution-Non Commercial-Share Alike 4.0 License, which allows others to remix, transform, and build upon the work non-commercially, as long as the author is credited and the new creations are licensed under the identical terms.

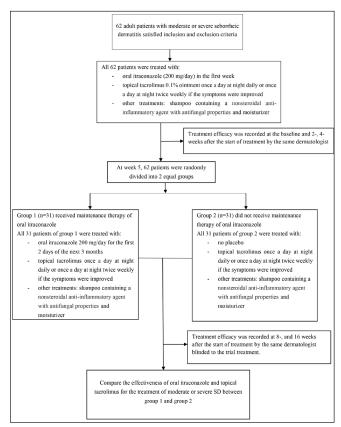

Figure 1: Study flowchart

score for the four parameters ranged from 0 to 12. A total score of at least 5 was required for a diagnosis of moderate to severe seborrheic dermatitis. Clinical improvement was recorded as complete (score = 0), good (score 1 or 2), moderate (score 3 or 4), and none (score 5 or higher). Recurrence was recorded when the total score of the four parameters rose twice as high as the total score obtained after the first two weeks of treatment. Statistical analysis was performed using Stata 20.0 statistical software.

This study was approved by the ethics committee of the National Hospital of Dermatology and Venereology and Hanoi Medical University. Prior informed consent was obtained from all participants.

At two and four weeks after the start of treatment with oral itraconazole and topical tacrolimus, all 62 patients experienced improvement in seborrheic dermatitis which was statistically significant. Their mean total score for erythema, scaling, burning and itching fell from 7.44 at the baseline to 1.76 after two weeks and 1.79 after four weeks. At two weeks, seven patients had improved completely, 44 showed good and 11 patients, moderate improvement. After our 4-week initial treatment, eight patients achieved complete, 40 patients good and 14 patients experienced moderate improvement [Figure 2]. Treatment did not fail to show response in any of the 62 patients.

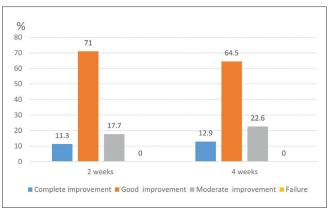

Figure 2: Clinical improvement after 2- and 4-week initial treatment with oral itraconazole and topical tacrolimus

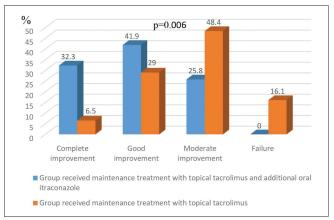

Figure 3: The effectiveness of 2 maintenance therapies seen after 8 weeks

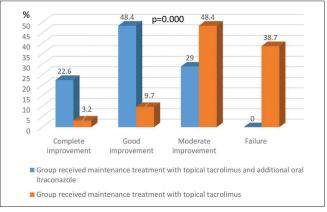

Figure 4: The effectiveness of 2 maintenance therapies seen after 16 weeks

At eight weeks, of the 31 group 1 patients, 10 showed complete and 13 good improvement; among group 2, only two improved completely and nine experienced good improvement. Treatment for eight weeks failed in five group 2 patients; all group 1 patients responded. The inter-group difference was statistically significant (P = 0.006) [Figure 3].

At 16 weeks also, the inter-group differences were statistically significant (P < 0.001) [Figure 4].

Among group 1, four patients (12.9%) experienced seborrheic dermatitis recurrence at eight weeks; eight (25.8%) did after week 16. The recurrence rates in group 1 were significantly lower than in group 2 where 13 (41.9%) and 22 patients (71%) suffered recurrence at 8- and 16 weeks, respectively. The inter-group difference was significant (P = 0.021 at 8 weeks and P < 0.001 at 16 weeks).

Unlike previous studies, the present study was a comparative one. Though investigations to identify *Malassezia* spores in the skin lesions were conducted in all patients at baseline, they were not repeated at all evaluation times and hence were not included in the analysis, which was a limitation.

In conclusion, initial treatment with topical tacrolimus and oral itraconazole was beneficial in adult patients with moderate to severe seborrheic dermatitis. Subsequent maintenance therapy with topical tacrolimus and oral itraconazole helped to ameliorate the severity of seborrheic dermatitis and reduced the seborrheic dermatitis recurrence rate.

#### Declaration of patient consent

The authors certify that they have obtained all appropriate patient consent.

# Financial support and sponsorship

Nil

### **Conflict of interest**

There are no conflicts of interest.

### Hien Thi Thu Do, Trung Van Le<sup>1</sup>, Takuro Kanekura<sup>1</sup>

Department of General Planning, Hanoi, Vietnam, <sup>1</sup>Department of Dermatology, Kagoshima University Graduate School of Medical and Dental, Kagoshima, Japan.

### Corresponding author:

Dr. Hien Thi Thu Do, National Hospital of Dermatology and Venereology, Hanoi, Vietnam. hienphuonglinh@yahoo.com,

### References

- Ghodsi SZ, Abbas Z, Abedeni R. Efficacy of oral itraconazole in the treatment and relapse prevention of moderate to severe seborrheic dermatitis: A randomized, placebo-controlled trial. Am J Clin Dermatol 2015;16:431–7.
- Shemer A, Kaplan B, Nathansohn N, Grunwald MH, Amichai B, Trau H. Treatment of moderate to severe facial seborrheic dermatitis with itraconazole: An open non-comparative study. Isr Med Assoc J 2008;10:417–8.