Brief Report

Clinico-epidemiological characteristics and longterm surgical outcome of basal cell carcinoma treated with standard excision in patients of skin of colour: A retrospective study from Northern India

Keshavamurthy Vinay¹, Hitaishi Mehta¹, Debajyoti Chatterjee², Ashwini Reddy³, Sejal Jain¹, Tarun Narang¹, Sunil Dogra¹

Departments of ¹Dermatology, Venereology and Leprology, ²Histopathology, and ³Anaesthesia and Intensive Care, Post Graduate Institute of Medical Education and Research, Chandigarh, India

Abstract

Background: There is scant data on basal cell carcinoma (BCC) in Indian patients. This retrospective study was conducted to explore epidemiology, risk factors, clinical and pathological aspects, and long-term treatment outcomes of BCC in a cohort of North Indian patients.

Methods: Data about patients registered in the dermatosurgery clinic between 01 January 2017 and 31 December 2022 with a confirmed diagnosis of BCC was collected.

Results: Among the 83 patients, 56.6% were females, and the median age was 62 years (6–85 years). Most patients (81.9%) had a single BCC lesion, resulting in a total of 126 assessed lesions. The median size of BCC at presentation was 1.90 cm, with nodular BCC being the most common histopathological subtype (39.7%). Head and neck region involvement was observed in 82.5% of patients, with the malar region, nose, and periorbital region being the most commonly affected sites. Pigmentation was clinically evident in 45.2% of cases. Surgical excision was the primary treatment modality (71.1% of patients). The median follow-up duration was 40 months (6–57 months). Recurrence occurred in five patients, with a longer disease-free survival period observed in the surgically treated group (55.58 \pm 0.98 months) compared to patients treated with medical or destructive therapies (43.6 \pm 3.482 months) (p = 0.003).

Limitations: Include retrospective study design, potential for incomplete data, selection bias, relatively small sample size and short duration follow-up to know the recurrences.

Conclusion: The data from this hospital-based study indicated a slight predilection for females among North Indian patients with BCC, with most cases occurring during their seventh decade of life. The condition commonly occurred on sun-exposed areas such as the malar region and nose, with a high percentage of pigmented lesions. Recurrence following surgical excision was rare, and overall treatment outcomes were favourable.

Key words: Basal cell carcinoma (BCC), skin of colour, treatment outcomes, surgical excision, Mohs micrographic surgery.

Introduction

Basal cell carcinoma (BCC) is the most common cutaneous malignancy worldwide, accounting for nearly 80% of all

non-melanoma skin cancers.¹ While they have low metastatic potential, BCCs are locally invasive. Risk factors include radiation exposure, human papillomavirus infections,

How to cite this article: Vinay K, Mehta H, Chatterjee D, Reddy A, Jain S, Narang T, *et al.* Clinico-epidemiological characteristics and long-term surgical outcome of basal cell carcinoma treated with standard excision in patients of skin of colour: A retrospective study from Northern India. Indian J Dermatol Venereol Leprol. 2025;91:210-6. doi: 10.25259/IJDVL_717_2023

Corresponding author: Dr. Sunil Dogra, Department of Dermatology, Venereology and Leprology, Post Graduate Institute of Medical Education and Research, Chandigarh, India. sundogra@hotmail.com

Received: July, 2023 Accepted: December, 2023 EPub Ahead of Print: June, 2024 Published: February, 2025

DOI: 10.25259/IJDVL_717_2023 **PMID:** 39152878

This is an open-access article distributed under the terms of the Creative Commons Attribution-Non Commercial-Share Alike 4.0 License, which allows others to remix, transform, and build upon the work non-commercially, as long as the author is credited and the new creations are licensed under the identical terms.

immunosuppression, and genetic predisposition.² BCCs are more common in older individuals and often affect men more than women.³

A skin biopsy is essential to confirm the diagnosis, although dermoscopy can aid in clinical diagnosis.⁴ Most primary BCCs are managed with surgical excision. Destructive measures and topical treatments are alternatives for low-risk patients or when surgery is impractical.⁵ Prognosis is excellent with low recurrence rates, but regular follow-up is vital. Around 50% of recurrences appear within 2 years and 80% within 5 years post-treatment.⁶

Incidence rates of BCC are rising in Caucasians and Asians alike.^{7–9} Aggressive subtypes are rising, highlighting the need for early diagnosis.¹⁰ Most BCC literature concentrates on phototypes I and II, which are common in Caucasians. However, BCC in the skin of colour often presents differently, being pigmented and prone to misdiagnosis, which requires a high index of suspicion among clinicians.¹¹

While prior Indian studies have covered BCC demographics and clinical features, data on long-term follow-up and treatment outcomes are lacking.^{12–15} This retrospective study aimed to investigate the epidemiology, risk factors, clinical and pathological aspects, and treatment outcomes of BCC in North Indian patients.

Methods

This retrospective study, conducted at a North Indian tertiary care centre, focused on patients diagnosed with BCC at the dermatosurgery clinic from January 1, 2017, to December 31, 2022. Inclusion criteria comprised a confirmed clinical and histopathological diagnosis of BCC, along with the availability of detailed clinical history, dermoscopic features, and histopathology findings. Demographic parameters (age, gender, Fitzpatrick skin type) and potential risk factors (chemical exposures, genodermatoses, smoking, personal/family history of skin cancers, use of photoprotective measures, comorbidities, and prior treatments) were systematically collected.

Clinical examination recorded details about BCC lesions, including location, size, number, and morphology. Treatment modalities, such as standard surgical excision, Mohs micrographic surgery, topical agents (5-fluorouracil, imiquimod), curettage, and radiofrequency ablation, were chosen based on clinical features, risk assessment, and patient preferences. Surgical options were provided for patients fit for surgery, with Mohs micrographic surgery preferred in sensitive areas or cases with aggressive subtypes or recurrence. Patients with multiple lesions or compromised health were directed toward topical or locally destructive therapies.

We adhered to evidence-based guidelines for BCC management. Histopathological and dermoscopic findings were extracted from records. Only participants with complete details were included, excluding those with missing data. For follow-up, we specifically considered patients with a minimum follow-up duration of 6 months. Patients were

informed about potential BCC recurrence and encouraged to report any symptoms promptly, even if they occurred between scheduled follow-up visits conducted every 6 months.

We employed SPSS version 23 for data analysis, expressing qualitative data as percentages and quantitative data as medians and ranges. Pairwise comparisons utilised Chi-square or Fisher's exact test for qualitative data and Mann–Whitney U test for skewed quantitative data. Analyses were two-sided with p = 0.05 significance. Survival analysis used Kaplan–Meier curves and the Cox proportional hazards regression model assessed predictor variables' impact on recurrence risk.

Results

Population demographics and risk factors

Out of 83 confirmed cases, 47 (56.6%) were females. The median age was 62 years (6–85). Nearly one-third were in their seventh decade of life. Median age at presentation showed no statistically significant gender difference (p = 0.865). Mean (SD) symptom duration was 46.6 (51.3) months (1–360) and was similar for males and females (p = 1.00). Excluding the patient with oculocutaneous albinism, all patients were Fitzpatrick skin types III, IV, or V. Table 1 presents an overview of the demographic characteristics of the study population, encompassing associated genodermatoses, comorbidities, and diverse risk factors.

Clinical, dermoscopic, and histopathologic characteristics

The majority (81.9%) had a single lesion, while 15 had multiple lesions, including six with genodermatoses and one who was a liver transplant recipient on immunosuppressants. Table 2 summarises the clinical details of the study population. In total, 126 lesions were assessed. The median size at presentation was 1.90 cm (0.2 cm-7 cm). Patients with lesions exceeding 2 cm had a significantly longer median duration of illness (48.0 (60.0) vs 24.0 (49.5) months, p = 0.048). Among 126 examined lesions, 104 (82.5%) were present on the head and neck. The most common site of involvement was the malar region, with right and left cheeks [Table 3]. Pigmentation was clinically evident in 57/126 patients (45.2%). The most common dermoscopic features observed were crusting (n = 71, 56.3%), arborising telangiectasias (n = 69, 54.7%), and blue-grey dots (n = 65, 51.5%) [Table 4].¹¹ Of the 88 lesions for which clinicohistopathological typing could be done, the most common subtype was nodular BCC in 35 patients (39.7%). Other observed clinico-histopathological variants included nodulocystic (n = 21, 23.8%), micronodular (n = 17, 19.3%), superficial (n = 7, $(n = 1)^{-1}$ 7.95%), basosquamous (n = 6, 6.8%), morpheaform BCC (n =1, 1.14%) and infiltrative BCC (n = 1, 1.14%).

Management, complications, and long-term follow-up

Modes of management included surgical excision in 59 patients (71.1%, [Figure 1]) and Mohs micrographic surgery in four patients (4.8%, [Figure 2]). Six patients received

Table 1: Baseline characteristics of the study population

Characteristics	Value			
Total confirmed cases	83			
Females (%)	47 (56.6%)			
Median age in years (Range)	62 (6-85)			
Mean (SD) symptom duration in months (Range)	46.6 (51.3) (1–360)			
Genodermatoses (%)	8 (9.6%)			
- Xeroderma pigmentosum	5			
- Gorlin syndrome	2			
- Albinism	1			
- Epidermodysplasia verruciformis	1			
Common comorbidities				
- Hypertension	17			
- Diabetes	16			
Prior malignancies				
- Squamous cell carcinomas	2			
- Laryngeal carcinoma	1			
- Hepatocellular carcinoma	1			
Concurrent premalignant lesions				
- Bowen's disease	2			
- Actinic keratosis	1			
Fitzpatrick skin types				
- III, IV or V	All patients (excluding albinism)			
Photoprotective measures (%)	8 (9.6%)			
Risk factors				
- Smoking	6 (7.2%)			
- Family history of BCC	3 (3.6%)			
- Exposure to ionising radiation	2 (2.4%)			
- Iatrogenic immunosuppression	1 (1.2%)			
Regular daily outdoor activities (%)	Around 70%			

SD: Standard deviation

Table 2: Lesiona	l characteristics	of included	patients
------------------	-------------------	-------------	----------

	letteristics of included patients				
Lesion Characteristics	Details				
Number of lesions	126				
Clinically evident pigmentation	57/126 patients (45.2%)				
Lesion margins	Rolled: 72 (57.1%), raised: 48 (38.1%) and depressed: 6 (4.7%)				
Lesion surface	Ulcerated: 46 (36.5%), crusted: 44 (34.9%), smooth: 14 (11.1%), telangiectatic: 9 (7.1%), verrucous: 7 (5.5%) and gritty: 6 (4.8%)				
Lesion size (Median)	1.90 cm (Interquartile range (IQR): 1.82 cm)				
Lesion size range	0.2 cm-7 cm				
Symptoms	Asymptomatic: 58 patients (69.9%), bleeding: 21 patients (25.3%) and pain: 8 patients (9.6%)				
Recurrent lesions	5 patients (3.97%)				
Treatment of recurrent lesions	Surgical treatment: 2 patients, electrosurgery: 1 patient, topical 5-Fluorouracil: 1 patient, radiotherapy: 1 patient				
Duration of illness (Median)	Exceeding 2 cm: 48.0 (60.0) months, not exceeding 2 cm: 24.0 (49.5) months, p = 0.048				

Table 3: Distribution of basal cell carcinomas as per site
--

Site	Number of lesions (n = 126)
Malar region	33 (26.1%)
Nose	26 (20.6%)
Periocular	11 (8.7%)
Periauricular	10 (7.9%)
Forehead	7 (5.5%)
Temple	5 (3.9%)
Chin	5 (3.9%)
Neck	5 (3.9%)
Scalp	2 (1.6%)
Lip	2 (1.6%)
Other (trunk and limbs)	20 (15.8%)

Table 4: Dormatosco	pic features of the study population
Table 4. Der matusco	pic reatures of the study population

Dermoscopic changes		Number of lesions (n = 126)		
Surface	Scaling/crusting	71 (56.3%)		
changes	Ulceration	51 (40.4%)		
	Erosions	38 (30.1%)		
Pigmentary	Blue-grey dots	65 (51.5%)		
changes	Blue-white veil	62 (49.2%)		
	Maple leaf-like areas	59 (46.8%)		
	Blue-grey globules	53 (42.1%)		
	Spoke wheel areas	8 (6.3%)		
Regression structures	Yellow-white structureless areas	31 (24.6%)		
	Short white streaks	15 (11.9%)		
Vascular	Arborising vessels	69 (54.7%)		
changes	Linear telangiectasias	41 (32.5%)		
	Hairpin vessels	10 (7.9%)		
	Glomerular vessels	14 (11.1%)		
Special signs	Adherent fibre sign	27 (21.4%)		
	Rainbow effect	34 (26.9%)		

topical therapy, including 5-fluorouracil (n = 5, 7.2%) and imiquimod (n = 1,1.2%). Radiofrequency ablation and curettage were employed in two patients each (2.4%). Three patients denied intervention, and seven patients were referred to the oculoplastic/plastic surgery department for management. Surgical excision was performed with a margin of 3–4 mm and reconstruction was performed by various methods including primary closure (n = 26, 44.1%), advancement flap (n = 15, 25.4% [Figures 1 and 2]), rotation flap (n = 8, 13.5%, [Figures 3 and 4]), transposition flap (n = 6, 10.2%, [Figure 5]) and bilobed flap (n = 4, 6.7%). Shortterm complications included local site infection (n = 8), wound gaping (n = 6) and flap necrosis (n = 2). Over the long term, two patients developed hypertrophic scarring.

Of the 70 patients with available follow-up (median: 40 months, range: 6–57 months), five (7.1%) had recurrences, comprising two surgical excision patients, two treated with 5-fluorouracil, and one with curettage [Table 5]. An additional

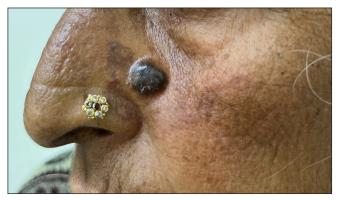

Figure 1a: A case of nodular pigmented basal cell carcinoma over the lateral wall of the nose.

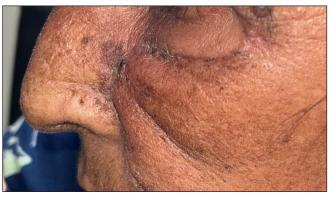

Figure 1b: Post-operative clinical photographs after standard surgical excision and advancement flap.

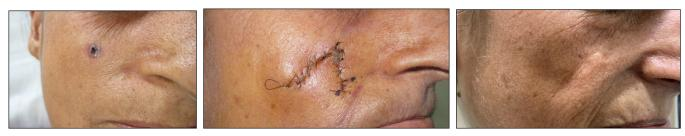

Figure 2a: A clinical case illustrating the Figure 2b: Post-operative image taken at 7 days after the Figure 2c: A photograph captured 8 weeks postmanagement of basal cell carcinoma on the surgical procedure. cheek using surgical excision followed by advancement flap.

surgery, demonstrating a well-healed but slightly depressed scar.

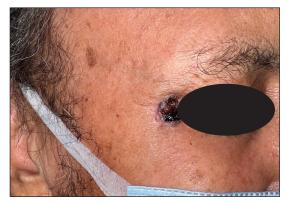

Figure 3a: A case of micro-nodular basal cell carcinoma over the lateral margin of the eye showing an ulcerative surface and beaded margin.

7.1% developed new BCCs at different sites, which included two who also had xeroderma pigmentosum. Three patients died, one from lung cancer, another from erythroderma secondary to pityriasis rubra pilaris, and the third from multiorgan failure.

Among surgical excision patients (n = 59), follow-up data was available for 49 (median: 40 months, range: 6-57 months). Of these, 45 remained recurrence-free, two experienced site-specific recurrences and two died of causes unrelated to the disease or intervention. Mohs micrographic surgery patients (n = 4) had no recurrences but had shorter follow-up (median: 9.5 months, range: 8-10 months). Mean diseasefree survival favoured surgery (55.58 \pm 0.98 months) over

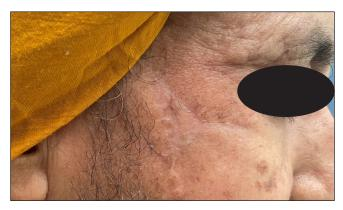

Figure 3b: Post-treatment photographs after Mohs micrographic surgery and rotational flap.

medical or destructive therapies $(43.6 \pm 3.482 \text{ months}, p =$ 0.003, [Figure 6]). The medical/destructive group however had more patients with multiple lesions (p = 0.003) and associated genodermatoses (p < 0.001).

We used Cox proportional hazards regression to assess the impact of various factors on recurrence risk. None of these variables, including age (HR: 0.97, p = 0.219), gender (HR: 0.39, p = 0.388), lesion duration (HR: 0.99, p = 0.822), size (HR: 5.27, p = 0.197), number (HR: 1.28, p = 0.844) and treatment type (medical/destructive or surgical) (HR: 0.19, p = 0.263), were statistically significant. This suggests their limited influence on recurrence risk, possibly due to the small number of recurrences observed.

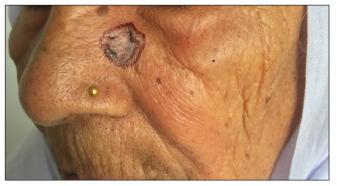

Figure 4a: Clinical presentation of basal cell carcinoma on the medial cheek of an elderly woman.

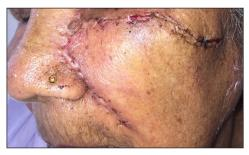

Figure 4c: Post-operative images captured at approximately 7 days post-surgery, revealing a healthy suture line.

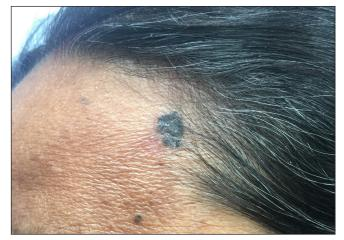

Figure 5a: A case of basal cell carcinoma over the scalp margin.

Discussion

BCC has seen rising incidence due to factors like an ageing population, increased sun exposure, and lifestyle changes. Asian BCC tends to differ from the Western type with lower incidence, older age at first lesion, fewer total lesions, and more pigmented lesions.¹⁶⁻¹⁸

In our study population, the age and gender distribution aligned with prior Indian studies.^{11–15} BCC was most common in the seventh decade of life, with only three patients younger than 20, all having Xeroderma pigmentosum (XP). A female

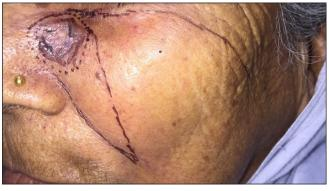

Figure 4b: Pre-operative surgical markings delineating excision margins and flap reconstruction plans.

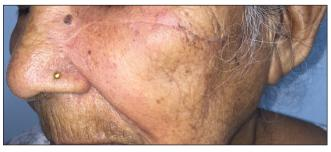

Figure 4d: Follow-up images obtained after 8 weeks, demonstrating a wellhealed, thin, linear scar.

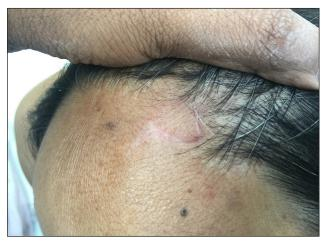

Figure 5b: Post-operative photographs after surgical excision and rhomboid flap.

predominance was noted, possibly due to intermittent sun exposure. The infrequent use of sun protection measures in our study highlights the need for enhanced sun safety awareness and education.¹⁹

Our results show that BCC primarily affects the cheeks, followed by the nose and periorbital region, consistent with prior studies from India, Korea, and Japan.^{11,20,21} Nodular BCC was the predominant subtype in patients with darker skin phototypes, in line with prior research on BCC in this population.^{11,15,18}

S. no.	Age in years/ gender	Duration of disease at presentation in months	Risk factor(s)	Site of lesion	Size of lesion (in cm)	Clinico- histological subtype	Initial management	Time to recurrence (in months)	Management of recurrent lesion
1.	21/M	7	Xeroderma pigmentosum, recurrent lesion	Temple	0.5 × 0.5	Basosquamous	Surgical excision with primary closure	46	Re-excision
2.	47/F	48	None	Chin	3×2	Micronodular	Surgical excision with advancement flap	40	Denied intervention
3.	47/F	12	Epidermodysplasia verruciformis	Nose	4×3	Superficial	Topical 5-fluorouracil	26	Denied intervention
4.	65/M	36	Photo damage, including multiple actinic keratoses	Pre-auricular	5×2	Nodulocystic	Topical 5-fluorouracil	32	Surgical excision
5.	6/M	2	Xeroderma pigmentosum	Malar	1×1	Nodular	Curettage	42	Surgical excision

Table 5: Characteristics of patients who experienced a recurrence of basal cell carcinoma during follow-up

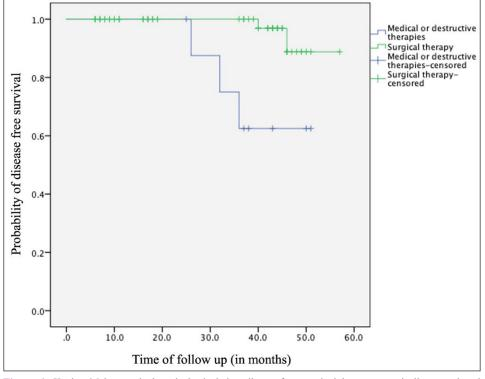

Figure 6: Kaplan–Meier survival analysis depicting disease-free survival between surgically treated and medically/destructively treated patients over the follow-up duration.

In a systematic review examining dermoscopy in BCC cases, pigment structures were observed in only 36% of the cases.²² In our study, focusing on phototypes III, IV, and V, over half the patients exhibited pigment structures, with clinical pigmentation observed in 45.2% of cases, aligning with prior research in Asian populations with consistent presence of pigment structures.^{11,23} Pigment structures enhance the sensitivity and specificity of dermoscopy in pigmented BCC cases.²⁴ Further, pigmented BCCs have a lower risk of recurrence following surgical excision since the tumour margins are better delineated.²⁵

During follow-up, five of seventy patients developed new BCCs at different sites, including two XP patients. The recurrence of primary lesions was observed in five cases, including two that managed with surgical excision. Notably, patients experiencing a recurrence of lesions had high risk factors, including lesions on H areas [high risk for recurrence: "mask areas" of face (central face, eyelids, eyebrows, periorbital, nose, lips, chin, mandible, preauricular and postauricular skin/sulci, ear, temple), genitalia, hands and feet], basosquamous histopathological subtypes, or prior recurrence [Table 3].

Strengths of this study include extensive data collection, robust inclusion criteria, utilisation of dermoscopy and histopathology for accurate diagnosis, and availability of follow-up information.

Limitations

Limitations include retrospective study design, potential for incomplete data, selection bias, and relatively small sample size. Follow-up duration was short, however, as nearly twothirds of recurrences are evident in the first 3 years after the intervention, a significant proportion of recurrences was likely to be recorded.

Conclusion

The lack of sun protection and delayed attention highlight the need for heightened awareness of BCC among individuals with darker skin tones. Treatment outcomes are positive, with rare recurrences in the absence of high-risk factors. Vigilant follow-up is crucial, particularly for those with prior malignancies or sun exposure. Surgical excision remains the primary treatment, with customisation based on lesion characteristics recommended. Patients with genodermatoses or immunosuppression require specialised care.

Ethical approval: Given that this study was a retrospective chart review during which we anonymized patient data at the point of collection, a waiver of consent from the institutional ethics committee was sought.

Declaration of patient consent: The authors certify that they have obtained all appropriate patient consent.

Financial support and sponsorship: Nil.

Conflicts of interest: There are no conflicts of interest.

Use of artificial intelligence (AI)-assisted technology for manuscript preparation: The authors confirm that there was no use of artificial intelligence (AI)-assisted technology for assisting in the writing or editing of the manuscript and no images were manipulated using AI.

References

- American Cancer Society. Key statistics for basal and squamous cell skin cancers. 2019. Accessed May 18, 2023.
- Hoban PR, Ramachandran S, Strange RC. Environment, phenotype and genetics: risk factors associated with BCC of the skin. Expert Rev Anticancer Ther 2002;2:570–9.
- Wu S, Han J, Li WQ, Li T, Qureshi AA. Basal-cell carcinoma incidence and associated risk factors in U.S. women and men. Am J Epidemiol 2013;178:890–7.
- Ungureanu L, Cosgarea I, Şenilă S, Vasilovici A. Role of Dermoscopy in the assessment of basal cell carcinoma. Front Med (Lausanne) 2021;8:718855.
- Peris K, Fargnoli MC, Garbe C, Kaufmann RPD, Bastholt L, Seguin NB, *et al.* Diagnosis and treatment of basal cell carcinoma: European consensus based interdisciplinary guidelines. Eur J Cancer. 2019;118:10–34.
- Rowe DE, Carroll RJ, Day CL, Jr. Long-term recurrence rates in previously untreated (primary) basal cell carcinoma: implications for patient follow-up. J Dermatol Surg Oncol 1989;15:315–28.
- Hannuksela-Svahn A, Pukkala E, Karvonen J. Basal cell skin carcinoma and other nonmelanoma skin cancers in Finland from 1956 through 1995. Arch Dermatol 1999;135:781–6.

- Rosso S, Joris F, Zanetti R. Risk of basal and squamous cell carcinomas of the skin in Sion, Switzerland: A case-control study. Tumori 1999;85:435–42.
- Sng J, Koh D, Siong WC, Choo TB. Skin cancer trends among Asians living in Singapore from 1968 to 2006. J Am Acad Dermatol 2009;61:426–32.
- Wrone DA, Swetter SM, Egbert BM, Smoller BR, Khavari PA. Increased proportion of aggressive-growth basal cell carcinoma in the veterans affairs population of palo alto, California. J Am Acad Dermatol 1996;35:907–10.
- Vinay K, Ankad BS, Narayan RV, Chatterjee D, Bhat YJ, Neema S, *et al.* A multicentric study on dermoscopic patterns and clinical-dermoscopichistological correlates of basal cell carcinoma in Indian skin. Clin Exp Dermatol 2022;47:1982–90.
- Jain C, Garg N, Singh S, Chattopadhyay S. Basal cell carcinomaclinico-pathological study in Eastern India in correlation with different risk factors. Indian J Pathol Microbiol 2022;65:869–72.
- Kumar S, Mahajan BB, Kaur S, Yadav A, Singh N, Singh A. A study of Basal cell carcinoma in South asians for risk factor and clinicopathological characterization: a hospital based study. J Skin Cancer 2014;2014:173582.
- Raina R, Mahajan V, Bodh T, Chander B, Chandel S, Mehta K. Basal cell carcinoma: A 6-year clinicopathological study from the Sub-Himalayan Region of North India. CHRISMED J Health Res 2019;6:254–8.
- Malhotra P, Singh A, Ramesh V. Basal cell carcinoma in the North Indian population: clinicopathologic review and immunohistochemical analysis. Indian J Dermatol Venereol Leprol 2011;77:328–30.
- Moore MG, Bennett RG. Basal cell carcinoma in asians: a retrospective analysis of ten patients. J Skin Cancer 2012;2012:741397.
- Ahluwalia J, Hadjicharalambous E, Mehregan D. Basal cell carcinoma in skin of color. J Drugs Dermatol 2012;11:484–6.
- 18. Tan ES, Ee M, Shen L, Chua H, Chan YH, Tan SH. Basal cell carcinoma in Singapore: a prospective study on epidemiology and clinicopathological characteristics with a secondary comparative analysis between Singaporean Chinese and Caucasian patients. Australas J Dermatol 2015;56:175–9.
- Menezes N, Guedes R, Moreira A, Mota G, Baptista A. Basal cell carcinoma--epidemiology from 269 cases. J Eur Acad Dermatol Venereol 2010;24:1359–60.
- Oda T, Kato H, Watanabe S, Morita A. Facial site distribution of basal cell carcinoma in Japanese. Exp Dermatol 2019;28:69–71.
- Choi JH, Kim YJ, Kim H, Nam SH, Choi YW. Distribution of basal cell carcinoma and squamous cell carcinoma by facial esthetic unit. Arch Plast Surg 2013;40:387–91.
- Reiter O, Mimouni I, Dusza S, Halpern AC, Leshem YA, Marghoob AA. Dermoscopic features of basal cell carcinoma and its subtypes: A systematic review. J Am Acad Dermatol 2021;85:653–64.
- Mae K, Tsuboi R, Irisawa R, Sato T, Fukushima N, Harada K. Recent reductions in the size of facial pigmented basal cell carcinoma at diagnosis and the surgical margin: A retrospective and comparative study. J Dermatol 2021;48:661–6.
- Reiter O, Mimouni I, Gdalevich M, Marghoob AA, Levi A, Hodak E, et al. The diagnostic accuracy of dermoscopy for basal cell carcinoma: A systematic review and meta-analysis. J Am Acad Dermatol 2019;80:1380–8.
- 25. Moon HR, Park TJ, Ro KW, Ryu HJ, Seo SH, Son SW, et al. Pigmentation of basal cell carcinoma is inversely associated with tumor aggressiveness in Asian patients. J Am Acad Dermatol 2019;80: 1755–7.