

Dermoscopic cues of Paget disease: A series of three cases

Dear Editor,

Paget disease (PD) is an intraepithelial adenocarcinoma, which develops over the nipple-areola complex (NAC), and has a high association with underlying breast cancer.^{1,2} PD can have classical and pigmented variants. The available dermoscopic literature has laid more emphasis on the pigmented variant and very few authors have described the dermoscopy of the classical variant.¹⁻³ We hereby describe the dermoscopic features of three cases of classical Paget disease.

The 1st patient, a 75-year-old-woman presented with a sixmonth history of a slow-growing erythematous proliferative plaque over the right NAC associated with mild pain and discharge. Examination revealed a 1 cm × 0.5 cm well-defined firm erythematous moist plaque with surface crusting [Figure 1a]. There were no palpable lymph nodes. Dermoscopy of the lesion revealed pink background, yellow and white scales, dotted vessels, linear vessels, blood spots and chrysalis-like structures, brown peppering [Figure 1b]. Histopathology showed intraepidermal collection of malignant cells with large pale cells with eosinophilic cytoplasm and prominent nuclei (Paget cells), which formed duct-like nests in the basal and supra-basal layers [Figure 1c]. Immunohistochemistry (IHC) was positive for CK7 (cytokeratin 7) and epithelial membrane antigen (EMA) and negative for CK20. A diagnosis of Paget disease of the nipple was made, and subsequent work up for underlying malignancy, including mammography and MRI (magnetic resonance imaging) of the breast was performed and was normal.

The 2nd patient, a 67-year-old woman presented with a ninemonth history of proliferative plaque over the right NAC associated with pain and tightness over the area. Examination revealed a 2 cm × 3 cm well-defined firm brown plaque tethered to the nipple distorting its morphology [Figure 2a]. No other skin lesions or palpable lymph nodes were noted elsewhere on the body. Dermoscopy showed yellowish-white scales, a pink-orange background, large polymorphous vessels, yellow and white scales, blood spots, chrysalis-like structure and diffuse brown pigmentation in the periphery [Figure 2b]. Histopathology was suggestive of Paget disease with large pale cells with eosinophilic cytoplasm and prominent nuclei (Paget cells) forming duct-like nests in the basal and suprabasal layers. Prominent collagen bundles could be seen in the dermis [Figure 2c] The patient was diagnosed with Paget

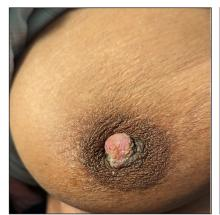

crusting over right NAC.

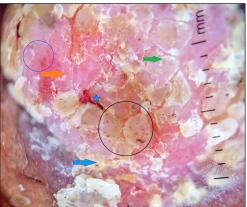

Figure 1a: Clinical image showing a well- Figure 1b: Dermoscopy (DermLite DL4, polarised, 10x) Figure 1c: Histopathological examination defined firm erythematous plaque with surface showing a pinkish-orange background, yellow scales (Haematoxylin & eosin, 10x) showing (blue arrow) and white scales (green arrow), dotted vessels intraepidermal collection of malignant cells. (blue circle), blood spots (blue star), brown peppering (black circle), chrysalis like structure (orange arrow).

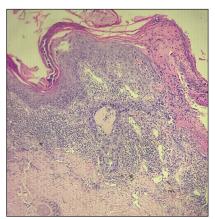

How to cite this article: Oberoi B, Tripathy DM, Neema S, Ranjan E, Chand S, Goel S. Dermoscopic cues of Paget disease: A series of three cases. Indian J Dermatol Venereol Leprol. doi: 10.25259/IJDVL 199 2024

Received: February, 2024 Accepted: November, 2024 Epub Ahead of Print: April, 2025

DOI: 10.25259/IJDVL 199 2024

This is an open-access article distributed under the terms of the Creative Commons Attribution-Non Commercial-Share Alike 4.0 License, which allows others to remix, transform, and build upon the work non-commercially, as long as the author is credited and the new creations are licensed under the identical terms. Oberoi, et al. Dermoscopy of Paget disease

disease of the nipple without any evidence of underlying breast malignancy.

Our 3rd patient was a 54-year-old woman with mildly itchy lesions on the right nipple [Figure 3a], Dermoscopy of the lesion showed a pink-orange background, yellow and white scales, linear vessels, brown peppering and chrysalislike structures [Figure 3b]. Patient was later diagnosed as Paget disease with histopathology showing paget's cells with abundant pale cytoplasm and phagocytosed melanin seen inside and around the cells [Figure 3c]. There was no underlying malignancy in the breast.

Paget disease of the nipple is a relatively rare malignancy originating from the apocrine duct-derived epithelial cells. Any dermoscopic features which can help clinch the diagnosis need to be reported. Dermoscopy of the lesion was found to show irregular linear vessels in the early stage and large polymorphous vessels in a later stage (as per our cases); however, a study with a larger sample size needs to be carried out to confirm this finding. Multiple blue-grey dots (peppering) corresponding to melanophages in the papillary dermis were seen in our cases, which were previously reported as well.² Shiny white streaks or chrysalis-like structures were seen, which have been described as common features of Paget disease⁴ and represent new or remodelled collagen bundles.² Similar chrysalis-like structures can be seen in dermoscopy of dermatofibroma, scars, basal cell carcinoma, pyogenic granuloma, spitz naevus and melanoma.4 A case-control study comprising of 22 cases and 43 controls concluded that amongst non-pigmented lesions, pink structureless areas, white lines, erosion/ulceration and white scales served as predictors of PD.5 The NAC can develop a multitude of lesions which need to be differentiated from Paget disease. Dermoscopic findings of various conditions have been summarised in Table 1.4,6

Paget disease of the nipple has varied presentations and can be difficult to diagnose in early stages. Dermoscopy can aid

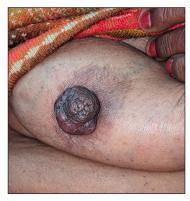

to the nipple distorting the morphology.

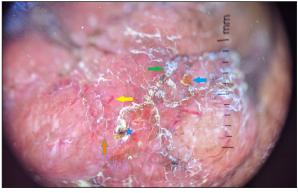

Figure 2a: Clinical image showing a Figure 2b: Dermoscopy (DermLite DL4, polarised, 10x) showing Figure 2c: Histopathological examination well-defined firm brown plaque tethered pinkish-orange background, yellow scale (blue arrow) and white (Haematoxylin & eosin, 40x) showing large scale (green arrow), linear vessels (yellow arrow), blood spots (blue pale cells with eosinophilic cytoplasm and star), chrysalis-like structure (orange arrow).

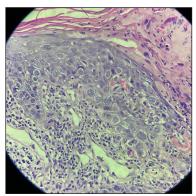

prominent nuclei (Paget cells) forming duct-like nests in the basal and supra-basal layers. Prominent collagen bundles could be seen in the dermis.

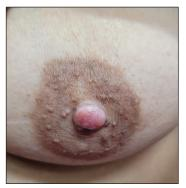

Figure 3a: Clinical image showing an erythematous scaly plaque over NAC.

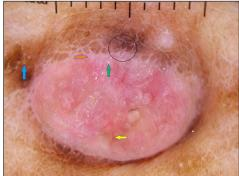

Figure 3b: Dermoscopy (DermLite DL4, polarised, 10x) showing pinkish-orange background, yellow scales (blue arrow), white scales (green arrow), linear vessels (yellow arrow), brown peppering (black circle) chrysalis-like structure (orange arrow).

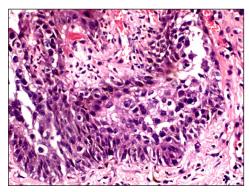

Histopathological (Haematoxylin & eosin, 40x) confirming Paget's cells with abundant pale cytoplasm and phagocytosed melanin seen inside and around the cells. The cells have large irregular nuclei with prominent nucleoli and vague gland formation is noted. Here, too, the prominent collagen bundles can be seen.

Oberoi, et al. Dermoscopy of Paget disease

Nipple lesions	Epithelial/follicular pattern	Pigment pattern	Vascular pattern	Lesion-specific features
Eczema	Yellowish-white crust	Faint pink background	Dotted/patchy/comma-like/linear vessels	
Bowen's disease	Surface scales/ hyperkeratosis	-	Glomerular vessels/clustered vascular pattern	
Pigmented Bowen's	Scales	Patchy distribution of regularly packed small brown globules	Glomerular vessels	
		Pink or skin-coloured eccentric structureless areas		
Nevoid hyperkeratosis	Papillomatous surface, scales, small erosions	Pink homogenous areas, blue-grey globules	Red dots	
Erosive adenomatosis of the nipple	Whitish/yellowish hyperkeratosis a	Reddish-whitish background	Sparse dotted vessels	Increased red serpiginous and annular structures
		Pinkish background		
lichenoid keratosis	Scalloped border and scale	Pinkish background, annular granular structures, gray pseudonetwork and diffuse blue- gray dots	Dotted/short thin vessels	Shiny white structures/ crystalline structures (appear as strands or bloches)
Pagets disease (non-pigmented)	Whitish scales/yellow scales/reddish-brown crust	Pinkish background, brown peppering	Polymorphous vessels/dotted/ glomerular vessels	Chrysalis-like (whitish streak-like) structures)
Pagets disease (pigmented)	Whitish scales	Diffuse brown structureless areas, reticular pigmentation, irregular black dots, blue-grey dots, scar-like depigmentation	Polymorphous vessels/dotted/ glomerular vessels	Chrysalis-like (whitish streak-like) structures)
BCC	Small erosions	Blue-grey globules	Arborising vessels	Maple leaf appearance
				Spoke wheel areas
Malignant melanoma	Ulceration	Atypical pigment network, multicomponent pattern	Atypical vascular pattern	Blue-white wheel
				Regression structures

histopathology and immunohistochemistry in early diagnosis and prompt treatment of the potentially malignant entity.

Declaration of patient consent: The authors certify that they have obtained all appropriate patient consent.

Financial support and sponsorship: Nil.

Conflicts of interest: There are no conflicts of interest.

Use of artificial intelligence (AI)-assisted technology for manuscript preparation: The authors confirm that there was no use of AI-assisted technology for assisting in the writing or editing of the manuscript and no images were manipulated using AI.

Bhavni Oberoi¹, Durga Madhab Tripathy², Shekhar Neema³, Eeshaan Ranjan⁴, Satish Chand², Shobhit Goel⁵

¹Department of Dermatology, INHS Asvini, Mumbai, ²Department of Dermatology, Military Hospital, Agra, ³Department of Dermatology, Base Hospital Lucknow, Uttar Pradesh, ⁴Department of Dermatology, Base Hospital, Delhi Cantt, ⁵Department of Pathology, Military Hospital, Agra, India.

Corresponding author: Dr. Eeshaan Ranjan, Department of Dermatology, Base Hospital, Delhi Cantt, India. eeshaan.ranjan@gmail.com

References

- Crignis GS, Abreu Ld, Buçard AM, Barcaui CB. Polarized dermoscopy of mammary Paget disease. An Bras Dermatol 2013;88:290–2.
- Bhat YJ, Bashir S, Wani R, Hassan I. Dermoscopy of Paget's disease. Indian Dermatol Online J 2020;11:674–5.
- Errichetti E, Avellini C, Pegolo E, De Francesco V. Dermoscopy as a supportive instrument in the early recognition of erosive adenomatosis of the nipple and mammary Paget's disease. Ann Dermatol 2017;29: 365–7.
- Roš T, Badrkić M, Macanović M, Šolajić N, Gajić B. Dermoscopy case of the month. Serbian J Dermatol Venereol 2017;9:135–9.
- Apalla Z, Errichetti E, Kyrgidis A, Stolz W, Puig S, Malvehy J, et al. Dermoscopic features of mammary Paget's disease: A retrospective case-control study by the International Dermoscopy Society. J Eur Acad Dermatol Venereol 2019;33:1892–8.
- Cinotti E, Galluccio D, Tognetti L, Habougit C, Manganoni AM, Venturini M, et al. Nipple and areola lesions: Review of dermoscopy and reflectance confocal microscopy features. J Eur Acad Dermatol Venereol 2019;33:1837–46.