

## Baricitinib in the management of persistent actinic granuloma: An innovative therapeutic approach

Dear Editor,

Actinic Granuloma (AG) is a rare, noninfectious granulomatous disorder primarily affecting skin exposed to sunlight. It is often compared to Granuloma Annulare (GA) and is thought to be triggered by solar-damaged elastic fibers. First described by O'Brien in 1975, AG is characterised by granulomatous inflammation resulting from ultraviolet radiation-induced alterations in elastic fibers. This condition predominantly affects the skin of middle-aged individuals. Although the exact pathogenesis of AG remains unclear, current theories suggest that UV exposure may initiate a cellular immune response to altered antigenic determinants on these fibers. We present a case of intractable AG, whose symptoms significantly improved with treatment using the JAK1/2 inhibitor baricitinib.

In 2023, a 57-year-old female was admitted due to a persistent two-year history of chronic erythematous and pruritic annular plaques localised on her face, neck, and upper extremities [Figures 1a-1b]. She was initially diagnosed

with annular granuloma based on a histopathological evaluation from an external facility. However, treatment attempts with oral hydroxychloroquine and topical halometasone were minimally effective. Her clinical profile was noted for sun-induced dermatological disorders, with symptoms exacerbated by UV exposure. A subsequent dermatopathological examination at our centre reaffirmed the diagnosis of actinic granuloma [Figures 2a–2c]. Based on her clinical presentation and histopathological evidence, she was definitively diagnosed with AG. Although initial treatments with oral prednisolone showed limited efficacy, transitioning to baricitinib (2 mg/day) resulted in almost complete resolution of skin lesions within six weeks [Figures 3a-3b]. During a one-year follow-up, no new lesions appeared, and no adverse reactions were observed.

Actinic Granuloma (AG) tends to preferentially affect females, with epidemiological data indicating a female-to-male incidence ratio ranging from 1.2:1 to 2:1. The pathogenesis of AG remains unclear, but studies suggest that AG is a

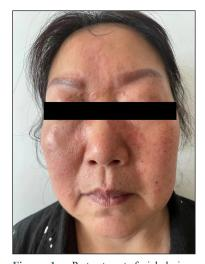

Figure 1a: Pretreatment facial lesions show scattered erythema and plaques with elevated, annular borders.

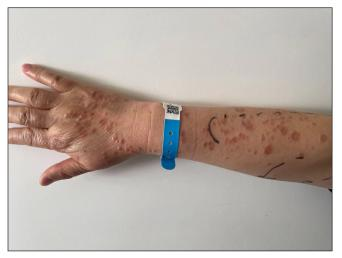

Figure 1b: Pretreatment lesions on the patient's right hand reveal dense papules and plaques with annular changes.

How to cite this article: An R, Tang J, Lei H-X, Tu Y. Baricitinib in the management of persistent actinic granuloma: An innovative therapeutic approach. Indian J Dermatol Venereol Leprol. doi: 10.25259/IJDVL 554 2024

Received: April, 2024 Accepted: September, 2024 Epub Ahead of Print: December, 2024

DOI: 10.25259/IJDVL 554 2024

This is an open-access article distributed under the terms of the Creative Commons Attribution-Non Commercial-Share Alike 4.0 License, which allows others to remix, transform, and build upon the work non-commercially, as long as the author is credited and the new creations are licensed under the identical terms.

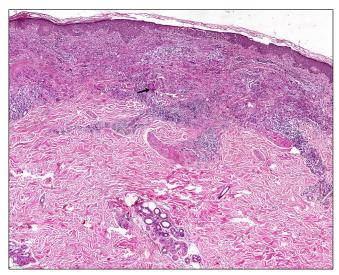

**Figure 2a:** Fencing-like granulomatous inflammation characterized by epithelioid histiocytes and multinucleated giant cells surrounding the granuloma, as indicated by the black arrows (Haematoxylin and eosin, 10x).

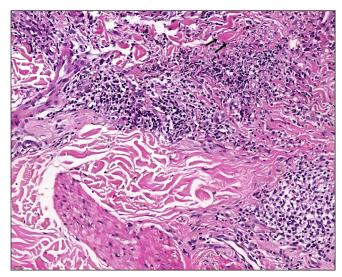

Figure 2b: Horizontally oriented collagen bundles appear thickened and stained red, as indicated by the black arrows (Haematoxylin and eosin, 40x).

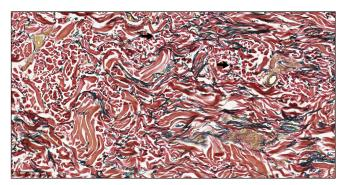

**Figure 2c:** Verhoeff-Van Gieson (VVG) staining reveals localised disruption of elastic fibres in the superficial dermis, as indicated by the black arrows. (100x)

cell-mediated autoimmune response to sun-damaged elastic fibres, primarily mediated by CD4+ cells. Interferon- $\gamma$  (IFN- $\gamma$ ) and tumour necrosis factor (TNF- $\alpha$ ) play critical roles in this process, inducing granulomatous inflammation. Additionally, macrophages in AG express matrix metalloproteinase-12 (MMP-12), which degrades elastic fibres and is regulated by the Th-2 cytokine IL-4 in macrophages. Management of AG involves traditional methods such as topical and intralesional corticosteroids, psoralen plus ultraviolet A (PUVA) therapy, antimalarials, cyclosporine, methotrexate, and cryotherapy, as well as advanced laser treatments, including Pulsed Dye Laser (PDL) and fractionated CO<sub>2</sub> laser. Additionally, the introduction of biologic agents represents a significant

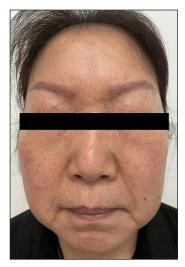

**Figure 3a:** Post-treatment facial lesions demonstrate substantial resolution.

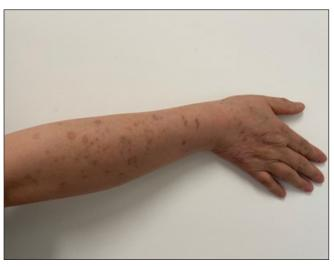

Figure 3b: Post-treatment lesions on the patient's right hand show scattered post-inflammatory hyperpigmentation.

advancement in the treatment of granulomatous disorders. Greb, Jacqueline et al. documented the first use of adalimumab in treating AG, achieving clinical clearance with a regimen of 40 mg administered every two weeks.3 JAK inhibitors are an emerging molecular-targeted therapy for cutaneous granulomatous diseases. They work by blocking T-cell-mediated inflammation and inhibiting the JAK/STAT pathway, thereby reducing the effects of multiple cytokines and treating inflammatory diseases. McPhie et al. observed two refractory annular granuloma (GA) patients treated with tofacitinib (5 mg BID), where one patient showed rapid lesion reduction within one hour and sustained improvement after four weeks, while the other experienced nearly complete lesion resolution after nine months. 4 Xiaoyuan Hou et al. treated a case of refractory GA with oral baricitinib (2 mg/day), resulting in significant rash resolution after one month and complete clearance after three months, with no new rashes observed during a six-month follow-up period.5 Similarly, Kim et al. reported the successful treatment of two patients with refractory generalised granuloma annulare using baricitinib, achieving rapid improvement. Baricitinib, a small molecule oral JAK inhibitor, has been shown to treat various inflammatory diseases by inhibiting the JAK-STAT signalling pathway. Bronte Vincenzo et al. found that baricitinib also reduces serum levels of TNF-α, IL-4, and IL-13 in COVID-19 patients, thereby modulating the immune environment and preventing severe disease progression. Moreover, baricitinib blocks the secretion of multiple cytokines, such as IL-4, IL-13, IL-31, TSLP, TNF-, and IFN- $\gamma$ , through the MAPK, mTOR, and PI3K-Akt signalling pathways, thereby inhibiting inflammatory responses. AG is closely related to these cytokines and inflammatory pathways. Based on these findings, we opted to use baricitinib as our treatment method. After six weeks of baricitinib treatment, the patient's AG symptoms significantly improved, achieving complete resolution without any adverse events or relapse. This promising outcome highlights baricitinib's potential in AG

management and underscores the need for further clinical investigation.

**Declaration of patient consent:** The authors certify that they have obtained all appropriate patient consent.

Financial support and sponsorship: Nil.

Conflicts of interest: There are no conflicts of interest.

Use of artificial intelligence (AI)-assisted technology for manuscript preparation: The authors confirm that there was no use of artificial intelligence (AI)-assisted technology for assisting in the writing or editing of the manuscript and no images were manipulated using AI.

## Ran An<sup>1</sup>, Junting Tang<sup>1</sup>, Hao-Xue Lei<sup>1</sup>, Yin Tu<sup>1</sup>

<sup>1</sup>Department of Dermatology, The First Affiliated Hospital of Kunming Medical University, Kunming, China.

## Corresponding author:

Dr. Junting Tang,

Department of Dermatology, The First Affiliated Hospital of Kunming Medical University, Kunming, China. ar506529014@outlook.com

## References

- O', Brien JP. Actinic granuloma. An annular connective tissue disorder affecting sun- and heat-damaged (elastotic) skin. Arch Dermatol 1975:111:460-6.
- Asahina A, Shirai A, Horita A, Saito I. Annular elastolytic giant cell granuloma associated with prostate carcinoma: Demonstration of human metalloelastase (MMP-12) expression. Clin Exp Dermatol 2012;37:70-2
- Greb JE, Goldminz AM, Rosmarin D. Adalimumab for the treatment of actinic granuloma. Dermatol Ther 2017;30.
- McPhie ML, Swales WC, Gooderham MJ. Improvement of granulomatous skin conditions with tofacitinib in three patients: A case report. SAGE Open Med Case Rep 2021;9:2050313X211039477.
- Hou X, Wu N, Xu M, et al. A case of granuloma annulare treated with the JAK inhibitor baricitinib. Chin J Dermatol. 2024;57:461-2.
- Kim D, Kang HY. Rapid improvement of refractory generalized granuloma annulare with the Janus kinase inhibitor baricitinib in two patients. Clin Exp Dermatol. 2023;48:375-6.
- Bronte V, Ugel S, Tinazzi E, Vella A, De Sanctis F, Canè S, et al. Baricitinib restrains the immune dysregulation in patients with severe COVID-19. J Clin Invest 2020;130:6409-16.