

Multiple subcutaneous nodules with delayed developmental milestones in a child

A 5-year-old girl born to second-degree consanguineous parents presented with multiple skin-coloured subcutaneous nodules of four years duration. The lesions started on the fingers of the right hand and subsequently progressed to involve remaining fingers and toes. The child initially attained all developmental milestones till six months of age, but now developed neuroregression syndrome. The child was unable to sit without support, stand with support or crawl and speak bi-syllables. She also had myoclonic jerks and developmental dysplasia of the right hip (DDH). There was a history of similar complaints in one elder cousin who died at the age of six. In antenatal history, the mother had obstructed labour and the child needed resuscitation at birth because of meconium-stained liquor and also had caput succedaneum.

On examination, multiple discrete firm subcutaneous skincoloured nodules ranging from 0.3 to 1 cm in diameter were present on hands and feet, predominantly on proximal and distal interphalangeal joints (PIP and DIP) with decreased mobility of joints and fixed flexion deformity of interphalangeal joints [Figure 1]. Multiple punctate corneal epithelial-stromal dystrophies were noticed on both eyes through slit lamp examination. A meningocele of 3 × 3 cm in diameter was observed with overlying erythema on the sacrococcygeal region in the midline, with positive transillumination and surrounded by a few firm small nodules. Complete haemogram and serum biochemical parameters were normal. Magnetic resonance imaging of the brain showed mild cerebral atrophy, with prominence of the ventricular system and sulcal spaces. Radiography showed deformities of the interphalangeal joints with soft tissue swelling. A biopsy was obtained from a nodule on the

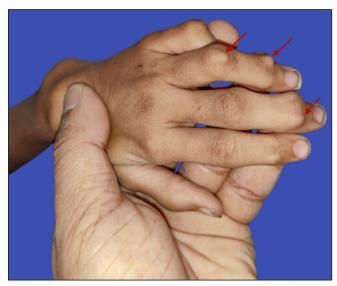

Figure 1: Skin coloured firm non-tender nodules (red arrows) on proximal and distal interphalangeal joints of the left hand with flexion deformity.

left little toe in which the deeper dermis showed sclerotic nodule containing distended foamy histiocytes and sparse lymphocytes. Periodic acid-schiff (PAS)-alcian blue stain showed alcian blue-positive intracytoplasmic material and PAS-positive deposits in macrophages. A mild perivascular lymphocytic infiltrate was seen in the upper dermis. No pathological changes were seen in the overlying epidermis covered with thick compact orthokeratotic stratum corneum, appropriate for the anatomic site [Figures 2a–2c].

Ouestion

What is your diagnosis?

How to cite this article: Sadhukhan S, Bains A, Khera D, Aggarwal D. Multiple subcutaneous nodules with delayed developmental milestones in a child. Indian J Dermatol Venereol Leprol. 2025;91:117-9. doi: 10.25259/IJDVL_1395_2023

Received: December, 2023 Accepted: June, 2024 EPub Ahead of Print: August, 2024 Published: December, 2024

DOI: 10.25259/IJDVL 1395 2023 PMID: 39361862

This is an open-access article distributed under the terms of the Creative Commons Attribution-Non Commercial-Share Alike 4.0 License, which allows others to remix, transform, and build upon the work non-commercially, as long as the author is credited and the new creations are licensed under the identical terms.

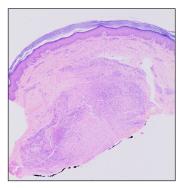

Figure 2a: Sclerotic nodule in the deep dermis and overlying normal epidermis (Haematoxylin and eosin, 20x).

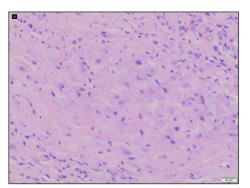

Figure 2b: Foamy histiocytes and sparse lymphocytes in sclerotic nodules (Haematoxylin and eosin, 400x).

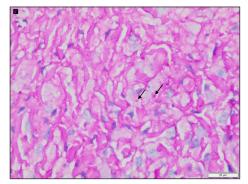

Figure 2c: Intracytoplasmic alcian blue positive material and periodic acid schiff positive deposits (black arrows) (periodic acid schiff-alcian blue stain with diastase, 400x).

Answer

DiagnosisFarber disease

Other investigations

Whole exome sequencing (genetic analysis) revealed a missense mutation in the ASAH1 gene. The variation was the amino acid substitution of arginine for tryptophan at codon 185 in exon 8 (c.553T>C; p.Trp185Arg) and a diagnosis of Farber disease (FD) was made.

Discussion

FD is a lysosomal storage disorder caused by acid ceramidase (EC3.5.1.23) deficiency, which deacetylates ceramide to sphingosine and free fatty acid, and is deficient as a result of these mutations and lead to widespread ceramide accumulation, affecting various organs and accompanying clinical symptoms.1 FD is divided into seven subgroups, including the classical variant type 1, intermediate type 2, mild type 3, neonatal-visceral variant type 4, neurological progressive variant type 5, combined FD and Sandhoff disease type 6 and prosaposin deficiency type 7.1 Subcutaneous nodules, arthritis and hoarseness of voice are the typical triad of symptoms that appear in FD.2 Among the ocular findings, the cherry red spot in the macula is the most typical finding and others are retinal and corneal opacities and macular degeneration.³ Pathologically, the subcutaneous nodules consist of granulomatous lesions that show an array of histological changes, depending on the stage of the disease. The majority of the cells are spindle-shaped at first, but as the stage advances on, these cells become larger and more rounded, become foam cells and collagen fibres start to proliferate and form granulomatous lesions, which are characterised by dense collagen fibres surrounding typical foam cells.4 Amirhakimi et al. discovered lymphocytes and plasma cells in areas of early fibrosis.5 In the most advanced stage, these collagen fibres can be hyalinised. The results of the histochemical stains have varied, depending on whether frozen or paraffin sections were utilised. The early-stage intracytoplasmic PASpositive material is resistant to extraction with hot pyridine,

hyaluronidase and diastase digestion. These materials, which are positive for colloidal iron and alcian blue staining, are assumed to represent non-sulfated acid mucopolysachharides and glycopeptides. A weak toluidine blue reaction (pH 4.1) demonstrates metachromasia. These materials could also be positive with Baker's reaction for phospholipid, sudan IV, sudan black B and oil red O, thereby suggesting that thay may be ceramides. Semi-curvilinear inclusions, commonly referred to as Farber bodies, zebra bodies or banana bodies can be seen using electron microscopy in lung histiocytes, hepatocytes, endothelial cells and Kupffer cells. These bodies are curvilinear bodies within the cytoplasm of fibroblasts and occasionally of endothelial cells. They are also found within phagosomes of histiocytes at various stages of degradation.

In our case, the girl exhibited classic symptoms like subcutaneous nodules, arthritis along with corneal dystrophy, features of neuroregression, myoclonic jerks and DDH. She also experienced stridor but without associated hoarseness in her voice, and therefore, the typical triad was not present. DDH is described commonly with cerebral palsy patients but it has not described with FD previously in the literature.⁸ Cherry red spots in the macula were absent in this case. Other disorders like stiff skin syndrome, juvenile hyaline fibromatosis and multicentric reticulohistiocytosis that may also present with subcutaneous nodules and joint contractures must be excluded.

There is currently no specific enzyme replacement therapy for FD; instead, symptomatic and supportive treatment are the mainstays of care. Early diagnosis and treatment are crucial. Before the beginning of neurological symptoms, haematopoietic stem cell transplantation may be beneficial.⁹

Declaration of patient consent: The authors certify that they have obtained all appropriate patient consent.

Financial support and sponsorship: Nil.

Conflicts of interest: There are no conflicts of interest.

Use of artificial intelligence (AI)-assisted technology for manuscript preparation: The authors confirm that there was no use of AI-assisted technology for assisting in the writing or editing of the manuscript and no images were manipulated using AI.

Subhajit Sadhukhan¹, Anupama Bains¹, Daisy Khera², Divya Aggarwal³

Departments of ¹Dermatology, Venereology & Leprology, ²Paediatrics, ³Pathology & Lab Medicine, All India Institute of Medical Sciences, Basni, Jodhpur, Rajasthan, India.

Corresponding author:

Dr. Anupama Bains,

Department of Dermatology, Venereology & Leprology, All India Institute of Medical Sciences, Basni, Jodhpur, Rajasthan, India. whiteangel2387@gmail.com

References

- Yu FPS, Amintas S, Levade T, Medin JA. Acid ceramidase deficiency: Farber disease and SMA-PME. Orphanet J Rare Dis 2018;13:121.
- Beck M, Moser H, Sandhoff K. Acid ceramidase deficiency: Farber lipogranulomatosis and spinal muscular atrophy associated with

- progressive myoclonic epilepsy. In: Rosenberg RNPJ, editor. Rosenberg's molecular and genetic basis of neurological and psychiatric disease. London: Elsevier; 2014. p. 395–402.
- Cogan DG, Kuwabara T, Moser H, Hazard GW. Retinopathy in a case of Farber's lipogranulomatosis. Arch Ophthalmol 1966;75:752–7.
- Tanaka T, Takahashi K, Hakozaki H, Kimoto H, Suzuki Y. Farber's disease (disseminated lipogranulomatosis)—a pathological, histochemical and ultrastructural study. Acta Pathol Jpn 1979;29:135–55.
- Amirhakimi GH, Haghighi P, Ghalambor MA, Honari S. Familial lipogranulomatosis (Farber's disease). Clin Genet 1976;9:625–30.
- Abenoza P, Sibley RK. Farber's disease: A fine structural study. Ultrastruct Pathol 1987;11:397–403.
- Sequeira FF, Kumar A, Kini U, J. Named bodies in dermatology. Indian J Dermatol Venereol Leprol 2010;76:206–12
- Robin J, Graham HK, Baker R, Selber P, Simpson P, Symons S, et al. A classification system for hip disease in cerebral palsy. Deve Med Child Neurol 2009;51:183–92.
- Ehlert K, Frosch M, Fehse N, Zander A, Roth J, Vormoor J. Farber disease: Clinical presentation, pathogenesis and a new approach to treatment. Pediatr Rheumatol Online J 2007;5:15.