Neonatal ichthyosis and sclerosing cholangitis (NISCH) syndrome with a novel Claudin-1 (CLDN1) mutation: A report from India

Dear Editor,

Mutations in the Claudin-1 (CLDN1, Gene ID: 9076) gene are known to result in the autosomal-recessive neonatal ichthyosis-sclerosing cholangitis (NISCH) syndrome (OMIM: 607626). The long-term prognosis depends on the severity of the liver disease, which is partly dependent on the mutation present. Other ichthyoses with neonatal cholestasis include arthrogryposis-renal dysfunction-cholestasis (ARC) syndrome, type 2 Gaucher's disease, and MEDNIK syndrome (mental retardation, enteropathy, deafness, neuropathy, ichthyosis and keratodermia).

An 8-year-old boy, born of a non-consanguineous marriage, in Kerala (India), presented with dry, scaly skin, itching and poor growth of scalp hair since birth. He had cholestasis in the neonatal period, which resolved spontaneously in infancy. There was no history of similar illnesses or infant deaths in the family.

On examination, generalised ichthyosis was noted with medium-sized, dark-brown, adherent scales [Figures 1 and 2]. The central aspect of the face, cubital fossae, popliteal fossae, axillae, palms, soles and nails were spared. The pinnae, neck and pre-auricular area were affected. The scalp hair was short and wiry. Eyebrows, eyelashes and body hair were sparse. Dental enamel was hypoplastic [Figure 3]. The face was elongated with a pear-shaped nose, a bulbous nose-tip and large ears. There was no erythema, ectropion or eclabium. There was no delay in growth, hearing defects, ocular defects or cryptorchidism.

Ultrasound examination of the abdomen showed course echotexture of the liver. Liver size, biliary radicals, the common bile duct and portal veins were normal. No leucocyte vacuoles were present in a peripheral smear examination. A skin biopsy revealed acanthosis, hyperkeratosis and mild hypogranulosis, but no keratinocyte vacuoles. Liver function tests, TSH and blood sugars were normal. Informed written consent was obtained from the father for genetic testing. An exome-sequencing (MedGenome Labs Ltd., Bangalore) revealed a homozygous single-base-pair deletion in Exon 1 of the CLDN1 gene (NM_021101.5:c.141del), causing a frameshift and premature truncation of the claudin-1 protein downstream to codon 47 (p.Tyr47Ter). The variant was detected at a sequencing depth of 122x and deletion of a guanidine nucleotide was seen in all reads at

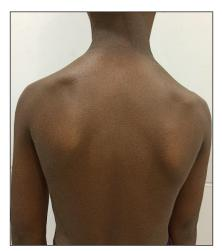

Figure 1: Diffuse scaling over the trunk and upper limbs. Large ears were also present.

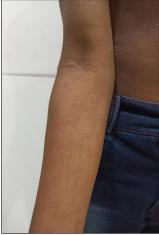

Figure 2: Dark-brown, adherent scales over the forearm with relative sparing of the cubital fossa.

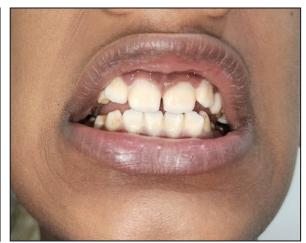

Figure 2: Dark-brown, adherent Figure 3: Hypoplastic dental enamel.

How to cite this article: Mathews J, Chandrasekaren A. Neonatal ichthyosis and sclerosing cholangitis (NISCH) syndrome with a novel Claudin-1 (CLDN1) mutation: A case report from India. Indian J Dermatol Venereol Leprol. 2025;91:89-91. doi: 10.25259/IJD-VL 186 2023.

Received: February, 2023 Accepted: June, 2023 EPub Ahead of Print: August, 2023 Published: December, 2024

DOI: 10.25259/IJDVL_186_2023 **PMID:** 38031705

This is an open-access article distributed under the terms of the Creative Commons Attribution-Non Commercial-Share Alike 4.0 License, which allows others to remix, transform, and build upon the work non-commercially, as long as the author is credited and the new creations are licensed under the identical terms.

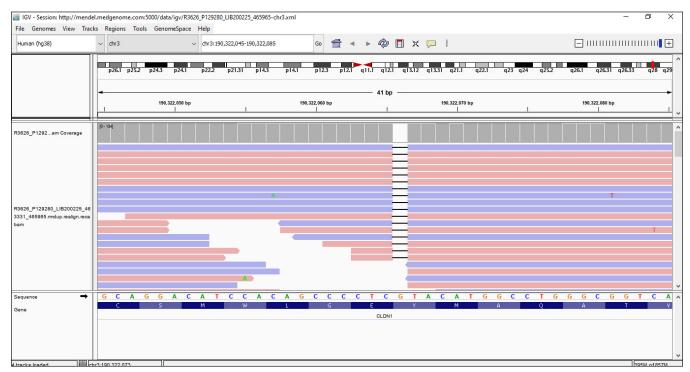

Figure 4: Integrated genome viewer image for the base-pair deletion in Exon 1 of the CLDN1 gene (c.141del).

the chromosomal coordinate chr3:190322066 [Figure 4]. In silico analysis done using Mutation Taster reported the mutation as damaging. In addition, premature protein truncation and loss of function are known disease mechanisms in NISCH syndrome. ^{2,4,5} This variant is not reported in gnomAD and gnomAD databases. This is a novel nucleotide change. A different nucleotide change, resulting in a similar nonsense change at the protein level (Y47X) has been documented in the ClinVar database [VCV001322095.4]. Sanger validation of the mutation in the patient and genetic testing of the parents were not done because of financial constraints.

Claudin-1 is a component of tight junctions in both the epidermis and bile ducts. Defective tight junctions result in the loss of the barrier function of the epidermis. In the liver, leakage of bile from the biliary canaliculi leads to inflammation, fibrosis and obliteration of the bile ducts.²

Cases of NISCH syndrome with confirmed CLDN1 mutations have been reported in Morocco (c.200_201delTT), Switzerland (c.358delG), Turkey (c.181C>T, p.Gln61X), Iran (c.578C>A, p.Tyr159Ter) and India (p.Tyr47Ter). All of these mutations result in a truncated protein.^{2,4}

Severe liver disease has not been reported with "Swiss" or "Turkish" mutations. In individuals with the "Moroccan" mutation, extremely variable outcomes were described, even within the same family. Some individuals had persistent cholestasis and portal hypertension with/without liver failure, eventually needing a liver transplant in the first/second decade. In others, the cholestasis was transient and resolved, leaving normal liver function.^{2,5} In the single case reported from India with a confirmed mutation, cholestasis resolved in infancy.⁴

This is the second case of NISCH with a confirmed CLDN1 mutation from India.⁴ The mutation detected in our patient has not been reported previously. We report this case to highlight the novel mutation and its clinical outcome.

In view of the variable severity of the hepatic disease, genotype-phenotype correlations are important to provide accurate prognostication for affected families. Because of financial constraints in genetic testing, cases of NISCH in India may be attributed to non-syndromic ichthyoses, especially when cholestasis is transient. However, it is possible that other family members may have ichthyosis with significant liver disease, as phenotypic variation has been reported within families.

Pruritus has been reported infrequently in NISCH and has been attributed to cholestasis.⁵ However, our patient had significant pruritus at the age of 8 years without any residual liver disease. The pruritus is probably due to the epidermal barrier defect itself, resulting from defective tight junctions.

Declaration of patient consent: Consent has been obtained from the father for publication, including the attached images.

Financial support and sponsorship: Nil.

Conflicts of interest: There are no conflicts of interest.

Use of artificial intelligence (AI)-assisted technology for manuscript preparation: The authors confirm that there was no use of artificial intelligence (AI)-assisted technology for assisting in the writing or editing of the manuscript and no images were manipulated using AI.

Jerene Mathews¹, Anbukayalvizhi Chandrasekaren²

¹Department of Dermatology, Believers Church Medical College and Hospital, Kuttapuzha, Thiruvalla, ²MedGenome Labs Limited, Bangalore, India

Corresponding author:

Dr. Jerene Mathews,

Department of Dermatology, Believers Church Medical College and Hospital, Kuttapuzha, Thiruvalla, India. jerenemathews7@gmail.com

References

- Feldmeyer L, Huber M, Fellmann F, Beckmann JS, Frenk E, Hohl D. Confirmation of the origin of NISCH syndrome. Hum Mutat 2006;27:408–10.
- Izurieta Pacheco AC, Monfort Carretero L, Prat Torres C, García-Alix Pérez A, Molera Busoms C. NISCH syndrome: An extremely rare cause of neonatal cholestasis. J Hepatol 2020;73:1257–8.
- Ranucci G, Della Corte C, Alberti D, Bondioni MP, Boroni G, Calvo PL, et al. Diagnostic approach to neonatal and infantile cholestasis: A position paper by the SIGENP liver disease working group. Dig Liver Dis 2022;54:40–53.
- Semwal P, Akhil Raj MS, Bhat NK, Verma PK. NISCH Syndrome as a cause of Neonatal Cholestasis - a case report from India. J Clin Exp Hepatol 2022;12:S79.
- Hadj-Rabia S, Baala L, Vabres P, Hamel-Teillac D, Jacquemin E, Fabre M, et al. Claudin-1 gene mutations in neonatal sclerosing cholangitis associated with ichthyosis: A tight junction disease. Gastroenterology 2004;127:1386–90.

Lucio phenomenon: A case report

Dear Editor,

Lucio phenomenon is a rare reactional state seen peculiarly in the pure and primitive untreated diffuse form of lepromatous leprosy. It is a life-threatening medical emergency commonly found in Mexico and Costa Rica but relatively rare in the rest of the world. This has also been reported in South Asian countries, and there are only a few case reports from India. It is characterised by vascular thrombosis and invasion of blood vessel walls by leprosy bacilli, causing extensive skin ulcers.

A 35-year-old man presented to the dermatology outpatient with multiple haemorrhagic bullae of size ranging from 1×2 cm to 5×6 cm involving both the upper and lower limbs for 2-3 days. He complained of swelling and blackening of both fingertips and toes, slippage of the chappals, and decreased and tingling sensations on both extremities for one week. There was history of two episodes of erythema on the face, falling of objects from hands six-months back and one episode of epistaxis in the past three months. There was no history of leprosy among the family members or in the neighbourhood. Cutaneous examination revealed multiple, widespread, necrotising, haemorrhagic bullae and purpuric lesions on the ears, buttocks, and all limbs. Patient had diffuse facial infiltration with tense and shiny skin [Figures 1a and 1b]. and bilateral superciliary madarosis. Ear infiltration was present, with a few nodular lesions on the pinna. A single stellate necrotic plaque of size 1 × 2 cm was present on the left knee. A few hypopigmented patches of approximately 1×2 cm to 3×4 cm were present on the trunk. Pitting oedema with shiny, xerotic skin was seen on both lower limbs. Sensory examination showed symmetrical hypoesthesia on both distal extremities. Nerve examination revealed thickened and non-tender ulnar and superficial radial cutaneous nerves. Motor examination revealed weakness of the palmar interossei of both the hands. Arterial pulses were normally palpable in all the four limbs. Routine haematological and biochemical investigations were within normal limits. D-dimer was elevated at 1805 ng/ml (D-Dimer normal range 220 to 500 ng/ml). Fibrinogen was 549.7 mg/dl (Fibrinogen Normal range 200 to 400 mg/dl). Anti-phospholipid antibody IgG and IgM were negative. Slit skin smear from earlobes, eyebrows and hypopigmented lesions revealed plenty of uniformly stained acid-fast bacilli arranged singly and in globi [Figure 2a]. Fite-Faraco stain showed plenty of intracellular and extracellular lepra bacilli lying singly and in cigar bundles [Figure 2b]. Histopathological examination showed epidermal thinning with artefactual separation at dermo-epidermal junction. Dermis showed moderate to intense pan-dermal nodular perivascular infiltrate along with thrombosed vessels with predominantly lymphocytic infiltrate, necrotic debris and extravasation of RBCs with endothelial proliferation [Figure 3a]. Focal destruction of the vessel wall was also seen [Figure 3b]. Based on the clinical and histopathological findings, a diagnosis of Lucio phenomenon was made. He was treated with multibacillary antileprosy therapy, injectable corticosteroids in tapering doses, injection heparin 5000 IU subcutaneously twice a day for five days for severe haemorrhagic blisters as advised by the vascular surgeon, and antibiotics. He is on regular follow-up, with gradual improvement of the lesions.

How to cite this article: Bodar P, Patel J, Pillai D, Vora R. Lucio phenomenon: A case report. Indian J Dermatol Venereol Leprol. 2025;91:91-3. doi: 10.25259/IJDVL 357 2023

Received: April, 2023 Accepted: August, 2023 EPub Ahead of Print: October, 2023 Published: December, 2024

DOI: 10.25259/IJDVL 357 2023 PMID: 38031686

This is an open-access article distributed under the terms of the Creative Commons Attribution-Non Commercial-Share Alike 4.0 License, which allows others to remix, transform, and build upon the work non-commercially, as long as the author is credited and the new creations are licensed under the identical terms.