

# Application of CL Detect<sup>TM</sup> rapid test for diagnosis and liposomal amphotericin B for treatment of cutaneous leishmaniasis: A retrospective analysis from a tertiary care centre in a non-endemic area in India

Priya Yadav, V Ramesh<sup>1</sup>, Kumar Avishek, Sushruta Kathuria<sup>1</sup>, Niti Khunger<sup>1</sup>, Shruti Sharma<sup>2</sup>, Poonam Salotra, Ruchi Singh

Molecular Biology Laboratory, ICMR-National Institute of Pathology, Safdarjung Hospital Campus, <sup>1</sup>Department of Dermatology & STD, Safdarjang Hospital & VMMC, <sup>2</sup>Department of Pathology, ICMR National Institute of Pathology, Safdardung Hospital Campus, New Delhi, India

# **Abstract**

**Background:** Increasing urbanisation has led to the occurrence of cutaneous leishmaniasis (CL) in new areas, which was otherwise localised to endemic areas. Healthcare workers should be made aware of this entity to ensure clinical suspicion of CL and investigations needed to confirm CL. The article describes patients seen at a tertiary hospital in Delhi.

**Aims:** To establish the utility of the CL Detect Rapid test as a diagnostic tool and the efficacy of Liposomal Amphotericin B (LAmB) for the complete cure of CL patients.

**Methods:** Data of patients of CL (n = 16) was retrospectively analysed concerning diagnosis and treatment. Diagnosis rested on histopathology, real-time PCR, and CL Detect Rapid Test. Speciation of the parasite was based on the Internal transcribed spacer-I gene. Patients were treated with LAmB (i.v., 5 mg/kg up to three doses, five days apart).

**Results:** A positivity of 81.3% (95%CI, 54.4–96) was observed for CL Detect Rapid test in comparison with 100% (95%CI, 79.4–100.0) for real-time PCR and 43.8% (95%CI, 19.8–70.1) for microscopy/histopathological examination. *L. tropica* was the infective species in all cases. All the patients treated with LAmB responded to treatment, and 9/10 patients demonstrated complete regression of lesions, while one was lost to follow-up.

Limitations: It is a retrospective study, and the data includes only confirmed cases of CL at a single centre.

**Conclusion:** This study highlights the utility of CL Detect as a promising diagnostic tool and the efficacy of LAmB for the complete cure of CL.

Key words: Cutaneous leishmaniasis, LAmB, CL Detect Rapid test, diagnosis, treatment

#### **Plain Language Summary**

Cutaneous leishmaniasis is an infectious disease spread by the bite of infected sandflies. Affected individuals develop skin ulcers and can suffer from severe disfigurement. In recent years, the number of CL cases in non-endemic areas has increased due to increased migration and urbanisation. This article describes CL patients from different parts of India seen at a tertiary hospital in Delhi . This study evaluated the utility of the CL Detect Rapid test as a diagnostic tool and the efficacy of Liposomal

**How to cite this article:** Yadav P, Ramesh V, Avishek K, Kathuria S, Khunger N, Sharma S, *et al.* Application of CL Detect™ rapid test for diagnosis and liposomal amphotericin B for treatment of cutaneous leishmaniasis: A retrospective analysis from a tertiary care centre in a non-endemic area in India. Indian J Dermatol Venereol Leprol. 2024;90:78–84. doi: 10.25259/IJDVL\_1017\_2022

Corresponding author: Dr. Ruchi Singh, Molecular Biology Laboratory, ICMR-National Institute of Pathology, Safdarjung Hospital Campus, New Delhi, India. ruchisp@gmail.com; ruchisingh.nip@gov.in

Received: November, 2022 Accepted: June 2023 EPub Ahead of Print: July, 2023 Published: December, 2023

**DOI:** 10.25259/IJDVL\_1017\_2022 **PMID:** 37609737

This is an open-access article distributed under the terms of the Creative Commons Attribution-Non Commercial-Share Alike 4.0 License, which allows others to remix, tweak, and build upon the work non-commercially, as long as the author is credited and the new creations are licensed under the identical terms.

Amphotericin B (LAmB) in treating CL patients to cure them completely. The CL detection test correctly identified nearly 80% of confirmed cases of CL. The infective species in these cases was *Leishmania tropica*. All the patients treated with LAmB responded to treatment, and 9/10 patients demonstrated complete regression of lesions, while one was lost to follow-up. The results of this study indicate that the CL Detect Rapid test is a reliable tool for diagnosing CL. Furthermore, LAmB is an effective treatment for CL, with a high success rate in curing the disease.

#### Introduction

Cutaneous leishmaniasis (CL), a vector-borne parasitic disease caused by *Leishmania*, affects the global population with **0.6–1.0 million** cases annually. In India, regions in and around the Thar desert in Rajasthan are considered endemic for CL. Additionally, cases from other areas, like Himachal Pradesh and Jammu & Kashmir, have been reported over the past two decades. <sup>2–4</sup>

In the old world, the causative species are *L. tropica*, *L. major and L. aethiopica*. <sup>1,5</sup> Reports of atypical CL are well documented from Sri Lanka, where the infective species was *L. donovani*. <sup>6</sup> Similarly, atypical CL due to *L. donovani* has been reported from Himachal Pradesh, India. <sup>2</sup>

Demonstration of Leishman-Donovan bodies (LDB), a standard test for diagnosis of CL in slit-skin smear from the lesion, has low sensitivity (40–60%) and needs expertise in interpretation.<sup>7</sup> Immunological methods are not dependable for diagnosing CL.<sup>8</sup> CL Detect<sup>TM</sup> Rapid Test is qualitative, *in vitro* immunochromatographic assay that detects peroxidoxin antigen of *Leishmania* species that has shown considerable sensitivity in detecting CL.<sup>7,9,10</sup> Nucleic acid amplification-based methods like PCR, real-time PCR and LAMP have been used to diagnose CL.<sup>10,11</sup> Molecular assays targeting parasite-specific Internal transcribed spacer (ITS) and heat shock protein (*hsp*) 70 are used for determining the parasite species.<sup>10,12,13</sup>

Although CL self-heals, specific treatment can accelerate parasite clearance. Pentavalent antimony is the treatment of choice. Haltefosine is an oral drug with good efficacy, but a complete cure in old world CL is not common. Amphotericin B (AmB) is reserved for cases of antimony failures. Resistance to antimonials and side effects observed have supported the use of liposomal AmB (LAmB). Charlet options, including local destructive measures like cryotherapy and heat therapy, require special equipment. We have shown the utility of the CL Detect Rapid test, a less invasive procedure, as a promising diagnostic tool at the point of care. We also highlight the curative efficacy of LAmB.

#### Methods

# Study population

Data from CL patients (n = 16) in the age range of 6 to 70 years who reported to the Department of Dermatology, Vardhman Mahavir Medical College & Safdarjung Hospital (SJH) during the years 2015–2019 were included, and the relevant clinical details have been tabulated [Table 1]. The disease was termed "localised" when one body region was affected and "disseminated" when more than one part was involved.

## Ethical approval

This retrospective study was approved by the Ethics Committee of Vardhaman Mahavir Medical College and Safdarjung Hospital, New Delhi (S. No. IEC/VMMC/SJH/Project/2021-10/CC-197).

# Histopathology and slit smear microscopy

Punch biopsies were analysed by histopathology. Slit-skin aspirates were subjected to smear examination. Criteria for diagnosis were mainly based on the demonstration of LDB or characteristic features on histopathology showing a diffuse dermal infiltration of lymphocytes, histiocytes and plasma cells.

## Real time-PCR

QIAamp DNA Tissue kit (QIAGEN) was used to isolate DNA from slit aspirate/tissue samples. SYBR Green I-based *Leishmania* genus-specific Q-PCR based on k-DNA sequence was performed to detect the parasite as described earlier.<sup>20</sup>

## **CL Detect Rapid test**

The **CL Detect Rapid test** (*InBios* International, USA) was performed with a slightly different approach from the dental broach method described in the kit manual and reported previously.<sup>7,10</sup> Briefly, 2–3 drops of lysis buffer were added to a small volume of slit aspirate sample collected by skin scraping technique in a microcentrifuge tube and allowed to stand for 5–10 minutes. The test strip was placed into the sample from the loading position, and the results were interpreted after 15–20 minutes. A positive result was recorded when a control line and test line appeared in the test area, and a negative result when only the control line appeared.

# ITS-1 PCR for species identification

ITS region was amplified with DNA isolated from confirmed CL cases, as described earlier.<sup>21</sup> Sanger sequencing was done for the amplified product, and the reads thus obtained were analysed using NCBI- Basic Local Alignment Search Tool to identify the causative species.

# Treatment and Clinical investigations

Treatment details were available for 12 of the 16 CL patients. After confirmation, the patients (n=10) were given antileishmanial therapy with LAmB, 5 mg/kg, up to three doses, five days apart. The remaining two were treated with sodium antimony gluconate (SAG) 100 mg/ml, intralesionally in one case (200 mg, weekly, 3 times) and intravenously in the other (i.v. injections of SAG 800 mg, 30 days). Before treatment, baseline investigations were done, including a complete hemogram, liver and kidney function tests, and chest x-ray.

		-
		3
	C	υ
		2
	*	
	witn	
	9	
7		
`		

S. No.	Patient's Age, Sex and place of residence	Extent of Disease and Clinical features	Histopathology	Slit Smear for LDB	CL Strip Test	Speciation	Prior Therapy	Treatment and Outcome	Follow up /Remarks
	27, M Rajasthan	Localised; Upper lip nodule, 1 year	Thinned-out epidermis. Dense dermal chronic inflammation of lymphohistiocytes and plasma cells. No LDB	Negative	Positive	L. tropica	Antibiotics	Intralesional SAG 2ml (200mg) weekly. Lesions subsided after 3 injections.	Lost to follow-up after 4 months
	50, M Rajasthan (working in Tamilnadu for 20 y	50, M Disseminated Rajasthan Nodulo-ulcerative lesion (working in near the root of left middle Tamilnadu for 20 y) finger extending into web space & right malleolus, 6 months	Normal epidermis. Dermis showed ill-formed granulomas interspersed swith abundant plasma cells.	Positive	Positive	L. tropica	Anti-tubercular treatment for over a year	Anti-tubercular 30 i.v. injections of SAG treatment for over a year 8ml (800mg), discontinued after partial regression due to deranged kidney function test; cryotherapy given for resolution	No recurrence after 1 year follow-up
	22, M Uttarakhand	Disseminated; Plaque left cheek Crateriform nodule on left arm, 2 months	Dermis showed ill-formed granulomas. Dense pan-dermal lymphoplasmacytic infiltrate extending into subcutis.  No LDB	Negative	Positive	L. tropica	Antibiotics	LAmB i.v. 3 doses Lesions subsided in 9 months.	No recurrence after 1-year follow-up.
	32, M Haryana	Localised; Crusted plaque on left infra orbital area, cheek and groove of the nose, 6 months	Epidermis- hyperkeratosis, parakeratosis. Dermis- dense infiltrate of lymphocytes, histiocytes and plasma cells. No LDB	Negative	Positive	ND QN	Anti-tubercular therapy Itraconazole for sporotricho-sis	LAmB i.v., 3 doses Healed in 9 months.	No recurrence after 1-year follow-up.
	25, M Uttarakhand	Localised; Coin-sized plaque on the forehead with a central crater, 8 months	Hyperkeratotic & acanthotic epidermis. Pandermal poorly formed granulomas; dense lymphohistiocytic infiltrate with a moderate number of plasma cells. No LDB	Negative	Positive	L. tropica	Antitubercular therapy	Did not complete treatment with LAmB	Not applicable
	45, F Rajasthan	Localised; Erythematous induration left lower eye, 4months	Acanthotic epidermis. Ill-defined epithelioid cell granulomas with a few giant cells, dense dermal infiltrate rich in plasma cells and histiocytes, Singly scattered LDB	Positive	Positive	ND	Lesion recurred after surgical excision elsewhere	Did not report for Treatment Not appl	Not applicable
	41, F Uttar Pradesh	Localised; Plaque with a small central scab on the right cheek, 1 year	Localised; Epidermis- acanthosis. Dermis- Plaque with a small central dense lymphoplasmacytic infiltrate scab on the right cheek, and histiocytes.  No LDB	Negative	Negative	L. tropica	Anti-leprosy therapy Later misdiagnosed as sarcoidosis	LAmB i.v., 3 doses Lesions subsided after 9 months	No recurrence after 1-year follow-up.
	70, F Rajasthan	Disseminated; Crateriform centrally crusted plaque on the forehead and left inner forearm since 6 months.	Epidermis- atrophied with parakeratosis. Dermis-diffuse pan-dermal sheet-like infiltrate of histiocytes & plasma cells. LDB positive.	Positive	Negative	L. tropica	Nil	LAmB i.v., 3 doses Lesions subsided after 9 months	No recurrence after 1-year follow-up.

			Table	Table 1: (Continued)	(p				
No.	Patient's Age, Sex and place of residence	Extent of Disease and Clinical features	Histopathology	Slit Smear for LDB	CL Strip Test	Speciation	Prior Therapy	Treatment and Outcome	Follow up /Remarks
6	60,F Rajasthan	Disseminated; Nodulo-ulcerative lesions over the forehead, both upper limbs & near the umbilicus, 8 months	Epidermis- Hyperkeratosis focal parakeratosis, Dermis-aggregates of lymphohistiocytes and scattered plasma cells. No LDB	Positive	Positive	L. tropica	Anti-leprosy therapy with no relief	LAmB i.v., 3 doses Healed crusts were seen.	No recurrence after 1-year follow-up.
10	34, M, Delhi	Disseminated; Large annular keratotic plaque on right calf, smaller on the left forearm and irregular plaques on left thigh & knee, 5 months	Epidermis-Hyperkeratosis parakeratosis. Dermis-pan-dermal chronic inflammatory infiltrate of lymphohistiocytes, plasma cells. No LDB	Positive	Positive	L. tropica	Oral ketoconazole without any relief	LAmB i.v., 3 doses Lesions subsided after 10 months	No recurrence after 1-year follow-up.
11	6, M Nepal	Localised; Crateriform crusted plaques on forehead & lower lip, 18 months	Epidermis- Parakeratotic Dermis- chronic inflammatory infiltrate of lymphocytes, histiocytes and a moderate number of plasma cells. No LDB	Negative	Negative	L. tropica	Antibiotics	LAmB i.v., 3 doses No Lesions subsided in 6months recurrence after 6 months of follow-up	No recurrence after 6 months of follow-up
12	60,F Delhi	Localised; Erythematous plaque on the left cheek with central crust & a few satellite lesions, 4 years	Dermis– Ill-defined epithelioid cell granulomas, pan-dermal dense plasma cells and histocytes No LDB.	Positive	Positive	L. tropica	Incised leaving scar; anti-tubercular therapy with no response	Lesions subsided in 6months recurrence after 1 year follow-up.	No recurrence after 1 year follow-up.
13	37, M Uttarakhand	Localised; Plaque with central crust on the cheek, 6 months	Epidermis- Hyperkeratosis, parakeratosis and acanthosis. Dermis- dense infiltrates of lymphohistiocytesand scattered plasma cells, LDB seen.	Positive	Positive	L. tropica	Anti-leprosy therapy, no relief	LAmB i.v. 3 doses Lesions were reduced by 50% after the last injection.	Lost to follow-up
41	8, M Uttarakhand	Localised; Erythematous nodule on the forehead, 6 years	Epidermis- unremarkable Dermis- multiple poorly formed epithelioid cell granulomas with occasional giant cells lymphohistiocytes and plasma cells; No LDB.	Negative	Positive	L. tropica	Ņ.	LAmB i.v., 3 doses Lesions subsided, Complete healing in 6 months	No recurrence after 1-year follow-up.
15	41, M Himachal Pradesh	Localised: Papulonodular lesion on the cheek, 4 months	Epidermis- unremarkable. Dermis- circumscribed epithelioid cell granulomas, lymphohistiocytes, and scattered plasma cells. No LDB	Negative	Positive	NO	Z <sup>i</sup>	Did not report for Treatment Not appl	Not applicable
16	70,M Rajasthan	Localised; Plaque over right. Cheek with scaling, 6 months	Epidermis- parakeratotic. Dermisdiffuse sheets of plasma cells and histiocytes with LDB	Negative	Positive	ND	Nii	Did not report for Treatment Not appl	Not applicable
					,	1			

M-male; F-female; LDB-Leishman-Donovan bodies; SAG-Sodium Antimony Gluconate; LAmB-Liposomal Amphotericin B; ND-not determined.

#### Statistical analysis

Sensitivity and 95% confidence interval were determined using MedCalc statistical software (version 16.8.4).

## **Results**

#### Demographic data and diagnostic tests

Of the 16 cases confirmed, 11 were males, and five were females. Fifteen cases hailed from Northern India (Rajasthan n = 6, Uttarakhand n = 4, Delhi n = 2, Haryana n = 1, Himachal Pradesh n = 1 and Uttar Pradesh n = 1) while one was from Nepal. The extent of CL observed was localised (n = 11) or disseminated (n = 5), as detailed in Table 1.

The onset of lesions at the reporting time varied from 2 months to 4 years. The lesions were erythematous nodules or raised plaques, with some showing thick central crusts. The most prevalent site was on the face in 14 cases. In the localised form, the eruptions were present on the face in all 11 patients; they were solitary in 7 and 2-3 in number in four. In the disseminated forms, either one or more of the extremities were affected; face was spared in 2 with many lesions in one patient being distributed on the right calf, and forearm and lower limb on the left side. In 13 of the 16 patients, the nodules had a sloping periphery and a central crater resembling a volcano. In some, the crust had fallen, revealing an erosion; in one case with disseminated lesions, the individual papules were flat or annular with central pits giving a honeycomb appearance. The other two had erythematous plaques with prominent irregular crust in one.

Histopathology showed normal to the atrophic epidermis with acanthosis in one case and parakeratosis in two cases. Dermis showed moderate to dense diffuse pan-dermal infiltrate of lymphocytes and histiocytes mixed with abundant plasma cells. Well- to ill-defined epithelioid cell granulomas were noted in 5 cases. Giemsa stain revealed LDB in 4/16 cases on histopathology and 7/16 slit-skin smears (sensitivity of 43.8%: 95% CI, 19.78–70.1%) [Figure 1].

LD Bodies

Figure 1a: Dense lymphoplasmacytic infiltrate along with numerous LDB in the cytoplasm of histiocytes (H&E, 1000X).

CL Detect Rapid Test performed in 16 confirmed CL cases were positive in 13 patients (81.3%; 95% CI, 54.4–96.0%). Although the assay is recommended for lesions not older than four months, it efficiently detected cases even when the lesions were older than four months. ITS-1 gene-based analysis identified *L. tropica* as the causative species in 12 samples.

#### **Treatment**

Intravenous infusion of LAmB was given in ten patients. After completion of three doses, the lesions showed 60% regression in 2–3 months, better appreciated in localised forms. Complete regression was seen in 6 months in three cases with localised CL [Figure 2]. The four disseminated and two localised forms took around 10 months for complete regression, while one case with localised CL, after taking all three doses, did not report for follow up. There was flattening of the nodules, a decrease in induration and re-epithelialisation of the ulcers. Complete re-epithelialisation was evident in the long-term follow-up [Figure 3]. Two patients were treated with SAG. One patient with a nodule on the upper lip responded to three intralesional injections of SAG. Another patient with disseminated CL, intolerant to LAmB, was given 8 ml (800 mg) SAG intravenously daily for 30 days.

#### **Discussion**

CL occurs mainly in resource-limited areas, and this study presents the cases that went undiagnosed during the initial visit of patients to doctors in endemic areas, mainly from parts of Rajasthan and Uttarakhand.

In expert hands, the positivity of LDB in slit-skin smears, better demonstrable in early lesions, is around 60%.<sup>2,4,22</sup> The plausible reason for the observed low positivity (44%) rate seen here is that many of the patients have taken antibiotics known to be leishmanicidal, e.g. rifampicin. Our observations are similar to the histomorphologic pattern in LDB-negative

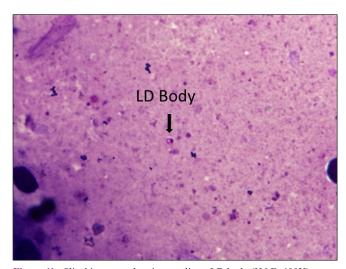

Figure 1b: Slit skin smear showing a solitary LD body (H&E, 400X).

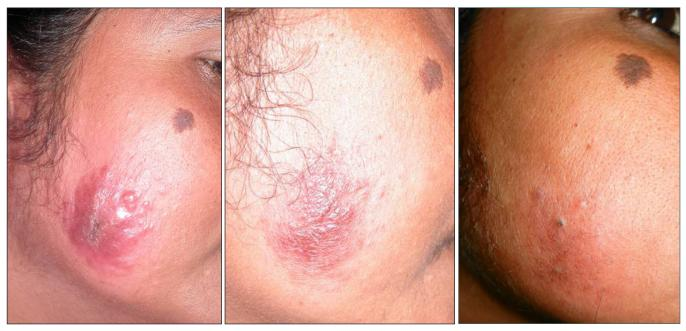

Pre-treatment.

month post-treatment (with LAmB).

Figure 2a: Localised cutaneous leishmaniasis - Figure 2b: Localised cutaneous leishmaniasis - One Figure 2c: Localised cutaneous leishmaniasis - 10 months post-treatment complete re-epithelialisation.

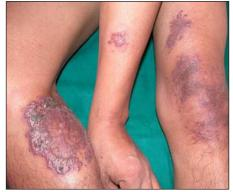

Figure 3a: Disseminated Cutaneous Leishmaniasis – Figure 3b: Disseminated Cutaneous Leishmaniasis – One Figure 3c: Pre-treatment.

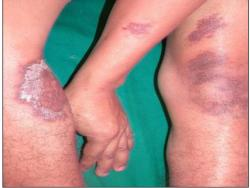

month post-treatment (with LAmB).

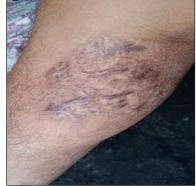

Disseminated Cutaneous Leishmaniasis - 3 years post-treatment complete re-epithelialisation.

patients, where a high plasma cell density distributed diffusely and ill-formed granulomas should alert one to the possibility of CL.23

The distinctive feature is the volcano sign seen in the lesions of most of our patients, in which the often elevated lesions show a central crater or crust mimicking a volcano.24 It was also seen that the lesions evolved as groups of papules and characteristically revealed central pits resembling mini craters.<sup>25</sup> These features should raise the suspicion of CL in non-endemic areas since these are less common in other infective granulomas like tuberculosis and leprosy.<sup>4,26</sup>

CL Detect Rapid test is an easily accessible tool, requiring little expertise in handling when performed with slit aspirate for sample collection. We observed the sensitivity of the CL Detect Rapid test to be 81.3%, higher than that reported in previous studies, possibly because slit aspirates from only confirmed cases of CL were subjected to the test.<sup>7,10</sup>

The availability of antimonials is a problem, and alternative drugs like dapsone, rifampicin, and azoles are not consistent in their efficacy.<sup>27</sup> Further, some patients in our series had already taken these drugs. Hence LAmB, which had proven effective in both old and new-world CL, was evaluated and found to be highly effective.<sup>28</sup>

# Limitations

In this retrospective analysis, a small number of patients were analysed, and results on the performance of a CL Detect Rapid Test only on confirmed cases of CL and a short treatment with LAmB are presented.

# **Conclusion**

This study demonstrated the application of the CL Detect Rapid test as a point-of-care test and also established the excellent performance of LAmB for treating CL.

# Acknowledgement

The CL detect Rapid test kit was provided by *InBios* International, USA.

# **Declaration of patient consent**

Patient's consent not required as patients identity is not disclosed or compromised.

# Financial support and sponsorship

This study, in part, was supported by ICMR grant no. 6/9-7(228)2020-ECDII.

## **Conflicts of interest**

There are no conflicts of interest.

#### References

- World Health Organization. Leishmaniasis https://www.who.int/ news-room/fact-sheets/detail/leishmaniasis, updated-8 January 2022. Accessed-6 November 2022.
- Sharma NL, Mahajan VK, Kanga A, Sood A, Katoch VM, Mauricio I, et al. Localised cutaneous leishmaniasis due to *Leishmania donovani* and *Leishmania tropica*: preliminary findings of the study of 161 new cases from a new endemic focus in Himachal Pradesh, India. Am J Trop Med Hyg 2005;72:819–24.
- Rastogi V, Nirwan P. Cutaneous leishmaniasis: an emerging infection in a non-endemic area and a brief update. Indian J Med Microbiol 2007;25:272-5.
- Rather S, Wani M, Shah FY, Bashir S, Yaseen A, Giri FA, et al. Clinical and epidemiological study of cutaneous leishmaniasis in two tertiary care hospitals of Jammu and Kashmir: An emerging disease in North India. Int J Inf Dis 2021;103:138–45.
- Bari AU. Clinical spectrum of cutaneous leishmaniasis: an overview from Pakistan. Dermatol Online Journal 2012;18:4.
- Karunaweera ND, Pratlong F, Siriwardane H, Ihalamulla RL, Dedet JP. Sri Lankan cutaneous leishmaniasis is caused by Leishmania donovani zymodeme MON-37. Trans R Soc Trop Med Hyg 2003;97:380–1.
- 7. Bennis I, Verdonck K, El Khalfaoui N, Riyad M, Fellah H, Dujardin J-C, et al. Accuracy of a rapid diagnostic test based on antigen detection for the diagnosis of cutaneous leishmaniasis in patients with suggestive skin lesions in Morocco. Am J Trop Med Hyg 2018;99:716–22.
- Szargiki R, Castro EAd, Luz E, Kowalthuk W, Machado AM, Thomaz-Soccol V. Comparison of serological and parasitological methods for cutaneous leishmaniasis diagnosis in the state of Paraná, Brazil. Braz J Infect Dis. 2009;13:47–52.
- Schallig HD, Hu RV, Kent AD, van Loenen M, Menting S, Picado A. Evaluation of point of care tests for the diagnosis of cutaneous leishmaniasis in Suriname. BMC Inf Dis 2019;19:1–6.

- Vink MM, Nahzat SM, Rahimi H, Buhler C, Ahmadi BA, Nader M. Evaluation of point-of-care tests for cutaneous leishmaniasis diagnosis in Kabul, Afghanistan. EBioMedicine 2018;37:453–60.
- Moreira OC, Yadon ZE, Cupolillo E. The applicability of real-time PCR in the diagnostic of cutaneous leishmaniasis and parasite quantification for clinical management: current status and perspectives. Acta Trop.2018;184:29–37.
- Van der Auwera G, Maes I, De Doncker S, Cnops L, Van Esbroeck M, Van Gompel Z, et al. Heat-shock protein 70 gene sequencing for Leishmania species typing in European tropical infectious disease clinics. Eurosurveill 2013;18:20543.
- Mauricio I, Stothard J, Miles M. Leishmania donovani complex: Genotyping with the ribosomal internal transcribed spacer and the miniexon. Parasitology 2004; 128:263–67.
- Markle WH, Makhoul K; Cutaneous leishmaniasis recognition and treatment. Am Fam Physician 2004;69:1455–60.
- Dorlo TP, van Thiel PP, Schoone GJ, Stienstra Y, van Vugt M, Beijnen JH, et al. Dynamics of parasite clearance in cutaneous leishmaniasis patients treated with miltefosine. PLoS Neg Trop Dis 2011;5:e1436.
- Layegh P, Rajabi O, Jafari MR, Malekshah PET, Moghiman T, Ashraf H, et al. Efficacy of topical liposomal amphotericin B versus intralesional meglumine antimoniate (Glucantime) in the treatment of cutaneous leishmaniasis. J Parasitol Res 2011;2011–656523.
- 17. Guery R, Henry B, Martin-Blondel G, Rouzaud C, Cordoliani F, Harms G, *et al.* Liposomal amphotericin B in travelers with cutaneous and muco-cutaneous leishmaniasis: not a panacea. PLoS Neg Trop Dis 2017;11:e0006094.
- 18. Aronson NE, Wortmann GW, Byrne WR, Howard RS, Bernstein WB, Marovich MA, et al. A randomised controlled trial of local heat therapy versus intravenous sodium stibogluconate for the treatment of cutaneous Leishmania major infection. PLoS Neg Trop Dis 2010;4:e628.
- Reithinger R, Mohsen M, Wahid M, Bismullah M, Quinnell RJ, Davies CR, et al. Efficacy of thermotherapy to treat cutaneous leishmaniasis caused by *Leishmania tropica* in Kabul, Afghanistan: a randomised, controlled trial. Clin Inf Dis 2005;40:1148–55.
- Verma S, Kumar R, Katara GK, Singh LC, Negi NS, Ramesh V, et al.
   Quantification of parasite load in clinical samples of leishmaniasis patients: IL-10 level correlates with parasite load in visceral leishmaniasis. PloS One 2010;5:e10107.
- Kumar R, Bumb RA, Ansari NA, Mehta RD, Poonam Salotra P. Cutaneous leishmaniasis caused by Leishmania tropica in Bikaner, India: parasite identification and characterisation using molecular and immunologic tools. Am J Trop Med Hyg 2007;76:896–901.
- Bari A, Rahman S. Correlation of clinical, histopathological, and microbiological findings in 60 cases of cutaneous leishmaniasis. Indian J Dermatol Venereol Leprol 2006;72:28–32.
- Thilakarathne IK, Ratnayake P, Vithanage A, Sugathadasa DP. Role of histopathology in the diagnosis of cutaneous leishmaniasis: A Case– Control Study in Sri Lanka. Am J Dermatopathol 2019;41:566–70.
- Griffiths W. Old World cutaneous leishmaniasis. The leishmaniases in biology and medicine. Volume II. Clinical aspects and control 1987:617–36.
- Sindhu P, Ramesh V. Unusual presentation of cutaneous leishmaniasis. Indian J Dermatol 2012;57:55–7.
- Bari AU, Rahman SB. Many faces of cutaneous leishmaniasis. Indian J Dermatol Venereol Leprol 2008;74:23–7.
- Al-Mutairi N, Alshiltawy M, Khalawany ME, Joshi A, Eassa BI, Manchanda Y, et al. Treatment of Old World cutaneous leishmaniasis with dapsone, itraconazole, cryotherapy, and imiquimod, alone and in combination. Intl J Dermatol 2009;48:862–9.