The diagnosis of APS-1 needs a high index of suspicion. In patients with incomplete or unusual presentations, sequencing analysis of AIRE can be utilised as a useful screening method. Also, variations in genotype mutation as observed in the present patient, can affect the resultant phenotypes.

**Declaration of patient consent:** The authors certify that they have obtained all appropriate patient consent.

Financial support and sponsorship: Nil.

Conflicts of interest: There are no conflicts of interest.

Use of artificial intelligence (AI)-assisted technology for manuscript preparation: The authors confirm that there was no use of artificial intelligence (AI)-assisted technology for assisting in the writing or editing of the manuscript and no images were manipulated using AI.

### Abhijit Saha<sup>1</sup>, Safia Bashir<sup>1</sup>, Sahana M. Srinivas<sup>1</sup>, Sandipan Dhar<sup>1</sup>

Department of Paediatric Dermatology, Institute of Child Health, Kolkata, India

### Corresponding author:

Dr. Abhijit Saha,

Department of Paediatric Dermatology, Institute of Child Health, Kolkata, India.

drabhijit.saha812@gmail.com

### References

- Husebye ES, Anderson MS, Kämpe O. Autoimmune polyendocrine syndromes. N Engl J Med 2018;378:1132–41.
- Garelli S, Dalla Costa M, Sabbadin C, Barollo S, Rubin B, Scarpa R, et al. Autoimmune polyendocrine syndrome type 1: An Italian survey on 158 patients. J Endocrinol Invest 2021;44:2493–510.
- Perheentupa J. Autoimmune polyendocrinopathy-candidiasis-ectodermal dystrophy. J Clin Endocrinol Metab 2006;91:2843–50.
- Constantine GM, Lionakis MS. Lessons from primary immunodeficiencies: Autoimmune regulator and autoimmune polyendocrinopathy-candidiasis-ectodermal dystrophy. Immunol Rev 2019;287: 103–20.
- Nagamine K, Peterson P, Scott HS, Kudoh J, Minoshima S, Heino M, et al. Positional cloning of the APECED gene. Nat Genet 1997;17: 303.8

# Reticulate sclerodermoid pigmentation in Hutchinson—Gilford progeria syndrome — A report of two cases

Dear Editor,

Hutchinson–Gilford Progeria syndrome (HGPS, OMIM 176670) is a rare (prevalence 1 in 4 million births) autosomal dominant genetic premature ageing disorder due to mutation in the lamin A (*LMNA*) gene.<sup>1</sup> Only about 150 cases of this disease have been reported to date. It has characteristic facial features such as a disproportionately larger head than face, delayed dentition, loss of scalp hair, delayed sexual maturity and cardiovascular abnormalities.<sup>2</sup> Herein, we present two cases of HGPS having the unique feature of reticulate hyperpigmentation on the trunk with sclerodermoid skin changes and fat outpouching.

Our index case was a 14-month-old boy born of a non-consanguineous marriage who presented with loss of hair on the scalp and pigmentation on the abdomen, back and lower limbs since 1 month of age. There was no history of similar features among siblings or first-degree relatives. On examination, the height (73cm) and weight (7.5 kg) of the child were between the 3<sup>rd</sup> and 50<sup>th</sup> centile for his age. The face showed frontal bossing, prominent scalp veins,

a sculptured nose, midfacial hypoplasia, micrognathia, protruded eyes and ears with a thin helix and wide concha [Figure 1a]. Interestingly, the child had in addition, reticulate pigmentation on the abdomen, back and lower limbs; along with binding down of abdominal skin with pebble-like outpouchings from the abdominal wall [Figure 1b]. Biopsy from the area having reticulate hyperpigmentation and outpouching of skin revealed epidermal acanthosis, increased basal layer melanin and melanophages in the superficial dermis with diffuse dermal sclerosis [Figure 2]. Whole exome sequencing confirmed the clinical suspicion of HGPS with heterozygous variation in Exon 11 of the *LMNA* gene in the form of single base substitution at 1824 nucleotide sequence (c.1824C>T).

Another nine-month-old girl child presented with similar cutaneous findings to our index case [Figure 3]. Whole-exome sequencing revealed a pathogenic mutation in the *LMNA* gene at Exon 11 variant c. 1822G> A. The rest of the systemic examinations, including ocular, hearing and cardiac examination were normal in both children.

**How to cite this article:** Gowda SK, Baskaran N, Behera B, Ayyanar P, Vinay K, Thakur V. Reticulate sclerodermoid pigmentation in Hutchinson-Gilford progeria syndrome – A report of two cases. Indian J Dermatol Venereol Leprol. 2025;91:250-2. doi: 10.25259/IJDVL\_1325\_2023

Received: December, 2023 Accepted: March, 2024 EPub Ahead of Print: May, 2024 Published: February, 2025

**DOI:** 10.25259/IJDVL\_1325\_2023 **PMID:** 38841925

This is an open-access article distributed under the terms of the Creative Commons Attribution-Non Commercial-Share Alike 4.0 License, which allows others to remix, transform, and build upon the work non-commercially, as long as the author is credited and the new creations are licensed under the identical terms.

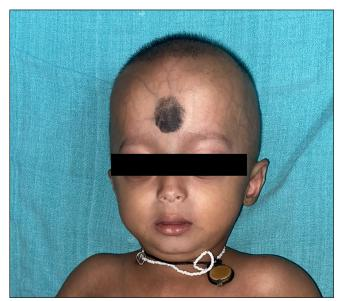

Figure 1a: Case 1 showing characteristic facial features including frontal bossing, sparse eyebrows and eyelashes, flat and broad nasal bridge, prominent philtrum, micrognathia and circumoral cyanosis, sparse and thin hair and prominent dilated veins visible through the translucent skin.

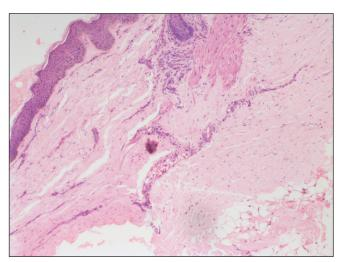

**Figure 2:** Epidermal acanthosis, increased basal layer pigmentation and melanophages in the superficial dermis with diffuse dermal sclerosis (Haematoxylin & eosin, 100x).

HGPS is caused by abnormal lamin-A precursor progerin with retained farnesyl group leading to genomic instability and premature cell senescence.<sup>2</sup> It is characterised by alopecia (100%), sclerodermoid skin changes (78%), prominent skin vasculature visible through translucent skin (22%), dyspigmentation (16%) and characteristic facies (excessive folding on forehead and cheeks, small ear lobes, protrusion of eyes, thin nasal bridge and collapsed flattened nasal tip).<sup>3</sup> Our cases had reticulate pigmentation along with sclerodermoid skin changes prominent on the abdomen and proximal extremities.

Sclerodermoid changes in progeria initially (6 to 12 months) start as swollen and thick skin over the abdomen and proximal

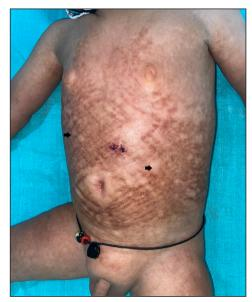

**Figure 1b:** Sclerodermoid changes in reticulate pattern along with mottled hyperpigmentation on the abdomen. Pebble-like outpouchings of fat on the abdominal wall (black arrows).

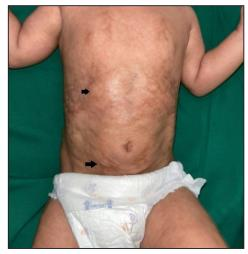

Figure 3: Case 2 showing sclerodermoid skin changes, mottled hyperpigmentation and fat outpouchings (black arrows) on the abdomen.

limbs which later (18 months) become sclerodermatous and bound down. As the disease progresses (around 2 years), the binding down vanishes and the skin becomes thin, atrophic and dry, with/without scaling.<sup>1</sup> In a case series, the bilateral nipples and labium majus were spared during the initial sclerotic process, leading to a 'protuberant soft nipples and labium majus' which was labelled as 'protuberant bikini sign' (88.9%).<sup>4</sup> However, in our cases, we noticed characteristic reticulate sclerodermoid hyperpigmented skin changes with outpouching of fat in uninvolved sclerotic areas giving a 'plastic bubble wrap' appearance.

Histopathology of sclerodermatous skin during the acute phase reveals normal epidermis, hypertrophic collagen and decreased fibroblast with scattered lymphocytes that invade the subcutaneous tissue. At a later stage, biopsy reveals thickened dermis and homogenised collagen in the deeper dermis with decreased cellularity. At the end stage, the biopsy shows replacement of the corium by fibrotic hyaline tissue, decreased sweat glands and sebaceous glands and atrophic subcutaneous adipose tissue.<sup>2</sup>

It is a fatal disease with most patients not surviving beyond 13 years due to death from stroke or myocardial infarction because of severe atherosclerosis. Management is based on counselling the parents regarding the disease prognosis and the need for regular follow-up to detect cardiovascular and skeletal abnormalities. Low-dose aspirin has been advocated as prophylaxis to delay atherosclerotic changes. FDA has recently approved lonafarnib (farnesyl transferase inhibitor) for this disorder offering hope in the management of this deadly disease. The drug however is not yet commercially available across many countries.

We report these cases to highlight the under-reported but characteristic cutaneous finding of reticulate sclerodermoid pigmentation and fat outpouchings in patients of HGPS. This morphological finding can help as a cutaneous marker of HGPS in resource-limited settings where facilities for genetic diagnosis are not easily available.

**Declaration of patient consent:** The authors certify that they have obtained all appropriate patient consent.

Financial support and sponsorship: Nil.

Conflicts of interest: There are no conflicts of interest.

Use of artificial intelligence (AI)-assisted technology for manuscript preparation: The authors confirm that there was no use of artificial intelligence (AI)-assisted technology for assisting in the writing or editing of the manuscript and no images were manipulated using AI.

## Shreya K Gowda<sup>1</sup>, Narayanan Baskaran<sup>2</sup>, Biswanath Behera<sup>1</sup>, Pavithra Ayyanar<sup>3</sup>, Keshavamurthy Vinay<sup>2</sup>, Vishal Thakur<sup>1</sup>

<sup>1</sup>Department of Dermatology and Venereology, All India Institute of Medical Sciences, Bhubaneswar, Odisha <sup>2</sup>Department of Dermatology, Venereology and Leprology, Post Graduate Institute of Medical Education and Research, Chandigarh, <sup>3</sup>Department of Pathology and Lab Medicine, All India Institute of Medical Sciences, Bhubaneswar, Odisha, India.

### Corresponding author:

Dr. Vishal Thakur, Department of Dermatology and Venereology, All India Institute of Medical Sciences, Bhubaneswar, Odisha, India. drvishal87igmc@gmail.com

#### References

- Ahmed MS, Ikram S, Bibi N, Mir A. Hutchinson-Gilford Progeria Syndrome: A premature aging disease. Mol Neurobiol 2018;55:4417–27.
- Hennekam RC. Hutchinson-Gilford progeria syndrome: Review of the phenotype. Am J Med Genet A 2006;140:2603–24.
- Rork JF, Huang JT, Gordon LB, Kleinman M, Kieran MW, Liang MG. Initial cutaneous manifestations of Hutchinson-Gilford progeria syndrome. Pediatr Dermatol 2014;31:196–202.
- Wang S, Yang Z, Xu Z, Chu Y, Liang Y, Wei L, et al. Clinical and genetic features of children with Hutchinson-Gilford progeria syndrome: A case series and a literature review. J Eur Acad Dermatol Venereol 2021;35:e387–e91.
- 5. Dhillon S. Lonafarnib: First approval. Drugs. 2021;81:283–9.