Review Article

Porokeratosis: An enigma beginning to unravel

Anupam Das, Biju Vasudevan¹, Ankur Talwar²

Department of Dermatology, KPC Medical College and Hospital, Kolkata, West Bengal, ¹Department of Dermatology, Armed Forces Medical College, Pune, ²Talwar Skin Centre, Lucknow, Uttar Pradesh, India

Abstract

Porokeratosis is a keratinization disorder with unclear etiopathogenesis, varied clinical presentation and characteristic histopathology, and is usually unresponsive to current therapeutic options. Until now, it was considered to be a clonal disorder with immunity, ultra violet radiation and other factors playing important roles in etiopathogenesis. It is now known that abnormalities in the mevalonate pathway are responsible for this clonal keratinization abnormality. New variants of porokeratosis like eruptive bullous, pruriginous, lichen planus like, follicular variants and porokeratoma have been described. While the cornoid lamella is the classical histopathologic feature, dermoscopy and reflectance confocal microscopy make the diagnosis clearer. Development of malignancy in a few variants is a concern. Linear, disseminated superficial actinic and giant lesions are most prone to developing malignancies. Bowen's disease, squamous cell carcinoma, basal cell carcinoma and even melanoma have been reported in cases of long-standing porokeratosis. Newer modalities of therapy such as photodynamic therapy, ingenol mebutate and HMGCoA inhibitors may play a role in the future.

Key words: Cornoid lamella, malignancy, mevalonate kinase, porokeratosis

Introduction

Porokeratosis is an enigmatic skin condition in terms of its etiopathogenesis, clinical presentation, histopathology and treatment options. Considered as a clonal keratinizing disorder of uncertain etiology,1 it clinically manifests as solitary or multiple atrophic patches surrounded by a hyperkeratotic ridge-like border which histopathologically corresponds to the cornoidlamella.² A comprehensive English language literature search was done for porokeratosis across multiple databases (PubMed, EMBASE, MEDLINE and Cochrane) for keywords (alone and in combination). MeSH as well as nonMeSH terms such as "porokeratosis," "history," "classification," "pathogenesis," "clinical variants," "histology," "cornoid lamellae," "dermoscopy" and "treatment" were taken into consideration, for the purpose of this narrative review.

Porokeratosis was first described by Neumann in 1875.³ However, the naming of the condition is attributed to Mibelli, an Italian dermatologist, who coined the term "porokeratosis" because of the involvement of eccrine ostia in his patient.⁴ A superficial disseminated form of porokeratosis was described by Respighi in 1893⁵ and Andrews in 1937.⁶ The linear variant was described by Truffi in 1905.⁷ The lesions of disseminated superficial actinic porokeratosis were described by Chernosky and Freeman in 1966.⁸ Porokeratosis palmaris et plantaris disseminata was added to the spectrum in 1971.⁹

Porokeratosis is slightly commoner in males.¹⁰ The lesions may be found anywhere on the body (most commonly extremities), though mucosal involvement is very rare.¹¹

Classification

Porokeratosis is mainly classified into localized and generalized forms. Common localized variants are classical porokeratosis of Mibelli, linear porokeratosis, punctate porokeratosis, solar facial porokeratosis and genital porokeratosis.^{12,13} Generalized variants are disseminated superficial porokeratosis, disseminated superficial actinic porokeratosis and disseminated palmoplantar porokeratosis. Unusual variants include hyperkeratotic porokeratosis, pruritic popular porokeratosis, verrucous porokeratosis (localized to buttocks)¹⁴ and reticulate porokeratosis. A simplified classification is presented in Table 1.

How to cite this article: Das A, Vasudevan B, Talwar A. Porokeratosis: An enigma beginning to unravel. Indian J Dermatol Venereol Leprol 2022;88:291-9.

Corresponding author: Dr Biju Vasudevan, Department of Dermatology, AFMC, Pune, India. biju.deepa@rediffmail.com

Received: June, 2020 Accepted: May, 2021 EPub Ahead of Print: November, 2021 Published: April, 2022

DOI: 10.25259/IJDVL_806_20 PMID: 34877845

This is an open-access article distributed under the terms of the Creative Commons Attribution-Non Commercial-Share Alike 4.0 License, which allows others to remix, transform, and build upon the work non-commercially, as long as the author is credited and the new creations are licensed under the identical terms.

Table 1: Classification of porokerat

1. Localized

- a. Porokeratosis of Mibelli
- b.Genital porokeratosis (ptychotropica)
- \cdot Classical
- · Hyperkeratotic
- · Ptychotropica (classical)
- \cdot Ulceroproliferative
- \cdot Verrucous
- · Penoscrotal
- c. Linear porokeratosis
- d. Zosteriform porokeratosis
- e. Punctate porokeratosis
- f. Giant porokeratosis
- g. Solar facial porokeratosis
- h. Reticulate porokeratosis
- 2. Generalized
- a. Disseminated superficial actinic porokeratosis
- b. Disseminated superficial porokeratosis
- c. Eruptive bullous disseminated porokeratosis
- d. Pruriginous porokeratosis
- e. Follicular porokeratosis
- f. Porokeratosis palmaris et plantaris disseminativa
- 3. Porokeratosis-like conditions
- a. Porokeratotic eccrine ostial and dermal ductal nevus
- b. Porokeratoma
- c. Porokeratotic lichen planus

Pathogenesis

Previously, it was assumed that cornoid lamellae emerge from sweat pores, but it was eventually understood that this concept was not correct. Ultraviolet light exposure, electron beam therapy, extensive radiation therapy, immunosuppression, transplant procedures, immunodeficiency syndromes, chronic renal failure, chronic liver disease, infections, hematological malignancies including lymphomas, HIV infection and hepatitis C virus infection have all been implicated in the pathogenesis.¹⁵⁻²⁵ Drugs such as etanercept and adalimumab have also been implicated.

Local and systemic immunosuppression leading to reduction of immune surveillance and dysregulated proliferation of abnormal keratinocyte clones has been a well- accepted theory. There was also growing evidence of upregulation of genes involved in wound healing, epidermal differentiation (S100 calcium-binding protein) and regulation of T-cellmediated immune responses, especially in disseminated superficial actinic porokeratosis.²⁶

Abnormal keratinocyte apoptosis was a proposed pathogenic factor in porokeratosis. This was best exemplified again in disseminated superficial actinic porokeratosis, which showed the presence of TUNEL (terminal deoxynucleotidyl transferase dUTP nick end labeling) - positive apoptotic cells seen under the conical lamellar structure. Abnormal apoptosisleading to abnormal loricrin expression affecting terminal keratinocyte differentiation and finally to dyskeratosis was another favored theory of pathogenesis.²⁷

It is now understood that abnormalities in the mevalonate pathway are responsible for the pathogenesis of porokeratosis. Abnormalities in the genes MVD (mevalonate decarboxylase), mevalonate kinase, PMVK (phosphomevalonate kinase), FDPS(farnesyldiphosphate synthase) and solute carrier family 17 member 9 (SLC17A9) have been found to be pathogenic in porokeratosis.²⁸ To date, at least 173 variations in mevalonate kinase, 14 variations in mevalonate decarboxylase, seven variations in phosphor mevalonate kinase and seven variations in farnesyl diphosphate synthase have been associated with porokeratosis. The complex mevalonate pathway is required for generation of isoprenoids, dolichol, ubiquinone, isopentenyl adenine and farnesyl pyrophosphate. These are key intermediate products required for cholesterol and sterol biosynthesis. They also act as ligands for hormone and growth receptors. Since cholesterol forms an important constituent of the cell membrane and affects many processes such as anti-inflammatory and oxidative stress reactions, epidermal differentiation and migration of cells, variations in the mevalonate pathway affect cholesterol and steroid biosynthesis and thereby result in abnormal differentiation of keratinocytes leading to the disease.29

Disseminated superficial actinic porokeratosis is described as an autosomal dominant disease with five loss-of-function mutations identified on linkage analysis: $12q23 \cdot 2 - q24 \cdot 1, 12q24 \cdot 1 - q24 \cdot 2, 15q25 \cdot 1 - q26 \cdot 1, 1p31 \cdot 3 - q26 \cdot 1, 1$ q31·1and16q24·1-q24·3.³⁰ Mitochondrial dysfunction induced by mevalonate kinase (MVK) mutations may be an important contributory mechanism in disseminated superficial actinic porokeratosis pathogenesis, since mevalonate kinase may have a protective effect on apoptosis of keratinocytes induced by ultraviolet-A spectrum light. The familial inheritance of disseminated superficial actinic porokeratosis has also been associated with mutations in SSH1, ARPC3 and SART3 genes. Disseminated superficial actinic porokeratosis is also considered a benign intraepidermal neoplastic process and is one of the genetic tumor disorders explained by Knudson's two-hit hypothesis.

Segmental disseminated superficial actinic porokeratosis³¹ is believed to develop in a background of genetic alterations of keratinocytes in early embryogenesis leading to altered activity of regulatory proteins.³² Linear porokeratosis has been observed in monozygotic twins.³³

Variants such as verrucous porokeratosis, genital porokeratosis and pruritic papular porokeratosis are precipitated by friction, scratching, long-term compression, partial moisture and chronic skindisease. Burns and infections have also been proposed as inciting factors in porokeratosis.^{34,35}

Bullous changes in porokeratosis are attributed to underlying edema and localized extravasation of interstitial fluid. Morgan *et al.* postulated that abnormal keratinocytes are unable to provide adequate intercellular junctions, leading to such extravasation.³⁶

Clinical features of individual variants Porokeratosis of mibelli

This classical variant is characterized by solitary plaques with a thread-like hyperkeratotic margin [Figure 1], most commonly located on the extremities.³⁷ Other sites of involvement include the face, genitalia and trunk. Lesions are usually asymptomatic and persistent, though uncommonly they may resolve spontaneously.

Disseminated superficial actinic porokeratosis

Currently considered the most common variant of porokeratoses worldwide, this is an autosomal dominant dermatosis, presenting with asymptomatic, bilaterally symmetrical and disseminated brown, annular, keratotic lesions, most commonly distributed over the sun-exposed extensor surface so flower extremities, arms and face in middle-aged women [Figure 2].³⁸ The axillae, groins, perianal region, palms, soles and mucous membranes are spared. Lesions have atrophic centre and are surrounded by thin, elevated and furrowed, palpable keratotic rim. Sun exposure is a prominent etiological factor.

Disseminated superficial porokeratosis

The lesions here look similar to those in disseminated superficial actinic porokeratosis, but photo-distribution is not noted in disseminated superficial porokeratosis. Risk factors for the development of disseminated superficial porokeratosis include electron beam irradiation, organ transplantation, hepatitis C virus–associated hepatocellular carcinoma, HIV infection, renal failure and other causes of immunosuppression.

Bullous eruptive disseminated porokeratosis

Disseminated superficial actinic porokeratosis and disseminated superficial porokeratosis are often included under "eruptive disseminated porokeratosis," which is characterized by an acute onset and generalized distribution.³⁹ Secondary bullous changes in eruptive disseminated porokeratosis has been seen, though rarely.^{36,40} An underlying neoplastic process may be found in few cases.

Pruriginous porokeratosis

This is another rare type of porokeratosis, which has been described in association with disseminated superficial porokeratosis.⁴¹ Earlier called eruptive popular pruritic porokeratosis, it manifests as suddenly appearing itchy lesions which then heal in a few months with post-inflammatory hyperpigmentation.

Genital porokeratosis

The first case of porokeratosis localized to the genitalia was described by Helfman and Poulos.⁴² Since then, numerous cases have been reported, and this is now proposed to be a distinct clinical entity.^{43,44} Lesions start as erythematous papules which progress to plaques, nodules or ulcers.^{45,46} Various presentations of genital porokeratosis have been observed:^{47,48}

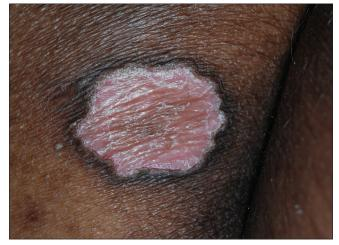

Figure 1: Classical solitary plaque of porokeratosis of Mibelli with central atrophy and peripheral keratoticrim

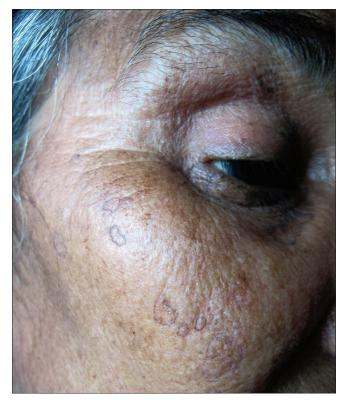

Figure 2: Disseminated superficial actinic porokeratosis on the face

- Classical porokeratosis of Mibelli-like: round atrophic patches with an elevated rim, located over the penis, scrotum and pubic region⁴⁹⁻⁵¹
- Hyperkeratotic variant: plaques with a thickened central region and a raised hyperkeratotic margin, located over the perianal region and buttocks
- Porokeratosis ptychotropica: presenting with butterflyshaped plaques and verrucous hyperplasia, usually seen on the buttocks [Figure 3].⁵²⁻⁵⁸ Satellite lesions in the periphery may sometimes be noted. Anal mucosa is not affected. Lucker *et al.*, in 1995 coined the term

"porokeratosis ptychotropica" (Greek word *ptyche* meaning fold and trope meaning turning, to emphasize the flexural location).⁵⁹ Other terms for this condition include verrucous porokeratosis, hyperkeratotic porokeratosis, follicular porokeratosis and genitogluteal porokeratosis. Stone *et al.* came across a similar condition, but it was associated with pruritus and they coined the term "perianal inflammatory verrucous porokeratosis."⁶⁰ This rare condition has mostly been seen in adults.

- Ulceroproliferative variant: round ulcerated plaques, over the penis and scrotum.⁶¹
- Verrucous variant: keratotic and hypertrophic plaques and nodules in the genito-crural region¹⁴
- Penoscrotal variant: typically seen in young men in their third decade of life. Patients present with severely pruritic plaques and patches with a rough granular surface, distributed over the shaft of penis and anterior scrotum.⁶²

The genital variant occurs mainly in middle aged males, often with severe pruritus. Diagnosis is usually delayed due to atypical location and morphology.

The current consensus is that all genital porokeratosis can be grouped under a single entity named porokeratosis ptychotropica and all the genital types described as variants thereof. No etiological risk factor for this variant has been identified, unlike the others. Malignant transformation also usually does not occur.

Linear porokeratosis

In this variant, the lesions of porokeratosis are distributed in a linear fashion (may or may not be blaschkoid). During infancy or early childhood, linear arrangement of papules and plaques with the typical elevated peripheral ridge may be observed unilaterally on limbs usually and rarely on trunk, head and/ or neck [Figure 4]. The lesions usually follow a dermatomal distribution.⁶³⁻⁶⁸ Loss of heterozygosity has been proposed as the pathomechanism and this could be responsible for the higher chances of malignant transformation.⁶⁹ No inheritance is, however, reported. The incidence of malignancy reported with this variant is as high as 20%.

Zosteriform porokeratosis

In rare situations, lesions of porokeratosis may be seen to develop along a dermatome.⁷⁰

Punctate porokeratosis

The variant is typified by the development of numerous asymptomatic, minute, hyperkeratotic papules within, raised margins distributed over the palms and soles [Figures 5 and 6]. Patients may have other variants of porokeratosis (classical type and linear), in association with punctate porokeratosis.

Porokeratosis palmaris et plantaris disseminata

Initially, the lesions are small papules with a hyperpigmented, atrophic centres and elevated peripheral ridges distributed over the palms and soles. Eventually, the lesions spread to involve the entire body, including the mucosae. Adolescent males are the most commonly affected. This variant of

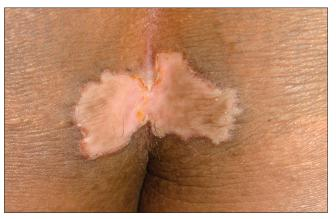

Figure 3: Classic butterfly lesion of porokeratosis ptychotropica

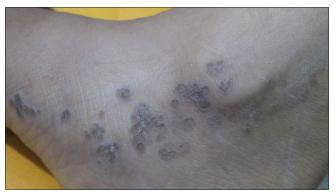

Figure 4: Linear porokeratosis on the foot and ankle

porokeratosis too has been reported to undergo malignant transformation.⁷¹⁻⁷³

Giant porokeratosis

Rarely, the lesions of porokeratosis may enlarge to attain a dimension of 10–20 cm diameter, with the surrounding margin being elevated beyond 1 cm. These lesions have a high propensity to undergo malignant transformation.^{74,75}

Porokeratotic eccrine ostial and dermal ductal nevus

It is an uncommon benign nevoid disorder characterized by the development to f histological features of porokeratosis. It is considered to be an eccrine hamartoma, presenting at birth or early childhood with multiple punctate or keratotic papules distributed over the extremities. Involvement of the palms and soles is characteristically observed and lesions are often systematized.⁷⁶⁻⁸¹

Porokeratoma

Also known as porokeratotic acanthoma, it is a tumorlike acanthoma with features of porokeratosis (cornoid lamellation), commonly found on extremities, head and neck, chest and buttocks. It needs to be differentiated from porokeratosis of Mibelli. Clinically, it presents with scaly plaques, nodules with central hyperkeratosis and verrucous plaques. On histology, porokeratomas lack central epidermal atrophy (unlike porokeratosis) and cornoid lamellae are present throughout the stratum corneum instead of only at the borders (as in classical porokeratosis).⁸²⁻⁸⁶

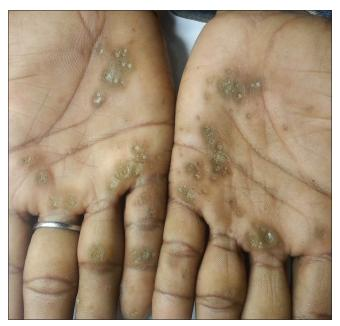

Figure 5: Punctate porokeratosis of palms

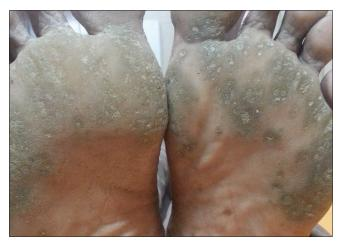

Figure 6: Punctate porokeratosis of soles

Porokeratotic lichen planus

This is a rare variant of porokeratosis, where in clinical and histopathological features of both conditions (lichen planus and porokeratosis) are present together.⁸⁷

Follicular porokeratosis

This variety presents with erythematous to brown papules with the surrounding keratotic ridge. Itching is mild and not always present. Dyskeratosis extending into the follicular infundibulum is the hallmark on histopathology.⁸⁸

Facial solar porokeratosis

Presentation with a few lesions on nasal and para nasal areas are described in this variant.

Reticulate porokeratosis

A reticulate variant, especially in the groins, has been reported.

Koebnerization and lichenification have also been reported in some variants⁸⁹ Rarely more than one type of porokeratosis may co-exist in a patient.

Dermoscopy

Dermoscopy of porokeratotic lesions reveals central brownish discoloration along with blue-gray dots, surrounded by a single hypopigmented band and a peripheral "white track."⁹⁰ Central scarring and enlarged capillaries are seen. Dermoscopy demonstrates iodine absorption by the cornoid lamella after polyvinyl-pyrrolidone-iodine application on the skin. The furrow ink test makes the ridge and rim more prominent. UV dermoscopy reveals a 'diamond neck lace' appearance at the borders.

Histopathology

The histologic hallmark is the presence of cornoid lamella, which is a tightly packed thin column of parakeratotic cells overlying a zone of focal hypogranulosis. It was regarded by Wade and Ackerman as a microscopic reaction pattern in 1980. It is an important diagnostic criterion that consists of a sloping column of parakeratosis associated with loss of the granular layer and underlying vacuolated keratinocytes, within a diffusely thin epidermis [Figure 7]. Lymphocytic inflammation of variable density, usually located in the papillary dermis, represents another reproducible finding. One may observe the presence of dyskeratotic keratinocytes below the spinous layer.⁹¹ The papillary dermis beneath the cornoid lamella contains a moderately dense inflammatory infiltrate and dilated capillaries. The cornoid lamella sometimes focally extends into the hair follicles and intra epidermal eccrine sweat gland ducts.

Cornoid lamellae are usually solitary and located on one side of the clinical lesion in biopsies of classical porokeratosis of Mibelli. However, multiple cornoid lamellae have been observed in porokeratoma, penoscrotal porokeratosis and porokeratosis ptychotropica. They may develop around the adnexae (follicular infundibula and eccrine ostia) in porokeratotic eccrine ostial and dermal duct nevi. The presence of cornoid lamellae in the absence of classical clinical features of porokeratosis has been suggested to be an epidermal reaction pattern, which could be steroid-responsive or a forme fruste of longstanding disease.^{92,93} Rarely, dermal amyloid deposits may be noted in cases of verrucous porokeratosis in underlying tuberculosis cases.⁹⁴

Viral warts, actinic keratoses and some ichthyoses like ichthyosis hystrix may also show cornoid lamellae on histology.⁹⁵ Psoriasis vulgaris, dermatomyositis (Wong type), atypical keratosis lichenoides chronica (atypical Nekam's disease), pachyonychia congenita, verrucous epidermal nevus, squamous and basal cell carcinoma scan rarely show cornoid lamellae. All of these conditions can be considered as histological mimickers of porokeratosis.

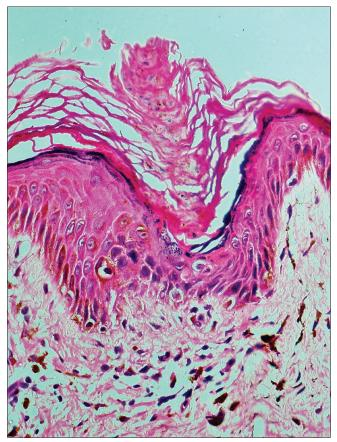

Figure 7: Cornoid lamella on histopathology. H&E stain: × 400

Reflectance photo microscopy can also be used as a mode of diagnosis. It is found to correlate well withhorizontal biopsy and dermoscopic findings. Architectural disarray with loss of normal "honeycomb" pattern is seen in the center of the lesion, while in the periphery, less refractile destructured areas containing more refractile amorphous substance correlating with cornoid lamella is present.

Differential Diagnosis

The classical type is usually too typical in its appearance to be mistaken for some other entity. However, minute lesions of porokeratosis may be confused with actinic keratoses, stucco keratoses, verruca plana, lichen sclerosus et atrophicus, lichen planus and acrokeratosis verruciformis.

Differential diagnosis of disseminated superficial actinic porokeratosis includes guttate psoriasis, actinic keratosis, tinea corporis and pityriasis rosea.

The diagnosis of genitocrural porokeratosis is difficult and it closely mimics inverse psoriasis, tuberculosis verrucose cutis, viral warts, verrucous lichen planus, lichen simplex chronicus, lichen sclerosus, dermatophytosis, candidiasis, secondary syphilis, acrodermatitis enteropathica, epidermal nevus, Hailey-Hailey disease, Darier disease and extramammary Paget disease.

Punctate porokeratosis should be differentiated from punctate keratoderma and plantar warts. Porokeratotic

eccrine ostial and dermal ductal nevus is usually confused with nevus comedonicus, linear verrucous epidermal nevus, inflammatory linear verrucous epidermal nevus (ILVEN), linear psoriasis, linear porokeratosis, dilated pore nevus, linear lichen planus, punctate palmoplantar keratoderma and punctate porokeratosis. Histopathology helps in differentiating the differentials from each other.

Complications

Long standing cases of porokeratosis may undergo malignant transformation (Bowen disease, squamous cell carcinoma, basal cell carcinoma and melanoma). Other complications include ulceration, soft-tissue destruction, disfigurement,⁹⁶ pseudoainhum with amputation and development of cutaneous horn.^{74,97}

Transformation to malignancies

Premalignant lesions such as Bowen disease, cutaneous horns and dysplasia may develop in longstanding cases of porokeratosis, eventually progressing toward malignancy.98-103 Squamous cell carcinomas may develop in 7.5-11% cases of longstanding porokeratosis.9,72,74,75,104-110 Risk factors for development of malignancies are prolonged duration, large size, linear distribution, older age, immunocompromise and ionizing radiation. Linear porokeratosis is the commonest variant to become malignant (20%). Other variants which have been reported to undergo malignant transformation are porokeratosis of Mibelli (7.5%), porokeratosis palmaris et plantaris and disseminated superficial actinic porokeratosis (3.4%). Porokeratosis ptychotropica has been reported to turn malignant in a single patient. The pathomechanism behind malignant transformation is not clear, but chromosomal instability and reduced immunesurveillance with overexpression of p53 are thought to contribute.¹¹¹⁻¹¹³ Rarely, squamous cell carcinomadeveloping in porokeratosis may metastasize, leading to death of the patient.¹¹⁴

A few cases of melanoma have also been reported in porokeratosis.¹¹⁵ Melanocytic hyperplasia in porokeratotic lesions, especially disseminated superficial actinic porokeratosis, has been demonstrated probably due to high UV exposure leading to this condition.

Treatment

General measures include avoidance of triggering factors and addressing the underlying cause of immunosuppression (if any). Strict photo protection and application of sunscreens and emollients are advisable. Looking out for any signs of malignancy is another corner stones of management.

Topical measures

- Steroids: Because of their anti-inflammatory properties, they provide relief in cases associated with itching and burning.
- 5-fluorouracil: It interferes with DNA replication and transcription of DNA to RNA and acts by down regulating the proliferation of abnormal keratinocytes.

1-5 % 5-fluorouracil cream may be used thrice weekly, till ulceration develops.¹¹⁶

- Vitamin D analogs: They down regulate the calcium induced differentiation of keratinocytes. Twicedaily application of calcipotriene cream (0.005%) or tacalcitol gives good results, especially in disseminated superficial actinic porokeratosis.^{117,118}
- Retinoids: They reduce the proliferation of abnormal keratinocytes, thereby decreasing the chance of malignant transformation as well. Tretinoin 0.025% and 0.05% creams can be used.
- Imiquimod 5% cream: It acts through Toll-like receptors and induces the secretion of interferon-alpha, leading to regression of the lesions of porokeratosis.
- Topical diclofenac (3%) cream: This has been shown to provide good results

Systemic measures

 Retinoids: Oral isotretinoin 0.25 – 1.5mg/kg/d has been shown to provide satisfactory results.¹¹⁹ It may be combined with topical 5-fluorouracil¹²⁰ Etretinate has also been used successfully in cases of disseminated porokeratosis.¹²¹Acitretin is another good option. Retinoids are continued till complete resolution of lesions. They should be avoided in women of reproductive age due to possibility of teratogenicity.

Procedures

Surgical excision,¹²² diamond fraise dermabrasion, CO2 laser,¹²³ pulsed dye laser,¹²⁴ erbium laser¹²⁵ or cryotherapy are indicated when medical therapy does not give satisfactory results. Laser therapy may bring satisfactory cosmetic results when it comes to disseminated superficial actinic porokeratosis, porokeratosis of Mibelli and reticulate porokeratosis. Surgical treatment and cryotherapy are preferred in areas where topical agents are contraindicated or difficult to be applied. If malignant transformation is suspected, a skin biopsy or surgical excision with histopathology is mandatory.

Newer modalities

- Photodynamic therapy has been recently tried, with some beneficial effects reported.¹²⁶
- Treatment with inhibitors of HMG-CoA reductase or other preceding steps in the mevalonate biosynthetic pathway may represent a future therapeutic approach.¹²⁷
- Ingenol mebutate and oral alitretinoin have been tried with favorable results.¹²⁸

Conclusion

Porokeratosis is usually a benign dermatosis, except some variants (linear and giant) where aggressive treatment is required to prevent the development of malignancies. Patients with genitocrural porokeratosis, disseminated superficial actinic porokeratosis and disseminated superficial porokeratosis are often difficult to manage and the search for an effective and safe modality goes on. The abnormalities in mevalonate metabolism now being the prime pathogenetic theory, future therapeutic modalities of this enigmatic disease may likely be based on this pathway.

Declaration of patient consent

The authors certify that they have obtained all appropriate patient consent.

Financial support and sponsorship

Nil.

Conflicts of interest

There are no conflicts of interest.

References

- 1. Reed RJ, Leone P. Porokeratosis-a mutant clonal keratosis of the epidermis. Arch Dermatol 1970;101:340-7.
- Vasudevan B, Chatterjee M, Grewal R, Rana V, Lodha N. A case of disseminated superficial porokeratosis associated with giant porokeratosis in pregnancy. Indian J Dermatol 2014;59:492-4.
- 3. Neumann I. Dermatitis circumscripta herpetiformis. Vierteljahrsschrift Dermatol Syphilis Wein 1875;2:41-52.
- 4. Mibelli V. Contribution to the study of hyperkeratosis of sweat canals (porokeratosis). G Ital Dermatol Vener Turin 1893;28:313-55.
- 5. Respighi E. Di una ipercheratosi non ancora descritta. G Ital Mal Veneree Pelle 1893;28:356-7.
- Andrews GC. Porokeratosis (Mibelli) disseminated and superficial type. Arch Dermatol Syphilol 1937;36:1111-4.
- Truffi M. Sur un cas de porokératose systemisée. Ann Dermatol Syphiligr 1905;6:521-3.
- 8. Chernosky ME, Freeman RG. Disseminated superficial actinic porokeratosis (DSAP). Arch Dermatol 1967;96:611-24.
- Guss SB, Osbourn RA, Lutzner MA. Porokeratosis plantaris, palmaris, et disseminata: A third type of porokeratosis. Arch Dermatol 1971;104:366-73.
- Schamroth JM, Zlotogorski A, Gilead L. Porokeratosis of mibelli. Overview and review of the literature. Acta Derm Venereol 1997;77:207-13.
- 11. Arfan B, Simeen BR. Porokeratosis: A review of unique group of keratinizing disorder. J Pak Assoc Dermatol 2004;14:130-9.
- 12. Sharquie KE, Al-Baghdady BA. Solar facial porokeratosis. J Dermatol 2003;30:216-21.
- Sharquie KE, AL-Hayani RK, Abdulwahhab WS. Porokeratosis of the scrotum. Our Dermatol Online 2016;7:84-6.
- Wallner JS, Fitzpatrick JE, Brice SL. Verrucous porokeratosis of Mibelli on the buttocks mimicking psoriasis. Cutis 2003;72:391-3.
- Biswas A. Cornoid lamellation revisited: Apropos of porokeratosis with emphasis on unusual clinicopathological variants. Am J Dermatopathol 2015;37:145-55.
- Palleschi GM, Torchia D. Porokeratosis of Mibelli and superficial disseminated porokeratosis. J Cutan Pathol 2008;35:253-5.
- Herranz P, Pizarro A, de Lucas R, Robayna MG, Rubio FA, Sanz A, et al. High incidence of porokeratosis in renal transplant recipients. Br J Dermatol 1997;136:176-9.
- Hernandez MH, Lai CH, Mallory SB. Disseminated porokeratosis associated with chronic renal failure: A new type of disseminated porokeratosis? Arch Dermatol 2000;136:1568-9.
- 19. Park BS, Moon SE, Kim JA. Disseminated superficial porokeratosis in a patient with chronic liver disease. J Dermatol 1997;24:485-7.
- Jang YH, Chun SJ, Kang WH, Lee ES. Eruptive disseminated superficial actinic porokeratosis in an immunocompetent host: Is this associated with herpes simplex virus or bacterial infection? J Am Acad Dermatol 2004;51:1018-9.
- Breneman DL, Breneman JC. Cutaneous T-cell lymphoma mimicking porokeratosis of Mibelli. J Am Acad Dermatol 1993;29:1046-8.
- 22. Kanitakis J, Euvrard S, Faure M, Claudy A. Porokeratosis and

immunosuppression. Eur J Dermatol 1998;8:459-65.

- 23. Gilead I, Guberman D, Zlotogorski A, Vardy DA, Klaus SN. Immunosuppression-induced porokeratosis of Mibelli: Complete regression of lesions upon cessation of immunosuppressive therapy. J Eur Acad Derm Venereol 1995;5:170-2.
- D, Spiliopoulos T. Disseminated 24. Tsambaos superficial porokeratosis: Complete remission subsequent to discontinuation of immunosuppression. J Am Acad Dermatol 1993;28:651-2.
- 25. Kono T, Kobayashi H, Ishii M, Nishiguchi S, Taniguchi S. Synchronous development of disseminated superficial porokeratosis and hepatitis C virus-related hepatocellular carcinoma. J Am Acad Dermatol 2000;43:966-8.
- 26. Zhang ZH, Wang ZM, Crosby M, Wang HF, Xiang LH, Luan J, et al. Gene expression profiling of porokeratosis. J Cutan Pathol 2008:35:1058-62.
- 27. Shen CS, Tabata K, Matsuki M, Goto T, Yokochi T, Yamanishi, K. Premature apoptosis of keratinocytes and the dysregulation of keratinization in porokeratosis. Br J Dermatol2002;147:498-502.
- 28. Zhang Z, Li C, Wu F, Ma R, Luan J, Yang F, et al. Genomic variations of the mevalonate pathway in porokeratosis. Elife2015;4:e06322.
- 29. Pastar I, Stojadinovic O, Sawaya AP, Stone RC, Lindley LE, Ojeh N, et al. Skin metabolite, farnesyl pyrophosphate, regulates epidermal response to inflammation, oxidative stressand migration. J Cell Physiol2016;231:2452-63.
- 30 Luan J, Niu Z, Zhang J, Crosby ME, Zhang Z, Chu X, et al. A novel locus for disseminated superficial actinic porokeratosis maps to chromosome 16q24.1-24.3. Hum Genet2011;129:329-34.
- 31. Buhl T, Wienrich BG, Sieblist C, Schön MP, Seitz CS. Development of segmental superficial actinic porokeratosis during immunosuppressive therapy for pemphigus vulgaris. Acta Derm Venereol 2010;90:212-3.
- 32. Happle R. A rule concerning the segmental manifestation of autosomal dominant skin disorders. Review of clinical examples providing evidence for dichotomous types of severity. Arch Dermatol 1997;133:1505-9.
- 33. Guillot P, Taieb A, Fontan A. Linear Mibelli Porokératosis in monozygotic binoculars. Ann Dermatol Venereol 1991;118:519-24.
- 34. Nova MP, Goldberg LJ, Mattison T, Halperin A. Porokeratosis arising in a burn scar. J Am Acad Dermatol 1991:25:354-6.
- 35. Jung JY, Yeon JH, Ryu HS, Youn SW, Park KC, Huh CH, et al. Disseminated superficial porokeratosis developed by immunosuppression due to rheumatoid arthritis treatment. J Dermatol 2009;36:466-7.
- 36. Morgan E, Chelsea F, Holly K. A Rare Case of Bullous Eruptive Disseminated Porokeratosis, Case Reports; 2019. p. 124.
- 37. Tan LS, Chong WS. Porokeratosis in Singapore: An Asian perspective. Australas J Dermatol 2012;53:e40-4.
- Kumari S, Mathur M. Disseminated superficial actinic porokeratosis. 38. NJDVL 2010:9:22-4.
- 39. Vargas-Mora P, Morgado-Carrasco D, Fustà-Novell X. Porokeratosis: A Review of its Pathophysiology, Clinical Manifestations, Diagnosis, and Treatment. Actas Dermo-Sifiliográficas (English Edition) 2020;111:545-560.
- 40. Ricci C, Rosset A, Panizzon RG. Bullous and pruritic variant of disseminated superficial actinic porokeratosis: Successful treatment with Grenz rays. Dermatology 1999;199:328-31.
- 41. Kang BD, Kye YC, Kim SN. Disseminated superficial actinic porokeratosis with both typical and prurigo nodularis-like lesions. J Dermatol 2001;28:81-5.
- 42. Helfman RJ, Poulos EG. Reticulated porokeratosis: An unique variant of porokeratosis. Arch Dermatol 1985;121:1542-3.
- 43. Sengupta S, Das JK, Gangopadhyay A. Porokeratosis confined to the genital area: A report of three cases. Indian J Dermatol Venereol Leprol 2008:74:80.
- 44. Chen TJ, Chou YC, Chen CH, Kuo TT, Hong HS. Genital porokeratosis: A series of 10 patients and review of the literature. Br J Dermatol 2006;155:325-9.
- 45. Kienast AK, Hoeger PH. Penile linear porokeratosis in a child: A case report. Pediatric Dermatol 2009;26:216-7.
- 46. Wanat KA, Gormley RH, Bennett DD, Kovarik CL. Genitogluteal porokeratosis involving the scrotum: An unusual presentation of an

uncommon disease. J Cutan Pathol 2012;39:72-4.

- 47. Gu CY, Zhang CF, Chen LJ, Xiang LH, Zheng ZZ. Clinical analysis and etiology of porokeratosis. Exp Ther Med 2014;8:737-41.
- 48. Joshi R, Minni K. Genitogluteal porokeratosis: A clinical review. Clin Cosmet Investig Dermatol 2018;11:219-29.
- 49. Levell NJ, Bewley AP, Levene GM. Porokeratosis of Mibelli on the penis, scrotum and natal cleft. Clin Exp Dermatol 1994;19:77-8.
- Neri I, Marzaduri S, Passarini B, Patrizi A. Genital porokeratosis of 50. Mibelli. Genitourin Med 1995:71:410-1.
- 51. Tangoren IA, Weinberg JM, Ioffreda M, Werth VP, James WD. Penile porokeratosis of Mibelli. J Am Acad Dermatol 1997;36:479-81.
- Tebet AC, Oliveira TG, Oliveira AR, Moriya FS, Filho OJ, Cucé LC. 52. Porokeratosis ptychotropica. An Bras Dermatol 2016;91:134-6.
- 53. Veasey JV, Dalapicola MC, Lellis RF, Campaner AB, da Silveira ManzioneT, Rodrigues MC. Porokeratosis ptychotropica: A rare manifestation with typical histological exam. An Bras Dermatol 2016;91:496-8.
- 54. Pitney L, Weedon D, Pitney M. Porokeratosis ptychotropica: A rare variant with discrete lesions. Australas J Dermatol 2015;56:e28-9.
- 55. D'Souza P, Dhali TK, Arora S, Gupta H, Khanna U. Porokeratosis ptychotropica: A rare variant of porokeratosis. Dermatol Online J 2014;20:12.
- 56. Park JS, Kim IY, Chae IS, Ko DK, Chung H. A brownish verrucous plaque on the intergluteal cleft: Porokeratosis ptychotropica. Acta Derm Venereol 2013;93:254-5.
- 57. Corradin MT, Giulioni E, Forcione M. Porokeratosis ptychotropica. Eur J Dermatol 2011;21:416-7.
- 58. McGuigan K, Shurman D, Campanelli C, Lee JB. Porokeratosis ptychotropica: A clinically distinct variant of porokeratosis. J Am Acad Dermatol 2009;60:501-3.
- 59. Lucker GP, Happle R, Steijlen PM. An unusual case of porokeratosis involving the natal cleft: Porokeratosis ptychotropica? Br J Dermatol 1995:132:150-1.
- 60. Stone N, Ratnavel R, Wilkinson JD. Bilateral perianal inflammatory verrucous porokeratosis (porokeratosis ptychotropica). Br J Dermatol 1999:140:553-5.
- 61. Watanabe T, Murakami T, Okochi H, Kikuchi K, Furue M. Ulcerative porokeratosis. Dermatology 1998;196:256-9.
- 62. Joshi R, Jadhav Y. Penoscrotal porokeratosis: A distinct entity. Indian Dermatol Online J 2015;6:339-41.
- 63. Basu D, Podder I, Das A. Linear porokeratosis over the face: An unusual presentation. Indian J Paediatr Dermatol 2016;17:218-20.
- 64. Das D, Ghosh A, Das A. Unilateral linear porokeratosis. Indian Pediatr 2013;50:981.
- 65. Malhotra SK, Puri KJ, Goyal T, Chahal KS. Linear porokeratosis. Dermatol Online J 2007;13:15.
- Agrawal SN, Pawar PC, Dhillan PV. Linear porokeratosis: An unusual 66. presentation. Indian J Dermatol 2014;59:318.
- 67. Kudligi C, Bhagwat PV, Giriyan SS, Eshwarrao MS. Unilateral systematized linear porokeratosis: A report of a rare case. Indian J Dermatol 2011;56:452-3.
- 68. Laxmisha C, Thappa DM, Karthikeyan K, Jayanthi S. Linear porokeratosis along Blaschko's lines. Indian J Dermatol 2003;48:167-9.
- 69 Hubler WR, Michaelson JD, Knox JM. Linear porokeratosis. Cutis 1974;14:61-3.
- 70. Goldner R. Zosteriform porokeratosis of Mibelli. Arch Dermatol 1971;104:425-6.
- 71. Patrizi A. Porokeratosis palmaris et plantaris disseminata: An unusual clinical presentation. J Am Acad Dermatol 1989;21:415-8
- 72. Seishima M, Izumi T, Oyama Z, Maeda M. Squamous cell carcinoma arising from lesions of porokeratosis palmaris et plantaris disseminata. Eur J Dermatol 2000;10:47880.
- 73. Taub J, Steinberg M. Porokeratosis plantaris discreta: A previously unrecognized dermatologic entity. Int J Dermatol 1970;9:83-90.
- 74. Mandal RK, Das A, Kumar P. Giant porokeratosis with overlying cutaneous horn and squamous cell carcinoma. Indian J Dermatol Venereol Leprol 2017;83:66-7.
- 75. Sawai T, Hayakawa H, Danno K, Miyauchi H, Uehara M. Squamous cell carcinoma arising from giant porokeratosis: A case with extensive metastasis and hypercalcemia. J Am Acad Dermatol 1996;34:507-9.

- 76. Bandyopadhyay D, Saha A, Das D, Das A. Porokeratotic eccrine ostial and dermal duct nevus. Indian Dermatol Online J 2015;6:117-9.
- Masferrer E, Vicente MA, Vila JB, Rovira C, Enseñat MA. Porokeratotic eccrine ostial and dermal duct naevus: Report of 10 cases. J Eur Acad Dermatol Venereol 2010;24:847-51.
- Cambiaghi S, Gianotti R, Caputo R. Widespread porokeratotic eccrine ostial and dermal duct nevus along Blaschko lines. Pediatr Dermatol 2007;24:162-7.
- 79. Pathak D, Kubba R, Kubba A. Porokeratotic eccrine ostial and dermal duct nevus. Indian J Dermatol Venereol Leprol 2011;77:174-6.
- Mondal A, Kumar P, Das A, Debbarman P, Mandal RK. Porokeratotic eccrine ostial and dermal duct nevus: A noteworthy presentation. Indian Dermatol Online J 2015;6:130-1.
- Kumar P, Mondal AK, Ghosh K, Mondal A, Gharami RC, Chowdhury SN. Multiple keratotic papules on palm. Dermatol Online J 2012;18:10.
- Batalla A, Rosón E, de la Torre C. Porokeratoma: A different entity or a variant of verrucous (hyperkeratotic) porokeratosis? Indian J Dermatol 2013;58:158.
- Kanitakis J, Rival-Tringali AL, Chouvet B, Vignot E, Claudy A, Faure M. Porokeratoma (porokeratotic acanthoma): Immunohistological study of a new case. J Cutan Pathol 2009;36:804-7.
- Tan Q, Tan C. Porokeratotic acanthoma. J Dtsch Dermatol Ges 2015;13:151-3.
- Chen AM, Gao Y, Li N. A case report of porokeratoma. Chin J Dermatol 2013;46:191-2.
- Walsh SN, Hurt MA, Cruz DJ. Porokeratoma. Am J Surg Pathol 2007;31:1897-901.
- Dhanta A, Kansal NK, Durgapal P, Divyalakshmi C. Porokeratotic lichen planus. J Dtsch Dermatol Ges 2019;17:1063-5.
- Zhao M, Sanusi T, Zhao Y,Huang C, Chen S.Porokeratosis with follicular involvement: Report of three cases and review of literatures. Int J Clin Exp Pathol2015;8:4248-52.
- Soni R, Phiske M, Kanade P, John J, Joshi R, Shylaja S. Eruptive pruritic papular porokeratosis: A rare variant of porokeratosis. Indian J Dermatol 2021;66:212-4
- Delfino M, Argenziano G, Nino M. Dermoscopy for the diagnosis of porokeratosis. J Eur Acad Dermatol Venereol 2004;18:194-5.
- Ito M, Fujiwara H, Maruyama T, Oguro K, Ishihara O, Sato Y. Morphogenesis of the cornoid lamella: Histochemical, immunohistochemical, and ultrastructural study of porokeratosis. J Cutan Pathol 1991;18:247-56.
- Tran H, Bossenbroek NM, Rosenman K, Meehan SA, Sanchez M, Prystowsky S. Steroid responsive facial eruption with cornoid lamellae-a possible new entity. Dermatol Online J 2008;14:19.
- Joshi R, Mehta SG. Pruritic porokeratotic peno-scrotal plaques: Porokeratosis or porokeratotic epidermal reaction pattern? A report of 10 cases. Indian J Dermatol Venereol Leprol 2014;80:24-8.
- Yu YF, Wu YH. Verrucous porokeratosis (porokeratosis ptychotropica) with dermal amyloid deposits. Dermatol Sin 2013;31:145-8.
- Braun-Falco O, Schurig V, Meurer M, Klepzig K. Ichthyosis hystrix with parakeratosis in the form of cornoid lamellae. Hautarzt 1985;36:132-41.
- Rahbari H, Fazel Z, Mehregan AH. Destructive facial porokeratosis. J Am Acad Dermatol 1995;33:1049-50.
- Ramesh V, Misra RS, Mahaur BS. Pseudoainhum in porokeratosis of Mibelli. Cutis 1992;49:129-30.
- 98. Riyaz N. Porokeratosis and malignancy: Incidental or causal association? Indian Dermatol Online J 2015;6:452-3.
- Taylor AM, Hamden DG, Fairburn EA. Chromosomal instability associated with susceptibility to malignant disease in patients with porokeratosis of Mibelli. J Natl Cancer Inst 1973;51:371-8.
- Coskey RJ, Mehregan A. Bowen disease associated with porokeratosis of Mibelli. Arch Dermatol 1975;111:1480-1.
- Riyaz N, Nair VL. Multiple cutaneous horns arising from porokeratosis. Indian J Dermatol Venereol Leprol 1994;60:151-2.
- 102. Yesudian DP, Krishnan SG, Jayaraman M, Janaki VR, Yesudian P. Occurrence of squamous cell carcinoma and multiple cutaneous horns in porokeratosis. Indian J Dermatol Venereol Leprol 1995;61:326-7.
- 103. Saritha M, Kumari R, Thappa DM, Rajesh NG, Verma SK. Benign giant cutaneous horn formed by giant porokeratosis of Mibelli with

dysplasia. Indian J Dermatol Venereol Leprol 2013;79:433-5.

- James WD, Rodman OG. Squamous cell carcinoma arising in porokeratosis of mibelli. Int J Dermatol 1986;25:389-91.
- 105. Sasson M, Krain AD. Porokeratosis and cutaneous malignancy. A review. Dermatol Surg 1996;22:339-42.
- 106. Sasaki S, Urano Y, Nakagawa K, Nagae H, Nakanishi H, Arase S. Linear porokeratosis with multiple squamous cell carcinomas: Study of p53 expression in porokeratosis and squamous cell carcinoma. Br J Dermatol 1996;134:1151-3.
- 107. Yang HY, Nam TS, Kim YT, Kim JH. A case of squamous cell carcinoma and Bowen's disease associated with superficial disseminated porokeratosis. Ann Dermatol 1990;2:31-4.
- Leache A, de Delás JS, Doval JV, Lozano MD, Quintanilla E. Squamous cell carcinoma arising from a lesion of disseminated superficial actinic porokeratosis. Clin Exp Dermatol 1991;16:460-2.
- 109. Lozinski AZ, Fisher BK, Walter JB, Fitzpatrick PJ. Metastatic squamous cell carcinoma in linear porokeratosis of Mibelli. J Am Acad Dermatol 1987;16:448-51.
- Sharquie KE, Al-Jaralla FA. A case of porokeratosis of hands and feet turning into a squamous cell carcinoma. Am J Dermatol Venereol 2019;8:15-8.
- Magee JW, McCalmont TH, LeBoit PE. Overexpression of p53 tumor suppressor protein in porokeratosis. Arch Dermatol 1994;130:187-90.
- 112. Ninomiya Y, Urano Y, Yoshimoto K, Iwahana H, Sasaki S, Arase S. p53 gene mutation analysis in porokeratosis and porokeratosis-associated squamous cell carcinoma. J Dermatol Sci 1997;14:173-8.
- Urano Y, Sasaki S, Ninomiya Y, Oura H, Arase S. Immunohistochemical detection of p53 tumor suppressor protein in porokeratosis. J Dermatol 1996;23:365-8.
- 114. Zhang F, Bai W, Sun S, Li N, Zhang X. Squamous cell carcinoma arising from giant porokeratosis and rare postoperative recurrence and metastasis: A case report. Medicine (Baltimore) 2020;99:e18697.
- 115. Lopes LN, Gouveia AI, Soares-Almeida L, Sacramento-Marques M, Filipe P. Porokeratosis and malignant melanoma: A causal or incidental association? Indian Dermatol Online J 2015;6:451-2.
- McDonald SG, Peterka ES. Porokeratosis (Mibelli): Treatment with topical 5-fluorouracil. J Am Acad Dermatol 1983;8:107-10.
- Böhm M, Luger TA, Bonsmann G. Disseminated superficial actinic porokeratosis: Treatment with topical tacalcitol. J Am Acad Dermatol 1999;40:479-80.
- 118. Thiers BH. The use of topical calcipotriene/calcipotriol in conditions other than plaque-type psoriasis. J Am Acad Dermatol 1997;7:S69-71.
- McCallister RE, Estes SA, Yarbrough CL. Porokeratosis plantaris, palmaris, et disseminata: Report of a case and treatment with isotretinoin. J Am Acad Dermatol 1985;13:598-603.
- 120. Sander CA, Pfeiffer C, Kligman AM, Plewig G. Chemotherapy for disseminated actinic keratoses with 5-fluorouracil and isotretinoin. J Am Acad Dermatol 1997;36:236-8.
- 121. Danno K. Etretinate treatment in disseminated porokeratosis. J Dermatol 1988;15:440-4.
- Scheiba N, Enk A, Proske S, Hartschuh W. Porokeratosis ptychotropica: Successful treatment with the dermatome. Dermatol Surg 2010;36:257-60.
- 123. Rabbin PE, Baldwin HE. Treatment of porokeratosis of Mibelli with CO₂ laser vaporization versus surgical excision with split-thickness skin graft. A comparison. Dermatol Surg Oncol 1993;19:199-202.
- 124. Alster TS, Nanni CA. Successful treatment of porokeratosis with 585 nm pulsed dye laser irradiation. Cutis 1999;63:265-6.
- 125. Wong JW, Summers EM, Taylor MB, Harris RM. Porokeratotic eccrine ostial and dermal duct nevus treated with a combination erbium/CO₂ laser: A case and brief review. Dermatol Online J 2011;17:10.
- 126. Fernández-Guarino M, Harto A, Pérez-Garcia B, Martin-González M, Urrutia S, Jaén P. Photodynamic therapy in disseminated superficial actinic porokeratosis. J Eur Acad Dermatol Venereol 2009;23:176-7.
- 127. Atzmony L, Lim YH, Hamilton C, Leventhal JS, Wagner A, Paller AS, Choate KA. Topical cholesterol/lovastatin for the treatment of porokeratosis: A pathogenesis-directed therapy. J Am Acad Dermatol 2020;82:23-131.
- Anderson I, Routt ET, Jim On SC. Disseminated superficial actinic porokeratosis treated with ingenol mebutate gel 0.05. Cutis 2017;99:E36-9.