





**Figure 1c:** Product application



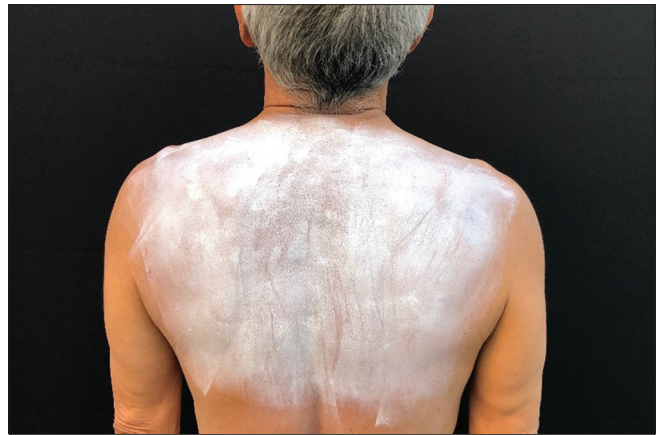

**Figure 1d:** Good coverage of the back

**Declaration of patient consent**

The authors certify that they have obtained all appropriate patient consent.

**Financial support and sponsorship**

Nil.

**Conflicts of interest**

There are no conflicts of interest.

***Paula Hitomi Sakiyama, Gerson Dellatorre***

Department of Dermatology, Hospital Santa Casa de Curitiba, Paraná, Brazil

**Corresponding author:**

Dr. Gerson Dellatorre,

Department of Dermatology, Hospital Santa Casa de Curitiba, Alameda Prudente de Moraes, 1250, Curitiba, Paraná 80430-220, Brazil.

dellatorre@gmail.com

**References**

1. Berger TG, Shive M, Harper GM. Pruritus in the older patient: A clinical review. *JAMA* 2013;310:2443-50.
2. Grover S, Narasimhalu CR. A clinical study of skin changes in geriatric population. *Indian J Dermatol Venereol Leprol* 2009;75:305-6.
3. Armitage R, Nellums LB. COVID-19 and the consequences of isolating the elderly. *Lancet Public Health* 2020;5:e256.