Atrichia congenita with papular lesions

Sir,

Atrichia congenita with papular lesions (APL) represents a complex and heterogenous group of genodermatoses characterized clinically by complete and irreversible hair loss shortly after birth, and is associated with the development of keratin-filled cysts over the body resulting from homozygous mutations in the hairless gene (HR).^[1]

A 38-year-old lady presented with complete loss of hair on the body. She had scanty scalp hair at birth which was gradually lost. At 1 year of age, she developed multiple skin colored lesions on the face and body, which progressively increased in number. By the

age of 2 years, she had complete loss of scalp and body hair. Her alopecia was unresponsive to therapy [Figure 1]. She did not give a history of delayed milestones, decreased sweating, dimness of vision, decreased hearing, seizures, atopy, or bone pains. She was born of a second degree consanguineous marriage. Her siblings were asymptomatic. None of her family members had similar complaints.

On examination, she had complete absence of hair on the body and scalp. Multiple skin colored smooth papules and nodules of size 0.5–2 cm were present on the entire body. Suture lines on the scalp were hypopigmented. She had no abnormalities related to her mucosae, nails, teeth and sweat glands. Her palms and soles were normal. She had no bony abnormalities, dysmorphic features or systemic involvement.

The differential diagnoses considered for this patient included Alopecia universalis, APL, Vitamin D dependent rickets type II and Ectodermal dysplasia.

A skin biopsy from a nodule on the right forearm revealed multiple dermal cysts containing keratinous material. No normal hair follicles were visualized. There was no evidence of inflammation [Figure 2].

Based on the clinical presentation and histopathology, a diagnosis of APL was made.

APL is a rare, autosomal recessive form of total alopecia of the scalp, eyebrows, eyelashes, axillary and pubic hair, characterized by hair loss soon after birth and the development of keratin-filled cysts over extensive areas of the body. The patients have normal development, hearing, teeth and nails. There are no abnormalities of sweating. Heterozygous individuals have normal hair and are clinically indistinguishable from genotypically normal persons. [2] This condition has been noted for decades among gypsies known as Irish Travelers, who have existed as a distinct indigenous ethnic minority within Ireland. It was first referred to as congenital atrichia by Ahmad *et al.* [3]

The hair matrix cells in APL appear to undergo a premature and massive apoptosis, together with a concomitant decline in *Bcl-2* expression, a loss of Neural Cell Adhesion Molecule (NCAM) positivity, and a disconnection from the overlying epithelial sheath essential for the movement of the dermal papilla. As a consequence, the hair bulbs and dermal papillae remain stranded in the dermis, and indispensable messages between the dermal papillae and stem cells in the bulge are not transmitted, so no further hair growth occurs.^[2]

The molecular basis of this disease remains obscure. Mutations in the human hairless gene located on chromosome 8p21.2 which encodes a putative single zinc-finger transcription factor protein are believed to regulate catagen remodeling in the hair cycle. A missense mutation (C622G) in the zinc-finger domain of the human hairless gene, a single base pair deletion (3434del C) in the hairless gene and deletion mutations in exons 2 and 8 of the human hairless gene have been described in APL. Phenotypic heterogenicity suggests different roles for different regions of the hairless gene mutated in APL. [2]

Miller et al.[4] reported a patient with Vitamin D

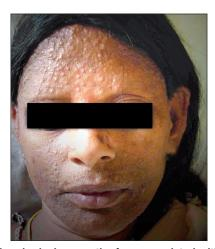

Figure 1: Papular lesions on the face associated with universal alopecia. Patient is wearing a wig

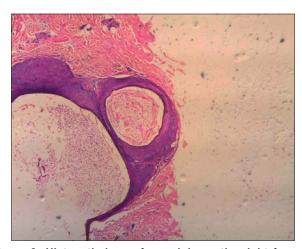

Figure 2: Histopathology of a nodule on the right forearm revealed multiple dermal cysts containing kerationus material. No normal hair follicles were visualized. There was no evidence of inflammation (H and E, ×40)

Table 1: Diagnostic criteria for APL

Major criteria (4 out of 5 required for diagnosis)

- Permanent and complete absence of scalp hair by the first few months of life
- Few to widespread smooth, whitish, or milia-like papules on the face, scalp, arms, elbows, thighs or knees from infancy or childhood
- 3. Replacement of mature hair follicle structures by follicular cysts filled with cornified material in scalp histology
- 4. Mutation(s) in the human hairless gene through genetic testing
- Clinical and/or molecular exclusion of vitamin D dependent rickets

Minor criteria (supplementary criteria)

- 1. Family history of consanguinity
- Absence of secondary axillary, pubic, or body hair growth and/ or sparse eyebrows and eyelashes
- Normal growth and development, including normal bones, teeth, nails and sweating
- 4. Whitish-hypopigmented streaks on the scalp
- 5. Lack of response to any treatment modality

resistant rickets type IIA, a compound heterozygote for mutations in the Vitamin D receptor gene (VDR) in which the phenotype of atrichia with papular lesions was identical to that seen in patients carrying mutations in the HR gene. It is hypothesized that the VDR and HR genes, which are both zinc-finger proteins, may be in the same genetic pathway that controls postnatal cycling of the hair follicle.^[4]

Yip *et al.*^[5] proposed revised clinical criteria for APL based on their personal observation and have made a retrospective analysis of cases described in literature. These features are listed in Table 1.

Published estimates of the prevalence of APL remain surprisingly low, considering that pathogenetic mutations in HR have been found in distinct populations around the world. [2] APL is more common than previously thought and is often mistaken for the putative autoimmune form of alopecia universalis. [5]

ACKNOWLEDGMENTS

We would like to acknowledge the contributions of Dr. Priva Aley Joseph MD, Dr. Joyce Ponnaiya MD and Dr. Mary Jacob DVD MNAMS.

Mary Thomas, Sheela Daniel

Department of Dermatology, Schieffelin Institute of Health Research and Leprosy Center, Karigiri, Vellore, Tamil Nadu, India

Address for correspondence: Dr. Mary Thomas, Bangalore Baptist Hospital, Bellary Road, Hebbal, Bangalore- 560024, India. E-mail: mary thomas121@yahoo.com

Access this article online	
Quick Response Code:	Website: www.ijdvl.com
	DOI: 10.4103/0378-6323.74994

REFERENCES

- Indelman M, Bergman R, Lestringant GG, Peer G, Sprecher E. Compound heterozygosity for mutations in the hairless gene causes atrichia with papular lesions. Br J Dermatol 2003;148:553-7.
- Online Mendelian Inheritance in Man, OMIM (TM). Johns Hopkins University, Baltimore, MD. MIM Number: {209500}. Available from: http://www.ncbi.nlm.nih.gov/entrez/dispomim. cgi?id=209500 [last cited on 2003 May 9].
- Ahmad W, Panteleyev AA, Christiano AM. The molecular basis of congenital atrichia in humans and mice: Mutations in the hairless gene (Symposium Proceedings/the Society for Investigative Dermatology). J Invest Dermatol 1999;4:240-3.
- Miller J, Djabali K, Chen T, Liu Y, Ioffreda M, Lyle S, et al. Atrichia caused by mutations in the vitamin D receptor gene is a phenocopy of generalized atrichia caused by mutations in the hairless gene. J Invest Dermatol 2001;117:612-7.
- Zlotogorski A, Panteleyev AA, Aita VM, Christiano AM. Clinical and molecular diagnostic criteria of congenital atrichia with papular lesions. J Invest Dermatol 2001;117:1662-5.