Linear scleroderma with partial anonychia

Sir,

Linear scleroderma, a variant of morphea, is characterized by band-like induration of the skin, often with pigmentary changes, and it frequently occurs in children in the first or second decade.^[1] The limbs are most commonly affected followed by the face. Various studies have shown different rates of frequency of different morphologic variants of morphea. A study of 239 patients with morphea, of which 126 were children, showed that 22 (17.5%) of the children had linear scleroderma.^[2] Thus, although linear scleroderma is not a rare disease, yet, so far, no case of this condition with anonychia has been reported. We herein report a case of linear scleroderma with partial anonychia.

girl 22-year-old Indian А presented with hyperpigmented linear macular and thickened lesions extending from the ulnar side of the middle of the right forearm up to the ring and little fingers for the past 10 years. The lesion first appeared on the middle part of the ulnar side of the right forearm and gradually progressed to involve the dorsal aspect of the little and ring fingers within 5 years. This included involvement of the nail of the ring finger, which led to partial loss of nail plate. The disease process has remained localized and static for the last 5 years. There was no history suggestive of Raynaud's phenomenon and there were no systemic complaints. Examination showed a browncolored linear band-like lesion with irregular and sharp borders. The lesion was atrophic in the proximal part and demonstrated induration and binding down in the distal part [Figure 1]. Hair was absent on the affected parts. The lesion was encroaching on the nail apparatus of the ring finger where partial anonychia with a small remnant of nail plate and loss of cuticle were present [Figure 2]. There was ulnar deviation of the right ring finger and mild radial deviation of the little finger. Systemic examination was normal. Biopsy was taken from the proximal part of the lesion on the hand. Histopathology showed a sparse superficial and deep perivascular and periappendageal lymphohistiocytic infiltrate with occasional plasma cells [Figure 3]. There was marked thickening of collagen bundles in the reticular and papillary dermis. The thickened bundles were generally parallel to the epidermis and were closely packed to give a hyalinized appearance. These findings were consistent with the diagnosis of scleroderma. As the lesion of scleroderma visibly involved the nail apparatus and biopsy from the lesion showed typical features of scleroderma [Figure 3], we did not take nail matrix biopsy. Patient's urinalysis (routine and microscopy) was normal. Her rheumatoid factor was negative and antinuclear antibody (ANA) test revealed equivocal result.

Some patients with linear scleroderma may be at some risk for developing systemic collagen-vascular diseases.^[3] The present patient is being followedup closely due to her equivocal ANA result. Among different variants of morphea, there is only one report of anonychia in a patient with pansclerotic morphea of childhood.^[4] The same patient appears to have been reported again as part of a case series^[5] because several details (age, weight, laboratory investigations, treatment and outcome) of these two cases match. No

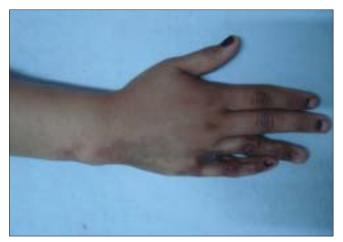

Figure 1: Clinical photograph showing linear scleroderma with partial anonychia

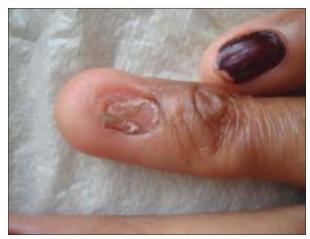

Figure 2: Close-up showing partial anonychia of the right ring finger

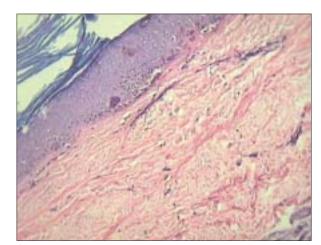

Figure 3: Histopathology showing sparse perivascular and periappendageal lymphohistiocytic infiltrate and marked thickening of collagen bundles giving a hyalinized appearance. (H and E, x100)

patient with linear scleroderma has been reported so far with anonychia. Basically, the loss of nail plate results from the involvement of the nail apparatus due to the sclerotic process. This change will be irreversible. Anonychia is generally described in textbooks as a congenital anomaly; acquired causes are usually trauma and lichen planus.^[6] The present case shows, for the first time, that linear scleroderma can cause anonychia thus documenting a so far unreported cause of acquired anonychia.

Sanjay Singh, Surendra Kumar

Department of Dermatology, Institute of Medical Sciences, Banaras Hindu University, Varanasi - 221 005, India

Address for correspondence: Dr. Sanjay Singh, C-9, New Medical Enclave, Banaras Hindu University, Varanasi - 221 005, India. E-mail: sanjaye2@gmail.com

DOI: 10.4103/0378-6323.57736 - PMID: 19915255

REFERENCES

- Falanga V, Killoran CE. Morphea. In: Wolff K, Goldsmith LA, Katz SI, Gilchrest BA, Paller AS, Leffell DJ, editors. Fitzpatrick's Dermatology in General Medicine. 7th ed. New York: McGraw-Hill; 2008. p. 543-6.
- Marzano AV, Menni S, Parodi A, Borghi A, Fuligni A, Fabbri P, *et al.* Localized scleroderma in adults and children. Clinical and laboratory investigations on 239 cases. Eur J Dermatol 2003;13:171-6.
- Woo TY, Rasmussen JE. Juvenile linear scleroderma associated with serological abnormalities. Arch Dermatol 1985;121:1403-5.
- Wollina U, Buslau M, Weyers W. Squamous cell carcinoma in pansclerotic morphea of childhood. Pediatr Dermatol 2002;19:151-4.
- 5. Wollina U, Buslau M, Heinig B, Petrov I, Unger E, Kyriopoulou E, *et al.* Disabling pansclerotic morphea of childhood poses a high risk of chronic ulceration of the skin and squamous cell carcinoma. Int J Low Extrem Wounds 2007;6:291-8.
- de Barkers DAR, Baran R, Dawber RPR. Disorders of nails. In: Burns T, Breathnach S, Cox N, Griffiths C, editors. Rook's Textbook of Dermatology. 7th ed. Oxford: Blackwell; 2004. p. 62.1-62.