chromosome 3p21. Because of these mutations, triacylglycerols accumulate in cytosolic droplets in multiple organs.^[1] Tzanck smear findings of DCS were not reported previously.

A 21-year-old man was admitted in the dermatology department with generalized ichthyosis present since birth. He had no family history of a similar condition. Dermatologic examination revealed generalized scaly skin lesions in face, abdomen, arms, and legs [Figure 11. There was marked involvement of flexures. The individual scales over the trunk were white. fine, translucent, and semiadherent while those on the face were grey brown scale-crust. Bullous lesions, erosions, and keratosis pilaris were absent. The palms, soles, teeth, and nails were normal. Ophthalmological examination revealed corticonuclear cataract, hyperopia, and ectropion. Audiological examination revealed bilateral sensory neural hearing loss. Abdominal and neurologic examinations were normal.

Laboratory parameters revealed increased levels of aspartate aminotransaminase (75 U/L; normal range: 0-40), alanine aminotransaminase (81 U/L; normal range: 0-40), and creatine phosphokinase (785 U/L; normal range: 25-175). The complete blood count, fasting blood sugar, renal function tests, thyroid function tests, lipid levels, albumin, and bilirubin were within normal range. Hepatitis markers were negative. Giemsa stained peripheral blood smear of patient showed lipid vacuoles in neutrophils consistent with Jordan's anomaly [Figure 2a]. Chest X-ray, electrocardiogram, electromyelography, cranial computerized tomography were normal. Abdominal ultrasonography revealed increased echotexture suggestive of grade II-III steatohepatitis. Liver biopsy was planned, but the patient did not allow.

After cleaning with alcohol, the skin of the face was grasped between the thumb and forefinger of the left hand. A superficial incision was made with a blade (no. 15) and the tissue was scraped through the incision. The cellular materials were then spread as a thin layer onto two microscopic slides and the air-dried specimens were stained by Giemsa. Tzanck smear examination showed vacuoles in the cytoplasm of keratinocytes [Figure 2b]. Histopathologic examination of skin biopsy confirmed lipid vacuoles in keratinocytes [Figure 3].

Based on the clinical, laboratory, and histological

Tzanck smear finding of Dorfman-Chanarin syndrome

Sir,

Dorfman-Chanarin syndrome (DCS), also referred as neutral lipid storage disease with ichthyosis, is an autosomal recessive inherited disorder characterized by lipid vacuoles in peripheral leukocytes and several tissues. Genetic studies have identified a causative mutation in hydrolase CGI-58 gene on human

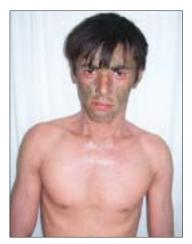

Figure 1: Clinical appearance of the patient

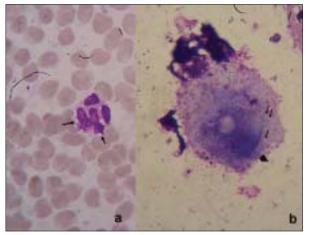

Figure 2: Peripheral blood smear showing lipid droplets (arrows) in polymorphonuclear leukocytes and monocytes (2a), Tzanck smear showing lipid droplets (arrows) in cytoplasm of keratinocytes (2b) (Giemsa stain, x1000)

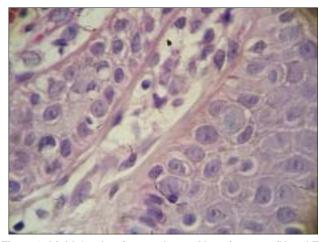

Figure 3: Lipid droplets in cytoplasm of keratinocytes (H and E, x1000)

findings, a diagnosis of DCS was made. He was started on emollients and responded only minimally. In DCS, skin, liver, muscle, eye, ear, neurologic leucocytes involvement are frequent. Clinical manifestations of this syndrome are ichthyosis (100%), hepatosteatosis (63.6%), myopathy (60.6%), sensorineural hearing loss (30.3%), growth retardation (21.2%), mental retardation (24.2%), cataract (42%), ectropion, strabismus (12.1%), nystagmus (9.1%), myopia (9.1%), and neurological symptoms. Lipid vacuoles in the leucocytes (Jordan's anomaly) are important diagnostic criteria of this syndrome and can be identified in 100% of leucocytes. In our patient, who had hepatosteatosis, sensorineural hearing loss, cataract, hyperopia, ectropion, Jordan's anomaly, and raised levels of serum muscle enzyme, hyperopia has not been previously reported.

The most common cutaneous finding of DCS is congenital nonbullous ichthyosiform erythroderma. Ichthyosis is often present at birth. Collodion baby, nonspecific ichthyosiform dermatosis, sparing of the face, generalized scaly erythematous plaques, erythematous scaly migrating plaques, hyperkeratosis on the palms and soles, cicatricial or diffuse alopecia are other dermatological manifestations. Nail involvement is absent in most of the cases, but transverse leuconychia, yellow-black discoloration, dystrophic or thickened nails, pitting and onychoschizia can be seen occasionally. [3]

Histopathologically, examination of skin biopsy demonstrates hyperkeratosis, focal parakeratosis, moderate acanthosis, elongation of the rete ridges, lipid droplets in keratinocytes, prominently in the epidermal basal layer and in appendageal epithelia. [1] Furthermore, electron microscopic examination reveals cytoplasmic lipid vacuoles in many dermal cells, such as fibroblasts, pericytes, mast cells, and epidermal Langerhans' cells. [4]

Tzanck smear test is an inexpensive, useful, and rapid diagnostic tool for certain skin diseases. It has been used in the diagnosis of various erosive-vesiculobullous, nodular and tumoral skin lesions during the following six decades. But, practice of cytodiagnosis in dermatologic diseases has been limited to herpetic infections, pemphigus, and cutaneous leishmaniasis. [5] In this case report, we demonstrated vacuoles in keratinocytes by cytologic examination.

There is no effective treatment of DCS, but a diet low in long-chain fatty acids is reported to decrease skin and liver manifestations. Retinoids are useful in the treatment of skin and muscle manifestations. [2]

Tzanck smear may provide important information in a patient with suspected DCS.

Murat Durdu, Fahrettin Akay¹, Tevfik Alper², Serkan Yaşar Çelik³

Başkent University Faculty of Medicine, Department of Dermatology, Adana Hospital, Adana/Turkey, Department of ¹Ophthalmology, ²Internal Medicine, ³Pathology, Diyarbakır Military Hospital, Diyarbakır, Turkey

> Address for correspondence: Dr. Murat Durdu, Başkent University Faculty of Medicine, Department of Dermatology, Adana Hospital, 01250, Adana/Turkey. E-mail: sivandr@hotmail.com

DOI: 10.4103/0378-6323.57737 - PMID: 19915256

REFERENCES

- Ben Selma Z, Yilmaz S, Schischmanoff PO, Blom A, Ozogul C, Laroche L, et al. A novel S115G mutation of CGI-58 in a Turkish patient with Dorfman-Chanarin syndrome. J Invest Dermatol 2007:127:2273-6.
- Düzovali O, Ikizoğlu G, Turhan AH, Yilgör E. Dorfman-Chanarin syndrome: a case with hyperlipidemia. Turk J Pediatr 2006;48:263-5.
- Peña-Penabad C, Almagro M, Martínez W, García-Silva J, Del Pozo J, Yebra MT, et al. Dorfman-Chanarin syndrome (neutral lipid storage disease): new clinical features. Br J Dermatol 2001;144:430-2.
- Wollenberg A, Geiger E, Schaller M, Wolff H. Dorfman-Chanarin syndrome in a Turkish kindred: conductor diagnosis requires analysis of multiple eosinophils. Acta Derm Venereol 2000;80:39-43.
- Durdu M, Baba M, Seçkin D. The value of Tzanck smear test in diagnosis of erosive, vesicular, bullous and pustular skin lesions. J Am Acad Dermatol 2008;59:958-64.