## Entomophthoromycosis (basidiobolomycosis) presenting with "saxophone" penis and responding to potassium iodide

Sir,

We describe a case of basidiobolomycosis in a 2½-year-old boy who presented to the out-patient department of Lok Nayak Hospital, Delhi, with a gradually progressive skin colored swelling over the left buttock and upper thigh of 6 months duration. The patient had received an intramuscular injection of penicillin at the same site, 10 days prior to the onset of the swelling. Therefore, a diagnosis of injection abscess was made and incision and drainage was done, but the swelling reappeared and progressed gradually. The patient was given anti-tubercular treatment for 2 months and ketoconazole for 3 weeks without any improvement.

Physical examination revealed a subcutaneous swelling measuring 20 cm  $\times$  15 cm [Figure 1a] with a nodular consistency and "woody" induration; fingers could be insinuated below the swelling. The inguinal lymph nodes were enlarged and there was swelling of the scrotum and the shaft of the penis which resembled a "saxophone" penis [Figure 1b].

Routine laboratory investigations (including serology for HIV 1 and 2) were normal. Fine needle

aspiration cytology from the enlarged inguinal lymph node showed reactive hyperplasia. Skin biopsy from the swelling over the buttock revealed granulomas composed of epithelioid cells and multinucleated giant cells, numerous eosinophils admixed with neutrophils forming microabscesses and broad aspeptate hyphae with scanty cytoplasm appearing as tube-like structures, a few seen inside multinucleate giant cells [Figure 2]. Findings were highlighted with periodic acid-Schiff (PAS) staining. Fungal culture on Sabouraud dextrose agar and culture for Mycobacterium tuberculosis did not vield any growth. Magnetic resonance imaging scan of the region showed abnormally increased enhancement of the left gluteus maximus muscle and the subcutaneous tissue, suggestive of myositis with bilateral lymphadenopathy. With a diagnosis of entomophthoromycosis, the child was treated with saturated solution of potassium iodide, five drops thrice daily that was increased gradually to nine drops thrice daily over a period of 3 weeks. There was a remarkable improvement with subsidence of genital swelling in a few days [Figure 3]. The dose of saturated solution of potassium iodide was tapered following an increase in thyroid stimulating hormone levels and was stopped in 10 weeks.

Basidiobolomycosis tends to affect the limb girdle and buttocks in children, usually boys, and causes inflammatory infiltration of the subcutaneous tissue. The organism can be demonstrated histologically in the subcutaneous tissue. The diagnostic finding is the clusters of inflammatory cells and large, broad, aseptate, zygomatic hyphae that are accompanied by an eosinophilic sheath, the "Splendore-Hoeppli" phenomenon. In our patient, inability to grow the

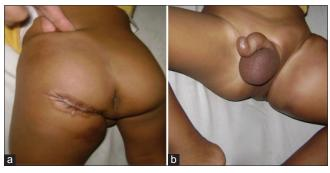

Figure 1: (a) Woody hard swelling over the left buttock in a 2-yearold boy (The scar overlying the lesion is subsequent to incision and drainage). (b): Swelling of the scrotum and shaft of penis resembling "saxophone" penis

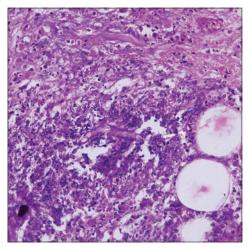

Figure 2: Broad aseptate hyphae with scanty cytoplasm appearing as tube-like structures seen within fungal granulomas (H and E, x400)



Figure 3: Dramatic response to treament with subsidence of swelling within days of starting potassium iodide

fungus in culture could be due to the prior intake of ketoconazole.

Our case had some interesting findings: the likely mode of entry was an intramuscular injection which is an uncommon route for this disease.<sup>[1]</sup> The enlargement of the scrotum (elephantiasis) is also a rarely reported finding, which has been noted rarely with chromoblastomycosis, but as elucidated in Table 1 was not seen with entomophthoromycosis (subcutaneous zygomycosis).<sup>[2,3]</sup> This enlargement could be due to both mechanical compression of lymphatics by the fungal mass and actual invasion of lymph nodes by the fungus.<sup>[4]</sup>

Saxophone penis is defined as an enlarged penis with two curvatures resembling a saxophone. This entity has been described in association with lymphogranuloma venereum, although it is not characteristic of the disease.<sup>[5]</sup> We could not find any report of saxophone penis in association with entomophthoromycosis.

Entomophthoromycosis (subcutaneous zygomycosis) is a possible differential diagnosis of chronic subcutaneous swellings presenting with edema. Our case also highlights the importance of potassium iodide in the treatment of basidiobolomycosis with complications like elephantiasis, lymphadenopathy and myositis. We would like to recommend it as a first line therapy in children presenting with this disorder.

# Financial support and sponsorship Nil.

Table 1: Causes of genital swelling <sup>[3]</sup>		
Causes	Disease	
Infections	Sexually transmitted disease: Lymphogranuloma venereum, donovanosis syphilis, <i>Chlamydia trachomatis</i> infection	
	Non-sexually transmitted disease: Filariasis, tuberculosis, cellulitis, furunculosis, chromoblastomycosis, trypanosomiasis, schistosomiasis	
Malignancy	Lymphoma, leukemia, metastases	
Dermatological conditions	Hidradenitis suppurativa, lichen simplex chronicus	
latrogenic	Radiation therapy, lymph node dissection	
Congenital	Lymphangioma circumscriptum, congenital lymphedema	
Granulomatous lymphangitis	Crohn's disease	
Mechanical obstruction	Retroperitoneal fibrosis	

#### **Conflicts of interest**

There are no conflicts of interest.

### Pooja Arora, Kabir Sardana<sup>1</sup>, Shuchi Bansal<sup>1</sup>, Vijay K. Garg<sup>1</sup>, Seema Rao<sup>2</sup>

Department of Dermatology, Dr. Ram Manohar Lohia Hospital and PGIMER, Departments of <sup>1</sup>Dermatology, and <sup>2</sup>Pathology, Maulana Azad Medical College and Lok Nayak Hospital, New Delhi, India

> Address for correspondence: Dr. Pooja Arora, 9547, Sector C, Pocket 9, Vasant Kunj, New Delhi - 110 070, India. E-mail: drpoojamrig@gmail.com

#### REFERENCES

- 1. Kamalam A, Thambiah AS. Basidiobolomycosis following injection injury. Mykosen 1982;25:512-6.
- Sharma N, Marfatia YS. Genital elephantiasis as a complication of chromoblastomycosis: A diagnosis overlooked. Indian J Sex Transm Dis 2009;30:43-5.
- Gupta S, Ajith C, Kanwar AJ, Sehgal VN, Kumar B, Mete U. Genital elephantiasis and sexually transmitted infections – Revisited. Int J STD AIDS 2006;17:157-65.

- 4. Kamalam A, Thambiah AS. Lymphedema and elephantiasis in basidiobolomycosis. Mykosen 1982;25:508-11.
- 5. Kumaran MS, Gupta S, Ajith C, Kalra N, Sethi S, Kumar B. Saxophone penis revisited. Int J STD AIDS 2006;17:65-6.

This is an open access article distributed under the terms of the Creative Commons Attribution-NonCommercial-ShareAlike 3.0 License, which allows others to remix, tweak, and build upon the work non-commercially, as long as the author is credited and the new creations are licensed under the identical terms.

Access this article online		
Quick Response Code:	Website:	
	www.ijdvl.com	
	DOI: 10.4103/0378-6323.168332	

How to cite this article: Arora P, Sardana K, Bansal S, Garg VK, Rao S. Entomophthoromycosis (basidiobolomycosis) presenting with "saxophone" penis and responding to potassium iodide. Indian J Dermatol Venereol Leprol 2015;81:616-8.

Received: January, 2015. Accepted: July, 2015.