Carbamazepine-induced linear and bullous fixed drug eruption representing Wolf's isotopic phenomenon

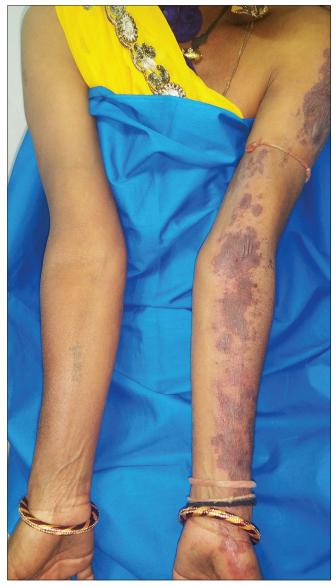

Figure 1a: Multiple well-defined hemorrhagic bullae and dusky erythematous to brownish discoloration over left shoulder, upper arm and hand

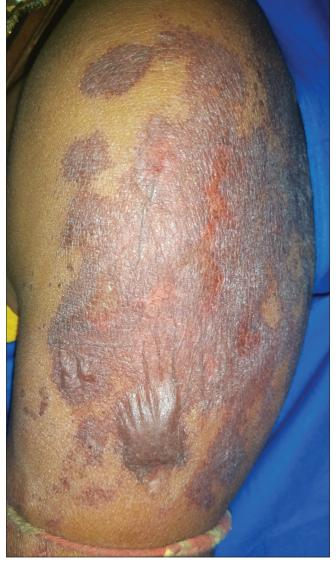

Figure 1b: A close-up view of left arm showing lesions of bullous fixed drug eruption

How to cite this article: Ansari F, Gupta LK, Khare AK, Balai M. Carbamazepine-induced linear and bullous fixed drug eruption representing Wolf's isotopic phenomenon. Indian J Dermatol Venereol Leprol 2021;87:402-4.

Received: July, 2019 Accepted: March, 2020 Published: April, 2021

DOI: 10.25259/IJDVL_631_19 PMID: 33666039

This is an open-access article distributed under the terms of the Creative Commons Attribution-Non Commercial-Share Alike 4.0 License, which allows others to remix, tweak, and build upon the work non-commercially, as long as the author is credited and the new creations are licensed under the identical terms.

Sir,

Fixed eruption manifests drug as pruritic, well-circumscribed and erythematous macules, after exposure to a specific medication. On re-exposure to culprit drug, lesions recur at the same site and heal with characteristic hyperpigmentation. History of recurrences can be there, but typical clinical morphology of fixed drug eruption is often sufficient to reach the diagnosis. It is a type of delayed type hypersensitivity reaction to drugs. Carbamazepine is commonly involved in the causation of Stevens-Johnson's syndrome/toxic epidermal necrolysis. There are a few cases of carbamazepine-induced fixed drug eruption in the literature, ¹ but we were unable to find any previous reports of linear and bullous fixed drug eruption to carbamazepine.

A 43-year-old female presented to the dermatology outpatient department of Maharana Bhupal Hospital, Udaipur, Rajasthan with 4 days' history of multiple, itchy flaccid bullae, on an erythematous background, over left arm and shoulder associated with painful crusted lesions over lips. The patient had consumed oral carbamazepine 200 mg twice daily for post herpetic neuralgia, 5 days ago. On further questioning she revealed that she had suffered from herpes zoster affecting left upper limb one and half months back. She received acyclovir, combination of acelofenac and paracetamol, and carbamazepine for 5 days, after which she developed itchy erythematous macules over left upper limb due to which she discontinued all the medications, followed by improvement of the rash. She was nondiabetic and her viral markers (HIV-ELISA I/II, hepatitis B surface antigen, antihepatitis C antibody) were negative.

Examination revealed multiple well-defined hemorrhagic bullae and on a dusky erythematous background over left shoulder and upper limb [Figures 1a and b]. These lesions overlapped with the previously healed herpes zoster lesions. Hemorrhagic crusting was present over lips [Figure 1c]. Rest of the muco-cutaneous examination was normal. Histopathology showed focal basal cell vacuolization with denudation of superficial layers of epidermis, upper dermal mononuclear inflammatory infiltrate and dermal melanophages [Figure 2]. Overall morphology was consistent with fixed drug eruption. Patient was given 30 mg prednisolone orally for a week, resulting in near-complete resolution of lesions. The causality assessment was done using Naranjo scoring system and was found to have a probable association (score 7). Patient was provided a drug card for the avoidance of carbamazepine and other aromatic anticonvulsants in future.

It is our observation that carbamazepine is still commonly used by non-dermatologists for post herpetic neuralgia

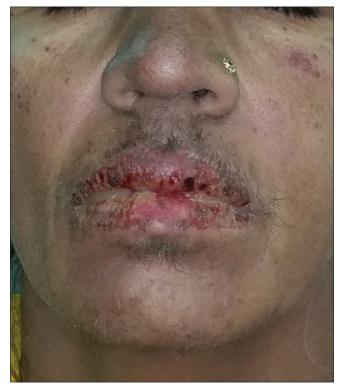

Figure 1c: Hemorrhagic crusting over lips

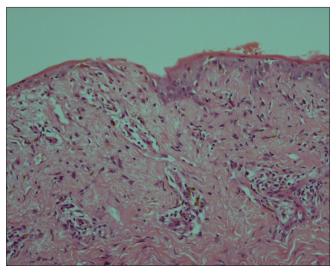

Figure 2: Focal basal vacuolation with denudation of superficial layers of epidermis, upper dermal mononuclear inflammatory infiltrate and dermal melanophages (H and E, $\times 20$)

despite doubtful efficacy and many serious side effects often encountered by dermatologists. Antiepileptic drugs including carbamazepine are amongst one of the most common culprits causing severe cutaneous adverse drug reactions, like Stevens–Johnson syndrome/toxic epidermal necrolysis, drug hypersensitivity syndrome and erythroderma.² There have been a few reports of fixed drug eruption to carbamazepine, but none have documented linear lesions.¹ Linear fixed drug eruption is a rare entity, reported with cephazolin.³ The linear lesions along the dermatome, possibly reflect an immune response to previously unrecognized/subclinical infection, representing a Wolf's isotopic phenomenon.⁴ In our case, lesions were distributed linearly at the healed herpes zoster site. A few lesions were present over lips also which might represent multifocal distribution.⁵ Most cases of isotopic response have been described in healed lesions (scars) of herpes zoster.⁶ We could not find any previous reports of "bullous" and linear fixed drug eruption to carbamazepine presenting as an isotopic phenomenon.

Declaration of patient consent

The authors certify that they have obtained all appropriate patient consent.

Financial support and sponsorship Nil.

Conflicts of interest

There are no conflicts of interest.

Farzana Ansari, Lalit K. Gupta, Ashok K. Khare, Manisha Balai

Department of Dermatology, Venereology and Leprology, R.N.T. Medical College, Udaipur, Rajasthan, India

Corresponding author:

Dr. Lalit K. Gupta, Department of Dermatology, Venereology and Leprology, R.N.T. Medical College, Udaipur - 313 001, Rajasthan, India. Ialitanj@yahoo.com

References

- Naima S, Rafik M, Hanene HK, Ali Hichem BH, Zohra C, Mouna A. Fixed drug eruption caused by carbamazepine in a patient with lafora body disease. J Pharmacol Clin Toxicol 2017;5:1064.
- Garcia JB, Ferro LS, Carvalho AB, da Rocha RM, de Souza LM. Severe carbamazepine-induced cutaneous reaction in the treatment of post-herpetic neuralgia. Case report. Rev Bras Anestesiol 2010;60:429-37.
- 3. Vetrichevvel TP, Sudha R, Shobana S, Anandan S. Zosteriform fixed drug eruption to levofloxacin. Indian J Dermatol 2012;57:327-8.
- 4. Sigal-Nahum M, Konqui A, Gaulier A, Sigal S. Linear fixed drug eruption. Br J Dermatol 1988;118:849-51.
- Jain A, Gupta N. Multifocal bullous fixed drug erruption due to phenytoin: A lesson learned! J Clin Diagn Res 2015;9:OD04-5.
- Madke B, Doshi B, Pande S, Khopkar U. Phenomena in dermatology. Indian J Dermatol Venereol Leprol 2011;77:264-75.

High-risk human papillomavirus in ruxolitinib-associated sebaceous neoplasms

Sir,

Ruxolitinib is a JAK1/2 inhibitor approved for polycythemia vera and myelofibrosis in adults. Cutaneous malignancies, namely, nonmelanoma skin cancers, such as squamous cell carcinomas, basal cell carcinomas and Merkel cell carcinoma, have been reported with its use.^{1,2} In fact, the 5-year efficacy data on ruxolitinib has revealed a significantly higher rate of new-onset basal or squamous cell carcinomas compared to patients on other therapies for myelofibrosis such as hydroxyurea. In addition, these tumors tend to display more aggressive biological behavior and metastatic potential.^{1,3}

The clinical efficacy of ruxolitinib is measured through the elimination of neoplastic cells with the JAK2 mutation.²JAK1/2 inhibitors work by inhibiting proinflammatory cytokines, chemokines and adhesion molecules which can lead to the interruption of certain immune/inflammatory cascades. Despite its obvious

benefits, ruxolitinib might push patients towards a relatively immune-suppressed state.² On extensive review of the English literature, we were unable to find cases of ruxolitinib-induced benign sebaceous tumors with a possible relationship to a high-risk human papillomavirus strain.

A 57-year-old male with myelofibrosis, maintained on ruxolitinib over the past year presented to the dermatology clinic at the American University of Beirut Medical Center, complaining of two growing nodules on the scalp. The bigger lesion was of 5-month duration and the smaller one of 2-month duration. The lesions were asymptomatic; hence, no treatment was sought. On the frontal scalp, there were a 3×2 cm and a 1×1 cm, skin-colored, firm, oval plaques with areas of hyperkeratosis [Figures 1a and 1b]. Our differential diagnoses included squamous cell carcinoma, keratoacanthoma and adnexal tumors.

How to cite this article: Hamie L, Bardawil T, Khalifeh I. High-risk human papillomavirus in ruxolitinib-associated sebaceous neoplasms. Indian J Dermatol Venereol Leprol 2021;87:404-8.

Received: March, 2020 Accepted: July, 2020 Published: April, 2021

DOI: 10.25259/IJDVL_197_20 PMID: *****

This is an open-access article distributed under the terms of the Creative Commons Attribution-Non Commercial-Share Alike 4.0 License, which allows others to remix, tweak, and build upon the work non-commercially, as long as the author is credited and the new creations are licensed under the identical terms.