# Solitary nodule over the labia majora

A 35-year-old woman presented with an asymptomatic solitary lesion on the labia majora for the past 6 months. The lesion started as a small swelling and gradually increased in size. There was no history of pain, itching, bleeding or discharge. On examination, there was a solitary nodule measuring  $1 \times 1$  cm situated on the inner aspect of the right labia majora [Figure 1]. The surface was eroded. There was no

tenderness or induration. There was no regional lymphadenopathy. Hemogram and urin-analysis was normal. Blood Venereal Disease Research Laboratory (VDRL) and HIV test results were negative. Excision biopsy was done. Histopathology findings are shown in Figures 2-4.

### WHAT IS YOUR DIAGNOSIS?



Figure 1: Solitary eroded nodule on the labia majora

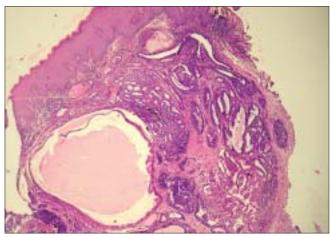

Figure 2: Histopathology showing lesion in the dermis composed of tubular and cystic structures. (H and E,  $\times$ 40)

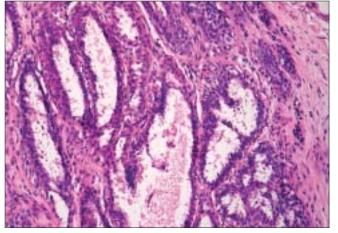

Figure 3: Histopathology showing tubular structures lined by columnar cells with decapitation secretion (H and E, ×200)

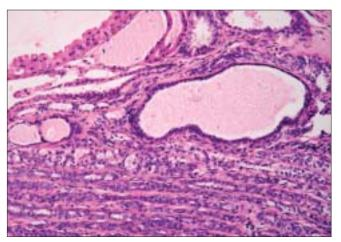

Figure 4: Histopathology showing cystic structures and tubules (H and E, ×200)

How to cite this article: Veeranna S, Vijaya. Solitary nodule over the labia majora. Indian J Dermatol Venereol Leprol 2009;75:327-8. Received: January, 2008. Accepted: April, 2008. Source of Support: Nil. Conflict of Interest: None declared.

## Diagnosis: Hidradenoma papilliferum

Histopathology showed tubular and cystic structures in the dermis [Figure 2]. The tubules and glands were lined by tall columnar cells with decapitation secretion [Figure 3]. The cystic structures were lined by apocrine cells with abundant eosinophilic cytoplasm [Figure 4]. The features were suggestive of hidradenoma papilliferum.

## DISCUSSION

Hidradenoma papilliferum is a rare, benign, cystic, papillary apocrine gland tumor that occurs almost exclusively in the skin of the anogenital region in women. [1] It occurs between the ages of 25 and 40 years. [2] It usually presents as an asymptomatic nodule measuring 1 to 40 mm in size. The most common site is the labia majora, but it may occur elsewhere on the vulva or perianal area. Other ectopic sites include eyebrow, eyelid, nose, chest and external auditory canal. [3] Ectopic hidradenoma papilliferum occurs more frequently in the head and neck region. It is rarely associated with Paget's disease and invasive squamous cell carcinoma. [4]

The tumor represents an adenoma with apocrine differentiation. Hidradenoma papilliferum can also originate from recently described anogenital mammary-like glands. [5] Located in the dermis, it is well circumscribed and surrounded by a fibrous capsule. The tumor is usually partly cystic and comprises of both papillary and glandular areas. The lumina are lined by single or double layer of cells consisting of a luminal layer of secretory cells, which show active

decapitation secretion, and an outer layer of small cuboidal cells.<sup>[6]</sup>

The tumor is usually mistaken for a cyst, polyp or an angioma. The histopathological differential diagnosis includes tubular apocrine adenoma, syringocystadenoma papilliferum, apocrine hydrocystoma and apocrine fibroadenoma. [6] Simple excision is curative.

# S. Veeranna, Vijaya1

Departments of Skin and STD and ¹Pathology, J.S.S Hospital, Mysore, Karnataka, India

# Address for correspondence:

Dr. S. Veeranna, Departments of Skin and STD, JSS Hospital, Ramanuja Road, Mysore - 570 004, Karnataka, India. E-mail: veerannashastry@yahoo.com

DOI: 10.4103/0378-6323.51257 - PMID: 19439903

#### REFERENCES

- Daniel F, Mahmoudi A, de Parades V, Fléjou JF, Atienza P. An uncommon perianal nodule: Hidradenoma papilliferum. Gastroenterol Clin Biol 2007;31:166-8.
- MacKie RM, Calonje E.Tumours of the skin appendages. *In*: Burns T, Breathnach S, Cox N, Griffith C, editors. Rook's Textbook of dermatology. 7<sup>th</sup> ed. Oxford: Blackwell Science; 2004. p. 37.16-37.17.
- Minami S, Sadanobu N, Ito T, Natsuaki M, Yamanishi K. Nonanogenital (ectopic) hidradenoma papilliferum with sebaceous differentiation: A case report and review of reported cases. J Dermatol 2006;33:256-9.
- Barré C, Lorenzato M, Bourdat B, Quéreux C, Durlach A. Vulvar invasive squamous cell carcinoma and hidradenoma papilliferum. Gynecol Obstet Fertil 2007;35:776-9.
- Sartaj A, Campbell RM, Li JH, Wang LJ. Adenoma of anogenital mammary like glands. J Am Acad Dermatol 2007;57:896-8.
- Elder D, Elenitsas R, Ragsdale BD. Tumours of the epidermal appendages. In: Elder D editor. Lever's histopathology of the skin. 8th ed. Philadelphia: Lippincot-Raven; 1997. p. 770-1.

# Staying in touch with the journal

1) Table of Contents (TOC) email alert
Receive an email alert containing the TOC when a new complete issue of the journal is made available online. To register for TOC alerts go to
www.ijdvl.com/signup.asp.

### 2) RSS feeds

Really Simple Syndication (RSS) helps you to get alerts on new publication right on your desktop without going to the journal's website. You need a software (e.g. RSSReader, Feed Demon, FeedReader, My Yahoo!, NewsGator and NewzCrawler) to get advantage of this tool. RSS feeds can also be read through FireFox or Microsoft Outlook 2007. Once any of these small (and mostly free) software is installed, add www.ijdvl.com/rssfeed.asp as one of the feeds.