# Asymptomatic nodule on lip

A 27-year-old male presented with an asymptomatic raised lesion above the upper lip since one month. On examination he had a firm skin-colored dermal nodule about 8mm in diameter above the right angle of the mouth [Figure 1]. The papule was freely mobile, nontender and free from underlying structures. Hematoxylin and eosin stained sections of excision biopsy are shown in Figures 2-4.

#### WHAT IS YOUR DIAGNOSIS?

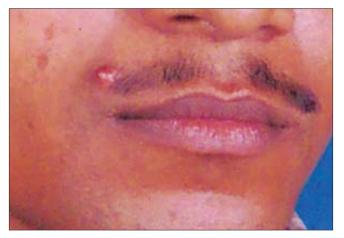

Figure 1: Skin-colored nodule on the right angle of the mouth

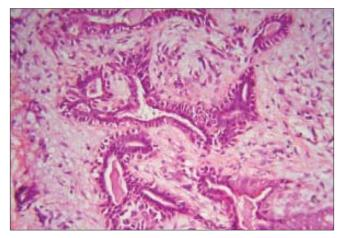

Figure 3: Histopathology (H and E, x200)

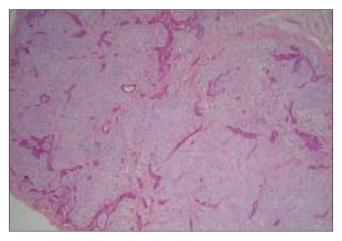

Figure 2: Histopathology (H and E, x40)

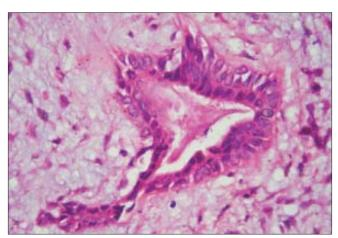

Figure 4: Histopathology (H and E, x400)

How to cite this article: Dongre A, Khopkar U. Asymptomatic nodule on lip. Indian J Dermatol Venereol Leprol 2006;72:470. Received: September, 2005. Accepted: March, 2006. Source of Support: Nil. Conflict of Interest: None declared

# Diagnosis: Chondroid syringoma, apocrine type (apocrine mixed tumor)

Figure 2 shows an epithelial neoplasm with abundant basophilic chondroid stroma and mucin. The epithelial component is made up of elongated and branched tubules lined by a double layer of epithelium [Figure 3]. Some of the tubules show decapitation of secretion indicating their apocrine nature [Figure 4].

## DISCUSSION

Chondroid syringoma, also called mixed tumor of the skin is a benign epithelial neoplasm with secondary changes in the stroma. It is common during the fourth to sixth decade of life. It is twice as common in males as in females. It is usually located on the face, scalp and neck as a solitary firm intradermal or subcutaneous nodule, 0.5 to 3 cm in diameter.<sup>[1]</sup> The overlying skin is attached to the tumor mass but is usually normal in texture and color.

Histopathologically these tumors are noncapsulated and sharply circumscribed. Tumor mass consists of variable admixtures of two components, epithelium and chondroid or myxoid connective tissue. Based on the characteristics of the tubules or lumina, two types of chondroid syringoma are known: one shows elongated and wide, tubular and cystic, partially branching lumina and the other small, tubular, monomorphous nonbranching lumina.<sup>[2]</sup>

These tubules may show apocrine or eccrine differentiation.<sup>[2]</sup> The first type is usually lined by a double layer of cells, inner cuboidal and outer flattened. The inner layer may be sometimes columnar and shows apocrine secretion. While the second type is lined by a single layer of cells without apocrine

secretion.<sup>[2]</sup> The stroma shows abundant mucoid material. Due to shrinkage of the mucoid matter, fibroblasts and epithelial cells are surrounded by a halo giving a chondroid appearance.<sup>[3]</sup>

Chondroid syringomas are called mixed tumors of the skin because they frequently contain other epithelial or stromal elements. An epithelial element that may occur within these neoplasms are follicular structures with variable differentiation.<sup>[4]</sup> Nonepithelial elements occasionally seen within mixed tumors are fat cells, mucin or true cartilage.

These tumors usually grow slowly for many years. Simple excision is the only treatment. Recurrences are common unless complete excision is carried out. Malignant change is very rare.

Atul Dongre, Uday Khopkar Department of Dermatology, Seth GS Medical College and KEM Hospital, Mumbai, India.

> Address for correspondence: Dr. Atul Dongre, Department of Dermatology, Seth GS Medical College and KEM Hospital, Parel, Mumbai - 400 012, India. E-mail: atul507@yahoo.co.in

### REFERENCES

- 1. Hirsch P, Helwig EB. Chondroid syringoma: Mixed tumor of skin, salivary gland type. Arch Dermatol 1961;84:835-47.
- 2. Headington JT. Mixed tumors of the skin: Eccrine and apocrine types. Arch Dermatol 1961;84:989-96.
- 3. Elder D, Elenitsas R, Ragsdale BD. Tumors of the epidermal appendages. *In:* Elder D, Elenitsas R, Jaworsky C, Johnson B Jr, editors. Lever's Histopathology of skin. 8<sup>th</sup> ed. Lippincott-Raven: Philadelphia; 1997. p. 747-803.
- 4. Yamamoto O, Yasuda H. An immunohistochemical study of the apocrine type of cutaneous mixed tumors with special reference to their follicular and sebaceous differentiation. J Cutan Pathol 1999;26:232-41.