- Technical Report Series No. 459. 1970. p. 26-31.
- 2. Sehgal VN, Sharma PK. Patterns of deformities/disabilities in urban leprosy. Ind J Lepr 1985;57:183-97.
- 3. Kalla G, Kachhawa D, Salodkar A. Disabilities in leprosy. Int J Lepr 2000;68:182-4.
- 4. Sharma P, Kar HK, Beena KR, Kaur H, Narayan R. Disabilities in multibacillary leprosy patients:before, during and after multidrug therapy. Ind J Lepr 1996;68:127-36.
- Selvaraj G, Prabhakar N, Muliyil J. Incidence of disabilities among multibacillary cases after initiation of MDT and factors associated with the risk of developing disabilities. Ind J Lepr 1998;70:11-6.
- 6. Saha S, Das KK. Disability pattern amongst leprosy cases in an urban area (Calcutta). Ind J Lepr 1993;65:305-14.
- 7. Thappa DM, Kaur S, Sharma VK. Disability index of hands and feet in patients attending an urban leprosy clinic. Ind J Lepr 1990;62:328-37.

Extrusion of sebaceous gland into a blister of pemphigus vulgaris: An unusual processing artifact

Sir,

Extrusion of sebaceous glands through the follicular canal onto the skin surface is a well known phenomenon first described by Pinkus and Mehrgan. Transfollicular sebaceous gland extrusion is explained as an artifact caused by damage to the fragile sebaceous gland by the effects of the physico-chemical changes that occur during tissue processing and the squeezing effect of the microtome knife as it slices through the paraffin block containing the biopsy tissue, pushing up the dislodged sebaceous gland outward through the common folliculo-sebaceous conduit.

Some authors have expressed reservations about it being an artifact, proposing instead that it be considered a natural phenomenon.² Sebaceous glands are found either totally extruded onto the skin surface, or may be seen in a subcorneal location.

We report an unusual location of sebaceous gland extrusion, namely, within the suprabasal blister of pemphigus vulgaris.

A 34 year old male presented to one of us (HSM), with a one year history of multiple fluid filled blisters all over

the body. He had earlier received short courses of oral steroids in the dose of about 15-20 mg prednisolone per day with partial clearing of the blisters. However, on discontinuing the steroids, he had developed extensive relapse with numerous small flaccid vesicles appearing on normal looking skin. Oral lesions had been present on and off, but no oral involvement was present at the time of this presentation. A clinical diagnosis of pemphigus was considered and a biopsy that included one of the new vesicles was obtained from the right side of the upper back.

Sections from the biopsy showed a small suprabasal blister with an intact sebaceous lobule occupying the cavity of the blister. (Figure 1) This structure was identified as a sebaceous lobule as it was made up of typical mature sebocytes with central scalloped nuclei and abundant vacuolated cytoplasm. A few acantholytic cells were seen in the blister, but no inflammation or other blisters were seen in the section. Serial sections taken through the block revealed in the mid dermis a folliculo-sebaceous structure that showed suprabasal clefts with acantholysis in follicular and sebaceous epithelium, findings consistent with pemphigus vulgaris.

In sum, we report an unusual histopathological finding of extrusion of sebaceous gland into the blister cavity of pemphigus vulgaris. The acantholytic process in the

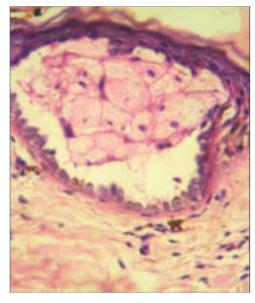

Figure 1: Part of sebaceous gland within intraepidermal blister of pemphigus

lesion biopsied in our patient appears to affect the folliculo-sebaceous epithelium leading to sebaceous gland extrusion into an acantholytic suprabasal blister within the epidermis.

Rajiv Joshi, H. S. Marwah

Consultant Dermatologist, Hinduja Hospital, Mumbai, India.

Address for correspondence: Dr. Rajiv Joshi, 14, Jay Mahal, 'A'
Road, Churchgate, Mumbai - 400 020, India.
E-mail: rsjdr@rediffmail.com

REFERENCES

- 1. Mehregan AH, Alberta E, Pinkus H. Artifacts in dermatohistopathology. Arch Dermatol 1966;94:218-25.
- 2. Weigand DA. Transfollicular extrusion of sebaceous glands: Natural phenomenon or artifact? A case report. J Cutan Pathol 1976;3:239-44.

Dermatological findings in chronic alcoholics

Sir,

I read with great interest the recent article by Dr. G.S. Rao describing the changes in the skin, nails, hair and oral cavity.¹

The author's efforts are commendable. However, I would like to make certain observations and draw attention to other dermatological manifestations in alcoholics not reported by the author. These include type I allergic skin manifestations, palmoplantar hyperhidrosis (PPH), spontaneous skin necrosis,2 and increased risk of basal cell carcinoma (BCC). Allergic skin manifestations in alcoholics occur due to a combination of a direct effect of alcohol and an indirect effect through elevation of IgE.3 Alcoholics are frequently noted to have PPH. As the findings of peripheral nerve conduction (sympathetic skin responses) studies do not differ between alcoholics with PPH and those with primary PPH, hyperhidrosis is believed to occur due to impaired central sweat control mechanisms.⁴ In a large prospective cohort study, the total alcohol and white wine intake were associated with a higher risk of occurrence of BCC in both men and women.5

In addition, chronic alcohol consumption affects the clinical presentation and treatment responsiveness of certain dermatological conditions. Excess alcohol consumption is associated with the onset and flare-up of psoriasis and discoid eczema.⁶ Alcoholism also leads to a poor response to anti-psoriatic treatment,⁷ and contributes to an excess mortality in patients with psoriasis.⁸

Kumar Sudhir

Department of Neurological Sciences, Christian Medical College, Vellore - 632 004, India.

Address for correspondence: Dr. Sudhir Kumar, Consultant Neurologist, Department of Neurological Sciences, Christian Medical College Hospital, Vellore - 632004, Tamilnadu, India. E-mail: drsudhirkumar@yahoo.com

REFERENCES

- Rao GS. Cutaneous changes in chronic alcoholics. Indian J Dermatol Venereol Leprol 2004;70:79-81.
- 2. Tee WS, Chan HL, Suri R. Spontaneous skin necrosis in alcoholic liver cirrhosis. Int J Dermatol 1998;37:78-9.
- 3. Mujagic H, Prnjavorac B, Mujagic Z, Festa G. Alcohol in alcoholic liver disease is a causative factor for development of allergic skin manifestations. Med Arh 2003;57:273-8.
- 4. Tugnoli V, Eleopra R, De Grandis D. Hyperhidrosis and sympathetic skin response in chronic alcoholic patients. Clin Auton Res 1999;9:17-22.
- 5. Fung TT, Hunter DJ, Spiegelman D, Colditz GA, Rimm EB, Willett WC. Intake of alcohol and alcoholic beverages and the risk of basal cell carcinoma of the skin. Cancer Epidemiol Biomarkers Prev 2002;11:1119-22.
- 6. Higgins EM, du Vivier AW. Cutaneous disease and alcohol misuse. Br Med Bull 1994;50:85-98.
- Gupta MA, Schork NJ, Gupta AK, Ellis CN. Alcohol intake and treatment responsiveness of psoriasis: A prospective study. J Am Acad Dermatol 1993;28:730-2.
- 8. Poikolainen K, Karvonen J, Pukkala E. Excess mortality related to alcohol and smoking among hospital-treated patients with psoriasis. Arch Dermatol 1999;135:1490-3.

Response by the author

Sir,

I appreciate the keen interest shown by the reader in my article "Cutaneous changes in chronic alcoholics". I thank the reader for sharing his knowledge about the topic. However, changes like spontaneous skin necrosis were not seen in our patients as none of them were in