

Erosive pustulosis of the scalp

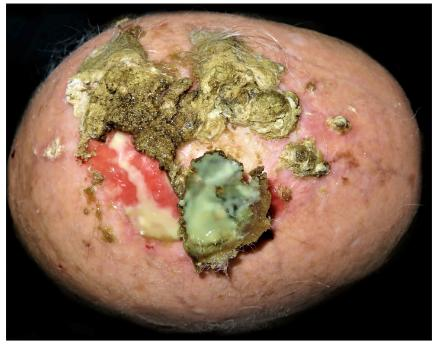

Figure 1: Extensive erosions and crusts on the scalp.

An otherwise healthy 92-year-old man presented with asymptomatic lesions on the scalp of six months' evolution. On examination, extensive erosions and crusts were observed on the scalp [Figure 1]. Bacterial, fungal and acid-fast cultures were negative. A punch biopsy ruled out malignancies. He was diagnosed with erosive pustulosis of the scalp, and treated with astringent dressings and topical corticosteroids with complete response. Erosive pustulosis of the scalp is an infrequent chronic inflammatory dermatosis of uncertain aetiology, although it has occasionally been related to triggers such as local trauma. It is important not to confuse erosive pustulosis of the scalp with malignancies, to avoid performing highly invasive procedures.

Declaration of patient consent

The authors certify that they have obtained all appropriate patient consent.

Financial support and sponsorship

Nil

Conflicts of interest

There are no conflicts of interest.

Mar Luque-Luna, Encarna Martín-Ortega, Daniel Morgado-Carrasco

Department of Dermatology, Hospital Clínic de Barcelona, University of Barcelona, Barcelona, Spain.

Corresponding author:

Dr. Mar Luque-Luna, Department of Dermatology, Hospital Clínic de Barcelona, University of Barcelona, Barcelona, Spain. mar.luqueluna@gmail.com

How to cite this article: Luque-Luna M, Martín-Ortega E, Morgado-Carrasco D. Erosive pustulosis of the scalp. Indian J Dermatol Venereol Leprol. 2024;90:93. doi: 10.25259/IJDVL_936_2022

Received: October, 2022 Accepted: December, 2022 EPub Ahead of Print: March, 2023 Published: December, 2023

DOI: 10.25259/IJDVL_936_2022 **PMID:** 37067116

This is an open-access article distributed under the terms of the Creative Commons Attribution-Non Commercial-Share Alike 4.0 License, which allows others to remix, transform, and build upon the work non-commercially, as long as the author is credited and the new creations are licensed under the identical terms.