Seborrheic melanosis: An entity worthy of mention in dermatological literature

Shyam B. Verma, Resham J. Vasani¹, Laxmisha Chandrashekar², Mary Thomas³

Seborrheic melanosis is a term used by some Indian dermatologists to describe the localized darkening on some seborrheic areas of the face, namely, the alar grooves, angles of the mouth and labiomental crease. While this pattern of pigmentation is seen in many dark individuals from Asia, Africa and Hispanic population, we were unable to find any previously published reports.

This is a 1-year (2014–2015) retrospective descriptive study conducted in two private clinics of the first author by obtaining a history, examination findings, photographs and dermatoscopic results from the available case records. The clinical, photographic and dermatoscopic data of 12 patients presenting with localized darkening on the seborrheic areas of the face, i.e., alar grooves, labiomental crease and the angles of the mouth were analyzed to study the clinical patterns of this entity. We also attempted to correlate the clinical patterns with the dermatoscopic findings performed using DermLite^{\circ} DL3N dermatoscope (3Gen, United States) with ×10 magnification. A Canon 60D camera was used for photography.

Table 1 enumerates the details of the clinical findings encountered in the 12 patients enrolled in this study. The study included three men and nine women with an age range from 18 to 36 years. Seven belonged to Fitzpatrick skin type IV, three to Fitzpatrick skin type V and two to skin type III. The localized darkening in most cases was accompanied by varying degrees of erythema. Although the lesions were largely asymptomatic, there was a history of associated occasional mild burning and itching in some cases. Some gave a history of a cheesy malodorous material upon rubbing or squeezing

Consultant Dermatologist, Nirvana Skin Clinic, Vadodara, Gujarat, ¹Consultant Dermatologist, Anand Polyclinic, Mumbai, Maharashtra, ²Department of Dermatology, Jawaharlal Institute of Postgraduate Medical Education and Research, Puducherry, ³Department of Dermatology, Poornima Hospital, Bengaluru, Karnataka, India

Correspondence: Dr. Shyam B. Verma, Nirvana Skin Clinic, Makarpura Road, Vadodara - 390 009, Gujarat, India. E-mail: skindiaverma@gmail.com

Access this	Access this article online				
Quick Response Code:	Website: www.ijdvl.com				
in a subsection					
	DOI: 10.4103/0378-6323.203248				

the affected area in an attempt to clean it. All patients reported a winter exacerbation.

On examination, early lesions showed localized scaly erythema of alar grooves [Figure 1] and nasolabial dyssebacia [Figure 2] which progressed to develop frank pigmentation. Eleven cases had pigmentation of the alar crease [Figure 3], six had pigmentation of the labiomental crease [Figures 3 and 4a], five had involvement of the angles of the mouth [Figure 4a] and two had involvement of the nasolabial fold [Figure 2]. Stretching of the skin resulted in lightening of pigmentation, especially on the labiomental crease [Figure 4a and b]. In addition, there was a "shadow effect" from the overhanging lower lip that accentuated the pigmentation. Telling the patient to purse the lower lip resulted in significant reduction of the darkening. Four patients had associated acne with postinflammatory hyperpigmentation indicating a tendency in some of these patients for developing postinflammatory hyperpigmentation.

The dermatoscopic findings were placed into three categories (vascular, pigmented and mixed). A light pink background with out of focus linear and arborizing vessels was noted in the vascular presentation (1 case) seen in type III skin [Figure 5a]. Mixed presentation (3 cases) was a combination of pigmentation and erythema [Figure 5b]. The third presentation (8 cases) was prominent pigmentation which was predominantly seen in dark-skinned individuals [Figure 5c]. Those with pigmentation alone showed a prominent hyperpigmented pseudonetwork. Some showed annular granular structures (brown) which did not occlude the orifices. Gray dots and clods were not present. The common feature in all the presentations was the presence of whitish yellow excrescences of sebum coating the vellus hair shafts and prominent follicle openings [Figure 5d]. Yellow scales were noted in five cases. Facial biopsy was refused by all patients for fear of scarring.

This form of pigmentation was more common in persons with Fitzpatrick skin type IV and V, more so in those prone to develop postinflammatory hyperpigmentation in acne scars. This darkening

This is an open access article distributed under the terms of the Creative Commons Attribution-NonCommercial-ShareAlike 3.0 License, which allows others to remix, tweak, and build upon the work non-commercially, as long as the author is credited and the new creations are licensed under the identical terms.

For reprints contact: reprints@medknow.com

How to cite this article: Verma SB, Vasani RJ, Chandrashekar L, Thomas M. Seborrheic melanosis: An entity worthy of mention in dermatological literature. Indian J Dermatol Venereol Leprol 2017;83:285-9.

Received: March, 2016. Accepted: November, 2016.

Serial number	Age (years)	Sex	Fitzpatrick skin type	Areas of involvement	Clinical findings	Additional findings
1	30	Female	IV	Alar crease	Dull erythema, pigmentation, dyssebacia	Nil
2	36	Female	IV	Alar crease, area just above the dip of the upper lip and angles of the mouth	Dull erythema with scaling on the alar crease, rest of the areas show pigmentation	Nil
3	28	Female	IV	Alar crease	Erythema with prominent scaling	Nil
4	26	Female	IV	Alar crease	Predominant pigmentation	Nil
5	29	Male	V	Alar crease, labiomental crease	Predominant pigmentation	Relatively bulbous nose
6	18	Male	V	Alar crease	Dyssebacia, pigmentation and scaling	Comedonal acne with postinflammatory pigmentation
7	26	Male	IV	Alar crease	Prominent dyssebacia with pigmentation	Nil
8	33	Female	V	Alar crease, nasolabial fold, labiomental crease and angles of the mouth	Prominent dyssebacia with pigmentation	Postinflammatory hyperpigmentation due to acne, mild hirsutism, obesity, relatively bulbous nose
9	26	Female	IV	Alar crease, angles of the mouth, labiomental crease	Pigmentation and scaling	Nil
10	25	Female	III	Alar crease, nasolabial fold, labiomental crease and area below the lower lip	Pigmentation	Grade 1 acne with postinflammatory hyperpigmentation
11	24	Female	IV	Angles of the mouth and labiomental crease	Pigmentation	Nil
12	34	Female	III	Alar crease, angles of the mouth, labiomental crease	Dull erythema, scaling, dyssebacia, pigmentation	Rosacea, obesity, Grade 2 acne with postinflammatory hyperpigmentation

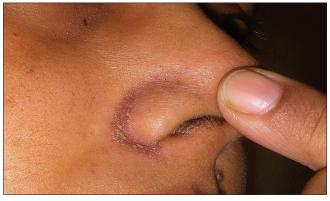

Figure 1: Lesion preceding localized facial darkening of the seborrheic areas with erythema and scaling present on the alar grooves

was more pronounced in darker individuals compared to those who have light skin [Figure 3].

Although seen in both men as well as women, it was found to be more common in women in our study. None of our patients was a child or in the postmenopausal age group. The relative lack of sebum in children and the decrease in the sebaceous gland secretion with advancing age may explain its rarity in pediatric age group and postmenopausal age group, respectively.^{1,2}

The sites of affliction were areas prone to seborrheic dermatitis. The lesions started as scaling and erythema on the alar areas,

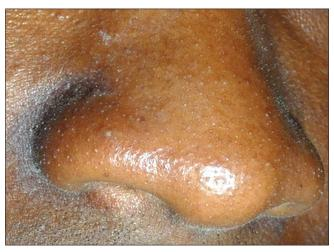

Figure 2: Prominent darkening of the alar grooves is appreciated with the presence of multiple follicular plugs of inspissated sebum on the nose

angles of the mouth and labiomental crease and eventuated in darkening of these areas. Previous reports mention the entity "erythema perinasale," a form of seborrheic dermatitis that manifests as erythema and scaling limited to the nasolabial folds.³ It is said to be more common in women and is clinically an overlap between seborrheic dermatitis and perioral dermatitis. This appears to be a similar localized form of seborrheic dermatitis seen predominantly in persons with Fitzpatrick skin types IV to VI.

Verma, et al.

An often overlooked fact is that mild erythema is not perceptible in type IV to VI skin and therefore patients may fail to observe it and instead pay attention to the subsequent darkening that is more noticeable and embarrassing. A careful examination, however, revealed a background of faint erythema often with small scales along with the darkened skin. The affected areas were usually oily during the rest of the year and got dry in winters when seborrheic dermatitis tends to worsen.⁴

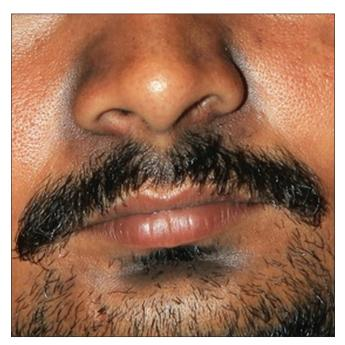

Figure 3: Darkening of the alar grooves and labiomental crease in a man

Seborrheic dermatitis is an inflammatory epidermal disorder with spongiosis as the initial presentation. Presentations vary depending on the stage of the disease (acute, subacute or chronic). Histopathologically, in the acute stage, there is spongiosis and in the chronic stage, there is psoriasiform hyperplasia with minimal spongiosis. Dermatoscopic examination done in our patients has revealed features suggestive of seborrheic dermatitis such as linear and arborizing vessels, light pink background with out of focus vessels and yellow scale.5,6 Moreover, the prominent pigmented pseudonetwork and annular granular structures with brown dots substantiate the epidermal source of this pigment. The presence of both thickened pseudonetwork and presence of brown dots suggests that the pigmentation is a combination of epidermal melanin and epidermal acanthosis and increased melanin-containing keratinocytes. Hence, the darkening can be attributed to epidermal acanthosis and postinflammatory pigmentation. The shadow effect demonstrated accentuates the above findings [Figure 4a and b].

Some patients of seborrheic melanosis have a relatively bulbous nose which makes the alar grooves prominent [Figure 4a]. This could possibly lead to increased accumulation of sebum in these areas without an actual increase in the sebum production.⁷ Additional factors for this pigmentation include a tendency to rub and the use of cosmetics with irritant potential.

Like seborrheic dermatitis elsewhere, this condition responds to topical steroids and topical calcineurin inhibitors. We treated these cases with tacrolimus ointment 0.1% or pimecrolimus 1% cream and emollients leading to resolution of inflammation, lightening and relief of burning. We did not use mild topical steroids due to their potential for abuse.⁸ Tacrolimus ointment caused a burning sensation in some patients owing to a defective barrier function of the involved skin but the tolerance to the drug normalized as the

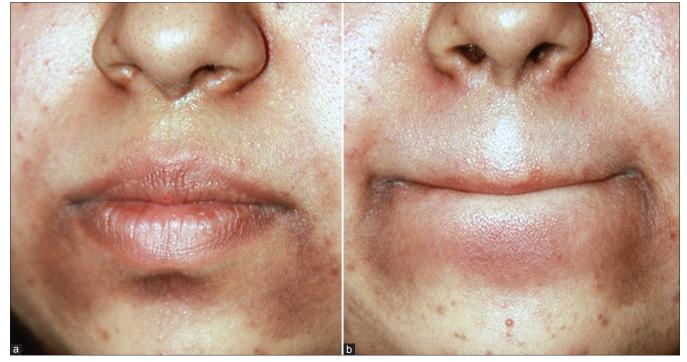

Figure 4: (a) Prominent darkening of the lower central area of the face, bilateral angles of the mouth and labiomental crease (b) Lightening of the the pigmentation after the patient stretches the affected skin by pursing the lips

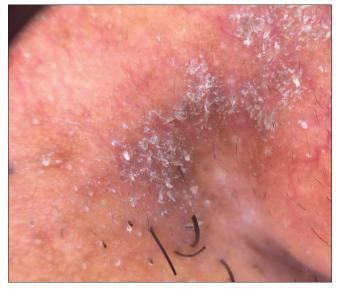

Figure 5a: Yellow scales with light pink background and linear and arborizing vessels in the nasolabial area (×10)

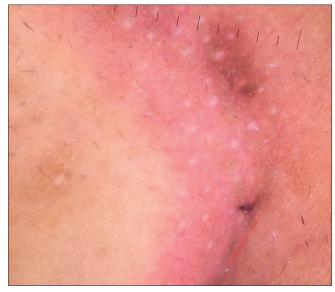

Figure 5b: Light pink erythema with linear vessels with hyperpigmented pseudonetwork at the margin in the nasolabial area $(\times 10)$

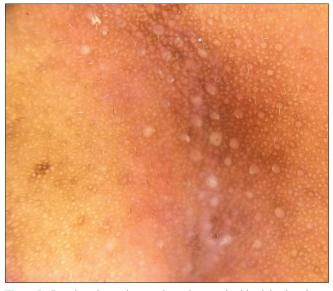

Figure 5c: Prominent hyperpigmented pseudonetwork with minimal erythema at the margins in the nasolabial area $(\times 10)$

erythema resolved. We found that the less irritant pimecrolimus was not as efficacious. Some patients reported a beneficial effect of treatment with ketoconazole cream. The response to these modalities and the lack of response to routine bleaching creams such as those containing hydroquinone, kojic acid, arbutin or combinations thereof may be another pointer to this being a form of seborrheic dermatitis. We advised all the patients to use mild sodium lauryl sulfate-free cleansers and facial cosmetics with no irritant tendency. In addition, the patients were counseled to avoid rubbing the area and use a non-irritating emollient. Explaining the shadow effect was comforting to the patients and helped in convincing them regarding the innocuous nature of the condition.

In conclusion, we present a retrospective study of 12 cases of an entity that Indian dermatologists call "seborrheic melanosis." We have attempted to provide a plausible explanation supporting its

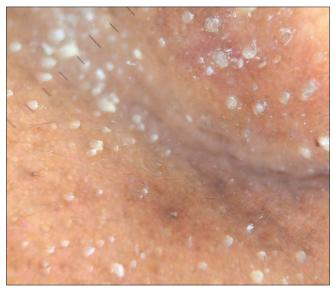

Figure 5d: Whitish yellow excrescences of sebum coating the vellus hair shafts and prominent follicle openings $(\times 10)$

seborrheic origin. Prospective dermatoscopic and histopathological studies may be undertaken and correlated with the clinical findings to delineate the condition further.

Financial support and sponsorship

Nil.

Conflicts of interest

There are no conflicts of interest.

References

- 1. Agache P, Blanc D, Barrand C, Laurent R. Sebum levels during the first year of life. Br J Dermatol 1980;103:643-9.
- Montagna W, editor. Morphology of ageing skin: The cutaneous appendages. In: Advances in Biology of Skin: Ageing. Vol. VI. Oxford: Pergamon Press; 1965. p. 1-16.

- Bieber T. Other types of dermatitis. In: Burgdorf WH, Plewig G, Wolff HH, Landthaler M, editors. Braun-Falco's Dermatology. 3rd ed., Vol. I. Heidelberg: Springer; 2009. p. 425.
- 4. Bukvic Mokos Z, Kralj M, Basta-Juzbašic A, Lakoš Jukic I. Seborrheic dermatitis: An update. Acta Dermatovenerol Croat 2012;20:98-104.
- Kim GW, Jung HJ, Ko HC, Kim MB, Lee WJ, Lee SJ, et al. Dermoscopy can be useful in differentiating scalp psoriasis from seborrhoeic dermatitis. Br J Dermatol 2011;164:652-6.
- Lallas A, Argenziano G, Apalla Z, Gourhant JY, Zaballos P, Di Lernia V, et al. Dermoscopic patterns of common facial inflammatory skin diseases. J Eur Acad Dermatol Venereol 2014;28:609-14.
- Cowley NC, Farr PM, Shuster S. The permissive effect of sebum in seborrhoeic dermatitis: An explanation of the rash in neurological disorders. Br J Dermatol 1990;122:71-6.
- Coondoo A, Phiske M, Verma S, Lahiri K. Side-effects of topical steroids: A long overdue revisit. Indian Dermatol Online J 2014;5:416-25.

Announcement

Pigmentarycon 2017

10th – 12th November 2017, Brilliant Convention Centre, Indore, Madhya Pradesh, India.

3rd Biennial Conference of Pigmentary Disorders Society

On behalf of the Organizing Committee of Pigmentarycon 2017, the Biennial Conference of Pigmentary Disorders Society(PDS), it is our pleasure to invite all fellow dermatologists to participate in Pigmentarycon 2017, Indore.

Register online and save time!

Pigmentarycon 2017 promises to be an academic feast, complete with workshops conducted by revered experts and exciting quizzes for residents and delegates both!

So come visit us in the Street Food capital of India, and savour the taste of the Heart of India!!

Important dates:

Online abstract submission deadline for posters – 30th June 2017

Online abstract submission deadline for free and award papers - 30th June 2017

Dr. Narendra Gokhale, Organising Secretary	Dr. Rashmi Sarkar, Scientific Chair
M-+91 9303261375	+91 9818244340
www.pigmentarycon2017.com	www.pigmentarydisorderssociety.com