

Bowen disease on multiple digits



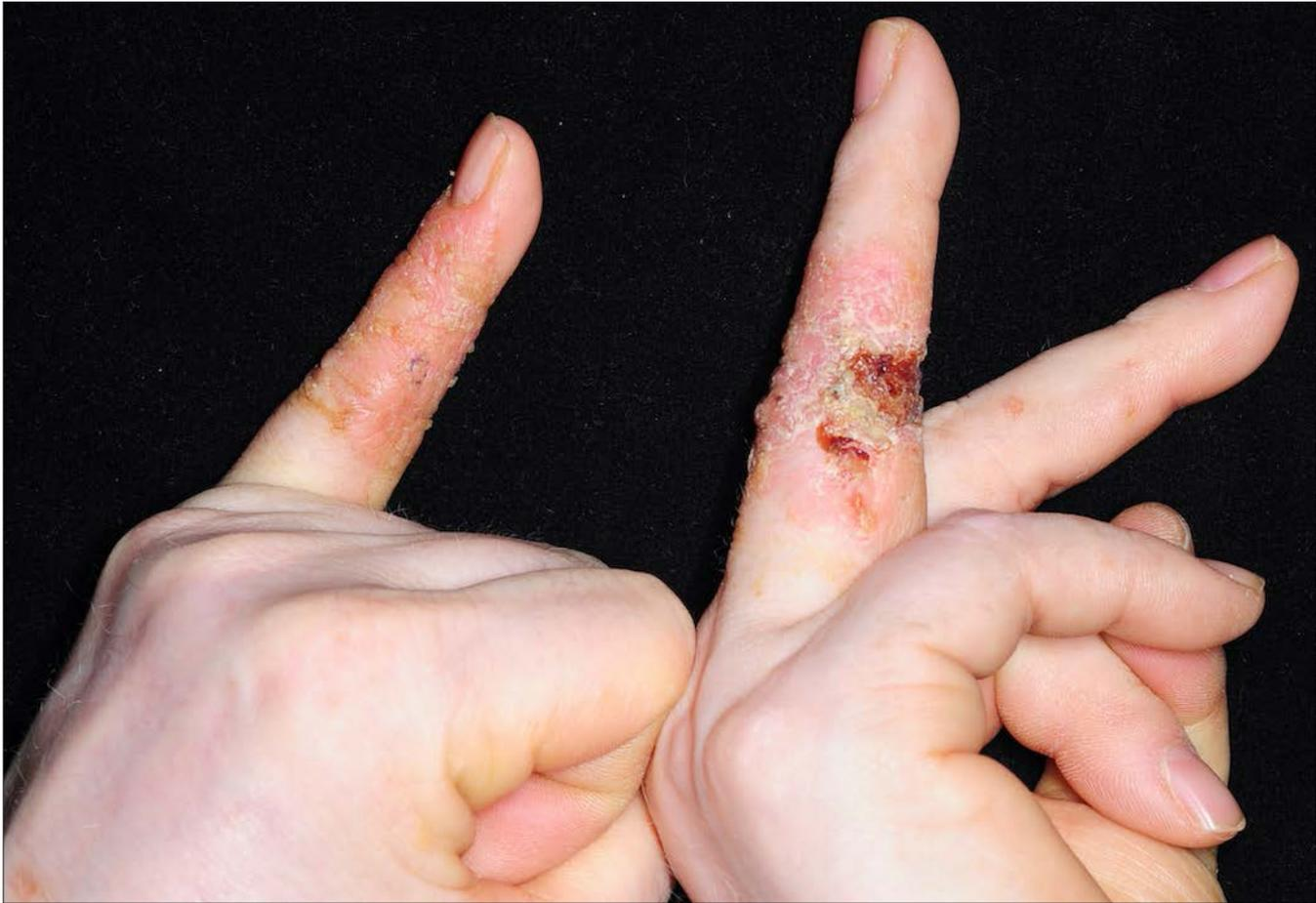

Figure 1: Sharply demarcated red plaques on digits with a scaly and crusty surface

A 55-year-old woman presented with five-year history of erythematous plaques on one finger of each hand without pain or itching. The lesions initially developed on the ring finger of her right hand and gradually involved both hands. She was otherwise healthy and denied arsenic, solar radiation, iatrogenic ultraviolet exposure, radiotherapy and the use of immunosuppressive medications. Examination revealed sharply demarcated red plaques on the right ring finger and left little finger, with overlying scaling and crusting [Figure 1]. Histopathology demonstrated atypical keratinocytes in the entire epidermis. Additionally, the patient tested positive for human papillomavirus 6 expression. The patient was diagnosed as Bowen disease involving multiple digits and was successfully treated with photodynamic therapy.

How to cite this article: Tao R, Li YR, Li H. Bowen disease on multiple digits. *Indian J Dermatol Venereol Leprol* doi: 10.25259/IJDVL_1116_2021

Received date: November, 2021 **Accepted:** February, 2022 **Epub Ahead of Print:** May, 2022 **Published:** ***

DOI: 10.25259/IJDVL_1116_2021 **PMID:** ***

This is an open-access article distributed under the terms of the Creative Commons Attribution-Non Commercial-Share Alike 4.0 License, which allows others to remix, transform, and build upon the work non-commercially, as long as the author is credited and the new creations are licensed under the identical terms.

Declaration of patient consent

The authors certify that they have obtained all appropriate patient consent.

Financial support and sponsorship

Nil.

Conflicts of interest

There are no conflicts of interest.

Rong Tao, Yu Ruo Li, Hang Li

Department of Dermatology and Venereology, Peking University First Hospital, Beijing China

Corresponding author:

Dr. Hang Li,
Department of Dermatology, Peking University First Hospital,
Beijing, China.
drlihang@126.com