Coexistent cutaneous myeloid sarcoma in a patient with invasive papillary carcinoma of thyroid – A rare presentation

Sir,

A 38-year-old male presented to us with multiple pale red and skin-colored swellings over his scalp, face, trunk and thighs of 1 month duration. Initially, the swellings were asymptomatic, but in the week preceding his visit to our hospital, he developed intense itching over the swellings along with intermittent spikes of high-grade fever with sweating. One month prior to the onset of systemic symptoms, he had undergone a surgical procedure of total thyroidectomy and anterolateral neck dissection for invasive papillary carcinoma of the thyroid. The patient had no family history of any malignancy. The patient could recall the presence of a solitary swelling over his forehead even before the surgery, but since then the swellings had increased in number and size to involve the chest, back, abdomen and thighs. On examination, 52 nodules and tumors were seen scattered over the face, scalp, torso and thighs. They were hard in consistency, immobile, nontender and of varying sizes from 1 cm to 7 cm [Figure 1a and b]. Most nodules were of skin color, baring a few large tumors over the lower back and chest which were erythematous. There was no regional adenopathy or organomegaly. His hepatic, renal and metabolic parameters were all within normal limits at the time of the surgery. His blood count was normal except for a total leukocyte count of 10,200/mm³ pre-surgically, that went up to 14,200/mm³ on the first postoperative day and reduced to 12,000/mm³ on the fourth postoperative day, which was considered a part of normal inflammatory response. No immature cells were seen in the peripheral smear then. However, peripheral blood counts done at presentation showed a total white cell count of 48,000 with 14% blasts.

The clinical differential diagnoses considered were cutaneous metastatic thyroid nodules, cutaneous lymphoma, sarcoidosis, Sweet's syndrome, nodular amyloidosis or leprosy. A skin biopsy was done for further evaluation. The biopsy showed infiltration by round-to-oval cells in diffuse sheets involving the entire dermis (both superficial and deep dermis) with the destruction of appendages [Figure 2a-c]. Mitotic figures were scanty. Immunohistochemical investigations revealed that these tumor cells were diffusely and strongly positive

for myeloperoxidase [Figure 3a], leucocyte common antigen CD117 [Figure 3b], CD 45 [Figure 3c] and CD99 [Figure 3d]. The Ki 67 labeling index was 95%. Tumor cells were negative for CD3, CD20, CD30, CD56, CD68 and CD34 (markers of myeloid cell line). Based on the myeloperoxidase, CD117 and CD99 positivity, a final diagnosis of cutaneous myeloid sarcoma was made. Bone marrow biopsy revealed the full diagnosis to be acute myeloid leukemia M3 with 28% myeloblasts along with promyelocytes and Auer rods [Figure 3e].

As per the World Health Organization, myeloid sarcoma is a tumor mass consisting of myeloid blasts with or without maturation, occurring at a site other than bone marrow.1 Also known as granulocytic sarcoma or chloroma (as it produces a greenish color due to the presence of enzyme myeloperoxidase), it is an uncommon presentation of underlying myeloid disorders such as acute myeloid leukemia, myeloproliferative neoplasms and myelodysplastic syndromes.^{2,3} Skin is a common extramedullary site for seeding of such tumor cells, in which case it is termed cutaneous myeloid sarcoma. Other sites reported to be involved are the central nervous system, lymph nodes, gastrointestinal tract, liver, lungs, spleen, oral mucosa and testes.^{2,4} The temporal relationship of cutaneous myeloid sarcoma with underlying bone marrow disease varies; it may precede, follow or occur concomitantly with the diagnosis of leukemia in the marrow. In this case, the cutaneous disease preceded the bone marrow diagnosis.

Myeloid sarcoma is reported in 2.5% to 9.1% of patients with acute myeloid leukemia.² Studies of cutaneous involvement in myeloid sarcoma are limited to case reports only, apart from a single 19-year long retrospective study of 83 patients.⁴ The presence of cutaneous myeloid sarcoma indicates acute transformation of the underlying bone marrow disease and carries a poor prognosis and high mortality, with most disease-related deaths occurring within the first year of diagnosis.^{3,4} Chromosomal abnormalities,

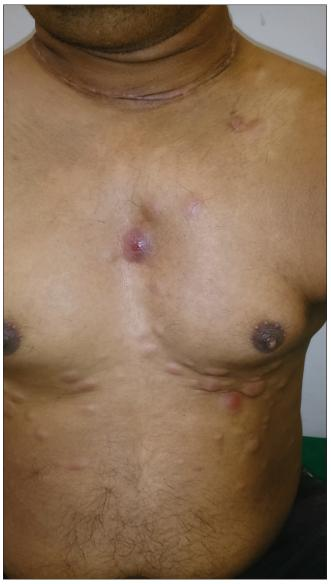

Figure 1a: Abdomen and chest showing multiple skin-colored and pale red nodules of different sizes, surgical scar over the neck is also seen

particularly t (8,21), is more frequently associated with it. In the said case, chromosomal studies could not be done due to financial constraints. Further, the family members of the patient were screened for the presence of any malignancy but none were detected.

Leukemia cutis is the infiltration of the epidermis, dermis or subcutis by neoplastic leukocytes (leukemia cells) resulting in clinically identifiable lesions in the form of nodules and plaques. Leukemia cutis as an entity differs from cutaneous myeloid sarcoma in the manner that the cellular infiltrate in the former can be of either myeloid or lymphoid lineage, whereas in the latter condition, the infiltrate comprises mature or immature myeloid blast cells and can involve any extracutaneous site of the body, when it is termed as myeloid sarcoma.

The histopathological differential diagnoses for cutaneous myeloid sarcoma are non-Hodgkin's lymphoma, lymphoblastic

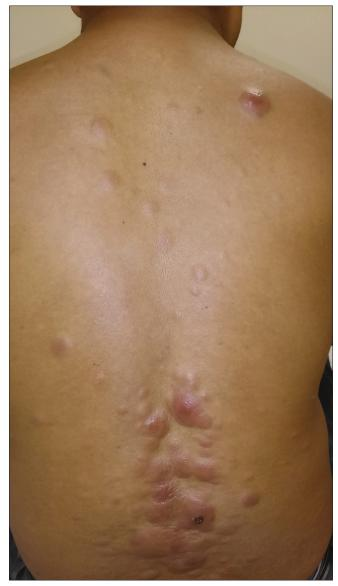

Figure 1b: Back of the patient showing multiple skin-colored and pale red nodules of different sizes

leukemia, nodular melanoma, Ewing's sarcoma, blastic plasmacytoid dendritic cell neoplasm and extramedullary haematopoiesis.^{2,4} Immunohistochemistry helps to arrive at a diagnosis using antibodies against sensitive (CD43 and lysozyme) and specific (myeloperoxidase, CD68, CD117 and CD34) markers.^{2,4} In this case, the cells were myeloperoxidase positive but CD34 negative. Myeloperoxidase and/or CD34 positivity were observed in 56% and 19% of tested cases, respectively, as per the findings of a retrospective study of 83 patients of cutaneous myeloid sarcoma.⁴ Myeloperoxidase is the most important marker of myeloid cell line but is positive in only half of the cases. Therefore, a battery of markers are required to establish the myeloid lineage of the cells, which at times might be further complicated by the discordance between the positivity of the cells in bone marrow and skin.^{2,4}

Skin manifestations of internal malignancy are a diagnostic challenge for clinicians. This case is unique in the sense that two

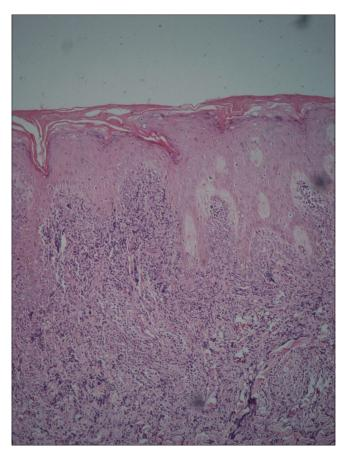

Figure 2a: Tumor infiltrate composed of diffuse sheets of round to oval tumor cells infiltrating both papillary and reticular dermis with destruction of dermal appendages (H and E, $\times 100$)

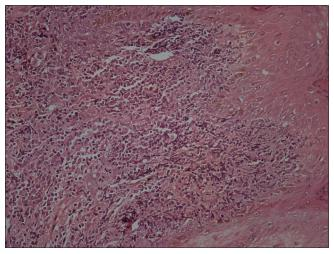

Figure 2c: Diffuse monotonous infiltrate of medium-to-small round cells with teased out nuclei in the subepidermal region touching the basal cell layer and melanocytes with blunted and broadened papillary dermis (H and E₂×100)

unrelated neoplastic conditions coexisted and presented roughly at the same time. Because the patient presented with the skin nodules after surgery for thyroid neoplasm, the onco-surgeon considered it to be metastatic thyroid disease, but biopsy findings suggested an unrelated distinct neoplastic condition. Whether this coexistence is purely a chance association or due to a common genetic alteration remains to be proven. To our knowledge, we

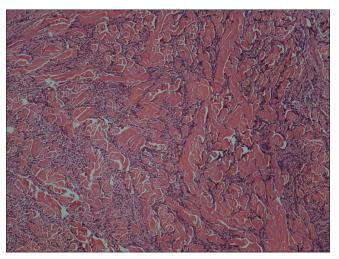

Figure 2b: Tumor cells with scanty rim of basophilic cytoplasm and fine nuclear chromatin seen infiltrating and separating the dermal collagen in nests and sheets (H and E, \times 100)

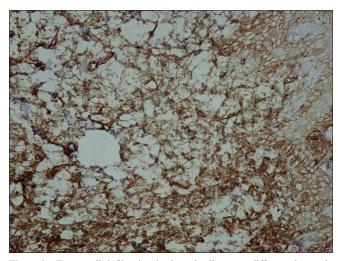

Figure 3a: Tumor cells infiltrating the dermal collagen are diffuse and strongly positive for myeloperoxidase (diaminobenzidine chromogen, ×200)

could not find any previous reports of cutaneous myeloid sarcoma coexisting with thyroid neoplasm. A report of cutaneous myeloid sarcoma occurring at the site of haematoma and postsurgical scar after surgery for squamous cell carcinoma in the same patient has been described, which has been attributed to Koebners response by the authors.³ Our patient was referred to a hematology center where he was treated with combination chemotherapy of all-trans retinoic acid with idarubicin and cytarabine as induction regimen followed by 6 mercaptopurine, all-trans retinoic acid and methotrexate as maintenance regimen. The patient successfully completed the induction phase of the therapy, but during the early maintenance phase, he had severe pneumonia and septicemia due to which he succumbed.

To summarize, cutaneous myeloid sarcoma, though uncommon, should always be kept in mind as a differential diagnosis of cutaneous nodules and tumors; biopsy with histopathology and immunohistochemistry study is of utmost importance to arrive at a proper diagnosis. Finally, unrelated neoplastic conditions may coexist in individual patients and pose difficulty and confusion

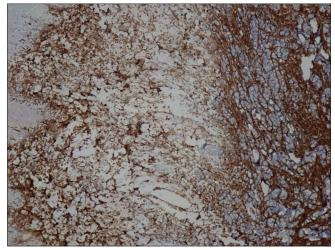

Figure 3b: Tumor cells showing diffuse strong cytoplasmic positivity for CD117 (diaminobenzidine chromogen, ×100)

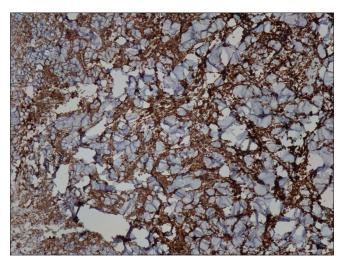

Figure 3c: Tumor cell infiltrate with diffuse strong cytoplasmic positivity for CD45 (diaminobenzidine chromogen, ×100)

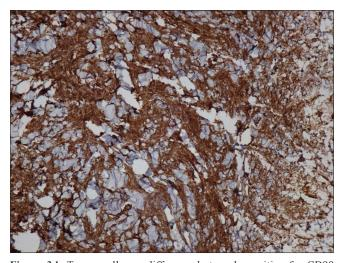

Figure 3d: Tumor cells are diffuse and strongly positive for CD99 (diaminobenzidine chromogen, ×100)

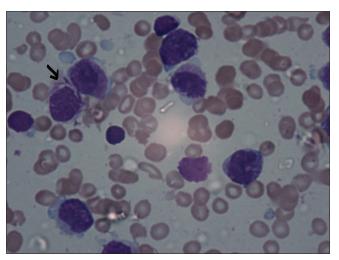

Figure 3e: Bone marrow biopsy showing myeloblasts and promyelocytes with Auer rods (depicted by arrow) (Giemsa, ×1000)

in diagnosis, warranting a multidisciplinary approach for optimal diagnosis and management.

Declaration of patient consent

The authors certify that they have obtained all appropriate patient consent forms. In the form, the patient has given his consent for his images and other clinical information to be reported in the journal. The patient understand that name and initials will not be published and due efforts will be made to conceal identity, but anonymity cannot be guaranteed.

Financial support and sponsorship $\ensuremath{\mathrm{Nil}}$.

Conflicts of interest

There are no conflicts of interest.

Satyabrata Tripathy, Nachiketa Mohapatra¹, Manas Baisakh¹

Departments of Dermatology and ¹Histopathology, Apollo Hospitals,
Bhubaneswar, Odisha, India

Correspondence: Dr. Satyabrata Tripathy,
Department of Dermatology, Apollo Hospitals, Sainik School Road,
Bhubaneswar - 751 005, Odisha, India.
E-mail: drsatyabrata@rediffmail.com

References

- Swerdlow SH, Campo E, Harris NL, Jaffe ES, Pileri SA, Stein H, et al., editors. WHO Classification of Tumours of Haematopoetic and Lymphoid Tissues. Lyon: IARC Press; 2008.
- Bakst RL, Tallman MS, Douer D, Yahalom J. How I treat extramedullary acute myeloid leukemia. Blood 2011;118:3785-93.

- Nizery-Guermeur C, Le Gall-Ianotto C, Brenaut E, Couturier MA, Talagas M, Andrieu-Key S, et al. Cutaneous granulocytic sarcoma and Koebner phenomenon in a context of myelodysplastic syndrome. JAAD Case Rep 2015;1:207-11.
- Hurley MY, Ghahramani GK, Frisch S, Armbrecht ES, Lind AC, Nguyen TT, et al. Cutaneous myeloid sarcoma: Natural history and biology of an uncommon manifestation of acute myeloid leukemia. Acta Derm Venereol 2013;93:319-24.

This is an open access journal, and articles are distributed under the terms of the Creative Commons Attribution-NonCommercial-ShareAlike 4.0 License, which allows others to remix, tweak, and build upon the work non-commercially, as long as appropriate credit is given and the new creations are licensed under the identical terms.

Access this article online	
Quick Response Code:	Website: www.ijdvl.com
	DOI: 10.4103/ijdvl.IJDVL_630_17

How to cite this article: Tripathy S, Mohapatra N, Baisakh M. Coexistent cutaneous myeloid sarcoma in a patient with invasive papillary carcinoma of thyroid – A rare presentation. Indian J Dermatol Venereol Leprol 2018;84:477-81.

Received: November, 2017. Accepted: February, 2018. © 2018 Indian Journal of Dermatology, Venereology and Leprology | Published by Wolters Kluwer - Medknow