Ectodermal dysplasia-skin fragility syndrome – identification of a novel plakophilin1 (*PKP1*) gene variant through whole exome sequencing

Dear Editor,

A 16-year-old boy, presented with generalised skin erosions, dryness and cracking of lips, thickened skin on the palms and soles, abnormal nails, and woolly hair. The symptoms started at the age of 3 months with gradual progression. He was the first child of a second-degree consanguineous marriage, with his younger sister and both parents being asymptomatic. On physical examination, his height (147 cm) and weight (33 kg)

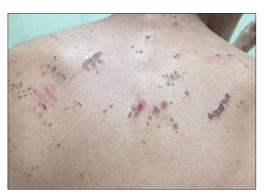

Figure 1a: Superficial erosions on the upper trunk.

were below the third centile for his age, with a normal gait. Cutaneous examination revealed generalised xerosis with features of skin fragility in the form of numerous superficial skin erosions with crusting on the upper back [Figure 1a], chest, and limbs, with the face being relatively spared. Palmoplantar keratoderma was present with superficial fissures [Figures 1b and 1c]. The scalp showed coarse woolly hair, without alopecia/hypotrichosis, but with remarkably

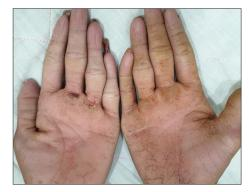

Figure 1b: Palmar keratoderma.

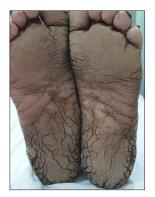

Figure 1c: Plantar keratoderma.

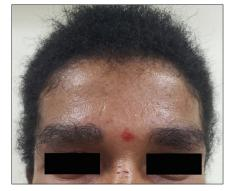

Figure 1d: Scalp and eyebrows showing woolly hair.

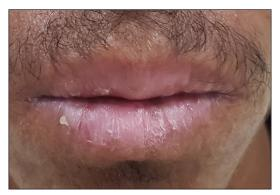

Figure 1e: Erosions and scaling of lips.

How to cite this article: Konda SC, Biswas A, Konda A, Rao VR, Adepu V. Ectodermal dysplasia-skin fragility syndrome – identification of a novel plakophilin1 (*PKP1*) gene variant through whole exome sequencing. Indian J Dermatol Venereol Leprol. doi: 10.25259/ IJDVL 420 2023

Received: April, 2023 Accepted: October, 2023 EPub Ahead of Print: March, 2024 Published: ***

DOI: 10.25259/IJDVL_420_2023 PMID: ***

This is an open-access article distributed under the terms of the Creative Commons Attribution-Non Commercial-Share Alike 4.0 License, which allows others to remix, tweak, and build upon the work non-commercially, as long as the author is credited and the new creations are licensed under the identical terms.

easy pluckability [Figure 1d]. The eyebrows looked thick and dense, with the eyelashes being normal. The lips and perioral region were red, scaly, and fissured [Figure 1e]. Nails were dystrophic with subungual hyperkeratosis and distal curving. A general examination of all other systems, including the cardiovascular system, was normal.

A trichogram of plucked hair showed dystrophic anagen hair. Histopathology revealed widened intercellular spaces with a split in the sub-corneal layer [Figure 2a].

Scanning electron microscopy (SEM) of hair revealed damaged, rough cuticles with paint brush fractures of the cortex and dystrophic anagen roots [Figures 2b and 2c].

Whole-exome sequencing identified a novel missense variant, c.1061T>C (p. Leu354Pro) in exon 6 of plakophilin 1 gene. This variant was validated using sanger sequencing in the proband, parents, and younger sister. Both the parents and the sister were heterozygous, whereas the proband was homozygous for the mutant variant [Figures 3a and 3b]. Pathogenicity prediction software tools predicted this variant to be deleterious. The 3D structure of the wild and mutant protein showed a change in the orientation of amino acid–producing destabilizing effects [Figure 3c].

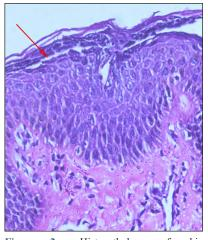

Figure 2a: Histopathology of skin ((Haematoxylin and Eosin' 40x) staining under 40 magnification) with arrow showing the blister.



Figure 2c: Scanning electron microscopic image of hair showing fractured cortex.

The differential diagnoses considered were generalised epidermolysis bullosa simplex (excluded by lack of extensive blisters), Naxos and Carvajal syndrome (excluded by lack of cardiomyopathy), and Kindler epidermolysis bullosa (excluded by lack of photosensitivity and poikiloderma).

As there are no specific treatments for this condition, the boy was managed conservatively with moisturisers and topical antibacterials for skin lesions, lip balms for the lips, and keratolytic creams for the palms and soles.

Discussion

Desmosomes are junctions essential for preserving tissue integrity by tethering adjoining cells and anchoring the cell membrane to the keratin intermediate filament cytoskeleton internally. These are intercellular junctional complexes primarily found in epithelial tissues but also in meninges, lymph node follicles, and myocardium.¹ The main structural constituents of desmosomes are a) the cadherins – desmogleins and desmocollins; b) the plakins – desmoplakin, periplakin, and envoplakin; and c) the armadillo family of proteins – plakoglobin, plakophilins (PKP1 and 2). These interact with one another near the plasma membrane and with keratin intermediate filaments in the cytoplasm. Ectodermal



Figure 2b: Scanning electron microscopic (SEM) Image of hair showing dystrophic anagen root.

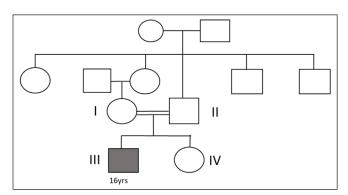

Figure 3a: Family pedigree: Gray box shows the affected proband.

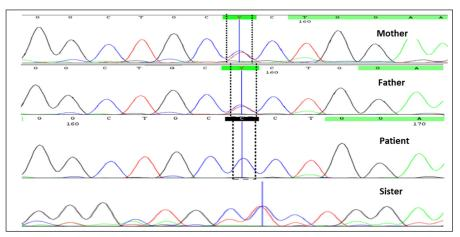

Figure 3b: Sanger sequencing showing homozygous variation in the proband as compared to parents and sibling. A: Adenine, T: Thiamine, C: Cytosine, G: Guanine.

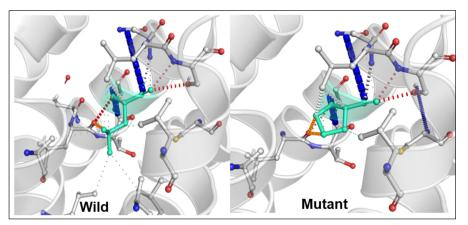

Figure 3c: Destabilizing change in orientation of protein structure due to the presence of a mutation.

dysplasia-skin fragility syndrome, first described by McGrath *et al.*² is a rare autosomal recessive genodermatosis characterised by cutaneous erosions/blisters, palmoplantar keratoderma, hair abnormalities/alopecia, characteristic lip scaling with fissures and nail dystrophy resulting from loss of function mutations in the Plakophilin 1 (*PKP1*) gene.²

An ectodermal dysplasia-skin fragility syndrome patient born out of consanguineous marriage and possessing a homozygous variant in the *PKP1* gene causing a substitution of leucine with proline at codon 1061 is described here. In the literature review of all reported cases [Table 1], homozygosity was present in 87% and parental consanguinity was present in 66% of cases, including the present case. Twenty three cases have been reported with confirmed bi-allelic mutations in the *PKP1* gene, ours being the latest. Structurally, PKP1 is located close to the plasma membrane in the desmosomal plaque, binding and interacting primarily with desmoplakin (via the amino-terminal domain).^{2,3}

Desmosomal PKP1 distribution is concentrated in the suprabasal layers of stratified and complex epithelia such as skin, outer root sheath cells of hair follicles, etc.⁴ PKP1 is a multifunctional protein promoting desmosomal stability.⁵

In previously reported studies, skin fragility, and nail involvement were present in all 23 cases, as in our case. Perioral and lip erythema, scaling and fissures were reported in 18/23 cases, palmoplantar keratoderma in 21/23 cases and alopecia/hypotrichosis/woolly hair in 22/23 cases. Additionally, hypohidrosis was reported in 6/23 cases and pruritus, dental anomalies, recurrent cutaneous infections, pneumonia, delayed milestones, and low height and weight centiles were present in a few cases.³ We observed that ectodermal dysplasia-skin fragility syndrome occurred in all ethnic populations [Table 1]. Mutations in the head domain (5'N-terminal) resulted in absent or markedly decreased PKP1 with an early onset of symptoms that were severe in nature, especially skin fragility (average age 2.9 years). Further down mutations towards the C-terminal/3'end resulted in reduced PKP1 and milder symptoms with later onset) (average age 28.2 years). Mutations in the armadillo repeat units 1, 2, and 3 were associated with woolly/curly/ wiry hair, including our case.

Perioral and lip scaling and fissuring is a persistent and prominent distinguishing feature that should prompt the clinician to consider ectoderma dysplasis-skin fragility syndrome. Hair pathology varied from total alopecia to sparse

Table 1: Studies that reported PKP1 variants for EDSF syndrome						
S. No	Age (years)/Gender	Origin/Ethnicity	Parental consanguinity	Zygosity	Variant, AA change	Variation
12	6/M	British	No	Compound heterozygous	c.910C>T – p.Gln304* c.1132ins28 – NA	Nonsense Frameshift
2 ³	0.5/F	Arab	Yes	Homozygous	c.847-2A>G-N/A	Splice site
3 ³	3/F	Arab	Yes	Homozygous	c.203-1G>A-N/A	Splice site
4 ⁵	1/F	Egyptian (case 1)	Yes	Homozygous	c409_410insAC - p.Thr137Thrfs*61	Frameshift
55	0.9/M	Egyptian (case 2)	No	Homozygous	c1213delA – p.Arg411Glufs*22	Frameshift
66	8/M	Chinese	No	Homozygous	c.723delG –p.E241Dfs*4	Frameshift
77	1.5/M	British	No	Compound heterozygous	c.203-1G>A – N/A c.213T>G - p.Tyr71*	Splice site Nonsense
88	17/M	British	No	Homozygous	c.1233-2A>T – N/A	Splice site
9 ⁹	42/M	Japan	Yes	Homozygous	c.2021+1G>A-N/A	Splice site
10^{10}	33/M	Dutch	N/A	Homozygous	c1680+1G>A-N/A	Splice site
1111	3/F	Chinese	No	Compound heterozygous	c.1835-2A>G – N/A c.1053T>A+1054 – N/A +1G>T	Splice site
1212	6/M	Turkish	Yes	Homozygous	c.888delC-p.Arg297Alafs*42	Frameshift
1313	10/M	Brazilian	Yes	Homozygous	c.2014C>T – p.Arg672*	Nonsense
14^{14}	1.2/F	Iraqi	Yes	Homozygous	c.897del5 - p.Asn300Glufs*60	Frameshift
1515	15/M	Spanish	N/A	Homozygous	c.1233-2A>G-N/A	Splice site
16^{16}	5/F	Egyptian	Yes	Homozygous	c.203-1G>T - N/A	Splice site
17^{16}	4/F	Egyptian	Yes	Homozygous	c.203-1G>T - N/A	Splice site
18^{17}	27/F	Turkish	Yes	Homozygous	c.1411-9G>A-N/A	Splice site
19^{18}	29/M	Turkish	Yes	Homozygous	$c.1414_1415 delTG-p.Val472Glyfs*28$	Frameshift
2019	2/F	Caucasian	No	Homozygous in lesional skin	c.638delT - p.V213Gfs*33	Frameshift
2120	5/M	Chinese	N/A	Homozygous	c.203-1G>A-N/A	Splice site
2221	16/F	Spanish	Yes	Homozygous	c.455C>T – p.Ala152Val	Missense
2321	Neonate/F	Spanish	Yes	Homozygous	c.455C>T – p.Ala152Val	Missense
24**	16/M	Indian	Yes	Homozygous	C1061T>C p.Leu354Pro	Missense

Abbreviations: PKP 1: plakophilin 1, EDSF: Ectodermal dysplasia skin fragility syndrome, M: male, F: female, N/A: not available, AA: amino acid, A: adenine, C: cytosine, T: thiamine, G: guanine, *: stop codon, **: present study.

and woolly hair, which is due to abnormal or absent PKP1 in the suprabasal cells of the outer root sheath of hair follicles. The hair in our patient was normal at birth but subsequently became woolly and was strikingly easily pluckable, which was not reported in any other case. Similar trichogram and scanning electron microscopy hair findings were reported in 2020 by Sun *et al.*⁶

Conclusion

PKP1 mutations, though rare, constitute an important disorder of desmosomes with core clinical features of skin fragility, lip, and perioral scaling, nail abnormalities, palmoplantar keratoderma and alopecia/hypotrichosis/woolly hair. We herewith report a case of ectodermal dysplasia-skin fragility/McGrath syndrome in an Indian boy with a novel homozygous missense mutation in the *PKP1* gene, in exon 6 in the armadillo repeat region motif-3 with a review and expansion of current literature on the *PKP1* mutation database and phenotype–genotype correlation.

Declaration of patient consent

The authors certify that they have obtained all appropriate patient consent.

Financial support and sponsorship Nil.

Conflicts of interest

There are no conflicts of interest.

Use of artificial intelligence (AI)-assisted technology for manuscript preparation

The authors confirm that there was no use of artificial intelligence (AI)-assisted technology for assisting in the writing or editing of the manuscript and no images were manipulated using AI.

Sharath Chandra Konda, Amitabh Biswas¹, Amritha Konda², Vadlamudi Raghavendra Rao³, Vilas Adepu⁴

Department of Dermatology, SVS Medical College, Yenugonda, Mahabubnagar, Telangana, ¹Departments of Orthogenetics Lab and Orthopedics, All India Institute of Medical Sciences, New Delhi, ²Medical Student, SVS Medical College, Paulsabgutta, Mahbubnagar, Telangana, ³Department of Genetics, Genome Foundation, Hyderabad, Telangana, ⁴Consultant Dermatologist, Dr Vilas Skin and Hair Center, Banjara Hills, Hyderabad, Telangana, India

Corresponding author:

Dr. Sharath Chandra Konda,

Department of Dermatology, SVS Medical College, Yenugonda, Mahabubnagar, Telangana, India. drsharath2k@yahoo.co.in

References

- South A P. Plakophilin 1: An important stabiliser of desmosomes. Clin Exp Dermatol 2004;29:161–7.
- 2. McGrath JA, McMillan JR, Shemanko CS, Runswick SK, Leigh IM, Lane EB, *et al.* Mutations in the plakophilin 1 gene result in ectodermal dysplasia/skin fragility syndrome. Nat Genet 1997;17:240–4.
- Sprecher E, Molho-Pessach V, Ingber A, Sagi E, Indelman M, Bergman R. Homozygous splice site mutations in PKP1 result in loss of epidermal plakophilin 1 expression and underlie ectodermal dysplasia/skin fragility syndrome in two consanguineous families. J Invest Dermatol 2004;122:647–51.
- Adhe VS, Dongre AM, Khopkar US. Ectodermal dysplasia-skin fragility syndrome. Indian J Dermatol Venereol Leprol 2011;77:503–6.
- Doolan BJ, Gomaa NS, Fawzy MM, Dogheim NN, Liu L, Mellerio JE, *et al.* Ectodermal dysplasia-skin fragility syndrome: Two new cases and review of this desmosomal genodermatosis. Exp Dermatol 2020;29:520–30.
- Sun B, Ran X, Wen P, Liu L, Wang X, Li M, et al. Novel homozygous deletion of the plakophilin-1 gene in a Chinese patient with ectodermal dysplasia–skin fragility syndrome. J Dermatol 2020;47:779–81.
- McGrath JA, Hoeger PH, Christiano AM, McMillan JR, Mellerio JE, Ashton GHS, *et al.* Skin fragility and hypohidrotic ectodermal dysplasia resulting from ablation of plakophilin 1. Br J Dermatol 1999;140:297–307.
- Whittock NV, Haftek M, Angoulvant N, Wolf F, Perrot H, Eady Raj, et al. Genomic amplification of the human plakophilin 1 gene and detection of a new mutation in ectodermal dysplasia/skin fragility syndrome. J Invest Dermatol 2000;115:368–74.
- Hamada T, South AP, Mitsuhashi Y, Kinebuchi T, Bleck O, Ashton GHS, *et al.* Genotype-phenotype correlation in skin fragility-ectodermal dysplasia syndrome resulting from mutations in plakophilin 1. Exp Dermatol 2002;11:107–14.

- Steijlen PM, Van Steensel MAM, Jansen BJH, Blokx W, Van de Kerkhof PCM, Happle R, *et al.* J Invest Dermatol 2004;122:1321–4.
- Zheng R, Bu DF, Zhu XJ. Compound heterozygosity for new splice site mutations in the plakophilin 1 gene (PKP 1) in a Chinese case of ectodermal dysplasia-skin fragility syndrome. Acta Derm Venereol 2005;85:394–9.
- Ersoy-Evans S, Erkin G, Fassihi H, Chan I, Paller AS, Surucu S, et al. Ectodermal dysplasia-skin fragility syndrome resulting from a new homozygous mutation, 888delC, in the desmosomal protein plakophilin 1. J Am Acad Dermatol 2006;55:157–61
- Tanaka A, Lai-Cheong JE, Café MEM, Gontijo B, Salomao PR, Pereira L, et al. Novel truncating mutations in PKP 1 and DSP cause similar skin phenotypes in two Brazilian families. Br J Dermatol 2009;160: 692–7.
- Boyce AE, McGrath JA, Techanukul T, Murrell DF, Chow CW, McGregor L, *et al.* Ectodermal dysplasia-skin fragility syndrome due to a new homozygous internal deletion in the PKP1 gene. Australas J Dermatol 2012;53:61–5.
- Hernandez-Martin A, Torrelo A, Ciria S, Colmenero I, Aguilar A, Grimalt R, *et al.* Ectodermal dysplasia-skin fragility syndrome: A novel mutation in the PKP1 gene. Clin Exp Dermatol 2013;38:787-90.
- Abdalla EM, Has C. A plakophilin-1 gene mutation in an Egyptian family with ectodermal dysplasia-skin fragility syndrome. Mol Syndromol 2014;5:304–6.
- Hsu CK, Liu L, Can PK, Kocaturk E, McMillan JR, Gungor S, et al. J Dermatol Sci 2016;84:210.
- Alatas ET, Kara A, Kara M, Dogan G, Baysal O. Ectodermal dysplasiaskin fragility syndrome with a new mutation. Indian J Dermatol Venereol Leprol 2017;83:476–9.
- Vazquez-Osorio I, Chmel N, Rodriguez-Diaz E, Gonzalvo-Rodriguez P, Happle R, Bueno E, *et al.* A case of mosaicism in ectodermal dysplasiaskin fragility syndrome. Br J Dermatol 2017;177:101–2.
- Ruan QF, Xia C, Xie WG. Histopathological and genetical diagnosis of one case of neonatal ectodermal dysplasia/skin fragility syndrome. Zhonghua Shao Shang Za Zhi 2020;36:500–2.
- Cuenca-Barrales C, Monserrat-Garcia MT, Dominguez-Cruz JJ, Sunol-Capella M, Zulueta-Dorado T, Fernandez R, *et al.* Ectodermal dysplasiaskin fragility syndrome: Two new cases with a novel missense mutation. J Dtsch Dermatol Ges 2020;19:595–7.