### Indian Journal of

## Dermatology, Venereology & Leprology

Journal indexed with SCI-E, PubMed, and EMBASE

| Val 74 | Lacres 2 | Mar-Apr   | ാഗഗ   |
|--------|----------|-----------|-------|
| VOI /4 | 135UE /  | i wai-adi | -/000 |
|        |          |           |       |

CONTENTS

#### **EDITORIAL**

| Management of aut | oimmune urticaria |
|-------------------|-------------------|
|-------------------|-------------------|

Arun C. Inamadar, Aparna Palit 89

#### **VIEW POINT**

#### **REVIEW ARTICLE**

#### **Psoriasiform dermatoses**

Virendra N. Sehgal, Sunil Dogra, Govind Srivastava, Ashok K. Aggarwal......

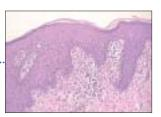

94

#### **ORIGINAL ARTICLES**

A study of allergen-specific IgE antibodies in Indian patients of atopic dermatitis

Chronic idiopathic urticaria: Comparison of clinical features with positive autologous serum skin test

George Mamatha, C. Balachandran, Prabhu Smitha.....

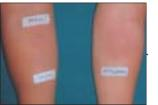

105

Autologous serum therapy in chronic urticaria: Old wine in a new bottle

Use of patch testing for identifying allergen causing chronic urticaria

#### Vitiligoid lichen sclerosus: A reappraisal

Venkat Ratnam Attili, Sasi Kiran Attili.....



118

#### **BRIEF REPORTS**

Activated charcoal and baking soda to reduce odor associated with extensive blistering disorders

Arun Chakravarthi, C. R. Srinivas, Anil C. Mathew.....



122

Nevus of Ota: A series of 15 cases

Shanmuga Sekar, Maria Kuruvila, Harsha S. Pai

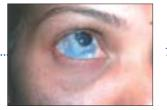

125

#### **CASE REPORTS**

Hand, foot and mouth disease in Nagpur

Vikrant A. Saoji.....

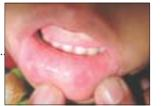

133

Non-familial multiple keratoacanthomas in a 70 year-old long-term non-progressor HIV-seropositive man

Hemanta Kumar Kar, Sunil T. Sabhnani, R. K. Gautam, P. K. Sharma,
Kalpana Solanki, Meenakshi Bhardwaj......

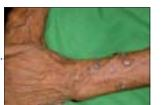

136

Late onset isotretinoin resistant acne conglobata in a patient with acromegaly

Kapil Jain, V. K. Jain, Kamal Aggarwal, Anu Bansal.....

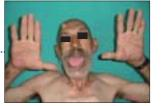

139

Familial dyskeratotic comedones

M. Sendhil Kumaran, Divya Appachu, Elizabeth Jayaseelan.....

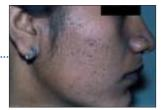

142

158

159

Nasal NKT cell lymphoma presenting as a lethal midline granuloma Vandana Mehta, C. Balachandran, Sudha Bhat, V. Geetha, Donald Fernandes ........ 145 Childhood sclerodermatomyositis with generalized morphea Girishkumar R. Ambade, Rachita S. Dhurat, Nitin Lade, Hemangi R. Jerajani...... 148 Subcutaneous panniculitis-like T-cell cutaneous lymphoma Avninder Singh, Joginder Kumar, Sujala Kapur, V. Ramesh..... 151 **LETTERS TO EDITOR** Using a submersible pump to clean large areas of the body with antiseptics C. R. Srinivas 154 **Peutz-Jeghers syndrome with prominent palmoplantar** pigmentation K. N. Shivaswamy, A. L. Shyamprasad, T. K. Sumathi, C. Ranganathan ...... 154 Stratum corneum findings as clues to histological diagnosis of pityriasis lichenoides chronica Rajiv Joshi 156 **Author's reply** S. Pradeep Nair 157 Omalizumab in severe chronic urticaria Hypothesis: The potential utility of topical effornithine against cutaneous leishmaniasis

M. R. Namazi

A. Gnaneshwar Rao, Kamal K. Jhamnani, Chandana Konda .....

Nodular melanoma in a skin graft site scar

| Palatal involvement in lepromatous leprosy  A. Gnaneshwar Rao, Chandana Konda, Kamal Jhamnani   | 161 |
|---|-----|
| Unilateral nevoid telangiectasia with no estrogen and progesterone receptors in a pediatric patient  E. Sule Afsar, Ragip Ortac, Gulden Diniz   | 163 |
| Eruptive lichen planus in a child with celiac disease  Dipankar De, Amrinder J. Kanwar  | 164 |
| Xerosis and pityriasis alba-like changes associated with zonisamide Feroze Kaliyadan, Jayasree Manoj, S. Venkitakrishnan  | 165 |
| Treatment of actinomycetoma with combination of rifampicin and co-trimoxazole  Rajiv Joshi  | 166 |
| Author's reply M. Ramam, Radhakrishna Bhat, Taru Garg, Vinod K. Sharma, R. Ray, M. K. Singh, U. Banerjee, C. Rajendran  |     |
| Vitiligo, psoriasis and imiquimod: Fitting all into the same pathway  Bell Raj Eapen  |     |
| Author's reply Engin Şenel, Deniz Seçkin  |     |
| Multiple dermatofibromas on face treated with carbon dioxide laser: The importance of laser parameters  Kabir Sardana, Vijay K. Garg  |     |
| Author's reply D. S. Krupa Shankar, A. Kushalappa, K. S. Uma, Anjay A. Pai  |     |
| Alopecia areata progressing to totalis/universalis in non-insulin dependent diabetes mellitus (type II): Failure of dexamethasone-cyclophosphamide pulse therapy Virendra N. Sehgal, Sambit N. Bhattacharya, Sonal Sharma, Govind Srivastava, Ashok K. Aggarwal | 171 |
| Subungual exostosis  Kamal Aggarwal Sanjeey Gupta Vijay Kumar Jain Amit Mital Sunita Gupta  | 173 |

| Clinicohistopathological correlation of leprosy Amrish N. Pandya, Hemali J. Tailor  | 174 |
|---|-----|
| RESIDENT'S PAGE   |     |
| <b>Dermatographism</b> Dipti Bhute, Bhavana Doshi, Sushil Pande, Sunanda Mahajan, Vidya Kharkar   | 177 |
| <b>FOCUS</b>  |     |
| Mycophenolate mofetil Amar Surjushe, D. G. Saple  | 180 |
| <b>QUIZ</b>   |     |
| Multiple papules on the vulva G. Raghu Rama Rao, R. Radha Rani, A. Amareswar, P. V. Krishnam Raju, P. Raja Kumari, Y. Hari Kishan Kumar   | 185 |
| E-UDVL  |     |
| Net Study Oral isotretinoin is as effective as a combination of oral isotretinoin and topical anti-acne agents in nodulocystic acne Rajeev Dhir, Neetu P. Gehi, Reetu Agarwal, Yuvraj E. More | 187 |
| Net Case  |     |
| Cutaneous diphtheria masquerading as a sexually transmitted disease T. P. Vetrichevvel, Gajanan A. Pise, Kishan Kumar Agrawal, Devinder Mohan Thappa  | 187 |
| Net Letters   | •   |
| Patch test in Behcet's disease<br>Ülker Gül, Müzeyyen Gönül, Seray Külcü Çakmak, Arzu Kılıç   | 187 |
| Cerebriform elephantiasis of the vulva following tuberculous lymphadenitis Surajit Nayak, Basanti Acharjya, Basanti Devi, Satyadarshi Pattnaik, Manoj Kumar Patra                             | 188 |
| Net Quiz Vesicles on the tongue Saurabh Agarwal, Krishna Gopal, Binay Kumar   | 188 |

The copies of the journal to members of the association are sent by ordinary post. The editorial board, association or publisher will not be responsible for non-receipt of copies. If any of the members wish to receive the copies by registered post or courier, kindly contact the journal's / publisher's office. If a copy returns due to incomplete, incorrect or changed address of a member on two consecutive occasions, the names of such members will be deleted from the mailing list of the journal. Providing complete, correct and up-to-date address is the responsibility of the members. Copies are sent to subscribers and members directly from the publisher's address; it is illegal to acquire copies from any other source. If a copy is received for personal use as a member of the association/society, one cannot resale or give-away the copy for commercial or library use.

# Cosmetic dermatology versus cosmetology: A misnomer in need of urgent correction

Shyam B. Verma, Zoe D. Draelos<sup>1</sup>

Consultant Dermatologist, Amee Society, Diwalipura, Vadodara, Gujarat, India, 1High Point, North Carolina, USA

Address for correspondence: Dr. Shyam Verma, 18 Amee Society, Diwalipura, Vadodara - 390 015, India. E-mail: vermaderma@rediffmail.com

Key Words: Cosmetology, Cosmetologist, Cosmetic Dermatologist, Cosmetic Dermatology

Tradition is a double-edged sword. Sometimes, it is misleading. And the terminology discussed in this letter is a classic example of the ill effects of a tradition. For years we in India, for some strange reason, have used the word 'cosmetology' instead of 'cosmetic dermatology'! Like most traditions, this was never questioned and the word became widely used. Then came the day of awakening! After extensively searching literature and later during a discussion on the Internet with some members of Cosmetology Society of India (CSI), I questioned the appropriateness of the term 'cosmetology' in a dermatology setting. There was a consensus that we change the name of the society to 'Cosmetic Dermatology Society of India' with the abbreviation still remaining CSI. Hence, that procedure was initiated.

Today we see doctors' signboards and prescriptions screaming 'Dermatologist and Cosmetologist' or describing all their cosmetic procedures offered in their clinics as 'Cosmetology'. Some members of our community also talk in terms of offering courses or attending courses in 'cosmetology.' It is time to take a look at the definition of 'cosmetology' and a 'cosmetologist'. Before proceeding to discuss the definition of 'cosmetology,' it is interesting to know that the word 'cosmetology' does not exist in any of the standard dermatology textbooks read anywhere in India or outside! Logically therefore, there is no mention of 'cosmetologist' either. This being done let us now look at official definitions of these controversial terms.

'Cosmetology' is defined as 'the study of skin, hair and nails.

The services dedicated to this type of work consist of hair-shaping, manicures, pedicures, application of artificial nails, special occasion hairstyling, shampooing hair, cosmetic application, body hair removal, chemical hair relaxers or straighteners, permanent waves, coloring and highlighting of hair and hair extensions or wig treatments.<sup>[1-3]</sup> A person who is licensed in cosmetology is called a cosmetologist.

A cosmetologist is also referred to as a beautician, a beauty specialist or an aesthetician. These persons specialize in giving beauty treatments. A general cosmetologist is proficient in all forms of beauty care and can give hair treatments, facials, skin treatments and nail treatments. This is purposeful for both men and women. There is a relative lack of mandate on qualifying as a cosmetologist or a cosmetician in India and that explains the mushrooming of beauty parlors and salons in every urban and rural nook and corner of this country. Let us now examine the issue in the context of countries where the terms "cosmetology" and "cosmetologist" are widely and correctly used. Cosmetologists need to be licensed to practise their field in USA and Europe.<sup>[1]</sup> This licensing can be obtained by anyone over the age of 16 years and has finished high school! Some states in USA make licensing possible as early as after passing the eighth grade! Sanitation and ethical practices are emphasized upon and eventually the individual becomes a qualified cosmetologist. The USA calls these people also as 'personal appearance workers'.

It is unfortunate to note that dermatologists who are qualified physicians with a specialized qualification in dermatology

**How to cite this article:** Verma SB, Draelos ZD. Cosmetic dermatology versus cosmetology: A misnomer in need of urgent correction. Indian J Dermatol Venereol Leprol 2008;74:92-3.

Received: December 2007. Accepted: February, 2008. Source of Support: Nil. Conflict of Interest: Nil.

are unwittingly degrading their status by calling themselves 'cosmetologists'. We take this opportunity to remind the community that cosmetology is a nonmedical qualification. A cosmetologist is akin to a beautician. A cosmetologist runs a commercial establishment where only beauty treatments are given by persons who have been qualified in giving beauty treatment for skin, hair and nails. We recommend that dermatologists who use the word 'cosmetology' visit the official website of the 'National Cosmetology Association', the world's largest association of salon professionals, to be reminded that it is a far cry from dermatology which has evolved as a very respectable and scientific field of medicine. It is against this background that CSI in India has changed its name to the internationally acceptable and recommended 'Cosmetic Dermatology Society of India', but still called as CSI. It is India's largest formal association of cosmetic dermatologists with over a thousand members. It is our effort to revert the current tendency to flippantly describe our cosmetic dermatological activities to 'cosmetology' or call ourselves 'cosmetologists'. Little do we realize that by doing so, we are unwittingly damaging our own reputation.

As dermatologists, we must use terms to capture the value and extent of our education and expertise. We are physicians first that care for the external aspects of the living body. We treat disease and must consider the health of the patient when we prescribe treatments. We are not cosmetologists who care for the cosmetic appearance of the nonliving body parts such as the hair and nails. This important distinction must be consistent worldwide for dermatology to remain a highly respected field.

We did a worldwide study of over 25 well-known cosmetic dermatologists of repute and respectable standing in the field of cosmetic dermatology who uniformly agreed that the terms 'cosmetology' and 'cosmetologist' used by a dermatologist to describe himself/herself is almost pejorative, self-degrading and erroneous. It should be discarded and the correct term 'cosmetic dermatologist' should be employed.

#### REFERENCES

- Bureau of Labor Statistics, U.S. Department of Labor, Occupational Outlook Handbook, 2008-09 Edition, Barbers, Cosmetologists, and Other Personal Appearance Workers. Available from: http://www.bls.gov/oco/ocos169.htm. [Last accessed on 2008 Jan 15].
- Cosmetology. [Last updated on 2008 Feb 13]. Available from: http://en.wikipedia.org/wiki/Cosmetology. [Last accessed on 2008 Feb 14].
- Cosmetology. Available from: http://www.yourdictionary.com/ cosmetology. [Last accessed on 2008 Feb 14].