

Innovative techniques of splinting blister roof using micropore tape before harvesting

Problem

A suction blister is a fluid-filled hemispherical structure. The blister roof has twice the surface area of its base (the area of a hemisphere is $2\pi r^2$, and the area of its base is πr^2 , where r is the radius of the blister). Because of fibrinous nature of the dermal surface of graft, the blister graft attempts to incurl and wrinkle like a deflated balloon, making it difficult to uncurl the graft after harvesting. On convex surfaces such as gloved fingers, syringe barrels and ballooned gloves, the graft is easily uncurled. 1-3

As the epidermis is thin, frail and translucent, it is difficult to notice the blister surface if accidentally modified or overturned. Furthermore, if the graft is cut with scissors, it is lost on the periphery.

Solution

We employed ethylene dioxide or ultraviolet light sterilised micropore adhesive tape to address the aforementioned issues. Firstly, we patched each half of the blister with two tiny micropore adhesive tapes and then the tape was pressed with a suction syringe barrel rim at the border/margin of the blister [Figures 1a and b]. Following that, we pricked the blister or nicked at its margin with a tiny piece of the blade and gently detached the epidermis from the blister margin with blunt or

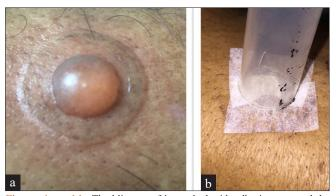

Figures 1a and b: The blister roof is patched with adhesive tape and the margin is pressed with a syringe barrel

flat forceps without graft loss in the margin [Figures 2a-d]. After harvesting, the graft remained in a dome-shaped, uncurled and immediately recognisable surface. Splinting the graft with tape allows it to be identified and sliced into any shape or size and easily transported to the recipient location [Figures 3a and b]. Patching or splinting the blister before harvesting the graft thereby addresses numerous surgical issues associated with blister grafting. In addition to this technique, a few customised hemispherical/circular adhesive tapes can be used for splinting the blister roof before its

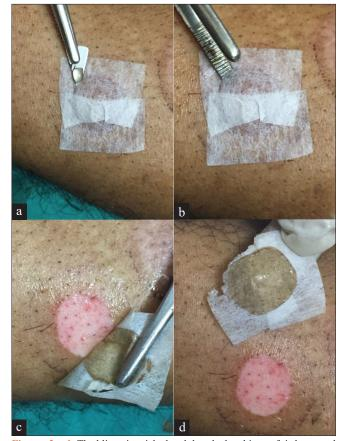

Figures 2a-d: The blister is pricked and detached and its graft is harvested using blunt forceps

How to cite this article: Mukhtar M. Innovative techniques of splinting blister roof using micropore tape before harvesting. Indian J Dermatol Venereol Leprol 2023;89:638–9.

Received: August, 2022 Accepted: October, 2022 EPub Ahead of Print: January, 2023 Published: June, 2023

DOI: 10.25259/IJDVL_696_2022 PMID: 36688877

This is an open-access article distributed under the terms of the Creative Commons Attribution-Non Commercial-Share Alike 4.0 License, which allows others to remix, transform, and build upon the work non-commercially, as long as the author is credited and the new creations are licensed under the identical terms.

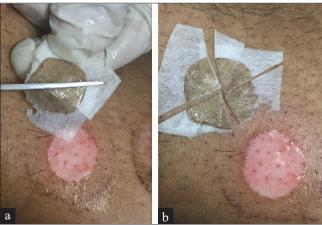

Figures 3a and b: The epidermal graft is resized/cut into four pieces

harvestation and transportation. The micropore tape is employed as a template rather than being removed from the graft, and the excess tape is cut off before grafting.

Declaration of patient consent

The authors certify that they have obtained all appropriate patient consent.

Financial support and sponsorship Nil.

Conflict of interest

There are no conflicts of interest.

Muhammed Mukhtar

Department of Dermatology, Mukhtar Skin Centre, Katihar, Bihar, India.

Corresponding author:

Dr. Muhammed Mukhtar,

Department of Dermatology, Mukhtar Skin Centre, Katihar-854105, Bihar, India.

drmmukhtar20@gmail.com

References

- Singh BSTP, Agrawal I, Kar BR. Use of disposable syringe for transfer of graft in suction blister grafting. J Am Acad Dermatol 2022;86:e43-44.
- Gupta S, Jangra RS, Khatri M, Gupta S. Ballooned glove for smooth epidermal graft transfer in vitiligo. J Am Acad Dermatol 2022;S0190-9622(22)00439-X
- Laxmisha C, Thappa DM. Surgical pearl: Gloved finger as a transport platform for epidermal graft of suction blister. J Am Acad Dermatol 2007;57:S118-19.