Images in Clinical Practice

Dermoscopy of cutaneous larva migrans

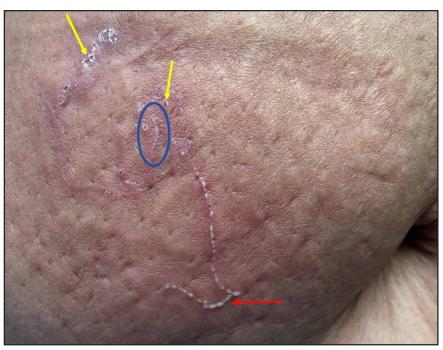

Figure 1: Well-defined elevated erythematous serpentine to bizarre tract of 2–3 mm width and 12 cm in length on an erythematous background with crusted erosions and scaling proximally (yellow arrows) and multiple pustules arranged in a linear fashion on distal end (red arrow) located on the right side of abdomen. Marked blue oval area shows larval body

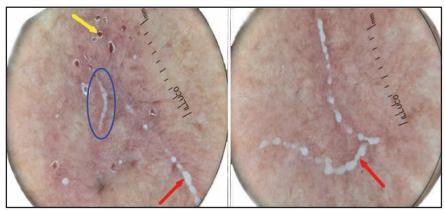

Figure 2: (a) Well-defined segmented yellowish-white linear structure which may correspond to larval body (blue oval) with a pinkish erythematous background and brown dots with peripheral white scales (yellow arrow) that correspond to empty larval tract (Illuco IDS 1100, ×10 polarised). (b) Multiple segmented yellowish linear areas which correspond to pustules along the larval tract (red arrow) (Illuco IDS 1100, ×10 polarised)

A 45-year-old Indian woman presented with intensely itchy linear red rash on the abdomen of five days duration. Dermatological examination revealed a well-defined elevated erythematous serpentine to bizarre tract of 2-3 mm width and 12 cm in length

How to cite this article: Sandhu S, Bhatnagar A, Suhag D. Dermoscopy of cutaneous larva migrans. Indian J Dermatol Venereol Leprol 2023;89:763-4

Received: March, 2021 Accepted: December, 2021 EPub Ahead of Print: April, 2022 Published: August, 2023

DOI: 10.25259/IJDVL_316_2021 PMID: 35593294

This is an open-access article distributed under the terms of the Creative Commons Attribution-Non Commercial-Share Alike 4.0 License, which allows others to remix, transform, and build upon the work non-commercially, as long as the author is credited and the new creations are licensed under the identical terms.

on an erythematous background. There were crusted erosions and scaling proximally and multiple pustules in a linear fashion on the distal end located on the right lumbar region [Figure 1]. Dermoscopy (Illuco IDS 1100, ×10 polarised) of centre of the lesion showed well-defined segmented yellowish-white linear structure which may correspond to larval body with a pinkish erythematous background and brown dots with peripheral white scales that correspond to empty larval tract [Figure 2a]. Dermoscopy of distal half of the lesion showed multiple segmented yellowish linear areas which correspond to pustules along the larval tract probably due to intense inflammatory reaction to the larva [Figure 2b]. This might be a peculiar finding which has not been described previously in the literature. Although the diagnosis of cutaneous larva migrans is clinical in most of the cases, dermoscopy can prove to be a useful adjunct in confirming the active or residual stage of the infestation.

Financial support and sponsorship Nil.

Conflicts of interest

There are no conflicts of interest.

Sunmeet Sandhu, Anuj Bhatnagar, Devinder Suhag

Department of Dermatology, Command Hospital Air Force Bangalore, Bengaluru, Karnataka, India

Corresponding author: Dr. Sunmeet Sandhu, Department of Dermatology, Command Hospital Air Force Bangalore, Bengaluru, Karnataka, India. sunmeet.sandhu@gmail.com