Quiz

Multiple hypopigmented macules on the face

A 48-year-old man presented with a 10-year history of asymptomatic, hypopigmented lesions on the face which were initially small and gradually increased in number and size. Physical examination revealed approximately twenty, similarly sized, round to angulated, hypopigmented macules on the beard area and neck [Figure 1a and b]. The clinical differential diagnoses included pityriasis versicolor, pityriasis alba, idiopathic guttate hypomelanosis, progressive macular hypomelanosis and epidermodysplasia verruciformis. Skin biopsy from one of the lesions revealed dilated follicular infundibula connected to each other and the overlying epidermis by a broad plate-like proliferation of cells that resembled isthmic epithelium with pale pink cytoplasm [Figures 2 and 3].

Figure 2: Dilated follicular infundibula connected to each other (H and E, $\times 10$)

WHAT IS YOUR DIAGNOSIS?

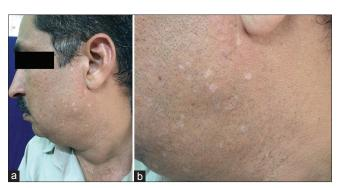

Figure 1: (a) Multiple, discrete, round to angulated, hypopigmented macules in the beard area. (b) Close up view of hypopigmented macules

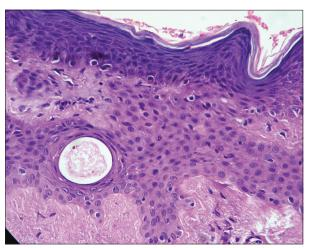

Figure 3: Broad plate-like proliferation of cells that resemble isthmic epithelium with pale pink cytoplasm (H and E, \times 40)

Access this article online	
Quick Response Code:	Website:
	www.ijdvl.com
	DOI: 10.4103/0378-6323.184201

This is an open access article distributed under the terms of the Creative Commons Attribution-NonCommercial-ShareAlike 3.0 License, which allows others to remix, tweak, and build upon the work non-commercially, as long as the author is credited and the new creations are licensed under the identical terms.

For reprints contact: reprints@medknow.com

How to cite this article: Mittal A, Agrawal C, Balai M, Joshi R. Multiple hypopigmented macules on the face. Indian J Dermatol Venereol Leprol 2016;82:585-6.

Received: August, 2015. Accepted: December, 2015.

ANSWER

Follicular infundibular tumor.

DISCUSSION

Tumor of the follicular infundibulum, described by Mehregan and Butler, represents an uncommon benign adnexal tumor,.[1] It usually presents as a solitary lesion on the face, scalp, neck or upper trunk. Other variants are the eruptive variant and those associated with Cowden's disease and other tumors or hamartomas, such as nevus sebaceous.[2] Among its various presentations, only the eruptive tumors can be identified clinically. They consist of asymptomatic, hypopigmented and irregularly-shaped macules located on the face, neck and upper trunk. The lesions are usually symmetrically distributed and progressively increase in number over many years. Their number ranges from fewer than 20 to more than 100.[3] The hypopigmented macular lesions mimic vitiligo, pityriasis alba, pityriasis versicolor, post-inflammatory hypopigmentation, idiopathic guttate hypomelanosis and tuberculoid leprosy.[1,3]

The histopathological diagnostic criteria for tumor of the follicular infundibulum as listed by Ackerman are (1) a distinctive silhouette with a horizontal proliferation of keratinocytes, (2) characteristic neoplastic epithelial cells with small monomorphic nuclei and abundant pink cytoplasm and (3) thin columns and bulkier aggregations of cells, all of which are interconnected. The well-developed lesions may show peripheral palisading.[1,4] Two other distinctive features are glycogen in the cells which can be stained by periodic acid-Schiff (PAS) stain and a brush-like network of elastic fibers which are identified on van Gieson stain at the border of the tumor.[4] This can distinguish it from basal cell carcinoma and seborrheic keratosis which lack this feature.[1] Further, immunostaining with Ber-EP4 (positive in basal cell carcinoma) can be used for differentiating difficult cases.[1]

Several treatments have been suggested such as topical keratolytics, topical steroids, long-term etretinate, cryotherapy, curettage and excision; however, none gives satisfactory result.^[3]

It is difficult to clinically diagnose tumor of the follicular infundibulum and a skin biopsy is essential for the diagnosis. Although these are benign proliferations, Schnitzler *et al.*, in their study of 100 patients with tumor of the follicular infundibulum, found transformation of two of these tumors to basal cell carcinoma; therefore, a regular monitoring of these patches is advisable. [5]

Declaration of patient consent

The authors certify that they have obtained all appropriate patient consent forms. In the form the patient(s) has/have given his/her/their consent for his/her/their images and other clinical information to be reported in the journal. The patients understand that their names and initials will not be published and due efforts will be made to conceal their identity, but anonymity cannot be guaranteed.

Financial support and sponsorship

Nil.

Conflicts of interest

There are no conflicts of interest.

Asit Mittal, Chesta Agrawal, Manisha Balai, Rajiv Joshi¹

Department of Dermatology, Venereology and Leprology, RNT Medical College, Udaipur, Rajasthan, ¹Department of Dermatology P.D. Hinduja Hospital and Medical Research Centre, Mumbai, Maharashtra, India

Address for correspondence: Dr. Asit Mittal, Department of Dermatology, Venereology and Leprology, RNT Medical College, Udaipur - 313 001, Rajasthan, India. E-mail: asitmittal62@gmail.com

REFERENCES

- Alomari A, Subtil A, Owen CE, McNiff JM. Solitary and multiple tumors of follicular infundibulum: A review of 168 cases with emphasis on staining patterns and clinical variants. J Cutan Pathol 2013;40:532-7.
- Cribier B, Grosshans E. Tumor of the follicular infundibulum: A clinicopathologic study. J Am Acad Dermatol 1995;33:979-84.
- Kolivras A, Moulonguet I, Ruben BS, Sass U, Cappelletti L, André J. Eruptive tumors of the follicular infundibulum presenting as hypopigmented macules on the buttocks of two black African males. J Cutan Pathol 2012;39:444-8.
- Kubba A, Batrani M, Taneja A, Jain V. Tumor of follicular infundibulum: An unsuspected cause of macular hypopigmentation. Indian J Dermatol Venereol Leprol 2014;80:141-4.
- Schnitzler L, Civatte J, Robin F, Demay C. Multiple tumors of the follicular infundibulum with basocellular degeneration. Apropos of a case. Ann Dermatol Venereol 1987;114:551-6.