# Mucocutaneous leishmaniasis with marked facial disfigurement

Sir,

A 52-year-old Syrian presented to the dermatology department at Hatay Mustafa Kemal University with complaints of facial lesions and purulent rhinitis for 3 months. He also had vitiligo for 20 years. The patient had no history of smoking, alcohol consumption or systemic disease. Dermatologic examination revealed crusted and infiltrated granulomatous plaques on the anterior upper surface and side of the nose, cheeks and lower and upper lips with purulent discharge [Figure 1]. The lesions had affected the anterior nasal septum and columella. Nasal examination showed mucopus in the nasal cavity, loss of tissue on the columella and cartilage necrosis on the anterior nasal septum and consequently, loss of tip support. In addition, depigmented macules of vitiligo were noted on the face and extremities. General physical examination was normal. Laboratory tests revealed that the white blood cell count was 20.86  $\times$  10<sup>3</sup>/µL (4–10  $\times$  10<sup>3</sup>/µL), sedimentation rate was 100 mm/h (0-12 mm/h) and C-reactive protein levels were 86.6 mg/dl (0-5 mg/dl). Other laboratory tests were within normal limits. HIV and hepatitis C tests were negative. Culture from the purulent discharge grew Pseudomonas aeruginosa. The patient was treated with levofloxacin, 750 mg by intravenous infusion for 10 days. Following treatment, suppuration decreased and granulomatous lesions became more visible. Histopathologic examination revealed acanthosis with pustule formation on the surface of follicular epithelium and a dense, diffuse inflammatory infiltrate of lymphocytes, many plasma

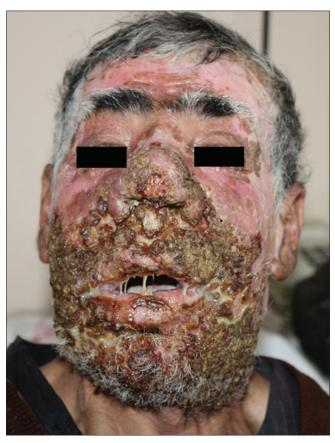

Figure 1: Massively crusted, granulomatous plaques on the central and lower face

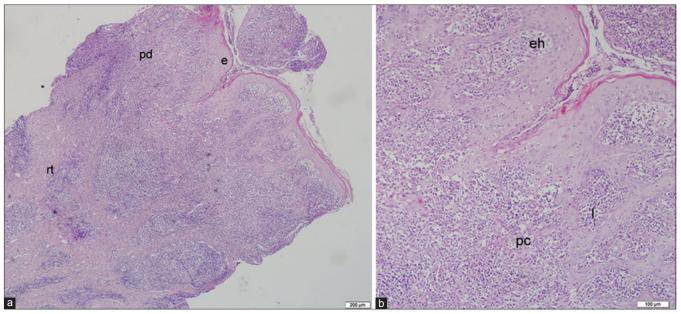

Figure 2: (a and b) Acanthosis of the epidermis (e), pustule formation on the surface of the follicle, lymphocytes (I), plasma cells (pc) mixed with epithelioid histiocytes (eh) in the papillary (pd) and reticular dermis (rt) (H and E, ×40, ×100)

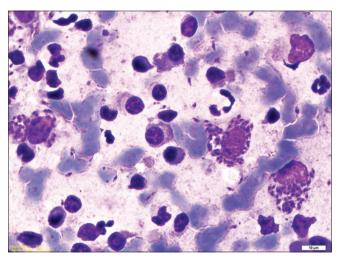

Figure 3: *Leishmania* amastigotes in the tissue smear (Giemsa stain, × 100)

cells and epithelioid cells in the papillary and reticular dermis [Figure 2a and b]. These findings were suggestive of mucocutaneous leishmaniasis but no parasite was seen. *Leishmania* amastigotes were found in the tissue smear prepared from the edge of the lesion [Figure 3]. On the basis of history, clinical and histopathological findings and skin smear results, mucocutaneous leishmaniasis was diagnosed. The patient was treated with systemic meglumine antimoniate, 20 mg/kg/day intramuscularly, in 2 divided doses for 30 days. The lesions improved dramatically 1 month after the treatment [Figure 4].

Mucocutaneous leishmaniasis is a serious and potentially life-threatening form of the disease. It is often perceived as a New World disease almost only found

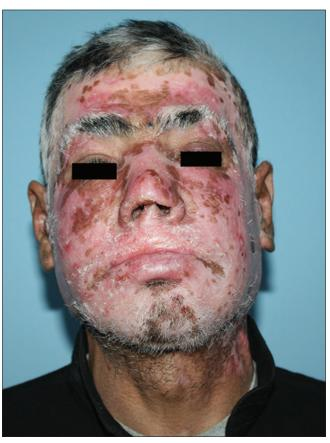

Figure 4: Significant improvement 1 month after the treatment

in South America but rarely seen in the Old World. Mucosal manifestations can be seen in about 5–20% of cutaneous leishmaniasis. The lag period between developing cutaneous lesions and the later onset of mucosal involvement ranges from months to years. The nasal mucosa is the most commonly affected area and involvement of other mucosal sites is rare.<sup>[1]</sup> In patients with nasal mucosal involvement, the disease can begin with non-specific symptoms such as persistent nasal stuffiness, discharge, discomfort or epistaxis.<sup>[2]</sup> Our patient also presented with purulent nasal discharge.

Secondary infection is reported in 54.2% of cases and is usually caused by *Staphylococcus aureus*.<sup>[3]</sup> In our case, *Pseudomonas aeruginosa* was the cause and the patient responded well to treatment with levofloxacin.

Atypical aspects such as extensive and destructive lesions, have often been found in cases of leishmaniasis associated with HIV infection.<sup>[4]</sup> In our case, although HIV tests were negative, a massive and disfiguring central face involvement occurred in a short time.

The clinching evidence for a diagnosis of mucocutaneous leishmaniasis is the demonstration of *Leishmania* parasites. On biopsy, amastigotes can be seen in only 25% of the skin lesions.<sup>[5]</sup> In our case, the histopathological findings were suggestive of mucocutaneous leishmaniasis but amastigotes could not be identified. However, amastigotes were detected by direct microscopic examination.

In mucocutaneous leishmaniasis, long-term systemic treatment with pentavalent antimonials or amphotericin B is required.<sup>[5]</sup> In view of the extent and severity of the disease, our patient was treated with intramuscular meglumine antimoniate, 20 mg/kg/day for 30 days. Because of the fairly early diagnosis, appropriate treatment and the absence of any underlying primary immunodeficiency, our patient had a good prognosis. In addition, the response to treatment was dramatic.

Early diagnosis and appropriate treatment of mucocutaneous leishmaniasis is essential as there is a risk of extension of the disease and destruction of facial structures such as the nose, palate and buccal mucosa with potentially fatal pharyngeal and laryngeal involvement.

### **Declaration of patient consent**

The authors certify that they have obtained all appropriate patient consent forms. In the form the patient(s) has given his consent for his images and other clinical information to be reported in the journal. The patients understand that their names and initials will not be published and due efforts will be made to conceal their identity, but anonymity cannot be guaranteed. Financial support and sponsorship Nil.

#### **Conflicts of interest**

There are no conflicts of interest.

## Ozlem Ekiz, Şerif Şamil Kahraman<sup>1</sup>, Bilge Bülbül Şen, Gamze Serarslan, Emine Nur Rifaioğlu, Gülnaz Culha<sup>2</sup>,Tümay Özgür<sup>3</sup>

Department of Dermatology, Tayfur Ata Sokmen Medical School, Mustafa Kemal University, <sup>1</sup>Department of Otolaryngology, Medical Faculty of Mustafa Kemal University, Departments of <sup>2</sup>Parasitology and <sup>3</sup>Pathology, School of Medicine, Mustafa Kemal University, Antakya, Hatay, Turkey

Address for correspondence: Dr. Ozlem Ekiz, Department of Dermatology, Tayfur Ata Sokmen Medical School, Mustafa Kemal University, Antakya, Hatay 31000, Turkey. E-mail: drozlemekiz@yahoo.com.tr

#### REFERENCES

- 1. Osorio LE, Castillo CM, Ochoa MT. Mucosal leishmaniasis due to *Leishmania* (Viannia) panamensis in Colombia: Clinical characteristics. Am J Trop Med Hyg 1998;59:49-52.
- Weller PF, Durand ML, Pilch BZ. Case records of the Massachusetts General Hospital. Weekly clinicopathological exercises. Case 4-2005. A 35-year-old man with nasal congestion, swelling, and pain. N Engl J Med 2005;352:609-15.
- Vera LA, Macedo JL, Ciuffo IA, Santos CG, Santos JB. Antimicrobial susceptibility of aerobic bacteria isolated from leishmaniotic ulcers in Corte de Pedra, BA. Rev Soc Bras Med Trop 2006;39:47-50.
- 4. da Ŝilva GA, Sugui D, Nunes RF, de Azevedo K, de Azevedo M, Marques A, *et al.* Mucocutaneous leishmaniasis/HIV coinfection presented as a diffuse desquamative rash. Case Rep Infect Dis 2014;2014:293761.
- Costa JM, Saldanha AC, Nasciento D, Sampaio G, Carneiro F, Lisboa E, *et al.* Clinical modalities, diagnosis and therapeutic approach of the tegumentary leishmaniasis in Brazil. Bras Gaz Med Bahia 2009;79 Suppl 3:70-83.

This is an open access article distributed under the terms of the Creative Commons Attribution-NonCommercial-ShareAlike 3.0 License, which allows others to remix, tweak, and build upon the work non-commercially, as long as the author is credited and the new creations are licensed under the identical terms.

Access this article online	
Quick Response Code:	Website:
	www.ijdvl.com
	DOI: 10.4103/0378-6323.190848

**How to cite this article:** Ekiz O, Kahraman ŞŞ, Şen BB, Serarslan G, Rifaioğlu EN, Culha G, *et al.* Mucocutaneous leishmaniasis with marked facial disfigurement. Indian J Dermatol Venereol Leprol 2017;83:91-3.

Received: July, 2015. Accepted: September, 2015.