Multiple minute digitate hyperkeratosis, familial type: A rare entity

Sir.

A 35-year-old woman presented to the Dermatology Department of Bhaskar Medical College, Telangana, India, with cutaneous lesions resembling minute finger-like projections on the trunk and limbs since 25 years. These lesions were insidious in onset and progressed to involve different parts of the body. Similar lesions were noticed near the medial canthi of both eyes since 2 years. The patient had no history of any nutritional deficiency, inflammatory skin disease, or malignancy. There was no history of exposure to radiation, topical application or ingestion of any drug, and no immunosuppression. Her medical history was unremarkable. She had no other complaints. There was a positive family history of similar lesions in her 10 year old daughter over the trunk and limbs.

The patient's cutaneous examination revealed multiple, asymptomatic, symmetrically distributed, skin-colored to slightly yellowish, keratotic, finger-like projections of approximately 1–5 mm in length and 1–2 mm in width. The lesions were located on the extensor aspects of both upper arms, forearms, elbows [Figure 1], gluteal region [Figure 2], lateral thighs, knees, posterior axillary folds, lateral trunk, and also involved the posterior scalp hairline. Crops of such lesions were seen near the medial canthi of both eyes [Figure 3]. The palms and soles were not involved. There was no clinical evidence suggestive of nutritional deficiency. On examination, her daughter had similar non-follicular, spiky lesions over both elbows [Figure 4].

Histological examination of the lesional skin showed non-follicular, dome-shaped or oblique columns of

orthokeratotic hyperkeratosis with a compact stratum corneum and acanthosis. The stratum granulosum appeared diminished in thickness. The epidermis between the columns was unremarkable. The upper dermis showed a mild lymphocytic infiltrate around the vessels. The deeper dermis was normal [Figure 5]. Other investigations included complete blood count, complete urine examination, serum vitamin A levels, liver function tests, renal function tests, serum electrolytes, chest X-ray, and abdominal sonography, which were all within normal limits.

The diagnosis of multiple minute digitate hyperkeratosis of familial type was made, based on asymptomatic generalized, non-follicular distribution of keratotic papules with spiky projections, positive family history of similar lesions, corroboratory histopathology, absence of both nutritional deficiency and evidence of malignancy.

The patient was treated with topical salicylic acid, urea, propylene glycol, and emollients twice daily and oral isotretinoin 0.25 mg/kg body weight at night. The child was treated with topical creams and oral vitamin A supplements. The lesions healed after a few months in both the mother and the child but reappeared after stopping treatment.

Multiple minute digitate hyperkeratosis is a term coined by Goldstein in 1967. It is an unusual disorder of keratinization of unknown etiology. This disorder is synonymous with digitate keratoses, disseminated spiked hyperkeratosis, minute aggregate keratoses, familial disseminated filiform hyperkeratosis, and spiny hyperkeratosis. The clinical

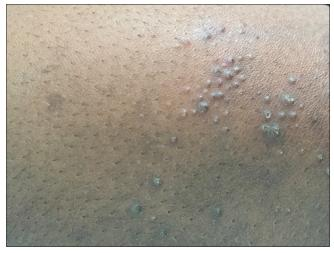

Figure 1: Spiky keratotic projections over the elbow of the mother



Figure 2: Spiky keratotic projections over the gluteal area of the mother

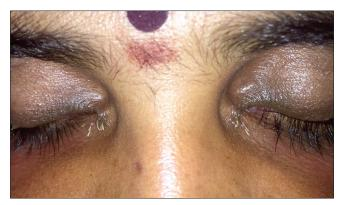

Figure 3: Spiky keratotic projections near the inner canthus of both eyes of the mother

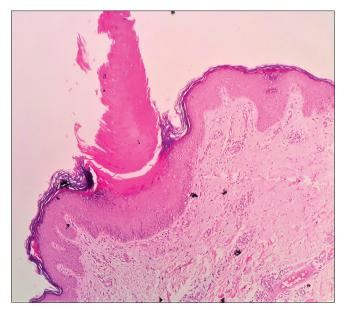

Figure 5: Epidermis shows two distinct oblique columns of orthokeratosis seen as a spike with absent granular layer below. Few scattered dyskeratotic keratinocytes (H and E, ×400)

hallmark of this disease is the presence of multiple asymptomatic skin-colored small spiky projections in a follicular or nonfollicular distribution, and flat-topped to dome shaped keratotic papules usually located on the trunk and limbs.³ In our case, multiple spiny digitate projections which were grouped and symmetrical were also seen near the inner canthus of both eyes. Its pathogenesis remains unknown.³ Proposed etiopathogenesis for the familial form, which is inherited as an autosomal dominant trait, includes drugs like etretinate, and exposure to radiation or arsenic. Microscopically, multiple minute digitate hyperkeratosis is characterized by digitiform orthohyperkeratosis with mild acanthosis and elongation of rete ridges, normal or slightly diminished stratum granulosum, and a mild lymphocytic infiltrate of the upper dermis.³

Multiple minute digitate hyperkeratosis is a new chronic disturbance of keratinization, clinically and histologically



Figure 4: Spiky keratotic projections over the elbow of the child

distinct from other disorders in the spectrum such as lichen spinulosus, phrynoderma, follicular lichen planus, and porokeratosis.^{3,4}

Lichen spinulosus mainly occurs in children and young adults, and presents as grouped follicular papules and plaques with pointed keratotic spines, symmetrically distributed on the trunk, buttocks, neck, knees, and elbows sparing face, hands, and feet.

Phrynoderma is a cutaneous manifestation of vitamin A deficiency which is commonly seen in pre-adolescent children and manifests as follicular hyperkeratosis with central keratotic plug over the elbows, knees, buttocks, and extensors of limbs. This condition is sometimes associated with ocular signs such as night blindness and conjuctival xerosis.

Follicular lichen planus is associated with typical lichen planus lesions. Follicular lesions on the scalp are accompanied by scaling and are a cause of scarring alopecia. It shows a remarkable female preponderance.

Various classification systems have been proposed, of which the classification proposed by Ramselaar and Toonstra in 1999 rightly represents the whole clinic-pathological spectrum of multiple minute digitate hyperkeratosis.³

According to their guidelines, we can distinguish early and late-onset multiple minute digitate hyperkeratosis.

(1) The early-onset form manifests in the second to third decades of life, may be hereditary as an autosomal dominant inheritance or acquired, and is generalized in distribution predominantly nonfollicular and (2) the late-onset form is sporadic, occurs in middle age, presents as a follicular or nonfollicular pattern, and may act as the presenting sign of a malignant or nonmalignant concomitant disease.

Benoldi *et al.* classified the disease into three distinct types: familial, sporadic, and postinflammatory.⁵

Our patient is an example of the early-onset, familial form of digitate hyperkeratosis.

Declaration of patient consent

The authors certify that they have obtained all appropriate patient consent forms. In the form, the patient has given her consent for her images and other clinical information to be reported in the journal. The patient understand that name and initials will not be published and due efforts will be made to conceal identity, but anonymity cannot be guaranteed.

Acknowledgement

The authors thank Dr. P. Sridevi, MD, Consultant Dermatopathologist, Dermpath Institute and Research Centre, Hyderabad, India, and Dr. V. Vijay Sreedhar, Professor and HOD, Department of Pathology, Bhaskar Medical College, Yenkapally, Ranga Reddy Dt, Telangana State, India.

Financial support and sponsorship Nil.

Conflicts of interest

There are no conflicts of interest.

Siva Rami Reddy Karumuri, Santoshi Latha Surampally, V. Sindhuri Reddy, Naresh Babu Thambisetti

Department of Dermatology, Venereology and Leprosy, Bhaskar Medical College, Ranga Reddy, Hyderabad, Telangana, India

Correspondence: Dr. Siva Rami Reddy Karumuri, Department of DVL, Bhaskar Medical College, Yenkapally, Moinabad, Ranga Reddy, Hyderabad, Telangana, India.

E-mail: karumuri2003@hotmail.com

References

- Goldstein N, Multiple minute digitate hyperkeratosis. Arch Dermatol 1967;96:692-3.
- Shuttleworth D, Graham-Brown RA, Hutchinson PE. Minute aggregate keratosis – A report of three cases. Arch Dermatol 1985;10:566-71.
- Ramselaar C, Toonstra J. Multiple minute digitate hyperkeratosis: Report of two cases with an updated review and proposal for a new classification. Eur J Dermatol 1999;9:460-5.
- Mueller KK, Yeager JK. Clinical considerations in digitatedermatosis. Int J Dermatol 1997;36:767-8.
- Benoldi D, Zucchi A, Allegra F. Multiple minute digitate hyperkeratosis. Clin Exp Dermatol 1993;18:261-2.

This is an open access journal, and articles are distributed under the terms of the Creative Commons Attribution-NonCommercial-ShareAlike 4.0 License, which allows others to remix, tweak, and build upon the work non-commercially, as long as appropriate credit is given and the new creations are licensed under the identical terms.

Access this article online	
Quick Response Code:	Website: www.ijdvl.com
	DOI: 10.4103/ijdvl.IJDVL_400_18

How to cite this article: Karumuri SR, Surampally SL, Reddy VS, Thambisetti NB. Multiple minute digitate hyperkeratosis, familial type: A rare entity. Indian J Dermatol Venereol Leprol 2020;86:63-5.

Received: July, 2018. Accepted: August, 2019.

© 2019 Indian Journal of Dermatology, Venereology and Leprology | Published by Wolters Kluwer - Medknow