# Pathogenesis, clinical features and pathology of chronic arsenicosis

#### Sujit Ranjan Sengupta, Nilay Kanti Das<sup>1</sup>, Pijush Kanti Datta<sup>1</sup>

Departments of Dermatology, IPGMER and SSKM Hospital, Kolkata, <sup>1</sup>Medical College, Kolkata, India

Address for correspondence: Dr. Nilay Kanti Das, Devitala Road, Majerpara, Ishapore, 24 Pgs (N), West Bengal-743 144, India. E-mail: drdasnilay@gmail.com

#### ABSTRACT

Arsenicosis is a multisystem disorder, with virtually no system spared from its vicious claw; though its predominant manifestations are linked to cutaneous involvement. Cutaneous effects take the form of pigmentary changes, hyperkeratosis, and skin cancers (Bowen's disease, squamous cell carcinoma, and basal cell epithelioma). Peripheral vascular disease (blackfoot disease), hypertension, ischemic heart disease, noncirrhotic portal hypertension, hepatomegaly, peripheral neuropathy, respiratory and renal involvement, bad obstetrical outcome, hematological disturbances, and diabetes mellitus are among the other clinical features linked to arsenic toxicity. The effects are mediated principally by the trivalent form of arsenic (arsenite), which by its ability to bind with sulfhydryl groups present in various essential compounds leads to inactivation and derangement of body function. Though the toxicities are mostly linked to the trivalent state, arsenic is consumed mainly in its pentavalent form (arsenate), and reduction of arsenate to arsenite is mediated through glutathione. Body attempts to detoxify the agent via repeated oxidative methylation and reduction reaction, leading to the generation of methylated metabolites, which are excreted in the urine. Understandably the detoxification/bio-inactivation process is not a complete defense against the vicious metalloid, and it can cause chromosomal aberration, impairment of DNA repair process, alteration in the activity of tumor suppressor gene, etc., leading to genotoxicity and carcinogenicity. Arsenic causes apoptosis via free radical generation, and the cutaneous toxicity is linked to its effect on various cytokines (e.g., IL-8, TGF-β, TNF-α, GM-CSF), growth factors, and transcription factors. Increased expression of cytokeratins, keratin-16 (marker for hyperproliferation) and keratin-8 and -18 (marker for less differentiated epithelial cells), can be related to the histopathological findings of hyperkeratosis and dysplastic cells in the arsenicosis skin lesion.

Key Words: Arsenicosis, arsenic ingestion, arsenic contamination, chronic arsenic poisoning

Arsenic is known to mankind since the dawn of human civilization as an ideal homicidal poison and was used umpteen times with criminal intent.<sup>[1]</sup> The poison was molded into a medicine in the 1700s, when Thomas Fowler developed a solution of arsenic trioxide in potassium bicarbonate (1% w/v) for the treatment of asthma, chorea, eczema, pemphigus, and psoriasis.<sup>[2]</sup> It was also used empirically for the treatment of a variety of diseases, including leprosy, syphilis, and yaws.<sup>[3]</sup> The art of arsenic therapy suffered a blow when this metalloid was identified as the culprit for major public health problem after exposure via drinking water in the early 1900s in Argentina, Chile, Mexico, and Taiwan.<sup>[4]</sup> In India the problem of arsenicosis due to ground water contamination was first identified in

the state of West Bengal in 1984,<sup>[5,6]</sup> and a survey report in 2001 suggests that around 150 million people are at risk from arsenic-contaminated ground water in the combined areas of West Bengal and its neighboring country, Bangladesh.<sup>[7]</sup> Interestingly enough, the roller coaster of its effects and side effects is in operation even today. In spite of the pandemic of arsenic poisoning due to contaminated ground water, in a very recent development, arsenic trioxide (trisenox) has been used in the treatment of patients with acute promyelocytic leukemia<sup>[8]</sup> and has even obtained the FDA approval in September 2000<sup>[2]</sup> for use in the condition. The present article will highlight the problem of chronic arsenicosis with reference to its pathogenesis and clinicopathological features.

How to cite this article: Sengupta SR, Das NK, Datta PK. Pathogenesis, clinical features and pathology of chronic arsenicosis. Indian J Dermatol Venereol Leprol 2008;74:559-70.

Received: May, 2008. Accepted: September, 2008. Source of Support: Nil. Conflict of Interest: None Declared.

## PATHOGENESIS OF ARSENIC TOXICITY

Arsenic is consumed mainly in 2 forms, arsenite (As<sup>+3</sup>) and arsenate  $(As^{+5})$ . The absorption takes place mainly through ingestion of water, food, beverage, medicine, and sometimes, swallowing of the inhaled particulate matter with arsenic that is cleared by mucociliary escalator. <sup>[9]</sup> Following absorption, arsenic undergoes metabolism through repeated reduction and oxidative methylation [Figure 1]. It is widely accepted that methylated metabolites of inorganic arsenic are less reactive and less genotoxic; metabolism is regarded as a bio-inactivation mechanism. Following metabolism, arsenic is rapidly cleared from blood, and only 0.1% of the arsenic remains in the plasma 24 hours after dosing. Urine is the most common route of elimination. As much as 45% to 75% of the dose is excreted in the urine within a few days to a week.<sup>[10]</sup> The trivalent state of arsenic, As<sup>3+</sup>, is widely distributed by virtue of its binding with sulfhydryl groups in keratin filament and has a tendency to accumulate in the skin, hair, nails, and mucosae of the oral cavity, esophagus, stomach, and the small intestine.<sup>[11]</sup> On the other hand, arsenate (As<sup>5+</sup>) is the predominant form deposited in the skeleton because of its ability to replace phosphate in the apatite crystal in bones; as a result of this it is retained there for a longer time.<sup>[11]</sup> The mechanism of toxicity depends on the arsenic species and their valence state.

## **TRIVALENT INORGANIC ARSENIC**

Mechanism of As<sup>+3</sup> toxicity is essentially due to its ability to bind with the sulfhydryl groups present in various essential compounds, e.g., glutathione (GSH), cysteine, etc.<sup>[12]</sup> The binding with function groups (e.g., thiol group) on any receptor or enzyme leads to their inactivation.<sup>[13]</sup> This is how As<sup>+3</sup> can inactivate pyruvate dehydrogenase<sup>[14]</sup> and prevent the binding of steroids to the glucocorticoid receptors.<sup>[15]</sup>

#### PENTAVALENT INORGANIC ARSENIC

 $As^{+5}$  mediates much of its toxicity after being converted to its trivalent state [Figure 1].  $As^{+5}$  is also liable to cause direct toxicity by a mechanism called 'arsenolysis,' in which it replaces phosphate during glycolysis, resulting in ineffective generation of adenosine triphosphate (ATP).<sup>[16]</sup>

# **ARSENIC AND TERATOGENICITY**

Inorganic arsenic has been found to have teratogenic effects in animal studies, the principal effect being neural

tube defects, namely, exencephaly (nonclosure) and encephalocele (partial closure).<sup>[17]</sup> Other less commonly observed teratogenicity includes failure of closure of anterior neuropore, and non-establishment of visceral yolksac.<sup>[18]</sup> *In vitro* studies have shown that arsenic inhibits the development of limb buds<sup>[19]</sup> and can also cause pharyngeal arch defect and anophthalmia.<sup>[20]</sup>

## **ARSENIC AND GENOTOXICITY**

Arsenic has been shown to induce sister chromatid exchanges, chromosomal aberrations, and also DNA-protein crosslinks in lymphocytes and in fibroblasts.<sup>[21]</sup> To explain this genotoxicity, several mechanisms have been put forward, one of which emphasizes the role of reactive oxygen species in inducing the chromatid exchange.<sup>[22]</sup> The other theory highlights the role of arsenic in impairing the DNA repair process. DNA excision repair of thymine dimer in human fibroblast is inhibited by inorganic arsenic.<sup>[23]</sup> As<sup>+3</sup> is found to inhibit DNA ligase<sup>[24]</sup> and tubulin polymerization.<sup>[25]</sup> It has also been shown that arsenic alters the activity of tumor suppressor gene p53 by DNA methylation.<sup>[26]</sup>

#### **ARSENIC AND CARCINOGENICITY**

The genotoxicity induced by arsenic, as detailed above, is virtually responsible for its carcinogenicity. Hypermethylation of DNA, particularly the promoter region, results in inactivation of the tumor suppressor genes involved in DNA repair, leading to uncontrolled cell proliferation.<sup>[27]</sup> It has been suggested that the gene product or component within the ubiquitin system is targeted by arsenic, which results in alteration leading to genotoxicity and carcinogenicity.<sup>[28]</sup>

# **ARSENIC AND APOPTOSIS**

Apoptosis, or programmed cell death, is a genetically determined suicidal mechanism, in which the cell participates in its own demise via a cascade of molecular interaction. Arsenic is one of the inducible toxic stimuli that trigger apoptosis via free radical generation. The cascade involves generation of reactive oxygen species, production of hydroxyl radicals, protein synthesis, and activation of protein kinase.<sup>[29]</sup> Here comes into play the role of antioxidants in the prevention and/or treatment of arsenic toxicity. Apart from this, it has been proposed that As<sup>+3</sup> induces apoptosis in leukemia cells by binding with tubulin and preventing their polymerization.<sup>[30]</sup> This is why the scope of arsenic in the treatment of leukemia is being explored.<sup>[8]</sup>

#### ARSENIC AND CUTANEOUS TOXICITY

The differentiation and proliferation of keratinocytes are under the influence of various growth factors and transcription factors that are altered by arsenic. Arsenic has been shown to stimulate interleukin (IL)-8 gene expression, and thus the secretion of IL-8, a cytokine having autocrine effect, is increased.[31] Secretion of other growth factors, including granulocyte monocyte colony stimulating factor (GM-CSF), transforming growth factor (TGF)-β, tumor necrosis factor (TNF)- $\alpha$ ,<sup>[32]</sup> and IL-1,<sup>[33]</sup> is also increased under the influence of arsenic. Regarding the transcription factors, both AP1 and AP2 are reduced, probably through the inhibition of tyrosine phosphate.<sup>[34]</sup> Reduced AP1 and AP2 in turn suppress the involucrin gene transcription factor, leading to reduced expression of the keratinocyte differentiation marker, involucrin.<sup>[34]</sup> Other keratinocyte markers suppressed by arsenic include loricrin, filaggrin, sprl, and keratin-10.<sup>[35]</sup> Among the cytokeratins, expression of keratin-16 (expressing a state of hyperproliferation) and keratin-8 and -18 (expressed in less differentiated epithelial cells) is found to be enhanced after arsenic exposure.<sup>[36]</sup> In the organotypic culture, it has also been documented that cells show a dedifferentiated epidermal phenotype after chronic exposure to arsenic.[36]

# **CLINICAL FEATURES IN ARSENIC TOXICITY**

Arsenicosis is a chronic multisystem disorder arising out of high level of arsenic in the body and has been defined by the

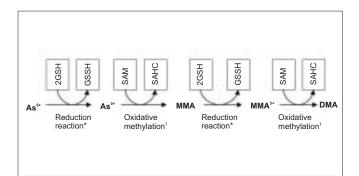

Figure 1: Metabolic transformation of arsenic in mammalian tissue (occurring mainly in liver cytosol system) \*Glutathione (GSH) acts as donor of reducing equivalent and transforms to GSSH, <sup>†</sup>Oxidative methylation involves methyl transferases (e.g., arsenite methyl transferase) with S-adenosyl methionine acting as donor of methyl (CH3-) group. As<sup>3+</sup>: arsenite; As<sup>5+</sup>: arsenate; MMA: monomethyl arsonic acid [CH<sub>3</sub>As<sup>5+</sup>]; MMA<sup>3+</sup>: monomethyl arsonous acid [CH<sub>3</sub>As<sup>3+</sup>]; DMA: dimethyl arsinic acid [(CH<sub>3</sub>)<sub>2</sub>As<sup>3+</sup>]; GSH: glutathione; GSSH: glutathione after supplying reducing equivalent; SAM: S-adenosyl methionine; SAHC: S-adenosyl homo-cysteine

WHO working group as a "chronic health condition arising from prolonged ingestion (not less than 6 months) of arsenic above a safe dose, usually manifested by characteristic skin lesions, with or without involvement of internal organs."<sup>[37]</sup> The safe dose is quantified by the "maximum permissible limit" of arsenic in consumed water, which differs in different countries.<sup>[38]</sup> The WHO guideline value for arsenic in drinking water was provisionally reduced in 1993 from 0.05 mg/L to 0.01 mg/L.<sup>[39]</sup> Though many national authorities are seeking to reduce their limits in line with the WHO guideline value, many countries and indeed all affected developing countries still operate at present using the 0.05 mg/L standard, in part because of lack of adequate testing facilities for lower concentrations.<sup>[39]</sup>

# **CUTANEOUS EFFECTS**

Skin lesions are found to be the commonest and earliest manifestation in arsenicosis patients.<sup>[40,41]</sup> In one large-scale study, 3695 (20.6%) of 18,000 persons in Bangladesh and 8500 (9.8%) of 86,000 persons in West Bengal living in arsenic-affected districts were found to show dermatological features of arsenicosis.<sup>[42]</sup> Pigmentary changes (melanosis) and hyperkeratosis are the predominant cutaneous effects; though at times, Bowen's disease or skin cancers may arise too.

Melanosis is found to be the earliest and the commonest of all dermatological manifestations;<sup>[43,44]</sup> and in a study conducted in the arsenic-prevalent districts of Bangladesh, all the patients suffering from arsenicosis showed pigmentary changes.<sup>[44]</sup> Prolonged ingestion of arsenic results in pigmentation, most intense on the trunk, which can be diffuse hyperpigmentation/melanosis;<sup>[6,45,46]</sup> or localized (or patchy pigmentation), particularly affecting skin folds.<sup>[45,46]</sup> Fine freckles of spotted pigmentary changes are also seen, known as *'rain-drop pigmentation'* [Figure 2A].<sup>[45,46]</sup> Sometimes macular areas of depigmentation may appear on normal skin or hyperpigmented background producing the distinctive appearance of *'leucomelanosis'* [Figure 2B].<sup>[6,45,47]</sup> Blotchy pigmentation may also involve mucous membranes such as the undersurface of the tongue or buccal mucosa.<sup>[6,45-47]</sup>

Arsenical hyperkeratosis appears predominantly on the palms and soles, and it has been found that keratosis on the soles is the most sensitive marker for the detection of arsenicosis at an early stage.<sup>[48]</sup> Keratoses are graded as mild, moderate, or severe depending on the extent and severity.<sup>[45]</sup> In the early stages of keratosis (i.e., the *mild* variety), the involved skin has an indurated, gritlike

character with papules less than 2 mm in size that can be best appreciated by palpation. In the *moderate* variety, the lesions usually advance to form raised, punctate, wartlike keratoses >2-5 mm in size that are readily visible. When the keratosis becomes *severe*, it may form keratotic elevations more than 5 mm in size and sometimes become confluent and diffuse [Figure 3A] and sometimes result in cracks and fissures too.<sup>[43,49]</sup> Though palms and soles are primarily affected by hyperkeratosis, dorsa of the extremities [Figure 3B] and trunk may also be affected by it. It has also been observed that palmar keratosis occurs early before people develop arsenic-related cancers of bladder and lung; thus it can act as an early marker of carcinogenicity.<sup>[50]</sup>

Skin cancer in chronic arsenicosis is quite distinctive and can arise in the hyperkeratotic areas, as well as appear on non-keratotic areas of the trunk, extremities, or head.<sup>[51,52]</sup> Skin is thought to be perhaps the most sensitive site for arsenic-induced malignancies.<sup>[53]</sup> The lesions are frequently multiple and involve covered areas of the body; unlike nonarsenical skin cancer, which usually presents as a single lesion and which occurs frequently on the exposed parts of the body.<sup>[54,55]</sup> Arsenic exposure has been associated with 3 types of skin cancers, namely, Bowen's disease [Figure 4A], basal cell carcinoma [Figure 4B], and squamous cell carcinoma [Figure 4A].<sup>[56]</sup> It has been suggested that human papilloma virus (HPV) infection could constitute an additional risk factor for the development of non-melanoma skin cancer in humans chronically exposed to As.<sup>[57]</sup> There are also published reports of Merkel cell carcinoma,[58]

sometimes arising in association with Bowen's disease<sup>[59,60]</sup> in patients with chronic arsenicosis. It has been suggested that in individuals with documented arsenic-induced Bowen's disease, more aggressive screening for long-term complications, especially the development of subsequent visceral malignancies (viz., small cell carcinoma of lungs, etc.), should be done.<sup>[61]</sup> There is also a study which has demonstrated an increased risk of melanoma in persons with elevated toenail arsenic concentrations,<sup>[62]</sup> raising the issue relating to the role of arsenic in the development of melanoma.

## EXTRACUTANEOUS EFFECTS

Apart from cutaneous manifestations, arsenicosis causes myriads of other symptoms, including generalized weakness; anorexia and weight loss; anemia; and symptoms relating to the involvement of the lungs, gastrointestinal system, liver, spleen, genitourinary system, hemopoietic system, eyes, nervous system, and cardiovascular system [Figure 5].<sup>[63]</sup> The proposed mechanisms of pathogenesis for these extracutaneous manifestations are highlighted in [Table 1].<sup>[64-75]</sup>

#### Vascular effects

Arsenic has been identified as a major contributing risk factor for development of ischemic heart disease; as well as blackfoot disease, a unique peripheral vascular disease that was endemic to the southwestern coast of Taiwan.<sup>[76]</sup> Blackfoot disease, a unique peripheral arterial disease

Systemic involvements	Proposed mechanism of pathogenesis
Atherosclerosis	Monoclonal expansion of smooth muscle cell. <sup>[64]</sup>
	<ul> <li>Production of reactive oxygen species (H<sub>2</sub>O<sub>2</sub> and -OH radical) → endothelial cell proliferation<sup>[65]</sup> and apoptosis.<sup>[66]</sup></li> </ul>
	<ul> <li>Upregulation of inflammatory signal → release of TNFα from mononuclear cells or stimulates cycloxygenase II pathway.<sup>[67]</sup></li> </ul>
	<ul> <li>Enhances arterial thrombosis and platelets aggregation<sup>[68]</sup></li> </ul>
Hepato-toxicity (fibrosis)	<ul> <li>Predominant lesion of hepatic fibrosis appears to be induced by oxystress and elevation of cytokines (TNF-alpha and IL-6) associated with increasing level of collagen in the liver.<sup>[69]</sup></li> </ul>
	<ul> <li>Reduction/weakening of hepatic glutathione and enzymes of antioxidant defense system of liver → free radicle accumulation → peroxitative damage of lipid membrane.<sup>[70]</sup></li> </ul>
Respiratory system	Pathophysiology is not well understood but oxidative damage is thought to play a role.
	<ul> <li>Arsenic is potent respiratory toxicant and ingested arsenic can reach respiratory tract to damage lung tissue.<sup>[71]</sup></li> </ul>
Neurological	• Predominantly sensory with distal axonopathy due to axonal degeneration. <sup>[72]</sup>
Genitourinary	Renal tubular necrosis, nephritis and nephrosis <sup>[73]</sup>
Diabetes mellitus	<ul> <li>As<sup>3+</sup> suppress insulin stimulated glucose uptake by interfering the mobilization of glucose transporters in adipose cell.<sup>[74]</sup></li> </ul>
	<ul> <li>Interfering the transcription factor involved in insulin related gene expression.<sup>[75]</sup></li> </ul>

Table 1: Proposed mechanism of pathogenesis for extracutaneous involvement in arsenicosis

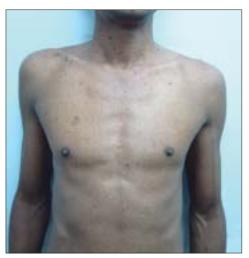

Figure 2A: Rain-drop pigmentation with areas of Bowenoid changes over the right shoulder and right side of chest

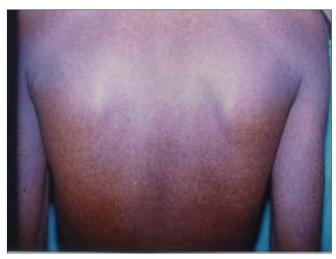

Figure 2B: Leucomelanosis

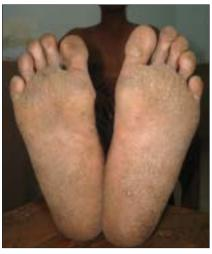

Figure 3A: Severe variety of arsenical hyperkeratosis

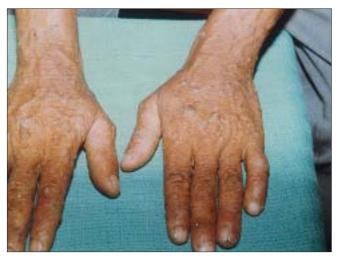

Figure 3B: Arsenical hyperkeratosis involving the dorsa of hands

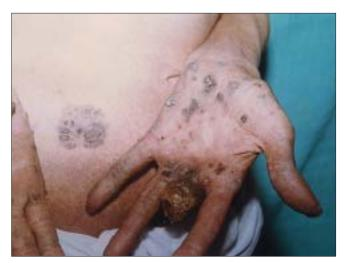

Figure 4A: Squamous cell carcinoma affecting the hands, with Bowen's disease on the abdomen

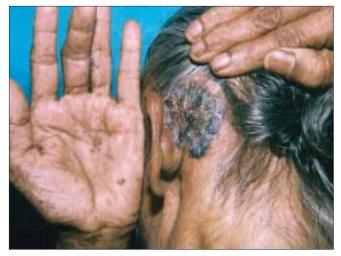

Figure 4B: Basal cell carcinoma behind the ear, with arsenical keratosis on the palms

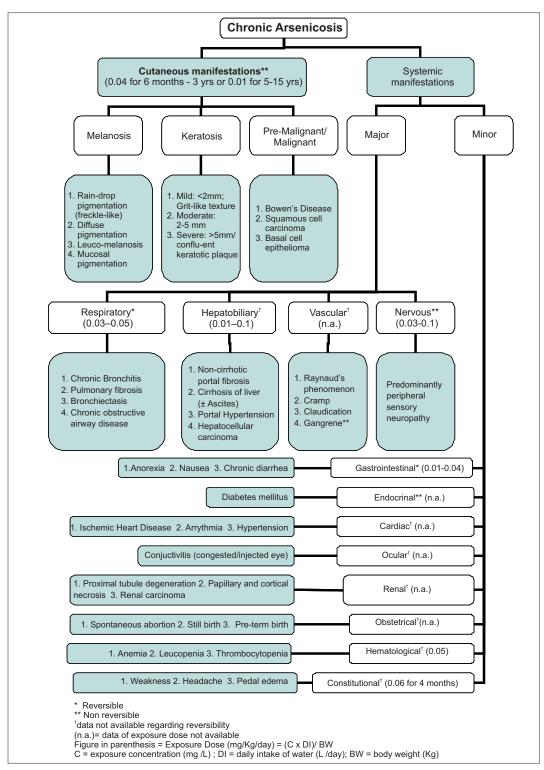

Figure 5: Clinical manifestations of chronic arsenicosis[63]

characterized by severe systemic arteriosclerosis resulting in dry gangrene and spontaneous amputations of affected extremities at end stages, is characteristically found in areas where residents imbibed artesian well water containing high amounts of arsenic for a long period.<sup>[54,76]</sup> Diagnostic criteria for blackfoot disease include objective signs of ischemia, viz., absence or diminution of arterial pulsation, pallor on elevation or rubor on dependency of ischemic extremities, and various degrees of ischemic changes in the skin; as well as subjective symptoms of ischemia, viz., intermittent claudication, pain at rest, and ischemic neuropathy.<sup>[54,77]</sup> In spite of the fact that not all persons living in arsenic-

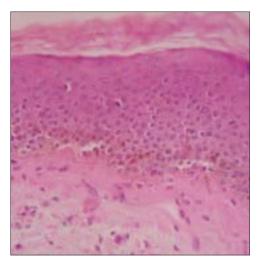

Figure 6A: Histopathology of arsenical keratoses showing hyperkeratosis, acanthosis, increased pigments in the basal layer with no cellular atypia, type A (H and E,  $\times$ 100)

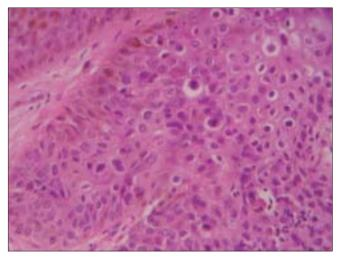

Figure 6B: Dysplastic keratinocytes (presence of anisocytosis and mitotic figures) with dyskeratosis, type B (H and E, ×400)

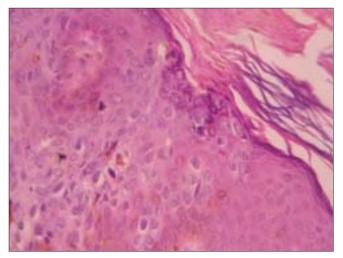

Figure 6C: Parakeratotic hyperkeratosis with focal hypergranulosis, increased basal layer pigmentation, and early dysplastic change, type B (H and E, ×400)

prevalent areas are affected with black, mummified dry gangrene,<sup>[78]</sup> subclinical arterial insufficiency and defects in cutaneous microcirculation can be demonstrated in seemingly normal subjects living in the endemic villages.<sup>[77]</sup> Extensive pathological study showed that 30% of blackfoot disease patients had histological lesions compatible with thromboangiitis obliterans, and 70% showed changes of arteriosclerosis obliterans.<sup>[79]</sup> Marked generalized atherosclerosis was observed in all autopsied cases of blackfoot disease.<sup>[79]</sup> A dose-response relationship between cumulative arsenic exposure and subclinical peripheral vascular disorder has been shown among seemingly normal subjects even after cessation of drinking artesian well water in the endemic area of blackfoot disease in Taiwan.<sup>[80]</sup>

The vascular effects of chronic arsenic poisoning are not

only limited to peripheral vasculature but may also involve cardiovascular and cerebrovascular systems as well, leading to hypertension,<sup>[81]</sup> ischemic heart disease,<sup>[82]</sup> cerebrovascular disease,<sup>[83]</sup> and carotid atherosclerosis.<sup>[84]</sup>

#### **GASTROINTESTINAL (GI) EFFECTS**

The chronic absorption of arsenic occasionally produces hepatocellular toxicity, which may be the result of an inhibition by arsenic of the enzymes involved in cellular metabolism.<sup>[56]</sup> Gastric symptoms, including nausea, loss of appetite, constipation, or sometimes diarrhea, are also reported as a result of chronic arsenicosis.<sup>[56]</sup> Noncirrhotic portal fibrosis is found to be the predominant lesion in liver histopathology.<sup>[70,85,86]</sup> The portal fibrosis is characterized by expansion of portal zones with streaky fibrosis, a few of which contained leash of vessels.<sup>[70]</sup> Hepatomegaly was also found to be significantly higher in arsenic-exposed people, and the incidence of hepatomegaly was found to have a linear relationship proportionate to increasing exposure of arsenic in drinking water in both sexes.<sup>[70,85,86]</sup> However, portal hypertension was found in a smaller number of cases.<sup>[70]</sup>

In the large-scale study with 7683 people from arsenicaffected districts of West Bengal, 10.2% (P < 0.001) of 4216 subjects with high arsenic exposure showed hepatomegaly; and in the hospital setting, among 248 cases, hepatomegaly was seen in 76.6% and noncirrhotic portal fibrosis in 91.3% of the subjects.<sup>[70]</sup> In another study, continued arsenic feeding resulted in fatty liver with elevated serum aminotransferases at 12 months and hepatic fibrosis at 15 months.<sup>[85]</sup>

# **NERVOUS SYSTEM EFFECTS**

Peripheral neuropathy is the predominant neurological complication in patients of arsenicosis; and overall, sensory features were more common than motor features in patients of neuropathy.<sup>[72]</sup> Arsenic neuropathy has been classified as a distal axonopathy with axonal degeneration, especially of large myelinated fibers of both sensory and motor neurons.<sup>[87]</sup> Signs and symptoms accompanying arsenical neuritis are essentially paresthesias (viz., burning, tingling sensations), pain, and tenderness in the affected limb with or without distal limb weakness and atrophy; and absent or diminished tendon reflexes.<sup>[56,72]</sup> In one of the studies, nerve conduction and electromyographic studies revealed dysfunction of sensory nerves in most cases; whereas visual evoked potential and brainstem auditory evoked potential findings were mostly normal.<sup>[86]</sup> Another study revealed characteristic electromyographic changes, including decreased nerve conduction amplitude but little changes in nerve conduction velocity.[88]

# **RESPIRATORY SYSTEM EFFECTS**

The respiratory symptoms resulting from arsenicosis have been shown to demonstrate dose-related symptoms, including cough, shortness of breath with the breath sounds revealing crepitations and/or rhonchi.<sup>[89]</sup> These respiratory effects were most pronounced in individuals exposed to high concentrations of arsenic in water and who also had concomitant skin lesions.<sup>[89]</sup>

# **OTHER SYSTEMS**

Urine may be red or green in color; and in some cases, dysuria and anuria develop from renal tubular necrosis.<sup>[56]</sup> Studies have documented an adverse obstetrical outcome in patients of arsenicosis, with increased incidence of spontaneous abortions, stillbirths, preterm births; and high perinatal and neonatal mortality.<sup>[90-92]</sup> Transplacental transfer of arsenic is a major concern, since there are reports of fetal death resulting from arsenic poisoning in pregnant women.<sup>[93,94]</sup> Studies found that arsenic concentrations were similar in cord blood and maternal blood, suggesting that arsenic can readily cross the placenta.<sup>[95,96]</sup>

Chronic exposure to arsenic has been associated with disrupted erythropoiesis with subsequent development of anemia, leucopenia, and thrombocytopenia.<sup>[56]</sup> There is evidence indicating that ingestion of arsenic may predispose a person to the development of diabetes mellitus.<sup>[97,98]</sup> The

incidence of diabetes mellitus in arsenic-hyperendemic villages of Taiwan correlated with age, body mass index, and cumulative arsenic exposure.<sup>[98]</sup> A study conducted in Bangladesh also found statistically significant association between diabetes mellitus and exposure to arsenic.<sup>[99]</sup>

#### CARCINOGENICITY

Skin, lung, bladder, kidney, prostate, liver, uterus, and possibly lymphatic tissues are considered as sites for arsenic-induced malignancies, and the skin is thought to be, perhaps, the most sensitive site.<sup>[56,100]</sup>

#### **ARSENICOSIS AND NUTRITIONAL STATUS**

The role of nutritional factors in arsenic metabolism and toxicity is not clear. Recent studies have focused on the role of nutrients and composition of diet in the GI absorption of arsenic. It has been shown that arsenic and various minerals and nutrients utilize the same transport mechanism at the intestinal level.<sup>[101]</sup> It is noted that increasing concentration of As<sup>3+</sup> and As<sup>5+</sup> causes dose-dependent decrease in the intestinal absorption of water, sodium, glucose, and leucine.<sup>[102]</sup> The inhibition in absorption is competitive in nature, As<sup>3+</sup> being fivefold potent than As<sup>5+</sup>.<sup>[102]</sup> Conversely, improving the nutrient intake would reduce the GI absorption and its subsequent toxicities. It has been documented that addition of phosphates in diet can decrease the intestinal uptake<sup>[101]</sup> and even renal tubular re-absorption of As<sup>5+.[103]</sup>

Limited studies have indicated that poor nutritional status may increase the risk of arsenic-related health effects.<sup>[104]</sup> In a study in West Bengal, India, it was found that participants with poor nutritional status (weight below 80% of the standard body weight for their age and sex) had an overall 1.6-fold increase in the prevalence of keratoses, suggesting that malnutrition may increase the susceptibility for arsenic toxicity.<sup>[105]</sup> Arsenic-affected people of southwestern Taiwan<sup>[106]</sup> and northern Chile<sup>[107]</sup> were also reported to have a low socioeconomic status and poor nutritional status. It has also been suggested that low dietary selenium ingestion and accelerated selenium depletion by arsenic are the possible contributing factors to chronic arsenicosis.<sup>[108]</sup>

Not only does the malnutrition favor development of arsenicosis, the disease itself leads to derangement of energy utilization. As<sup>+5</sup> can substitute inorganic phosphate in the synthesis of ATP and thus can uncouple oxidative phosphorylation in mitochondria.<sup>[109]</sup> Glycolysis can also be

inhibited by As<sup>+5</sup> by the virtue of its ability to compete with phosphate to form the dysfunctional compound 1-arseno-3-phosphoglycerate instead of 1,3-diphosphoglycerate.<sup>[110]</sup>

# HISTOPATHOLOGY OF CHRONIC ARSENICOSIS SKIN LESIONS

There is real dearth of reports regarding the types and patterns of histopathological changes in skin lesions of chronic arsenicosis. The histopathological study from Bangladesh<sup>[111]</sup> wherein hyperkeratotic lesions of 70 patients with chronic arsenicosis were compared with 20 controls, revealed hyperkeratosis (100%), parakeratosis (97%), acanthosis (95.7%), and papillomatosis (74%) to be significantly more (P< 0.001) in the patients than in controls. They also found basal cell pigmentation in 42.8% (P > 0.05) and dysplasia and malignant changes in 7% (P > 0.1). Another study, also from Bangladesh,<sup>[112]</sup> documented hyperkeratosis, parakeratosis, acanthosis, papillomatosis, hypergranulosis, and dysplastic changes to be the most important and constant findings; and on the other hand, basal pigmentation and dermal changes, to be the inconstant features. Study on the neoplastic manifestations of arsenicosis revealed pre-cancerous skin lesions in 6.6% and cancerous lesions in 0.8% of the patients.<sup>[113]</sup> Arsenical hyperkeratosis has been classified histologically into benign type A [Figure 6A] and malignant type B according to the absence or presence of cellular atypia [Figures 6B, 6C].<sup>[114]</sup> None of the available studies focused on the histopathology of the pigmented lesions.

A study of histopathology of 20 cases of arsenicosis from West Bengal revealed hyperkeratosis in 16 (80%), acanthosis in 6 (30%), parakeratosis in 2 (10%), elongation of rete ridges in 2 (10%), basal cell epithelioma in 2 (10%), squamous cell carcinoma in 1 (5%), and normal pattern in 4 (20%) patients. <sup>[115]</sup> Masson Fontana's stain from the melanotic lesions of those 20 patients revealed pigmentation of basal layer in 6 (30%), pigment dropout in dermis in 4 (20%), and normal pattern of pigment in 14 (70%) patients.

#### CONCLUSION

Arsenicosis is primarily diagnosed on the basis of its cutaneous manifestations, but the manifestations can, at times, be confused with other dermatoses. Hence a high index of suspicion, especially in those people who hail from a region with arsenic contamination in ground water, is required. The systemic manifestations also help in corroborating the cutaneous findings and can be useful when the dilemma exists in the diagnosis.

#### REFERENCES

- Arsenic poisoning. Available from: http://en.wikipedia.org/ wiki/Arsenic poisoning. [last accessed on 2008 Apr 2].
- Fowler's solution. Drugstore museumAvailable from: http:// drugstoremuseum.com/sections/level\_info2.php?level\_ id=145d%22vel=2%20. . [last accessed on 2008 Apr 2].
- Anonymous Arsenic: Victoria King discovers the history of the infamous element. History magazineAvailable from: http://www.history-magazine.com/arsenic.html. [last accessed 2008 Apr 2].
- Zaldivar R. Arsenic contamination of drinking water and foodstuff causing endemic chronic poisoning. Beitr Pathol 1974;151:384-400.
- Garai R, Chakraborty AK, Dey SB, Saha KC. Chronic arsenic poisoning from tubewell water. J Ind Med Assoc 1984;82:34-5.
- 6. Saha KC. Melanokeratosis from arsenic contaminated tubewell water. Indian J Dermatol 1984;29:37-46.
- Rahman MM, Chowdhury UK, Mukherjee SC, Mondal BK, Paul K, Lodh D, *et al.* Chronic arsenic toxicity in Bangladesh and West Bengal, India-a review and commentary. J Toxicol Clin Toxicol 2001;39:683-700.
- Waxman S, Kenneth C. Anderson. History of the Development of Arsenic Derivatives in Cancer Therapy. The Oncologist 2001;6:3-10.
- Gomez-Caminero A, Howe P, Hughes M, Kenyon E, Lewis DR, Moore M, *et al.* Kinetics and metabolism in laboratory animals and human. Arsenic and arsenic compound. Environmental health criteria 224.International programme on chemical safety. Geneva: World Health Organization; 2001. p. 112-67.
- Vahter M, Norin H. Metabolism of <sup>74</sup>As-labeled trivalent and pentavalent inorganic arsenic in mice. Environ Res 1980;21:446-57.
- Lindgren A, Vahter M, Dencker L. Autoradiographic studies on the distribution of arsenic in mice and hamsters administered <sup>74</sup>As-arsenite or arsenate. Acta Pharm Toxicol (Copenh) 1982;51:253-65.
- 12. Scott N, Hatalid KM, MacKenzie NE, Carter DE. Reaction of arsenic (III) and arsenic(V) species with glutiathione. Chem res Toxicol 1993;6:102-6.
- Aposhian HV. Biochemical toxicology of arsenic. In: Hodgson E, Bend JR, Philpot RM, editors. Reviews in biochemical toxicology Vol. 10. New York: Elsevier Science; 1989.
- 14. Peters RA. Biochemistry of some toxic agents. Present state of knowledge of biochemical lesion induced by trivalent arsenical poisoning. Bull John Hopkins Hosp 1955;97:1-20.
- 15. Lopez S, Miyashita Y, Simons SS Jr. Structurally based, selective interaction of arsenite with steroid receptors. J Biol Chem 1990;265:16039-42.
- 16. Crane RK, Lipmann F. The effect of arsenate on aerobic phosphorylation. J Biol Chem 1953;201:235-43.
- 17. Carpenter SJ. Developmental analysis of cephalic axial dysraphic disorder. Anat Embryol 1987;176:345-65.
- 18. Nemec MD, Holson JF, Farr CH, Hood RD. Developmental toxicity assessment of arsenic acid in mice and rabbits.

Reprod Toxicol 1998;12:647-58.

- 19. Chaineau E, Binet S, Pol D, Chatellier G, Meininger V. Embryotoxic effects of sodium arsenite and sodium arsenate on mouse embryos in culture. Teratology 1990;41:105-12.
- 20. Tabacova S, Hunter ES III, Gladen BC. Developmental toxicity of inorganic arsenic in whole embryo culture: oxidation state, dose, time, and gestational age dependence. Toxicol Appl Pharmacol 1996;138:298-307.
- 21. Jha AN, Noditi M, Nilsson R, Natarajan AT. Genotoxic effects of sodium arsenite on human cells. Mutat Res 1992;284:215-21.
- 22. Nordenson I, Beckman L. Is the genotoxic effect of arsenic mediated by oxygen free radicals? Hum Hered 1991;41:71-3.
- 23. Okui T, Fujiwara Y. Inhibition of human excision DNA repair by inorganic arsenic and the co-mutagenic effect in V79 Chinese hamster cells. Mutat Res 1986;172:69-76.
- 24. Li JH, Rossman TG. Inhibition of DNA ligase activity by arsenite: a possible mechanism of its comutagenesis. Mol Toxicol 1989;2:1-9.
- 25. Ramirez P, Eastmond DA, Laclette JP, Ostrosky-Wegman P. Disruption of microtubule assembly and spindle formation as a mechanism for the induction of aneuploid cells by sodium arsenite and vanadium pentoxide. Mutat Res 1997;386:291-8.
- 26. Mass MJ, Wang L. Arsenic alters cytosine methylation patterns of the promoter of the tumor suppressor gene p53 in human lung cells: a model for a mechanism of carcinogenesis. Mutat Res 1997;386:263-77.
- 27. Peer review of EPA's research plan for arsenic in drinking water. Draft report. Ad Hoc Subcommittee On Arsenic Research, Board Of Scientific Counselors (BOSC), Office Of Research and Development. US EPA (US Environmental Protection Agency)Washington, DC, US Environmental Protection Agency. 1997
- 28. Rossman TG, Wang ZL. Expression cloning for arsenite resistance resulted in isolation of tumor suppressor fau cDNA: possible involvement of the ubiquitin system in arsenic carsinogenesis. Carsinogenesis 1999;20:311-6.
- 29. Wang TS, Kuo CF, Jan KY, Huang H. Arsenite induces apoptosis in Chinese hamser ovary cells by generation of reactive oxygen species. J Cell Physiol 1996;169:256-68.
- Li YM, Broome JD. Arsenic targets tubulins to induce apoptosis in myeloid leukemia cells. Cancer Res 1999;59:776-80.
- 31. Yen HT, Chiang LC, Wen KH, Chang SF, Tsai CC, Yu CL, Yu HS. Arsenic induces interlukin-8 expression in cultered keratinocytes. Arch Dermatol Res 1996;288:716-7.
- 32. Germolec DR, Spalding J, Boorman GA, Wilmer JL, Yoshida T, Simeonova PP, *et al.* Arsenic can mediate skin neoplasia by chronic stimulation of keratinocytes-derived growth factor. Mutat Res 1997;386:209-81.
- 33. Burleson FG, Simeonova PP, Germolec DR, Luster MI. Dermatoxic chemical stimulate of c-jun and c-fos transcription and AP-1 binding in human keratinocytes. Res Commun Molec Pathol Pharmacol 1996;93:131-48.
- 34. Kachinskas DJ, Phillips MA, Qin Q, Stokes JD, Rice RH.

Arsenate perturbation of human keratinoyte differentiation. Cell Growth Differ 1994;5: 1235-41.

- 35. Kachinskas DJ, Qin Q, Phillips MA, Rice RH. Arsenate suppression of human keratinocytes programming. Mutat Res 1997;386:253-61.
- 36. Klimecki WT, Borchers AH, Egbert RE, Nagle RB, Carter DE, Bowden GT. Effects of acute and chronic arsenic exposure of human-derived keratinocytes in an *in vitro* human skin equivalent system: A novel model of human arsenicism. Toxicol Vitro 1997;11:89-98.
- 37. Arsenicosis Case-Detection, Management and Surveillance. Report of a Regional Consultation. New Delhi: WHO Regional Office for South-East Asia; June 2003.
- 38. Saha KC. Arsenicosis in West Bengal. 1<sup>st</sup> ed. Kolkata: Sadananda Prakashani; 2002. p. 11-52.
- 39. Smedley PL, Kinniburgh DG. Source and behaviour of arsenic in natural waters. Available from: http://www.who.int/entity/ water\_sanitation\_health/dwq/arsenicun1.pdf. [last accessed on 2008 Apr 2].
- 40. Khan MM, Sakauchi F, Sonoda T, Washio M, Mori M. Magnitude of arsenic toxicity in tube-well drinking water in Bangladesh and its adverse effects on human health including cancer: evidence from a review of the literature. Asian Pac J Cancer Prev 2003;4:7-14.
- 41. Mandal NK, Biswas R. A study on arsenical dermatosis in rural community of West Bengal. Indian J Public Health 2004;48:30-3.
- 42. Rahman MM, Chowdhury UK, Mukherjee SC, Mondal BK, Paul K, Lodh D, *et al.* Chronic arsenic toxicity in Bangladesh and West Bengal, India a review and commentary. J Toxicol Clin Toxicol 2001;39:683-700.
- 43. Saha KC. Diagnosis of arsenicosis. J Environ Sci Health A Tox Hazard Subst Environ Eng 2003;38:255-72.
- 44. Milton AH, Hasan Z, Rahman A, Rahman M. Non-cancer effects of chronic arsenicosis in Bangladesh: preliminary results.J Environ Sci Health A Tox Hazard Subst Environ Eng 2003;38:301-5.
- 45. A Field Guide for Detection, Management and Surveillance of Arsenicosis cases. Editor Deoraj Caussy. New Delhi: World Health Organization, Regional Office of South-East Asia; 2005.
- 46. Tay CH. Cutaneous manifestations of arsenic poisoning due to certain Chinese herbal medicine. Australas J Dermatol 1974;15:121-31.
- 47. Saha KC. Chronic arsenical dermatoses from tube-well water in West Bengal during 1983-87. Ind J Dermatol 1995;40:1-12.
- 48. Kadono T, Inaoka T, Murayama N, Ushijima K, Nagano M, Nakamura S, *et al.* Skin manifestations of arsenicosis in two villages in Bangladesh. Int J Dermatol 2002;41:841-6.
- 49. Guha Mazumder DN, Das Gupta J, Santra A, Pal A, Ghose A, Sarkar S, Chattopadhaya N, Chakraborti D. Non-cancer effects of chronic arsenicosis with special reference to liver damage. In: CO Abernathy, RL Calderon, WR Chappell, editors. Arsenic:Exposure and Health Effects. London: Chapman and Hall; 1997. p. 112-23.
- 50. Cuzick J, Harris R , Mortimer PS. Palmar keratoses and

cancers of the bladder and lung. Lancet 1984;1:530-3.

- 51. Yeh S. Skin cancer in chronic arsenicism. Hum Pathol 1973;4:469-85.
- 52. Sommers SC, Mcmanus RG. Multiple arsenical cancers of skin and internal organs. Cancer 1953;6:347-59.
- 53. Yoshida T, Yamauchi H, Fan Sun G. Chronic health effects in people exposed to arsenic via the drinking water: doseresponse relationships in review. Toxicol Appl Pharmacol 2004;198:243-52.
- 54. Tseng WP. Effects and dose-response relationships of skin cancer and blackfoot disease with arsenic. Environ Health Perspect 1977;19:109-19.
- 55. Zaldivar R, Prunes L, Ghai G. Arsenic dose in patients with cutaneous carcinomata and hepatic hemangio-enothelioma after environmental and occupational exposure. Arch Toxicol 1981;47:145-54.
- 56. Yusra Ahmad BA. The Largest Mass Poisoning in Recorded History. International Health 2004;82:57-8.
- 57. Rosales-Castillo JA, Acosta-Saavedra LC, Torres R, Ochoa-Fierro J, Borja-Aburto VH, Lopez-Carrillo L, *et al.* Arsenic exposure and human papillomavirus response in nonmelanoma skin cancer Mexican patients: a pilot study. Int Arch Occup Environ Health 2004;77:418-23.
- 58. Lien HC, Tsai TF, Lee YY, Hsiao CH. Merkel cell carcinoma and chronic arsenicism. J Am Acad Dermatol 1999;41:641-3.
- 59. Tsuruta D, Hamada T, Mochida K, Nakagawa K, Kobayashi H, Ishii M. Merkel cell carcinoma, Bowen's disease and chronic occupational arsenic poisoning. Br J Dermatol 1998;139:291-4.
- 60. Ohnishi Y, Murakami S, Ohtsuka H, Miyauchi S, Shinmori H, Hashimoto K. Merkel cell carcinoma and multiple Bowen's disease: incidental association or possible relationship to inorganic arsenic exposure? J Dermatol 1997;24:310-6.
- Lee L, Bebb G. A case of Bowen's disease and small-cell lung carcinoma: Long-term consequences of chronic arsenic exposure in Chinese traditional medicine. Environ Health Perspect 2005;113:207-10.
- 62. Beane Freeman LE, Dennis LK, Lynch CF, Thorne PS, Just CL.Toenail arsenic content and cutaneous melanoma in Iowa. Am J Epidemiol 2004;160:679-87.
- 63. An overview of current operational responses to the arsenic issue in the South and East Asia. Worldbank technical report Vol II. Arsenic contamination of ground water in South and East Asian countries. Available url: http://siteresources.worldbank.org/INTSAREGTOPWATRES/ Resources/ArsenicVolII\_PaperII.pdf. [last accessed on 2008 Aug 2].
- 64. Lilienfeld DE. Arsenic, geographical isolates, environmental epidemiology, and atherosclerosis. Arteriosclerosis 1988;8:449-51.
- 65. Barchowsky A, Klei LP, Dudek EJ, *et al.* Stimulation of reactive oxygen, but not reactive nitrogen species, in vascular endothelial cells exposed to low level of arsenite. Free Radic Biol Med 1999;27:1405-12.
- 66. Waalkes MP, Fox DA, States JC, *et al*. Metals and disorders of cell proliferation. Toxicol Sci 2000;28:1137-42.
- 67. Yu HS, Lias WT, Chang KL, Yu CL, Chen GS. Arsenic induces

tumor necrosis factor signaling in T helper cell apoptosis. J Invest Dermatol 2002;119:812-19.

- 68. Kumar SV, Bhattacharya S. *In vitro* toxicity of mercury, cadmium and arsenic to platelet aggregation: influence of adenylate cyclase and phosphoesterase activity. Vitr Mol Toxicol 2000;13:137-44.
- 69. Das S, Santra A, Lahiri S, Guha Mazumder DN. Implications of oxidative stress and hepatic cytokine (TNF-alpha and IL-6) response in the pathogenesis of hepatic collagenesis in chronic arsenic toxicity. Toxicol Appl Pharmacol 2005;204:18-26.
- 70. Mazumder DN. Effect of chronic intake of arseniccontaminated water on liver. Toxicol Appl Pharmacol 2005;206:169-75.
- 71. In drinking water report. Arsenic in drinking water 2001. Washington DC: National Academy Press; 2001. p. 24-74.
- 72. Mukherjee SC, Rahman MM, Chowdhury UK, Sengupta MK, Lodh D, Chanda CR, *et al.* Neuropathy in arsenic toxicity from groundwater arsenic contamination in West Bengal, India. J Environ Sci Health A Tox Hazard Subst Environ Eng 2003;38:165-83.
- 73. Lewis PR, Southwick JW, Ouellet-Hellstrom R, Rench J, Calderon RL. Drinking water in Utah: A cohort mortality study. Envorin Health Perspect 1999;10:359-65.
- 74. Walton FS, Harmon AW, Paul DS, Drobná Z, Patel YM, Styblo M. Inhibition of insulin-dependent glucose uptake by trivalent arsenicals: possible mechanism of arsenic induced diabetes. Toxicol Appl Pharmacol 2004;198:424-33.
- 75. Salazard B, Bullon L, Jean S, Maraninchi M, El-Yazidi C, Orsière T, *et al.* Low level arsenic activates the transcription gene involved in adipose differentiation. Cell Biol Toxicol 2004; 20:375-85.
- 76. Chang CC, Ho SC, Tsai SS, Yang CY. Ischemic heart disease mortality reduction in an arseniasis-endemic area in southwestern Taiwan after a switch in the tap-water supply system. J Toxicol Environ Health A 2004;67:1353-61.
- 77. Tseng CH. An overview on peripheral vascular disease in blackfoot disease-hyperendemic villages in Taiwan. Angiology 2002;53:529-37.
- Tseng WP, Chen WY, Sung JL, Chen JS. A clinical study of blackfoot disease in Taiwan: An endemic peripheral vascular disease. Memoirs College Med. Natl. Taiwan Univ 1961;7:1-17.
- Yeh S, How SW. A pathological study on the blackfoot disease in Taiwan. Reports Inst. Pathol. Natl Taiwan Univ 1963;14:25-73.
- Tseng CH, Chong CH, Chen CJ, Tai TY. Dose-response relationship between peripheral vascular disease and ingested inorganic arsenic among residents in blackfoot disease endemic villages in Taiwan. Atherosclerosis1995;120:125-33.
- 81. Chen CJ, Hsueh YM, Lai MS, Shyu MP, Chen SY, Wu MM, *et al.* Increased prevalence of hypertension and long-term arsenic exposure. Hypertension 1995;25:53-60.
- 82. Chen CJ, Chiou HY, Chiang MH, Lin LJ, Tai TY. Dose-response relation between ischemic heart disease and mortality and long-term arsenic exposure. Arterioscler Thromb Vasc Biol 1996;16:504-10.

- Chiou HY, Huang WI, Su CL, Chang SF, Hsu YH, Chen CJ. Dose-response relationship between prevalence of cerebrovascular disease and ingested inorganic arsenic. Stroke 1997;28:1717-23.
- 84. Wang CH, Jeng JS, Yip PK, Chen CL, Hsu LI, Hsueh YM, *et al.* Biological gradient between long-term arsenic exposure and carotid atherosclerosis. Circulation 2002;105:1804-9.
- 85. Guha Mazumder DN. Arsenic and liver disease. J Indian Med Assoc 2001; 99:311, 314-5, 318-20.
- Santra A, Das Gupta J, De BK, Roy B, Guha Mazumder DN. Hepatic manifestations in chronic arsenic toxicity. Indian J Gastroenterol 1999;18: 152-5.
- 87. Hindmarsh JT, McCurdy RF. Clinical and environmental aspects of arsenic toxicity. Crit Rev Clin Lab Sci 1986;23:315-47.
- 88. Donofrio PD, Wilbourn AJ. Subacute arsenic toxicity presenting on clinical and electromyographic examination as Guillain-Barre syndrome. Ann Neurol 1985;18:156-7.
- Mazumder DN, Haque R, Ghosh N, De BK, Santra A, Chakraborti D, *et al.* Arsenic in drinking water and the prevalence of respiratory effects in West Bengal, India. Int J Epidemiol 2000;29:1047-52.
- 90. Milton AH, Smith W, Rahman B, Hasan Z, Kulsum U, Dear K, *et al.* Chronic arsenic exposure and adverse pregnancy outcomes in bangladesh. Epidemiology 2005;16:82-6.
- 91. Chakraborti D, Mukherjee SC, Pati S, Sengupta MK, Rahman MM, Chowdhury UK, *et al.* Arsenic groundwater contamination in Middle Ganga Plain, Bihar, India: a future danger? Environ Health Perspect 2003;111:1194-201.
- Ahmad SA, Sayed MH, Barua S, Khan MH, Faruquee MH, Jalil A, *et al.* Arsenic in drinking water and pregnancy outcome. Environ Health Perspect 2001;109:629-31.
- Lugo G, Cassady G, Palmisano P. Acute maternal arsenic intoxication with neonatal death. Ann J Dis child 1969; 117:328-30.
- 94. Bolliger CT, van Zijl P, Louw JA. Multiple organ failure with the adult respiratory distress syndrome in homicidal arsenic poisoning. Respiration 1992;59:57-61.
- 95. Concha G, Vogler G, Lezcano D, Nermell B, Vahter M. Exposure to inorganic arsenic metabolites during early human development. Toxicol Sci 1998b;44:185-90.
- 96. Kagey BT, Bumgerner JE, Creason JP. Arsenic levels in maternal-fetal tissue sets. In: Hemphill DD, editor. Trace substances in environmental health XI. A symposium. Columbia: University of Missouri Press; 1977. p. 252-6.
- 97. Tseng CH, Tai TY, Chong CK, Tseng CP, Lai MS, Lin BJ, *et al.* Long-term arsenic exposure and incidence of non-insulin-dependent diabetes mellitus: A cohort study in arseniasis-hyperendemic villages in Taiwan. Environ Health Perspect 2000;108:847-51.
- 98. Wang SL, Chiou JM, Chen CJ, Tseng CH, Chou WL, Wang CC, *et al.* Prevalence of non-insulin-dependent diabetes mellitus and related vascular diseases in southwestern arseniasisendemic and nonendemic areas in Taiwan. Environ Health Perspect 2003;111:155-9.

- Rahman M, Tondel M, Ahmad SA, Axelson O. Diabetes mellitus associated with arsenic exposure in Bangladesh. Am J Epidemiol 1998;148:198-203.
- 100.Yoshida T, Yamauchi H, Fan Sun G. Chronic health effects in people exposed to arsenic via the drinking water: doseresponse relationships in review. Toxicol Appl Pharmacol 2004;198:243-52.
- 101.Gonzalez MJ, Aguilar MV, Para MCC. Gastrointestinal absorption of inorganic arsenic (V): the effect of concentration and interaction with phosphate and dichromate. Vet Hum Toxicol 1995;37:131-6.
- 102. Hunder F, Nguyen P-T, Schumann K, Fichtl B. Influence of inorganic and organic arsenicals on intestinal transfer of nutrients. Res Comm Chem Pathol Pharm 1993;80:83-92.
- 103. Ginsburg JM, Lotspeich WD. Interrelations of arsenate and phosphate in the dog kidney. Am J Physiol 1963;205:707-14.
- 104. Milton AH, Hasan Z, Shahidullah SM, Sharmin S, Jakariya MD, Rahman M, *et al.* Association between nutritional status and arsenicosis due to chronic arsenic exposure in Bangladesh. Int J Environ Health Res 2004;14:99-108.
- 105.Guha Mazumder DN, Haque R, Ghosh N, De BK, Santra A, Chakraborty D, *et al.* Arsenic levels in drinking water and the prevalence of skin lesions in West Bengal, India. Int J Epidemiol 1998;27:871-7.
- 106.Hsueh YM, Cheng GS, Wu MM, Kuo TL, Chen CJ. Multiple risk factors associated with arsenic-induced skin cancer: Effects of chronic liver diseases and malnutritional status. Br J Cancer 1995;71:109-14.
- 107.Borgono JM, Vicent P, Venturino H, Infante A. Arsenic in the drinking water of the city of Antofagasta: Epidemiological and clinical study before and after the installation of the treatment plant. Environ. Health Perspect 1977;19: 103-5.
- 108. Spallholz JE, Mallory Boylan L, Rhaman MM. Environmental hypothesis: is poor dietary selenium intake an underlying factor for arsenicosis and cancer in Bangladesh and West Bengal, India? Sci Total Environ 2004;323:21-32.
- 109.Gresser MJ. ADP-arsenate, formation by submitochondrial particles under phosphorylation conditions. J Biol Chem 1981;256:5981-3.
- 110. Mayes PA. In: Martin, DW, Mayes, PA, Rodwell VW, editors. Harper's review of biochemistry. 19<sup>th</sup> ed. Los Altos, CA: Lange Medical Publishers; 1983. p. 165.
- 111.Sikder MS, Rahman MH, Maidul AZ, Khan MS, Rahman MM. Study on the histopathology of chronic Arsenicosis. J Pakistan Assoc Derma 2004;14:205-9.
- 112. Dhar RK, Biswas BK, Samanta G, *et al.* Groundwater arsenic calamity in Bangladesh. Curr Sci 1997;73:48-59.
- 113.Ahmad SA, Sayed MHS, Khan MH, *et al.* Arsenicosis: neoplastic manifestation. J Prevent Soc Med 1998;17:110-5.
- 114.Yeh S. Skin cancer in chronic arsenicism. Hum Pathol 1973;4:469-85.
- 115.Nath T. Study of cutaneous manifestations in chronic arsenicosis [master's thesis]. Calcutta: University of Calcutta; 1998. p. 60.