- Rao BS, Vani MS, Kanth BS. Hennekam lymphangiectasia syndrome. Int J Res Med Sci 2015;3:516-9.
- Van Balkom ID, Alders M, Allanson J, Bellini C, Frank U, De Jong G, et al. Lymphedema-lymphangiectasia-mental retardation (Hennekam) syndrome: A review. Am J Med Genet 2002;112:412-21.
- 4. Alders M, Hogan BM, Gjini E, Salehi F, Al-Gazali L, Hennekam EA, *et al.* Mutations in CCBE1 cause generalized lymph vessel dysplasia in humans. Nat Genet 2009;41:1272-4.
- 5. Alders M, Al-Gazali L, Cordeiro I, Dallapiccola B, Ga-orgravelli

Cutaneous pili migrans: A case confirmed by dermoscopy and reflectance confocal microscopy

L, Tuysuz B, *et al.* Hennekam syndrome can be caused by FAT4 mutations and be allelic to Van Mal-dergem syndrome. Hum Genet 2014;133:1161-7.

- Yamada T, Alpers DH, Kalloo AN, Kaplowitz N, Owyang C, Powell DW (eds.). Hennekam lymphangiectasia. Text Book of Gastroenterology. 5th ed.. US: Wiley-Blackwell; 2008. p. 1101-2.
- Musumeci ML, Nasca MR, De Pasquale R, Schwartz RA, Micali G. Cutaneous manifestations and massive genital involvement in Hennekam syndrome. Pediatr Dermatol 2006;23:239-42.

Received: February, 2019 Accepted: March, 2020 Published: March, 2021

DOI: 10.25259/IJDVL_199_19

PMID:

Sir,

Cutaneous pili migrans is a rare disease; not more than 30 cases (including seven ingrowing hair cases) have been reported so far. "Ingrowing hair" refers to the hair with follicles growing into the skin, rather than hair shafts moving alone, which is seen even more rarely.¹ A total of seven cases, including four Japanese and three Chinese ones^{1,3} have been reported till now. In this study, we report another case which, to the best of our knowledge, was the first reported case describing the dermoscopic and reflectance confocal microscopic characteristics of this condition.

A 35-year-old Chinese man discovered a black line beneath the skin of the left jaw 4 days prior to presentation. He did not feel any discomfort and he denied any history of trauma or acne on

chin or self-induction (plucking or extruding the beard hairs). There was no similar history among his family members. Physical examination revealed a 4 cm long, thick, black hair shaft embedded in the epidermis on the left jaw with an inflammatory response at the end of the lesion [Figure 1a]. Dermoscopy showed thick black hair under the skin without vasodilation [Figure 1b]. Reflectance confocal microscopy revealed the growth of low-refractive hair with intact follicle [Figures 2 and 3]. Later, the thin skin above the black line was pricked by a sterile syringe, to remove the black line [Figure 4]. The exposed hair shaft was clamped to pull out the entire hair. The process of removing hair was difficult due to the firmly stuck hair.

Cutaneous pili migrans has been described by other authors with synonyms such as embedded hair, bristle migrans,

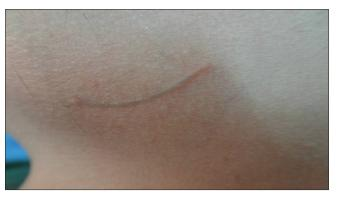

Figure 1a: The image shows a 4-cm-long thick, black hair shaft embedded in the epidermis on the left jaw with inflammation discovered at the end of the lesions

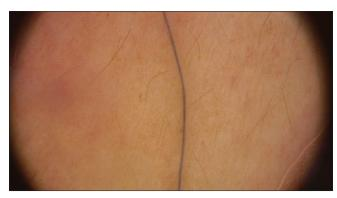

Figure 1b: The image shows thick black hair under the skin without vasodilation (×20, polarized light)

How to cite this article: Liu X, Yao ZY. Cutaneous pili migrans: A case confirmed by dermoscopy and reflectance confocal microscopy. Indian J Dermatol Venereol Leprol 2021;87:244-6.

This is an open-access article distributed under the terms of the Creative Commons Attribution-Non Commercial-Share Alike 4.0 License, which allows others to remix, tweak, and build upon the work non-commercially, as long as the author is credited and the new creations are licensed under the identical terms.

Year	Sex/age	Duration	Location	Material	Length of eruption (cm)	Length of hair (cm)	Country	Reference
1990	Man/42	NF	Right cheek	Hair	6	4.5	Japan	2
1994	Man/34	NF	Neck	Hair	2.5	2.5	Japan	2
1997	Man/58	NF	Right frontal neck	Hair	5	5	Japan	2
2003	Man/52	NF	Right frontal neck	Hair	3	3	Japan	2
2016	Man/30	1 year	Right chin	Hair	4.3	4.3	China	1
2018	Man/26	1 month	Right mandibular angle	Hair	4.3	4	China	3
2018	Man/31	3 month	Right neck near the jaw	Hair	8	8	China	3

Table 1: Reported cases of ingrowing hair

NF: not found (due to unavailability of similar Japanese journals)

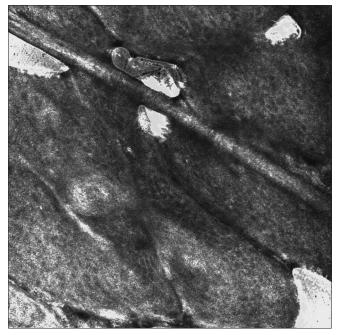

Figure 2: The image shows the low-refractive hair in the skin

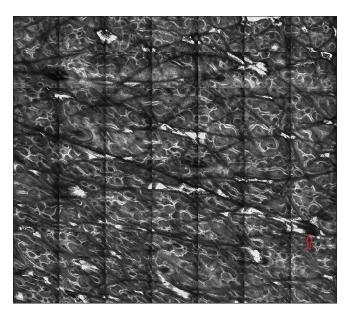

Figure 3: The image shows the presence of follicle (the red arrow)

burrowing hair, moving hair, creeping hair and ingrowing hair.⁴ Some scholars hold the view that "ingrowing hair"

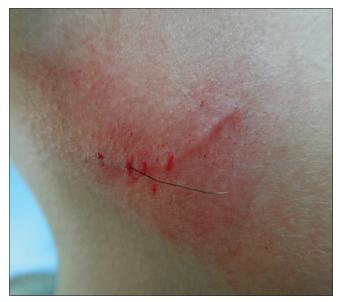

Figure 4: The black thread is the hair shaft

can be used specifically to refer to one type of cutaneous pili migrans. It can be categorized into two classes based on etiology and the presence of hair follicles. One is the exogenous hair embedded in the skin which involves only hair shaft and occurs when external forces are applied. The other is "ingrowing hair", which has intact follicle and grows into the skin, but exact mechanisms are unknown. Though the exact mechanisms for ingrowing hair remain unknown, factors that can cause change to the direction of hair growth are potential pathogenic factors such as folliculitis, perifolliculitis or hair follicle edema caused by friction, pulling or extruding beard hair. The force making the hair move is considered to be set body motion.⁵ At present, seven cases of "ingrowing hair" have been reported, all of which were observed in young and middle-aged men [Table 1].3,4 Thickness and hardness of hair can be considered as the necessary requirements for the disease.

Cutaneous pili migrans is a black colored, thread-like eruption that migrates in a linear direction. It is consistently asymptomatic. The ultimate treatment is hair removal. To prevent such diseases, pulling or extruding beard hair should Case Letters

be avoided in daily life. Timely treatment of folliculitis and perifolliculitis is also very important.

The reason to report this case is not only because cutaneous pili migrans is a rare disease but also because the hair located beneath the skin is easily visible with the assistance of dermoscopy and reflectance confocal microscopy which could help to reveal the structure of the hair follicles. Moreover, it is easy to identify the creeping eruption to make an accurate diagnosis. Furthermore, we were unable to find any previous reports of cutaneous pili migrans with dermoscopy and reflectance confocal microscopy features described alongwith.

Declaration of patient consent

The authors certify that they have obtained all appropriate patient consent.

Financial support and sponsorship Nil.

Conflicts of interest

There are no conflicts of interest.

Scalp paracoccidioidomycosis: A rare and exuberant manifestation

Received: June, 2020 Accepted: September, 2020 Published: March, 2021

DOI: 10.25259/IJDVL_923_20

PMID:

Sir,

Paracoccidioidomycosis, a granulomatous infectious disease, is caused by the dimorphic species *Paracoccidioides brasiliensis*, *P. lutzii* (Pb01) complex and Pb01-*like*. According to epidemiological studies, approximately 50% of the inhabitants of Brazil, Venezuela, Colombia and Argentina have already been exposed to *P. brasiliensis*, which infects humans through inhalation.¹ However, only a small proportion develops clinical manifestations. Cases are divided into paracoccidioidomycosis infection (without signs and symptoms) and paracoccidioidomycosis disease, which is subdivided into acute, subacute, chronic and associated with immunosuppression. The chronic form is more common in adults and the most affected organs are the lungs, respiratory tract and skin.² The scalp is rarely affected and may be similar to some skin tumors and other infectious diseases such as tuberculosis. This case presents an exuberant chronic paracoccidioidomycosis on the scalp and its incidence is an alert to include it as a differential diagnosis of lesions on the scalp, specifically in endemic areas.

A59-year-oldmanpresented with lesions on the scalp of 6 months duration. On physical examination, we observed multiple plaques with central atrophic scarring on the scalp. Numerous papules with pin point hemorrhages were seen infiltrating the edges of the plaques [Figure 1]. Potassium hydroxide mount revealed budding yeast cells. A histopathological examination revealed well-formed non-case and granulomas and periodic acid-Schiff staining with diastase and silver-methenamine stain showed multiple budding yeast cells in a wheel-like

How to cite this article: Camillo MC, Andrade MI, Soares CT, Nakandakari S, Miola AC. Scalp paracoccidioidomycosis: A rare and exuberant manifestation. Indian J Dermatol Venereol Leprol 2021;87:246-8.

This is an open-access article distributed under the terms of the Creative Commons Attribution-Non Commercial-Share Alike 4.0 License, which allows others to remix, tweak, and build upon the work non-commercially, as long as the author is credited and the new creations are licensed under the identical terms.

Xiao Liu, Zhi-Yuan Yao¹

Department of Dermatology and Venereology, China-Japan Friendship Clinical Medical College of Peking University, ¹Department of Dermatology and Venereology, China-Japan Friendship Hospital, Beijing, China

Corresponding author: Dr. Zhi-Yuan Yao, Department of Dermatology and Venereology, China-Japan Friendship Hospital, Beijing 100029, China. zryhyao@126.com

References

- 1. Luo DQ, Liang YH, Li XQ, Zhao YK, Wang F, Sarkar R. Ingrowing hair: A case report. Medicine (Baltimore) 2016;95:e3660.
- Sakai R, Higashi K, Ohta M, Sugimoto Y, Ikoma Y, Horiguchi Y. Creeping hair: an isolated hair burrowing in the uppermost dermis resembling larva migrans. Dermatology 2006;213:242-4.
- Liu JH, Zhao YK, Wu HH, Wang F, Luo DQ, Huang YB. Intradermal growing hair: Two case reports. Am J Mens Health 2019;13:1557988319825774.
- Khare S, Sengar SS. Cutaneous pili migrans: A creeping eruption like condition easy to diagnose and cure. Med J Armed Forces India 2016;72:97-8.
- Luo DQ, Liu JH, Huang YB, He DY, Zhang HY. Cutaneous pili migrans: A case report and review of the literature. Int J Dermatol 2009;48:947-50.