# Dermoscopy of arteriovenous hemangioma

Received: March, 2019 Accepted: April, 2019 Published: March, 2021

**DOI:** 10.4103/ijdvl.IJDVL\_213\_19

**PMID**: 31650977

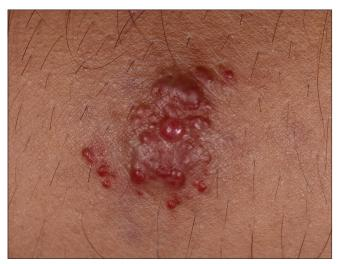

Figure 1a: The patient presented with grouped, erythematous papules on his left forearm

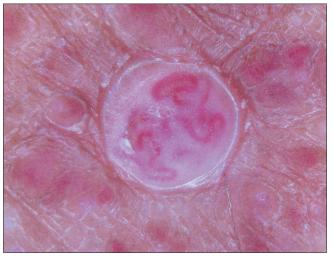

Figure 1b: Dermoscopic examination revealed homogeneous erythematous background and telangiectatic serpentine vessels

A 30-year-old man presented with multiple erythematous papules coalescing into a 1.5-cm plaque on his left forearm [Figure 1a], which had been present for more than 10 years. On dermoscopic examination (DermLite Foto (3Gen, Dana Point, California), magnification 20×, no contact fluid used), most of the papules were characterized by homogeneous erythematous background, while some of the larger papules showed telangiectatic serpentine vessels (long, winding vascular structures) [Figure 1b]. A skin biopsy showed numerous thick-walled arteries and veins in the dermis. A diagnosis of arteriovenous hemangioma (malformation) was made. Previously, the most common dermoscopic feature of arteriovenous hemangioma was found to be non-arborizing telangiectasia on a reddish background. Therefore, dermoscopy may be a valuable tool for the preoperative diagnosis of this vascular malformation.

Financial support and sponsorship Nil.

#### **Conflicts of interest**

There are no conflicts of interest.

How to cite this article: Hu SC, Lin CL. Dermoscopy of arteriovenous hemangioma. Indian J Dermatol Venereol Leprol 2021;87:298-9.

This is an open-access article distributed under the terms of the Creative Commons Attribution-Non Commercial-Share Alike 4.0 License, which allows others to remix, tweak, and build upon the work non-commercially, as long as the author is credited and the new creations are licensed under the identical terms.

Hu and Lin Arteriovenous hemangioma

# Stephen Chu-Sung Hu<sup>1,2,3</sup>, Chi-Ling Lin<sup>2</sup>

<sup>1</sup>Department of Dermatology, College of Medicine, Kaohsiung Medical University, Kaohsiung, Taiwan, <sup>2</sup>Department of Dermatology, Kaohsiung Medical University Hospital, Kaohsiung, Taiwan, <sup>3</sup>Department of Dermatology, Kaohsiung Municipal Siaogang Hospital, Kaohsiung, Taiwan

## Corresponding author:

Dr. Chi-Ling Lin,

Department of Dermatology, Kaohsiung Medical University Hospital, 100 Tzyou 1st Road, Kaohsiung 807, Taiwan. 930307@kmuh.org.tw

## Reference

 Zaballos P, Medina C, Del Pozo LJ, Gómez-Martín I, Bañuls J. Dermoscopy of arteriovenous tumour: A morphological study of 39 cases. Australas J Dermatol 2018;59:e253-7.