

A skin-colored nodule on the scalp of a woman

A 37-year-old woman presented with an asymptomatic lesion on the scalp of 2–3 years duration which showed a slight increase in size over the last one year. The lesion caused much discomfort while combing hair and also "cancer" anxiety in the patient. On inquiry, the patient did not have any significant medical or surgical history in the past. Local examination revealed a skin-colored, smooth-surfaced, broad-based pedunculated nodule of an approximate size of $6 \times 5 \times 10$ mm. Surrounding scalp skin appeared normal. On palpation, it was non-tender and firm in consistency. The lesion was excised and sent for histopathological evaluation [Figure 1]. The histology of the excised specimen revealed an epithelial neoplasm which was symmetrical with rounded outlines in the dermis. The neoplasm was composed of multiple tumor islands separated

by intervening stromal connective tissue with only a focal connection with overlying epidermis [Figure 2]. The tumor islands were composed of an admixture of immature basaloid cells and mature sebocytes in varying proportions. Basaloid cells showed monomorphic round to oval nuclei with scanty cytoplasm. Scattered mature cells had abundant pale, bubbly cytoplasm and small scalloped nuclei suggestive of sebaceous differentiation [Figure 3]. Cysts and ductal structures were present [Figure 4]. The labyrinthine or sinusoidal pattern in the basaloid component was seen [Figure 5]. Occasional mitotic figures were present within the neoplasm.

Question

What is your diagnosis?

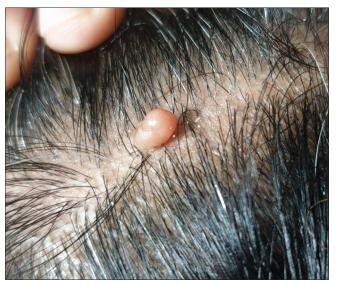

Figure 1: Broad-based pedunculated skin-colored nodular lesion

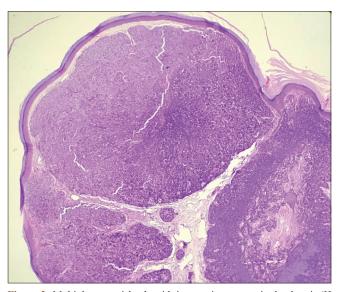

Figure 2: Multiple tumor islands with intervening stroma in the dermis (H and $E \times 40$) scanner view

How to cite this article: Desai CA, Kakode NP. A skin-colored nodule on the scalp of a woman. Indian J Dermatol Venereol Leprol, 2022;88:794-6.

Received: April, 2020 Accepted: November, 2020 EPub Ahead of Print: April, 2021 Published: November, 2022

DOI: 10.25259/IJDVL_493_20 **PMID**: 33969662

This is an open-access article distributed under the terms of the Creative Commons Attribution-Non Commercial-Share Alike 4.0 License, which allows others to remix, tweak, and build upon the work non-commercially, as long as the author is credited and the new creations are licensed under the identical terms.

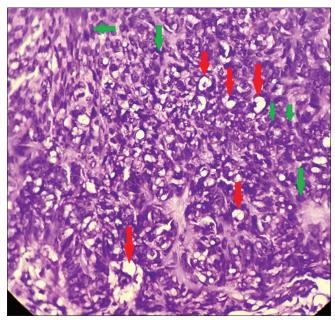

Figure 3: Admixture of basaloid cells (green arrows) and scattered mature sebocytes (red arrows) within tumor islands (H and E \times 400)

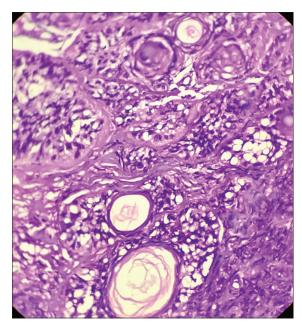

Figure 4: Ducts and cystic structures with mature sebocytes (H and E $\times 400)$

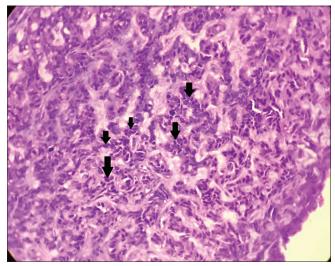

Figure 5: Labyrinthine/sinusoidal pattern of basaloid cells (black arrows) (H and E ×400)

Answer

Sebaceoma

Discussion

Sebaceoma was first described by Troy and Ackerman in 1984 as a benign neoplasm with sebaceous differentiation mostly affecting elderly womenin the head and neck region. It was earlier called sebomatrixoma or sebaceous epithelioma, erroneously indicating malignancy, hence best avoided.¹

Classically, these tumors present as yellow or skin-colored nodules of varying sizes either solitary or multiple. They may even occur within the nevus sebaceous. Histologically, the tumor is composed of variable proportions of mature sebocytes and immature sebaceous germinative cells within multiple tumor nodules separated by eosinophilic connective tissue in the dermis. The percentage of immature basaloid cells is usually quite high compared to fewer and mostly scattered mature sebocytes. The connection of tumor nodules with overlying epidermis may or may not be present. Sebaceous ductal structures with holocrine secretions areusually seen within the nodules. Infundibulo cystic structures, areas with apocrine differentiation, squamous metaplasia and keratoacanthoma like architecture are other uncommon features. A few nearly specific organoid patterns which help in the diagnosis of this entity, include rippled pattern, labyrinthine/sinusoidal pattern, carcinoid pattern and petaloid pattern. The rippled pattern is characterized by palisades of neoplastic cells arranged in parallel rows like a ripple, reminiscent of schwannian Verocav bodies. In the labyrinthine or sinusoidal pattern, there is an intricate and tortuous arrangement of various strands and cords of neoplastic cells. Carcinoid pattern comprises trabeculae, ribbons, rosettes and pseudo-rosette-like arrangement of basaloid cells similar to growth patterns in carcinoid tumors. The petaloid pattern shows a flower-like pattern of cells.²

Our provisional clinical diagnosis was cutaneous adnexal neoplasm. Based on clinical features in our case, the important histological differential diagnoses were trichoblastoma or apocrine poroma with sebaceous differentiation. Trichoblastoma with sebaceous differentiation does show large nodular aggregates of basaloid cells and rippled patterns of cells but follicular differentiation and occurrence of germ-papilla arrangement of cells help to differentiate it from sebaceoma. The presence of poroid and cuticular cells with tubular structures and large areas showing apocrine differentiation characterizes apocrine poroma.³

Sebaceous differentiation is usually easily discernible based on mature sebocytes and ducts within the neoplasm. However, in difficult cases, immunohistochemistry marker studies may be done. Mature sebcaeous cells are positive for epithelial membrane antigen and adipophilin.^{4,5}

Dermoscopy serves as an important interface between clinical diagnosis and histological confirmation of skin lesions in current times. Yellowish homogenous ovoid areas correlating with collections of mature sebocytes and arborizing vessels in the periphery of the nodule have been reported which has important clues to the dermoscopic diagnosis of a sebaceoma.⁶

The occurrence of multiple sebaceous tumors associated with visceral neoplasms, especially gastrointestinal carcinomas characterizes Muir-Torre syndrome which is inherited as an autosomal dominant trait. It is associated with a mutation in genes encoding DNA mismatch repair proteins like MLH1 and MSH2 mainly and less commonly MSH 3, MSH6, MLH3, PMS1 and PMS2.^{4,5}

Herein, we report this case not only for its rarity but also to reinforce the awareness of various histological patterns, differential diagnosis and systemic implications of this unique neoplasm.

Declaration of patient consent

The authors certify that they have obtained all appropriate patient consent.

Financial support and sponsorship Nil

Conflicts of interest

There are no conflicts of interest.

Chirag Ashwin Desai, Naguesh Pai Kakode¹

Divya Sparsh Skin and Hair Clinic, Mumbai, Maharashtra, ¹Kakode Skin Clinic, Margao, Goa, India.

Corresponding author:

Dr. Chirag Ashwin Desai,
Divya Sparsh Skin and Hair Clinic, Dadar (E), Mumbai - 400 014,
Maharashtra,, India.
83.chirag@gmail.com

References

- Poggi BC, Melo DF, Marques-da-Costa J, Sousa MA. Sebaceoma on the scalp simulating a malignant pigmented neoplasia. An Bras Dermatol 2019;94:590-3.
- Kazakov DV, Kacerovska D, Michal M, Mckee PH, editors. Lesions with predominant sebaceous differentiation. In: Cutaneous Adnexal Teoplasms. 1st ed. Philadelphia: Wolters Kluwer Health/Lippincott Williams & Wilkins; 2012. p. 329-408.
- Misago N, Mihara I, Ansai S, Narisawa Y. Sebaceoma and related neoplasms with sebaceous differentiation: A clinicopathologic study of 30 cases. Am J Dermatopathol 2002;24:294-304.
- Shalin SC, Lyle S, Calonje E, Lazar AJ. Sebaceous neoplasia and the Muir-Torre syndrome: Important connections with clinical implications. Histopathology 2010;56:133-47.
- Ferreira I, Wiedemeyer K, Demetter P, Adams DJ, Arends MJ, Brenn T. Update on the pathology, genetics and somatic landscape of sebaceous tumours. Histopathology 2020;76:640-9.
- Nomura M, Tanaka M, Nunomura M, Izumi M, Oryu F. Dermoscopy of rippled pattern sebaceoma. Dermatol Res Pract2010;2010:140486.