#### Conflict of interest

There are no conflicts of interest.

## Geetali Kharghoria, Rhea Ahuja, Sudheer Arava<sup>1</sup>, Manisha Jana<sup>2</sup>, Vishal Gupta

Departments of Dermatology & Venereology, ¹Pathology, ²Radio Diagnosis, All India Institute of Medical Sciences, New Delhi, India.

### Corresponding author:

Dr. Vishal Gupta,
Assistant Professor, Department of
Dermatology and Venereology,
All India Institute of Medical Sciences, New Delhi, India.
doctor.vishalgupta@gmail.com

### References

- Gutierrez Jr A, Wetter DA. Calcinosis cutis in autoimmune connective tissue diseases. Dermatol Ther 2012;25:195–206.
- Santos-Briz A, Calle A, Linos K, Semans B, Carlson A, Sangüeza OP, et al. Dermatomyositis panniculitis: Aclinicopathological and immunohistochemical study of 18 cases. J Eur Acad Dermatol Venereol 2018;32:1352–59.
- 3. Braunstein I, Werth VP. Update on management of connective tissue panniculitides. Dermatol Ther 2012;25:173–82.
- Castillo RL, Femia AN. Covert clues: The non-hallmark cutaneous manifestations of dermatomyositis. Ann Transl Med 2021;9:436.
- Xu XQ, Li GH, Wu H, Li F, Yang Y, Wang H. Calcinosis with sinuses caused by dermatomyositis. Orthop Surg 2010;2:316–8.
- High WA, Aranda J, Patel SB, Cockerell CJ, Costner MI. Is Degos' disease a clinical and histological end point rather than a specific disease? J Am Acad Dermatol 2004;50:895

  –9.
- Bohan A, Peter JB. Polymyositis and dermatomyositis (first of two parts). N Engl J Med 1975;292:344

  –7.

# Chronic active Epstein-Barr virus infection mimicking dermatomyositis

Sir,

Chronic active Epstein-Barr virus (EBV) infection is a rare lymphoproliferative disorder that presents with prolonged infectious mononucleosis-like symptoms and a sustained EBV deoxyribonucleic acid (DNA) load in the peripheral blood. It is a type of progressive disease that presents with benign, borderline or malignant histologic morphology and varied biological behaviour. Patients with chronic active Epstein-Barr virus often presents with fever, hepatosplenomegaly, lymphadenopathy, gastrointestinal damage, pancytopenia, interstitial pneumonia, a variety of rashes, etc. However, chronic active Epstein-Barr virus mimicking dermatomyositis is rare. We herein report such a case report.

A 27-year-old male complained of swelling and redness of the face along with weakness of limbs for two months. High fever was also present during the course of the disease. Physical examination revealed oedema of face including both eyelids, dark erythema, papules, hyperpigmentation and crusting on the limbs and trunk [Figure 1 (a-c)]. Two peanut-size lymph nodes were palpable, one each in the left supraclavicular and left inguinal region. The power of the muscles in the proximal extremities was grade IV.

Laboratory examinations showed the alanine aminotransferase level to be 102 IU/L (Normal <50 IU/L) and the creatine phosphokinase level to be 2342 IU/L (19~226 IU/L). Electromyography revealed myogenic damage of deltoid muscle, biceps brachii muscle and vastus medialis muscle, with spontaneous potential and shortened duration of light force contraction. Correlating the clinical and laboratory findings, a diagnosis of dermatomyositis was made. However, immunologic testing was negative. Biopsy of the necrotic papules on the forearm showed dense lymphoid cell infiltration in the dermis and subcutaneous layer of fat. The infiltrating cells were most positive for Epstein-Barr virus-encoded RNA (EBER)1/2, minority positive for CD3, CD5 and T-cell intracellular antigen (TIA)-1, weakly positive for cluster of differentiation (CD)56 and granzyme B (GrB), but negative for CD2, CD4, CD7, CD8, CD20 and CD30. The Ki-67 proliferative index was approximately 20% [Figure 2 (a-i)]. Biopsy specimens from the right deltoid muscle showed a large amount of focal infiltration of medium-sized atypical lymphocytes with irregularly shaped nuclei, around the muscle fibre. Immunophenotype analysis showed atypical lymphocytes were most positive for CD3 and EBER1/2, partially positive for CD2, CD4, CD5, CD7, CD8 and TIA-1, minority positive for CD20, CD30 and

**How to cite this article:** Du D, Li X, Wang L, Hao D, Yan W, Wang L. Chronic active Epstein-Barr virus infection mimicking dermatomyositis. Indian J Dermatol Venereol Leprol 2023;89:94-9.

Received: May, 2021 Accepted: June, 2022 EPub Ahead of Print: October, 2022 Published: January, 2023

**DOI**: 10.25259/IJDVL\_485\_2021 **PMID**: 36331832

This is an open-access article distributed under the terms of the Creative Commons Attribution-Non Commercial-Share Alike 4.0 License, which allows others to remix, transform, and build upon the work non-commercially, as long as the author is credited and the new creations are licensed under the identical terms.

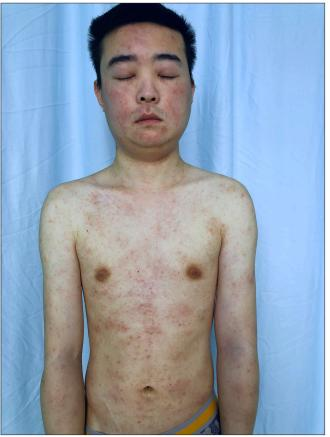

Figure 1a: Swelling of both eyelids and face. Oedematous dark erythema, papules, hyperpigmentation and crust were noted on the limbs and trunk

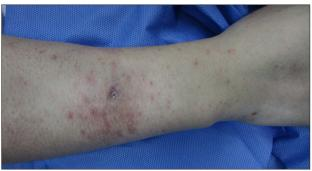

Figure 1b: Oedematous dark erythema, papules, hyperpigmentation and crust were noted on the right forearm

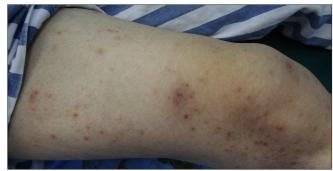

Figure 1c: Oedematous dark erythema, papules and crust were noted on the right thigh

GrB, and weakly positive for CD56. The Ki-67 proliferative index was approximately 10~20% [Figure 3 (a-f)]. Biopsy of the lymph node displayed proliferation of mediumsized lymphocytes, mainly infiltrating the paracortical area [Figure 4 (a-f)]. Immunophenotype analysis showed that the atypical lymphocytes were majority positive for CD3, CD30 and EBER1/2, partially positive for CD2, CD4, CD5, CD7 and TIA-1, minority positive for CD8, CD20 and GrB, weakly positive for CD56, but negative for CD79a and Epetein-Barr virus nuclear antigen (EBNA)2. The Ki-67 proliferative index was approximately 30~40%. T-cell receptor gene rearrangement of the three samples was negative. At the same time, the levels of EBV-associated antibodies were as follows: VCA (virus capsid aantigen)-IgA - 2.55 S/CO and EA-IgG >200 RU/mL. Upon performing a real-time quantitative polymerase chain reaction, 2.31×10<sup>4</sup> copies of EBV per mL of plasma were observed.

Patient was diagnosed to have chronic active EBV infection and treated with prednisolone. Four months later, he suffered from recurrent ileal bleeding and perforation. Whole-body positron emission tomography/computed tomography, biopsy and immunohistochemical of the ileum confirmed that the disease had transformed from previously inert chronic active EBV to lymphoma and he died five months after confirmation of chronic active EBV infection Figure 4 (a-f).

So far we found only two previous reports of chronic active EBV involving the skin and skeletal muscle mimicking dermatomyositis.<sup>2,3</sup> The principal manifestations of the patients were eyelid or facial swelling with EBER-positive T or natural killer (NK) cell infiltration in the muscles mimicking dermatomyositis. However, in our patient, the skin lesions were more varied, and the symptoms of muscle weakness and extensive muscle involvement were more obvious.

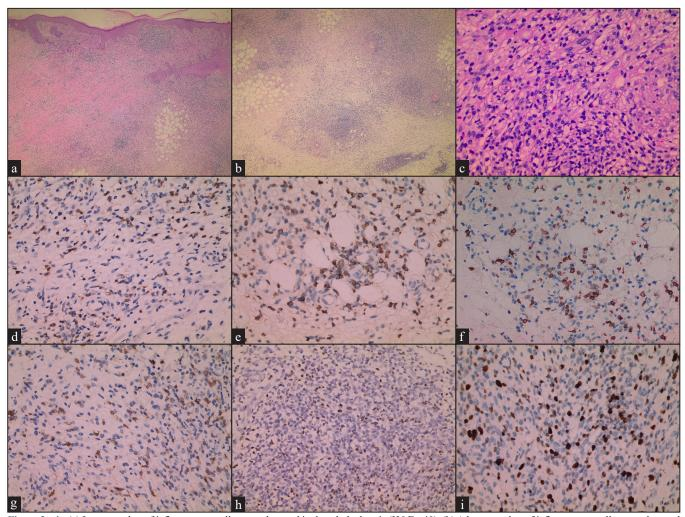

Figure 2a-i: (a) Large number of inflammatory cells were observed in the whole dermis (H&E,×40), (b) A large number of inflammatory cells were observed in the subcutaneous adipose layer (H&E,×40), (c) Some of the infiltrates were prominently composed of medium-sized atypical lymphocytes that had clear cytoplasm with irregularly shaped nuclei (H&E,×200), (d) CD2 positive (×200), (e) CD3 positive (×200), (f) CD5 positive (×200), (g) CD7 positive (×200), (h) EBER-positive (×200), (i) The Ki-67 proliferative index was approximately 20% (×200).

Because of the difference in the treatment to be given and the prognosis, it is crucial to distinguish chronic active EBV-related myositis from dermatomyositis. Chronic active EBV-related cutaneous manifestations are variable, including discrete ulcerated papules, papulo-vesicles and nodules, which heal with scarring and pit formation. Some patients also show hydroa vacciniforme - symptoms or hypersensitivity to mosquito bites. On the contrary, highly diagnostic skin lesions of dermatomyositis are heliotrope rash, Gottron's papules and Gottron's sign.<sup>4</sup>

Laboratory test also provides certain clues. Elevated levels of anti-EA-IgG antibody and anti-VCA-IgA antibody contributed to determine EBV infection in our case. More importantly, the EBV DNA load in the peripheral blood by polymerase chain reaction is more than the cut-off value of 10<sup>2.5</sup>copies/µg DNA, which is a diagnostic criterion of chronic active EBV.¹ Besides, it is important and useful to identify EBER1/2 in pathological tissue specimens.

Research has shown that immunosuppressive therapy, including corticosteroids, cyclosporine and azathioprine, may transiently relieve symptoms in some patients but cannot stop the progression of the disease.<sup>5</sup> However, most patients with dermatomyositis show a relatively good response to corticosteroids. Therefore, when an atypical rash associated with muscle involvement shows a relatively poor response to corticosteroids, chronic active EBV-associated myositis should be suspected.

Usually, the difference in the clinical picture, laboratory findings and treatment response to corticosteroids may help in distinguishing between dermatomyositis and chronic active EBV-associated myositis. But when chronic active EBV progresses to lymphoma, dermatomyositis-like presentation, chronic active EBV and lymphoma may occur in succession or simultaneously in our case, thereby hindering a complete distinction. Dermatomyositis is the most frequent paraneoplastic syndrome involving muscle in patients with

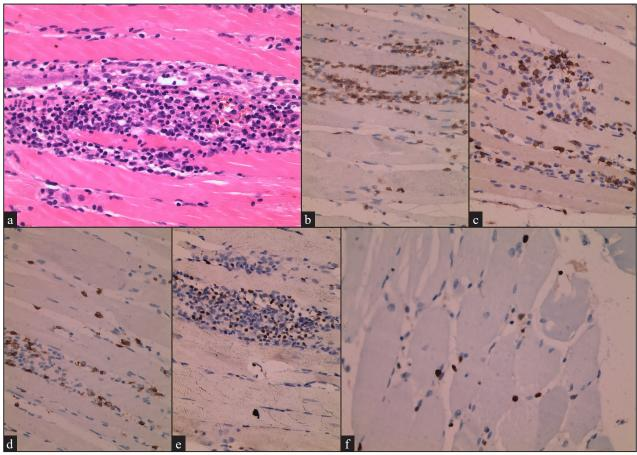

**Figure 3a–f:** (a) A large number of medium-sized atypical lymphocytes with irregularly shaped infiltrated muscle fibre (H&E,×400), (b) CD3 positive (×400), (c) CD5 positive (×400), (d) CD8 positive (×400), (e) EBER-positive (×400), (f) The Ki-67 proliferative index was approximately 20% (×400).

lymphoma. Thus, it is necessary to use whole-body positron emission tomography/computed tomography to search for potential tumours in these patients.

In conclusion, we reported a rare case of chronic active EBV infection mimicking dermatomyositis.

### Acknowledgement

We acknowledge the patient's family members for their cooperation and support during the publication of this manuscript.

### Declaration of patient consent

The authors certify that they have obtained all appropriate patient consent.

# Financial support and sponsorship Nil.

### **Conflict of interest**

There are no conflicts of interest.

# Dan Du, Xiaoxue Li, Lian Wang, Dan Hao, Wei Yan, Lin Wang

Department of Dermatology, West China Hospital, Sichuan University, Chengdu, China.

### Corresponding author:

A.P., Wei Yan,
Department of Dermatology, West China Hospital,
Sichuan University,
Chengdu, China.
yanweihappyhappy@163.com

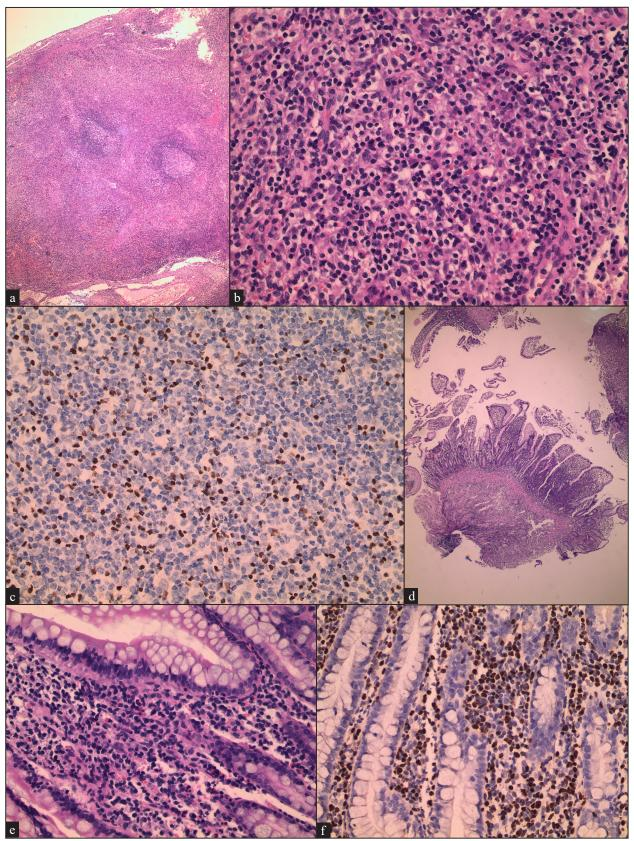

Figure 4a–f: (a) A large number of lymphocytes infiltrated the paracortical area of lymph node (H&E,×40), (b) A large number of medium-sized atypical lymphocytes with irregularly shaped infiltrated the paracortical area of lymph node (H&E,×100), (c) EBER-positive (×200), (d) A large number of lymphocytes infiltrated the ileum (H&E,×40), (e) A large number of medium-sized atypical lymphocytes with irregularly shaped infiltrated the ileum (H&E,×400), (f) EBER-positive (×200).

### List of abbreviations

EBER: Epstein-Barr virus-encoded RNA

CD: Cluster of differentiation TIA: T-cell intracellular antigen

GrB: Granzyme B

EBNA: Epstein-Barr virus nuclear antigen VCA: Epstein-Barr virus capsid antigen

### References

 Quintanilla-Martinez L, Ko YH, Kimura H, et al. EBV-positive T-cell and NK-cell lymphoproliferative diseases of childhood. In: Swerdlow SH, Campo E, Harris NL, et al., editors. WHO Classification of Tumours of Haematopoietic and Lymphoid Tissues. Revised 4th ed. Lyon: IARC, 2017; 355–363.

- Shirasaki F, Taniuchi K, Matsushita T, Hamaguhi Y, Takata M, Takehara K. Epstein-Barr virus-associated T-cell lymphoma: A case of eyelid swelling and intramuscular infiltration mimicking dermatomyositis. Br J Dermatol 2002;147: 1244–8.
- Maya H, Joelle M, Mona N, Samer G. Atypical hydroa vacciniforme mimicking dermatomyositis: A case report in a Lebanese girl. JAAD Case Rep 2015;1:63-5.
- Mainetti C, Terziroli Beretta-Piccoli B, Selmi C. Cutaneous manifestations of dermatomyositis: A comprehensive review. Clin Rev Allergy Immunol 2017;53:337–56.
- Kimura H, Ito Y, Kawabe S, et al. EBV-associated T/NK-cell lymphoproliferative diseases in nonimmunocompromised hosts: Prospective analysis of 108 cases. Blood 2012;119:673–86.

# Candidal granuloma in a renal allograft recipient

Sir,

The incidence of candidiasis has increased considerably over the past four decades with the surge of HIV/AIDS, diabetes, cancer and frequent use of chemotherapeutic agents, broad-spectrum antibiotics, steroids, immunosuppressive medications and indwelling medical devices. Although Candida albicans is historically the most prevalent species causing human candidiasis, non-albicans Candida species such as Candida glabrata, Candida tropicalis and Candida parapsilosis are being increasingly identified globally. This is attributed to the advances in diagnostics and availability of molecular identification techniques. Candidal granuloma is an uncommon presentation of candidal infection, and here we report such a case caused by Candida parapsilosis.

A 58-year-old male presented with a slowly enlarging warty growth over the upper lip for 1 month. Examination revealed a solitary verrucous plaque of size 3x4 cm located over the right lateral aspect of the upper lip at the mucocutaneous junction extending into the mucosa [Figures 1 and 2]. The clinical differentials included verrucous squamous cell carcinoma, cutaneous tuberculosis and deep fungal infections like chromoblastomycosis and blastomycosis. The patient had undergone renal transplant for diabetic nephropathy four years ago and was currently receiving 5mg/d of oral prednisolone and 250 mcg/d of oral tacrolimus. All routine laboratory investigations were normal except for elevated serum creatinine (2 mg/dl) and HbA1c (9%). Serology for the human immunodeficiency virus was non-reactive.

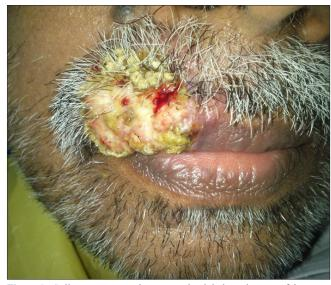

Figure 1: Solitary verrucous plaque over the right lateral aspect of the upper lip extending into the mucosa

A potassium hydroxide mount from a scraping of the skin lesion did not show any fungal spores or hyphae.

Histopathological examination of the growth revealed epithelioid cell granulomas with Langhans type giant cells admixed with inflammatory infiltrate in the dermis, suggestive of an infective granuloma [Figures 3 and 4]. Acid-fast staining was negative for organisms; however,

How to cite this article: Anjaneyan G, Gowda V, Kumar A, Eapen M. Candidal granuloma in a renal allograft recipient. Indian J Dermatol Venereol Leprol 2023;89:99-102.

Received: July, 2021 Accepted: May, 2022 EPub Ahead of Print: September, 2022 Published: January, 2023

**DOI**: 10.25259/IJDVL\_760\_2021 **PMID**: 36331858

This is an open-access article distributed under the terms of the Creative Commons Attribution-Non Commercial-Share Alike 4.0 License, which allows others to remix, transform, and build upon the work non-commercially, as long as the author is credited and the new creations are licensed under the identical terms.