## Are Q-switched lasers for Nevus of Ota really effective in pigmented skin?

Sir,

We read with interest the study of Kar *et al.*,<sup>[1]</sup> but we would like to put in to perspective the optimistic outcome reported in view of the published data<sup>[2-11]</sup> [Table 1, Figure 1] and our findings [Figure 2]. Our results with Q-switched Nd:YAG are not as heartening, as the majority of the patients have <25% response [Figure 2]. There are three issues that need to be addressed in relation to the role of pigment-specific lasers in Nevus of Ota. First is the method of assessment, which should ideally be objective<sup>[2,5,7]</sup> in nature [Table 1]. The quartile scoring

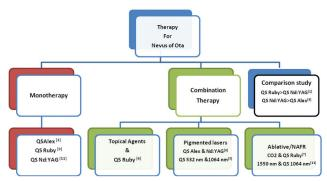

Figure 1: An overview of the spectrum of laser modalities for Nevus of Ota

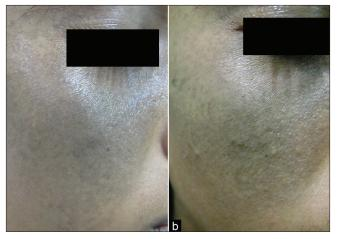

Figure 2: (a, b): Pre- and post-Qsw Nd:YAG laser sitting with <25% improvement after 10 sittings

is highly subjective in nature, and the results can vary depending on the observer.<sup>[1,4]</sup> The statistical analysis in Table 1 of the study,<sup>[1]</sup> where a marked difference has been noted, should have probably used the Pearsons coefficient of correlation. The basic premise was an attempt to correlate the difference in the improvement versus the number of sittings, which is a basic percept for the tests of correlation. It would have been better if the cases of bilateral nevus were excluded from the analysis, as they have a universally poor result.<sup>[2,3,5-11]</sup> Moreover, in the methods, the goal was to continue sittings till complete improvement or 15 sittings, but 36 out of 50 patients did not achieve this goal. If we accept the conclusion that >10 sittings are better and also that no added benefit was achieved beyond 12 sittings, it is difficult to comprehend that a marked difference in response was seen within two sittings (12 versus 10). The second issue is in relation to the predictors of response, which, apart from the number of sittings, should have included the site, depth and color of the lesion.<sup>[9]</sup> The most practical seems to be the color, and Ueda et al.,<sup>[9]</sup> found that brown-violet/ violet-blue lesions are more responsive than bluegreen lesions, which has not been highlighted by the authors.<sup>[1]</sup> Probably the most important parameter is the onset of improvement, which has been shown to start much earlier (three to four sittings)<sup>[10]</sup> in type1/2 skin, and this crucial fact has not been mentioned in the present study.<sup>[1]</sup> As all the lasers studied [Table 1, Figure 1] are certified (US FDA, CE and/or ISO), the parameters and output are not markedly different. Thus, it is unlikely that the difference is because of the laser used rather than the skin color studied.

The results in pigmented skin are not as good as in the western skin, in terms of number of sittings and percentage of improvement [Table 1, Figure 1], as the inherent pigmentation in the epidermis interferes with the laser beam before it targets the nevus cells. The statement that "the results in Type 4–5 skin are better than type 1–3 skin"<sup>[1]</sup> is not borne in respect to the published evidence.<sup>[2,3,5-11]</sup> Paradoxically, Kar *et al.*,<sup>[1]</sup> further state in the conclusion that the results are not good in the Indian skin type and then reiterate that it is an effective modality. Kar *et al.*, showed that four out of 50 cases showed >75% improvement after 10 sittings, and our abysmal results (25% response, 10 sittings; Figure 2) contrasts with studies

Study	Patient/laser	Settings/design	Sessions	Assessment	Results
Kar <i>et al</i> . <sup>[1]</sup>	50 patients QS Nd:YAG	3.5-8.5 J/cm <sup>2</sup>	5-15	Subjective quartile scoring	>10 sessions produce better results 8% had near-total improvement
Chang <i>et al.</i> [2]*§	94 patients QS Ruby laser and a QS Nd:YAG laser	QS Ruby laser ( <i>n</i> =47) dose (7–10 J cm <sup>[2]</sup> ) Q-S Nd:YAG laser ( <i>n</i> =47) (1064 nm) dose (7–10 J cm <sup>[2]</sup> )	1-8	Derma Spectrometer assisted	Q-sw Ruby laser >Q-swNd:YAG laser
Liu et al. <sup>[3]</sup>	80 patients QS alexandrite laser	Dose (3.8-4.8 J/cm <sup>[2]</sup> )	5.2	Patient satisfaction by quartile score	93.9% improved Recurrence (0.8%)
Aurangabadkar <sup>[4]</sup>	50 QS Nd:YAG laser	Dose (3-3.5 J/cm <sup>[2]</sup> )	6	Physicians assessment	66% patients had >60% efficacy
Ee et al. <sup>¶§(5)</sup>	QS 532 nm (Nd:YAG) laser followed by the QS 1,064 nm laser	Standard doses were used QS-532 nm was used on the right cheek and QS 1064 nm was used on both cheeks	1	Mexameter assessment	Combination better than QS 1,064 nm
Momosawa <i>et al</i> . <sup>[6]</sup>	19 patients Topical depigmenting cream (5% HQ, 0.1 Tretinoin, 7% lactic acid) Q-sw Ruby	Topical bleaching cream f/b QS Ruby after 4–6 weeks	2–3	Patient satisfaction quartile score	Good to excellent clearing
Manuskiatti <sup>¶ş(7]</sup>	13 patients Scanned CO2 laser QS Ruby	Split-face study	1	Reduction in melanin index by <i>Mexameter</i> and subjective patient assessment	Combination significantly better thar QS Ruby alone
Chan <i>et al.</i> * <sup>[8]</sup>	40 patients QS Alex and QS 1064 nm Nd:YAG	Split-face study	3	Subjective VAS score	QS 1064 nm Nd:YAG laser appears to be more effective than QS alex
Ueda <i>et al</i> . <sup>[9]</sup>	151 patients Q-S ruby laser	Brown ( $n=22$ ), brown- violet ( $n=42$ ) violet-blue ( $n=81$ ) blue-green ( $n=6$ ) Dose (5 J/cm <sup>[2]</sup> )	Brown (3) Brown-violet (4) Violet/blue (4–5) Blue-green (6)	Subjective scores	Good to excellent
Kunachak et al. <sup>[10]</sup>	75 patients QS Nd:YAG laser	(8–10 J/cm <sup>2</sup> )	2–5	Subjective scores	100% clearance in 68/70 cases
Sardana	12 patients QS Nd:YAG laser (10 patients) CO <sub>2</sub> and 1064 (1 patient) 532 and 1064 (1 patient)	(8–10 J/cm <sup>2</sup> )	5–12	Subjective assessment	25% clearance in 10 patients
Sardana <sup>‡</sup>	Fractional-mode QSRL (TattoostarFRx)	(7.0–9.0 J/cm <sup>[2]</sup> )	>3	-	-

TStudies using combination modalities, \*Comparitive studies b/w lasers, <sup>s</sup>Objective analysis, \*Data provided by company (Asclepion, Jena, Germany)

where excellent response is seen in the majority of the patients in just two to five sittings.<sup>[3,6,9,10]</sup> This can be explained by the lack of competing pigment in other skin types.<sup>[3,6,9,10]</sup> Although comparative data [Figure 1] between the different Q-switched lasers have variable results, one notable fact that emerges is an attempt<sup>[2,5-8,10,11]</sup> to remove the epidermal pigment with combination modalities. The notable examples include the combination of QS 532-nm Nd:YAG laser with QS 1,064-nm Nd:YAG laser<sup>[5]</sup> and the use of an ablative laser followed by the QS ruby laser. We tried both these combinations [Table 1] without satisfactory results. The enlisted combination studies<sup>[2,5-8,10,11]</sup> that are primarily in skin types 1, 2 and 3 are a pointer to the tacit acceptance that QS Nd:YAG is by itself not a highly effective modality for dermal melanocytosis. In fact, the use of fractional lasers is yet another addition in the therapy,<sup>[11]</sup> with the fractional Q-switched ruby laser being the latest technology with a potential use in pigmented lesions<sup>[12]</sup> [Figure 1, Table 1]. The litany of studies and the use of combination lasers, [5,6,7,8,11] even in type 1/2skin, who have a better response than our skin types, points to the lack of an effective tool for amelioration of dermal melanocytosis. We should also remember that subjective quartile scoring is not the crucible by which patients judge the results especially when they have to pay for the modality. We can offer at best a modality that is probably safe and can provide reasonable improvement in our skin type. When this is at a no-cost, as it is in ours and probably the authors institution, it may not be an issue, but when monetary considerations are at play, it might not be preferred by the patient. The issue of recurrence notwithstanding (0.9-5% at 3-4 years), probably the best available laser is QS ruby laser<sup>[2]</sup> [Figure 1]. The recent use of fractional ruby laser (Ascepelion, Germany), is a tacit admission that we are yet to discover an "effective laser" intervention with "objective" improvement for Nevus of Ota in Indian skin. The patient, especially in pigmented skin, should be given a realistic end point to avoid disappointment with the present Q switched lasers technology. Also, an objective parameter of assessment of response will go a long way in evidence-based analysis of data than the subjective "quartile" system of improvement.

Kabir Sardana, Shikha Chugh, Vijay Garg

Department of Dermatology, Maulana Azad Medical College, Delhi, India

> Address for correspondence: Dr. Kabir Sardana, 466, Sector 28, UP - 201 303, Noida, India. E-mail: kabiriijdvl@gmail.com

Access this article online			
Quick Response Code:	Website:		
<b>ET %43%2</b> (ET	www.ijdvl.com		
1002-000-00	DOI:		
	10.4103/0378-6323.93639		
国际数据数			

## REFERENCES

- Kar HK, Gupta L. 1064 nm Q switched Nd:YAG laser treatment of nevus of Ota: An Indian open label prospective study of 50 patients. Indian J Dermatol Venereol Leprol 2011;77:565-70.
- Chang CJ, Kou CS. Comparing the effectiveness of Q-switched Ruby laser treatment with that of Q-switched Nd:YAG laser for oculodermal melanosis (Nevus of Ota). J Plast Reconstr Aesthet Surg 2011;64:339-45.
- 3. Liu J, Ma YP, Ma XG, Chen JZ, Sun Y, Xu HH, et al. A retrospective

- 4. Aurangabadkar S. QYAG5 Q-switched Nd:YAG laser treatment of nevus of ota: An Indian study of 50 patients. J Cutan Aesthet Surg 2008;1:80-4.
- 5. Ee HL, Goh CL, Khoo LS, Chan ES, Ang P. Treatment of acquired bilateral nevus of ota-like macules (Hori's nevus) with a combination of the 532 nm Q-Switched Nd:YAG laser followed by the 1,064 nm Q-switched Nd:YAG is more effective: Prospective study. Dermatol Surg 2006;32:34-40.
- 6. Momosawa A, Yoshimura K, Uchida G, Sato K, Aiba E, Matsumoto D, *et al.* Combined therapy using Q-switched ruby laser and bleaching treatment with tretinoin and hydroquinone for acquired dermal melanocytosis. Dermatol Surg 2003;29:1001-7.
- Manuskiatti W, Sivayathorn A, Leelaudomlipi P, Fitzpatrick RE. Treatment of acquired bilateral nevus of Ota-like macules (Hori's nevus) using a combination of scanned carbon dioxide laser followed by Q-switched ruby laser. J Am Acad Dermatol 2003;48:584-91.
- 8. Chan HH, Ying SY, Ho WS, Kono T, King WW. An *in vivo* trial comparing the clinical efficacy and complications of Q-switched 755 nm alexandrite and Q-switched 1064 nm Nd:YAG lasers in the treatment of nevus of Ota. Dermatol Surg 2000;26:919-22.
- Ueda S, Isoda M, Imayama S. Response of naevus of Ota to Q-switched ruby laser treatment according to lesion colour. Br J Dermatol 2000;142:77-83.
- Kunachak S, Leelaudomlipi P. Q-switched Nd:YAG laser treatment for acquired bilateral nevus of Ota-like maculae: A long-term follow-up. Lasers Surg Med 2000;26:476-9.
- 11. Moody MN, Landau JM, Vergilis-Kalner IJ, Goldberg LH, Marquez D, Friedman PM. 1,064-nm Q-switched neodymiumdoped yttrium aluminum garnet laser and 1,550-nm fractionated erbium-doped fiber laser for the treatment of nevus of ota in fitzpatrick skin type IV. Dermatol Surg 2011;37:1163-7.
- Jang WS, Lee CK, Kim BJ, Kim MN. Efficacy of 694-nm Q-switched ruby fractional laser treatment of melasma in female Korean patients. Dermatol Surg 2011;37:1133-40.