

Periumbilical perforating pseudoxanthoma elasticum

Emek Kocatürk, Mukaddes Kavala, Ilkin Zindanci, Melek Koç

Goztepe Training and Research Hospital, Department of Dermatology, Istanbul, Turkey

Address for correspondence:

Dr. Emek Kocatürk, Göztepe Eğitim Hastanesi Dermatoloji Kliniği Kadıköy/Istanbul, Turkey. E-mail: emekozgur@yahoo.com

DOI: 10.4103/0378-6323.51246

PMID: 19439905

ABSTRACT

A 58-year-old, gravida 6, obese woman presented with a pruritic yellowish plaque around the umbilicus, which first appeared about 3 years ago. She also had flat yellow papules on the axilla and neck. After a burn from a heating device, a few perforating papules and a violaceous hue occurred on the plaque. Histological examination revealed pathological elastic fibers with a keratotic plug and perforation in the deep dermis, which was consistent with perforating pseudoxanthoma elasticum. This case indicates that perforating pseudoxanthoma elasticum, a variant of hereditary pseudoxanthoma elasticum may perforate due to mechanical factors.

Key words: Localized pseudoxanthoma elasticum, Perforating calcific elastosis, Periumbilical perforating pseudoxhantoma elasticum

INTRODUCTION

Periumbilical perforating pseudoxanthoma elasticum (PPPXE) usually presents with well-demarcated, hyperpigmented, periumbilical plaques with keratotic papules at the periphery. The histopathology reveals morphologically altered and calcified elastic fibers throughout the dermis that are extruded to the skin by transepidermal elimination. The case reported indicates that perforating pseudoxanthoma elasticum, a variant of hereditary pseudoxanthoma elasticum may perforate due to mechanical factors.

CASE REPORT

A 58-year-old, gravida 6, obese woman presented with a pruritic plaque on the abdomen. She recognized yellowish flat papules around the umbilicus about 3 years ago. After a burn resulting from a direct contact with a heating device, a few keratotic papules and a violaceous hue occurred on the plaque. Her medical history was notable for hypertension, gastritis, osteoporosis, and hepatitis C infection. Hepatitis C was diagnosed four years ago and was treated with interferon α -2b for nine months. Her family history was unremarkable. On examination, a reticulated plaque with keratotic papules on the umbilicus and flat yellowish papules on the neck and axillary folds were noted [Figure 1]. Results of routine laboratory

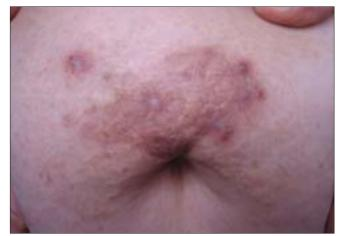

Figure 1: A reticulated yellowish-white plaque on the umblicus with keratotic papules at the periphery

tests were normal, except for those of SGOT 100 U/L (0-31), SGPT 50 U/L (0-31), phosphate 4.6 mg/dL (2.5-4.2) and anti-HCV positivity. Abdominal ultrasonography, echocardiography, and fundus angiography were found to be normal. Two punch biopsy specimens were taken; one from the yellowish flat papules and one from the keratotic papules. The former showed curled and granular elastic fibers consistent with pseudoxanthoma elasticum and the latter showed pathological elastic fibers with a keratotic plug and perforation in the deep dermis that was consistent with perforating pseudoxanthoma elasticum. Staining of the two specimens with orcein revealed curled and

How to cite this article: Kocatürk E, Kavala M, Zindanci I, Koç M. Periumbilical perforating pseudoxanthoma elasticum. Indian J Dermatol Venereol Leprol 2009;75:329.

Received: August, 2008. Accepted: September, 2008. Source of Support: Nil. Conflict of Interest: None declared.

granular elastic fibers and staining with von Kossa revealed the rich calcium component of the fibers [Figures 2 and 3]. A trial of therapy with topical steroids and topical retinoic acids yielded no benefits.

DISCUSSION

Formerly known as PXE coexisting with elastosis perforans serpiginosa (EPS), PPPXE is redescribed by Lund and Gilbert as a distinct entity. They analyzed seven cases and found a coexistence of PXE and EPS in only one case. While in EPS the abnormal elastic fibers are located superficially and are unmineralized, in PPPXE elastic fibers are fragmented, clumped and calcified, which are located in the mid and lower dermis. The term PPPXE was first proposed by Hicks *et al.*, in 1979. Later, Neldner and Martinez-Hernandez proposed the term "localized acquired cutaneous pseudoxanthoma elasticum," as they believed the process was "acquired" and was lacking "systemic involvement". [4]

The classification of PPPXE is still controversial. In some cases, it occurs as a localized lesion without systemic involvement of hereditary PXE; typical patient is a multiparous, obese, middle aged, black woman with multiple abdominal surgery or trauma. That is why some authors suggest that it is an acquired localized form seperated from hereditary PXE.^[3,5,6] Other cases are reported to have angioid streaks and flexural lesions that are suggestive of hereditary systemic PXE.^[2,7,8] Several patients had accompanying hypertension and diabetes;^[2-4,6,7,9-12] it is well known that cardiovascular involvement of PXE may lead to renovascular hypertension, and diabetes may also be associated with PXE.^[9] These findings

Figure 2: Elastic fibers, invagination and perforation in the middle dermis consisting of a keratotic plug (H and E, x10)

brought the idea of an opposing theory that suggests PPPXE as a limited cutaneous manifestation of hereditary PXE in which transepidermal elimination occurs secondarily. Besides these, according to the major and minor criteria for the definition of PXE defined in a consensus conference in 1994, the term "perforating calcific elastosis (PCE) was suggested for cases presenting in obese and multiparous women to emphasize the lack of systemic symptoms. Finally, Sapadin *et al.*, considered PPPXE as a nosologic bridge between the pure acquired form and the pure inherited form.

We found 23 cases in the literature. Of these, 12 were African-American (54%), 17 were multiparous (72%), 14 had hypertension (63%) and 4 had chronic renal failure (18%). [1,5,6,9,12] Moreover, with regard to the available literature, 4 of them had flexural lesions (18%), whereas 5 had angioid streaks (only 2 of them confirmed with fundus angiography) (22%). [2,7,8] The repeated trauma of pregnancy, obesity and/or abdominal surgery may result in elastic fiber degeneration in these patients. [6] The presence of PPPXE in patients with chronic renal failure who had an abnormal phosphate-calcium metabolism, also suggested that as in tumoral calcinosis the calcium deposition in the skin may lead to transepidermal elimination. [1,6,7]

Our patient had hypertension and flexural lesions suggesting a systemic involvement of PXE. We believe that perforation of these lesions occurred secondarily. She had an unexplained hyperphosphatemia—without chronic renal failure parathyroid gland disease—and had a history of burn trauma on the site of the lesions. One of these factors or all of these together might have led to transepidermal elimination.

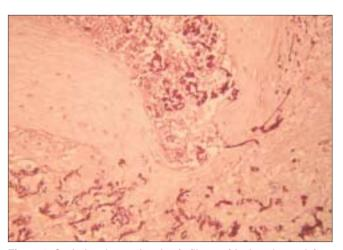

Figure 3: Curled and granular elastic fibers with abundant calcium deposits (Orcein x40)

In conclusion, we believe that PPPXE is a variant of hereditary PXE. Remembering that mild forms of hereditary PXE exist, cases that were referred to as acquired localized form may be mild variants of hereditary PXE. If perforation occurs in a PXE plaque, considering the nature of perforating disorders, in the absence of a mechanical cause such as multiparity, multiple surgery or trauma, one must search for possible metabolic abnormalities such as chronic renal failure or parathyroid diseases.

REFERENCES

- Sapadin AN, Lebwohl MG, Teich SA, Phelps RG, Di Costanzo D, Cohen SRl. Periumbilical pseudoxanthoma elasticum associated with chronic renal failure and angioid streaks: Apparent regression with hemodialysis. J Am Acad Dermatol 1998;39:338-44.
- Lund HZ, Gilbert CF. Perforating pseudoxanthoma elasticum: Its distinction from elastosis perforans serpiginosa. Arch Pathol Lab Med 1976;100:544-6.
- Hicks J, Carpenter CL Jr, Reed RJ. Periumbilical perforating pseudoxanthoma elasticum. Arch Dermatol 1979;115:300-3.

- Neldner KH, Martinez-Hernandez A. Localized acquired cutaneous pseudoxanthoma elasticum. J Am Acad Dermatol 1992;26:642-4.
- Somasundaram V, Premalatha S, Rao NR, Abdul Razack EM, Zahra A. Periumbilical perforating pseudoxanthoma elasticum. Int J Dermatol 1987;26:536-7.
- Toporcer MB, Kantor GR. Periumbilical hyperpigmented plaque: Periumbilical perforating pseudoxanthoma elasticum (PPPXE). Arch Dermatol 1990;126:1639,1642.
- Nickoloff BJ, Noodleman FR, Abel EA. Perforating pseudoxanthoma elasticum associated with chronic renal failure and hemodialysis. Arch Dermatol 1985;121:1321-2.
- Goldstein BG, Lesher JL Jr. Periumbilical pseudoxanthoma elasticum with systemic manifestations. South Med J 1991;84:788-9.
- Kazakis AM, Parish WR. Periumbilical perforating pseudoxanthoma elasticum. J Am Acad Dermatol 1988;19:384-8.
- Premalatha S, Yesudian P, Thambiah AS. Periumbilical pseudoxanthoma elasticum with transepidermal elimination. Int J Dermatol 1982;21:604-5.
- 11. Muralidhar S. Periumbilical perforating pseudoxanthoma elasticum. Indian J Dermatol Venereol Leprol 1994;60:51-3
- Veeranna S; Kushalappa, Betkerur J, Savitha. Periumbilical keratotic papules. Indian J Dermatol Venereol Leprol 2006;72:178.
- Lopes LC, Lobo L, Bajanca R. Perforating calcific elastosis. J Eur Acad Dermatol Venereol 2003;17:206-7.