

Giant periungual and subungual fibromas (Koenen's tumor) of tuberous sclerosis complex



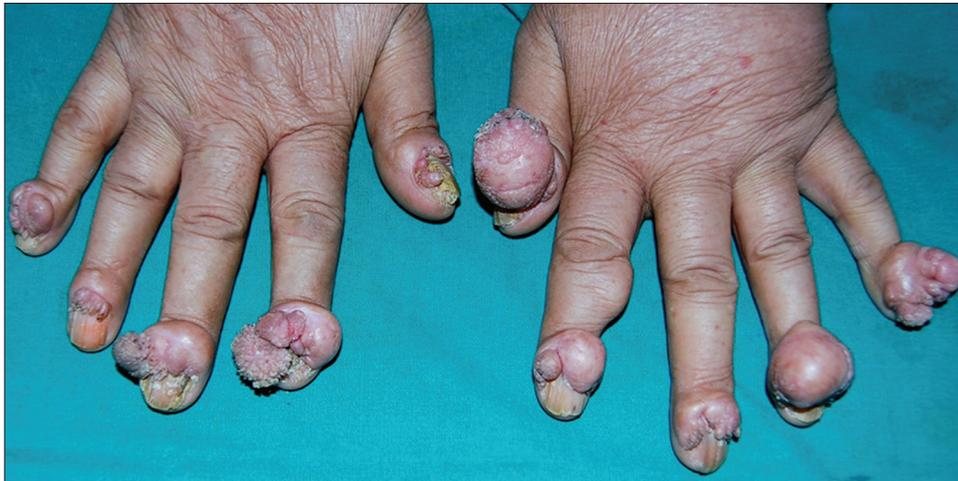

Figure 1: Lobulated tumors and nodules, some of them smooth surfaced and some showing filiform projections involving the proximal and lateral nail folds of all fingers



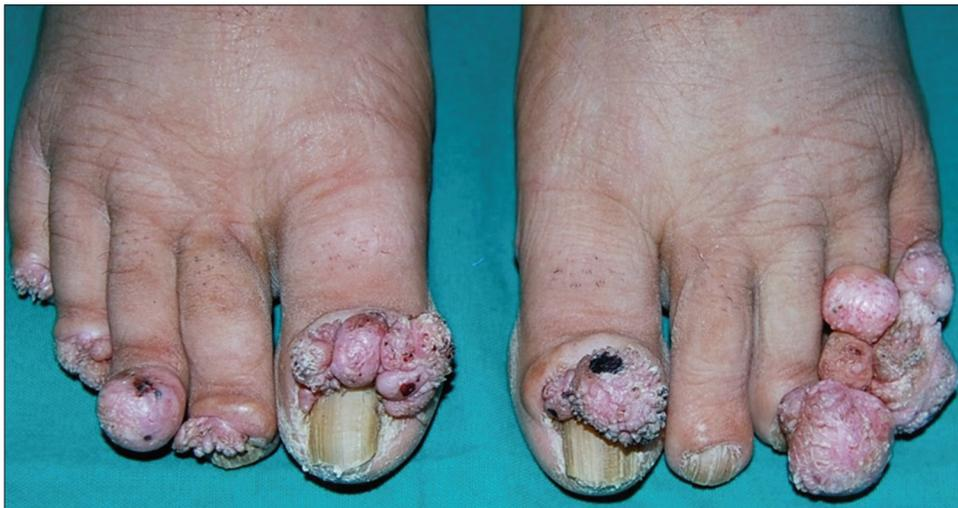

Figure 2: Lobulated tumors and nodules showing minute filiform projections involving proximal and lateral nail folds of all toes, except second left toe

How to cite this article: Reddy IS, Somani VK. Giant periungual and subungual fibromas (Koenen's tumor) of tuberous sclerosis complex. *Indian J Dermatol Venereol Leprol* 2023;89:290–1.

Received: September, 2020 **Accepted:** January, 2021 **Published:** March, 2023

DOI: 10.25259/IJDVL_1194_20 **PMID:** 34114422

This is an open-access article distributed under the terms of the Creative Commons Attribution-Non Commercial-Share Alike 4.0 License, which allows others to remix, tweak, and build upon the work non-commercially, as long as the author is credited and the new creations are licensed under the identical terms.

A 60-year-old female presented with multiple, asymptomatic papules, nodules, and tumors over the proximal and lateral nail folds and adjoining areas of the toes and fingers since 10–12 years of age. All the fingers and toes except the left second toe showed the lesions [Figures 1 and 2]. The size of the papulonodular lesions and tumors varied between few millimeters and 1–3 cm. Some of the tumors were smooth surfaced and many of them were lobulated and showed minute filiform projections on the surface. She denied a history of seizures and her mental status appeared normal. Physical examination showed multiple, skin colored papules over the nose and nasolabial area. An ill-defined indurated plaque of 15 cm × 10 cm was observed over the right lower back.

The unusual and strikingly large, lobulated periungual fibromas involving almost all the fingers and toes, along with typical angiofibromas of the face and Shagreen patch over the right lower back favored the clinical diagnosis of tuberous sclerosis complex.

The patient refused biopsy of the lesions over the toes and fingers.

Declaration of patient consent

The authors certify that they have obtained all appropriate patient consent.

Financial support and sponsorship

Nil

Conflict of interest

There is no conflict of interest.

Indukooru Subrayalu Reddy, Vijay Kumar Somani¹

Department of Dermatology, Apollo Hospital, ¹Dermatrendz, Himayat Nagar, Hyderabad, Telangana, India

Corresponding author:

Dr. Indukooru Subrayalu Reddy,
Department of Dermatology, Apollo Hospital,
Hyderabad, Telangana, India.
drreddyis@gmail.com