Music box spine keratoderma

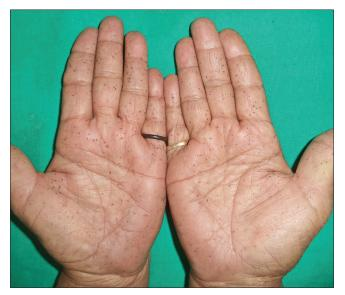

Figure 1a: Multiple, small 1-2 mm, discrete keratotic papules present over palmar surfaces of both hands



Figure 1b: Closer view of the lesions showing brownish colored spiky projections present over palmar surface of hand

A 60-year-old healthy female presented with gradually increasing, spiky projections on both palms for 5 years. On examination, multiple, discrete, firmly adherent, keratotic papules of the size 1–2 mm were noted over both the palms [Figure 1a and b]. Rest of the cutaneous and systemic examination was unremarkable. Wet contact dermoscopy showed normal skin markings with brownish, keratotic, ovoid projections [Figure 1c]. Complete hemogram, lipid profile, chest roentgenogram, and abdominal ultrasound were normal. Histopathology of the 3 mm punch skin biopsy showed a sharply defined column of parakeratotic cells with underlying hypogranulosis; other layers of the skin were unremarkable. A diagnosis of spiny keratoderma or "music box spine keratoderma" was made. She was treated with urea and salicylic acid formulation which led to slight improvement. Patient is under follow up to look for development of any systemic diseases or malignancy.

Declaration of patient consent

The authors certify that they have obtained all appropriate patient consent forms. In the form, the legal guardian has given his consent for images and other clinical information to be reported in the journal. The guardian understands that name and initial will not be published and due efforts will be made to conceal patient identity, but anonymity cannot be guaranteed.

Financial support and sponsorship Nil.

Conflicts of interest

There are no conflicts of interest.

Access this article online	
Quick Response Code:	Website: www.ijdvl.com
	DOI: 10.4103/ijdvl.IJDVL_178_17

This is an open access article distributed under the terms of the Creative Commons Attribution-NonCommercial-ShareAlike 3.0 License, which allows others to remix, tweak, and build upon the work non-commercially, as long as the author is credited and the new creations are licensed under the identical terms.

For reprints contact: reprints@medknow.com

How to cite this article: Arif T, Adil M, Rehman S. Music box spine keratoderma. Indian J Dermatol Venereol Leprol 2018;84:182-3. Received: April, 2017. Accepted: July, 2017.

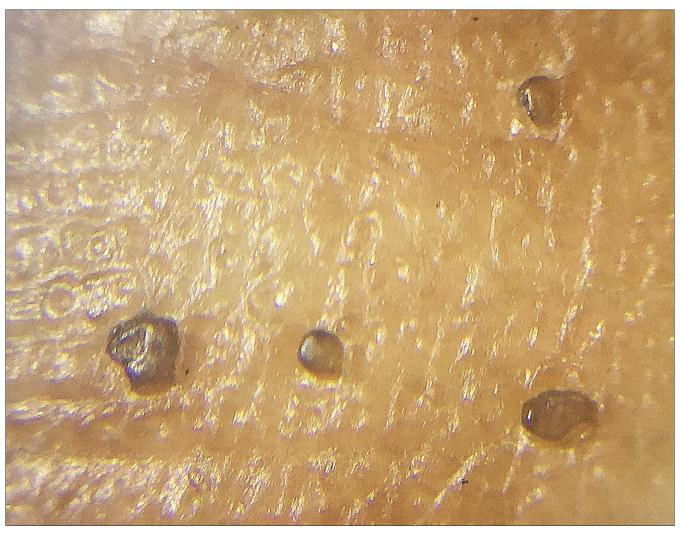

Figure 1c: Dermoscopy showing brownish, shiny, translucent keratotic papules. Note the normal skin markings and sweat gland openings

Tasleem Arif, Mohammad Adil, Suhailur Rehman¹

Departments of Dermatology and ¹Pathology, Jawaharlal Nehru Medical College, Aligarh Muslim University, Aligarh, Uttar Pradesh, India

Correspondence: Dr. Tasleem Arif, New Colony Soura Srinagar Near Water Supply Control Room, Kashmir, India. E-mail: dr_tasleem_arif@yahoo.com