### Images in Clinical Practice

## **Brooke-Spiegler** syndrome

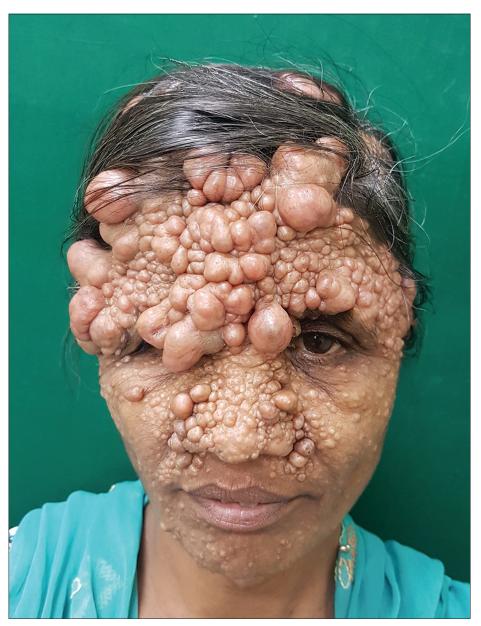

Figure 1: Multiple hairless, pinkish-red to skin coloured, dome-shaped, firm papules, nodules and tumoral lesions of varying sizes over scalp, forehead and face (predominantly over the nasolabial fold and nasal bridge)

How to cite this article: Neema S, Sandhu S, Radhakrishnan S. Brooke-Spiegler syndrome. Indian J Dermatol Venereol Leprol 2023;89:139-40.

Received: March, 2020 Accepted: June, 2020 EPub Ahead of Print: February, 2021 Published: January, 2023

DOI: 10.25259/IJDVL\_355\_20 PMID: 33666057

This is an open-access article distributed under the terms of the Creative Commons Attribution-Non Commercial-Share Alike 4.0 License, which allows others to remix, tweak, and build upon the work non-commercially, as long as the author is credited and the new creations are licensed under the identical terms.

#### Neema, et al.

A 42-year-old female presented with insidious onset and gradually progressive growths over the scalp and face since 8 years of age with similar complaints in the sibling. Cutaneous examination revealed multiple hairless, pinkish-red to skin coloured, dome-shaped, firm papules, nodules and tumoral lesions of varying sizes over scalp, forehead and face (predominantly over the nasolabial fold and nasal bridge) [Figure 1]. Histopathology of scalp lesion and facial papule were consistent with cylindroma and trichoepithelioma, respectively. Based on clinical features and histopathologic findings, a diagnosis of Brooke-Spiegler syndrome was made. Lesions that were mechanically hampering her vision were excised. Brooke-Spiegler syndrome is a rare autosomal dominant condition characterised by multiple skin tumours like spiradenoma, trichoepithelioma and cylindroma, most often found over head and neck. It is a disfiguring condition and associated with psychological disturbances.

#### Acknowledgement

We are thankful to Dr. B S Sunita, Reader, Department of Pathology, Armed Forces Medical College, Pune for her help in providing histopathological correlation with the clinical diagnosis.

#### Declaration of patient consent

The authors certify that they have obtained all appropriate patient consent.

# Financial support and sponsorship Nil.

#### **Conflicts of interest**

There are no conflicts of interest.

### Shekhar Neema, Sunmeet Sandhu, S. Radhakrishnan

Department of Dermatology, Armed Forces Medical College, Pune, Maharashtra, India

Corresponding author: Dr. Sunmeet Sandhu, Department of Dermatology, Armed Forces Medical College, Pune, Maharashtra, India. sunmeet.sandhu@gmail.com