A case of micro-melanoma and its dermoscopic features

Received: February, 2020 Accepted: July, 2020 Published: February 2021

DOI: 10.25259/IJDVL_183_20

PMID:

Sir,

A 45-year-old woman incidentally observed an asymptomatic small black papule on her left calf. She had no past history of melanoma. Physical examination revealed a small, round, black papule on her left calf, which was approximately 2.3 mm in diameter and symmetrical in shape [Figure 1a]. Also, several small brown naevi were seen scattered on the skin, with no obvious abnormality in shape or colour. There was no peripheral lymphadenopathy. Chest radiography and doppler sonography of the liver, bile ducts, pancreas and spleen revealed no anomalies. Dermoscopy (Heine Delta 20, Germany, non-polarized, ×20) of the papule on the calf revealed dark brown homogeneous pigmentation with pseudopods and abruptness of pigment patterns at the periphery, with structure asymmetry in one axis [Figure 1b]. This pigmentation had a starburst-like pattern. Histopathology revealed atypical melanocytes in the epidermis and hair root sheath [Figure 2a]. These melanocytes contained macronuclei and were hyperchromatic and heteromorphic in nature [Figure 2b]. Immunohistochemical staining revealed that neoplastic cells were positive for Melan A, S100 and HMB 45 [Figure 2c-e]. Based on these findings, a diagnosis of melanoma *in situ* was made.

Pigmented lesions are very common and mainly include melanocyte naevus, blue naevus, Spitz naevus, Reed naevus, pigmented basal cell carcinoma, seborrheic keratosis and melanoma. However, pigmented lesions are sometimes difficult to identify with the unaided eye, particularly when they are small. The acronyms 'ABCD' (asymmetry, border, colour, diameter) and 'ABCDE' (include 'evolving') were developed for melanoma screening. However, these criteria are not found suitable for pigmented lesions that are smaller than 5 mm in diameter. Some researchers have even suggested that pigmented lesions smaller than 5 mm cannot be considered as melanoma.¹ Thus these small pigmented lesions are easily misdiagnosed in clinical practice.

Public awareness of melanoma has increased in recent decades, and patients often seek medical advice when they notice a

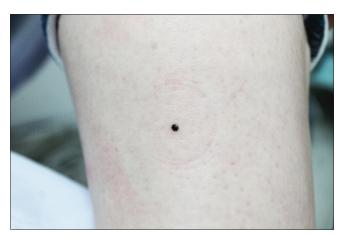

Figure 1a: Black papule on the left calf of maximum diameter 2.3mm

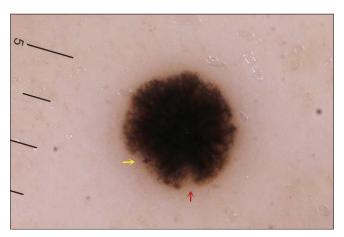

Figure 1b: Dermoscopy (Heine delta 20, nonpolarized, \times 20) showing dark brown homogeneous pigmentation with pseudopods (yellow arrow) and abruptness of pigment patterns (red arrow), with structure asymmetry in one axis

How to cite this article: Huang Y, Yang J, Bi M, Liu Z. A case of micro-melanoma and its dermoscopic features. Indian J Dermatol Venereol Leprol 2021;87:71-5.

This is an open-access article distributed under the terms of the Creative Commons Attribution-Non Commercial-Share Alike 4.0 License, which allows others to remix, tweak, and build upon the work non-commercially, as long as the author is credited and the new creations are licensed under the identical terms.

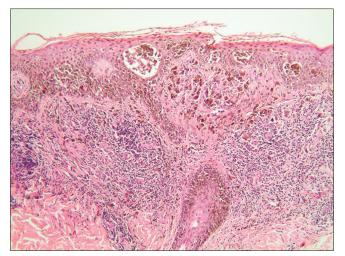

Figure 2a: Histopathology showing atypical melanocytes located in the epidermis and hair root sheath (H and E, $\times 100$)

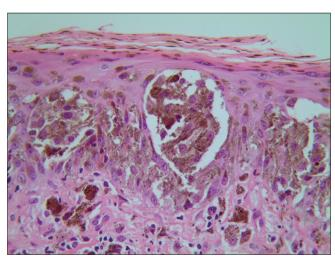

Figure 2b: Hyperchromatic and heteromorphic cells with a macronucleus in the epidermis (H and E, \times 400)

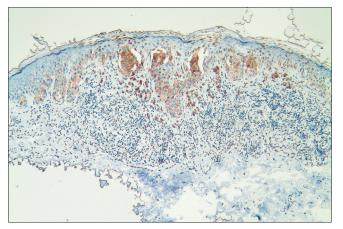

Figure 2c: Immunohistochemical staining with Melan A (×100)

new pigmented lesion. Therefore, more number of small melanomas have been diagnosed. In 2004, Bono *et al.* termed cutaneous melanomas with a maximum diameter of 3 mm as *micro-melanomas.*² The main subtypes of micro-melanomas are *in situ* (about one-third) and Clark level II. The average age of patients with micro-melanoma is nearly a decade younger than that of those with early melanoma, implying that micro-melanoma are usually detected.² Early identification of micro-melanoma may greatly reduce patient mortality rate.

The typical lesion of micro-melanoma is a black macule with well-defined borders which may be symmetric or asymmetric.² Micro-melanoma often presents as an important diagnostic challenge to the dermatologist. Dermoscopy appears to be an important aid to the diagnosis of micro-melanoma. Meta-analyses revealed that dermoscopy increases the diagnostic sensitivity of melanoma up to 25%, in comparison with the unaided eye.³ The dermoscopic features of nodular pigmented melanoma are typified by structureless blue pigmentation, predominant peripheral vessels and areas of pink and black colour.⁴ Chaos (i.e., asymmetry of structure

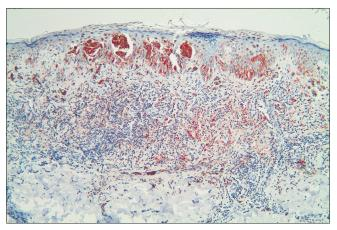

Figure 2d: Immunohistochemical staining with S100 (×100)

or colour) can be found in almost all algorithms, comprising asymmetry, irregular blotch, bizarre pattern or an atypical network.⁵ However, chaos is not 100% specific or sensitive for melanoma. A small portion of nodular melanomas (5.8%) are not chaotic in either structure or colour. With the wide use of dermoscopy, an increasing number of patients with micro-melanoma have been identified. To the best of our knowledge, a total of 23 cases of micro-melanoma identified via dermoscopy imaging have been reported to date [Table 1], and the smallest melanoma identified with dermoscopic images was 1.5 mm in diameter.6 Pseudopods, radial streaming and irregular network were the mainly observed dermoscopic features (in more than a quarter of patients). The frequency of pseudopods (11/24), radial streaming (7/24), and irregular network (6/24) in micro-melanoma had no significant statistical differences ($\chi^2 = 1.27$, P = 0.53). In addition, no significant difference was observed in these dermoscopic features between micro-melanomas in situ and invasive melanomas.

The presence of chaos had a higher sensitivity for the detection of melanoma, as observed in six of the seven described patients.

				Table	1: Dermos	scopic featur	es of the mi	cro-melanomé	as repo	Table 1: Dermoscopic features of the micro-melanomas reported in the literature		
Number	Diameter Color (mm)	r Color	Type	Clark E level	Blue-grey I veil	Pseudopods	Radial streaming	Irregular blasck dots	Red dots	Irregular Other network	Chaos	References
	ю	Black	In situ	п		~		~			Not mentioned	Bono A, et al. Micro-melanoma
2	3	Black	In situ	Ι		7					Not mentioned	detection. A clinical study on
3	3	Black	In situ	Ι	~					~	Not mentioned	22 cases of melanoma with a diameter equal to or less than 3
4	3	Black-tan	In situ	Ι			~			~	Not mentioned	mm. Tumori 2004;90:128-31.
5	3	Tan-whitish	In situ	I					?		Not mentioned	×.
9	2	Black	Invasive	Π		7					Not mentioned	
7	ю	Black-grey	Invasive	Π		7					Not mentioned	
8	3	Black	Invasive	Π			~				Not mentioned	
6	3	Black	Invasive	Π		7	~				Not mentioned	
10	Э	Black	Invasive	Π			~				Not mentioned	
11	Э	Black-brown	Invasive	Π				7			Not mentioned	
12	3	Black	Invasive	Π			~			~	Not mentioned	
13	ю	Brown	Invasive	Π		7		7			Not mentioned	
14	3	Brown-pink	Invasive	Π					>	~	Not mentioned	
15	3	Black-brown	Invasive	Π	~	7				~	Not mentioned	
16	3	Brown	Invasive	Π	~	7					Not mentioned	
17	б	Not mentioned	l In situ	Ι	~	7					Not mentioned	Bono A, et al. Micro-melanoma
												on 206 consecutive cases of
												pigmented skin lesions with a
												diameter 3 mm. Br J Dermatol 2006;155:570-3.
18	1.6	Pigmented macule	In situ	I				7			7	Rosendahl, <i>et al.</i> Dermatoscopy of a minute melanoma. Australas J Dermatol 2011:52:76-8.
19	1.6	Pigmented	In situ	Ι	~	~	~				equivocal	Pellizzari et al. A tiny
		macule									asymmetry	invasive melanoma: a case
												report with dermatoscopy and dermatopathology.Dermatol Pract Concent 2013.3.49.51
20	2	Pigmented	In situ	Ι	Blueness						~	Paul SP. Micromelanomas: A
		macule										review of melanomas ≤2 mm and a case renort. Case Ren
												Oncol Med 2014;2014:206260.
21	1.5	Darkly niomented	In situ	Ι						Brown niomented.	~	Rosendahl, et al. Diagnosis of a minute melanoma assisted
		2. J								structureless		by automated multi-camera-
												array total body photography.
												Australas J Definatol 2016;57:242-3.

Contd...

Case Letter

							Table 1: Contd	Contd				
Number	Number Diameter Color (mm)	r Color	Type	Clark level	Clark Blue-grey level veil	Pseudopods Radial streaminç	Radial streaming	Radial Irregular Red Irregular streaming blasck dots dots network	Red Ir dots n	Irregular Red Irregular Other lasck dots dots network	Chaos	References
22	1.7	Pigmented lesion	In situ	-	Grey structures					7	~	Fomiatti, <i>et al.</i> Dermatoscopic chaos of border-abruptness led to diagnosis of a minute melanoma. Australas J Dermatol 2019;60:e62-4.
23	7	Brown	In situ	Ι						Hyperpig areas	Hyperpigmented $$ areas	Lallas, <i>et al.</i> A tiny melanoma: The beginning of a life. Dermatol Pract Concept 2019;9:207-8.
$\frac{24}{\sqrt{2}}$ positive f	24 2.3] V: positive for this feature	2.3 Black is feature	In situ	Г		~	~			Starburst	Starburst pattern $$	

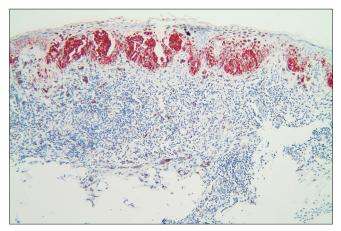

Figure 2e: Immunohistochemical staining with HMB45 (×100)

The lesion in the present case was small and symmetrical when visualised with the unaided eye, but the time of onset and the nature of evolution were unknown. The patient also had no personal or family history of melanoma. Dermoscopy revealed that the lesion had a typical starburst pattern, dark brown homogeneous pigmentation with pseudopods and abruptness of pigment patterns at the periphery which was monochromatic and asymmetrical in one axis. The starburst pattern is mainly observed in benign diseases such as blue naevus, Spitz naevus and Reed naevus, but rare in melanoma. Considering the dark colour and incomplete symmetry of the lesion under dermoscopy, melanoma was suspected. A biopsy was performed, which confirmed the diagnosis of melanoma. The patient underwent complete surgical resection, with no recurrence over the 1-year follow-up period.

This finding emphasises that there need not be an association between the size of the pigmented lesions and the diagnosis of melanoma. Presence of asymmetry or the criteria like ABCD or ABCDE and a variety of dermoscopic algorithms can be used for melanoma screening, but they may not be suitable for all patients. Hence clinicians should be vigilant when encountering such small pigmented lesions, particularly new onset black lesions. So it is important that such suspicious lesions must be biopsied and subjected to histopathological examination.

Declaration of patient consent

The authors certify that they have obtained all appropriate patient consent forms. In the form, the patient has given her consent for her images and other clinical information to be reported in the journal. The patient understand that name and initials will not be published and due efforts will be made to conceal identity, but anonymity cannot be guaranteed.

Financial support and sponsorship

This work was supported by the Social Development Project of Zhenjiang (SH2018074).

Conflicts of interest

There are no conflicts of interest.

Yuanbo Huang*, Jun Yang*, Mingye Bi, Zizhong Liu¹

Department of Dermatology and Venereology, Nanjing Medical University Affiliated Wuxi People's Hospital, Wuxi, Jiangsu, 'Department of Dermatology, The Fourth People's Hospital of Zhenjiang, Zhenjiang, Jiangsu, China

*These authors contributed equally to this manuscript

Corresponding author:

Dr. Zizhong Liu,

Department of Dermatology, The Fourth People's Hospital of Zhenjiang, 20 Zhengdong Road, Zhenjiang, 212001, Jiangsu, China. 492151523@qq.com

References

1. Schmoeckel C, Braun-Falco O. Diagnosis of early malignant melanoma: Sensitivity and specificity of clinical and histological

criteria. In: Elder DE, editor. Pathobiology of Malignant Melanoma. Basel: Karger; 1987. p. 96-106.

- Bono A, Bartoli C, Baldi M, Moglia D, Tomatis S, Tragni G, et al. Micro-melanoma detection. A clinical study on 22 cases of melanoma with a diameter equal to or less than 3 mm. Tumori 2004;90:128-31.
- Vestergaard ME, Macaskill P, Holt PE, Menzies SW. Dermoscopy compared with naked eye examination for the diagnosis of primary melanoma: A meta-analysis of studies performed in a clinical setting. Br J Dermatol 2008;159:669-76.
- Pizzichetta MA, Kittler H, Stanganelli I, Bono R, Cavicchini S, De Giorgi V, *et al.* Pigmented nodular melanoma: The predictive value of dermoscopic features using multivariate analysis. Br J Dermatol 2015;173:106-14.
- Weber P, Tschandl P, Sinz C, Kittler H. Dermatoscopy of neoplastic skin lesions: Recent advances, updates, and revisions. Curr Treat Options Oncol 2018;19:56.
- Rosendahl CO, Drugge ED, Volpicelli ER, Drugge RJ. Diagnosis of a minute melanoma assisted by automated multi-camera-array total body photography. Australas J Dermatol 2016;57:242-3.

Langerhans cell histiocytosis of vulva and perineum

Received: April, 2020 Accepted: July, 2020 Published: February 2021

DOI: 10.25259/IJDVL_399_20

PMID:

Sir,

Langerhans cell histiocytosis (LCH) is a rare disorder characterized by clonal proliferation of bone-marrow-derived Langerhans cells in various systems. Lesions on the genital tract are uncommon, with only a few reports of isolated vulvar LCH.¹ Rarely, LCH has been reported in postmenopausal women with nonspecific vulvar lesions.² We report a case of isolated vulvar and perineal LCH in a postmenopausal woman successfully treated with oral prednisolone and methotrexate.

A 54-year-old female presented with painless nonhealing ulcer over the vulva of 2 years duration. There was history of intermittent bleeding from the ulcer. She had received many antibiotics for variable period without any improvement. There was no history of any loss of weight or appetite. Bowel habits were normal. She was married with three children and gave no history of extra-marital contact. On examination, there was a well-defined ulcer of size 7 cm \times 4.5 cm, with friable pale granulation tissue in the floor, undermined edges and irregular margin. The labia minora were enlarged and indurated [Figure 1]. There was no enlargement of regional lymph nodes. The clinical possibilities of Crohn's disease and lymphogranuloma venereum were considered. On

routine laboratory examination, there was no other abnormality except microcytic hypochromic anemia with hemoglobin level 8.5 g/dL. The histopathological examination of the ulcer showed multiple atypical histiocytic cells within the whole thickness of the dermis with positivity for CD1a and CD 207 (Langerin) on immunohistochemistry [Figure 2a-d]. A final diagnosis of LCH was made. The patient was worked up to exclude systemic involvement, including a normal bone marrow biopsy and negative skeletal survey. Computed tomography scan of the chest, abdomen and pelvis revealed nonspecific findings, with no signs of involvement of any other system, leading to a diagnosis of vulvar LCH. The patient was started on oral prednisolone 40 mg daily and methotrexate 15 mg once weekly. The oral steroid was tapered over the next 2 months and the ulcer healed completely over the next 4 months [Figure 3]. The patient is not having any recurrence or any other systemic symptoms till now.

LCH, previously known as histiocytosis X, includes eosinophilic granuloma, Hand–Schüller–Christian disease and Letterer– Siwe disease, depending on the involved tissues.¹ Four patterns of involvement of the female reproductive tract have been identified: (a) pure genital LCH, (b) genital tract LCH with

How to cite this article: Sirka CS, Sethy M, Rout AN, Sahu K. Langerhans cell histiocytosis of vulva and perineum: A rare case report. Indian J Dermatol Venereol Leprol 2021;87:75-7.

This is an open-access article distributed under the terms of the Creative Commons Attribution-Non Commercial-Share Alike 4.0 License, which allows others to remix, tweak, and build upon the work non-commercially, as long as the author is credited and the new creations are licensed under the identical terms.