

# Solitary purpuric plaque in a four-year-old girl: Histopathological diagnostic challenge

Sir,

Lichen aureus with lymphocyte atypia and monoclonal rearrangement is considered as a mimicker of mycosis fungoides. Both disorders; lichen aureus and mycosis fungoides, are rarely recognized in childhood. Here, we describe a healthy girl with a progressive red-brown plaque posing a histopathological challenge.

A four-year-old girl presented with three-week history of asymptomatic eruption on her left axilla. She was otherwise healthy and on no systemic medication. She was participating in a gymnastic class for a few months. The patient had no previous history of infection or exposure to contact allergen. Dermatological examination revealed a solitary reddish plaque with sharp demarcation on her left axilla [Figure 1]. There was no lymphadenopathy or hepatosplenomegaly. Laboratory parameters were within normal limits.

Histopathological evaluation of the plaque revealed a moderately dense upper dermal lymphoid infiltrate with intraepidermal lymphocytes tagging the dermo-epidermal junction [Figures 2a and b]. A few intraepidermal lymphocytes were observed. The lymphocytes showed variable nuclear pleomorphism, nuclear membrane irregularity hyperchromasia with haloes around the nuclei. There were a few clusters of atypical lymphocytes with minimal spongiosis [Figure 2c]. Immunohistochemically, the lymphocytes expressed pan-T-cell markers, CD2, CD3, CD5 and CD7. A substantial reduction in CD7 expression was also observed [Figures 3a and b]. CD8+ phenotype was more prominent than CD4+ phenotype in the lymphoid population [Figures 3c and d]. Monoclonality was detected in the T-cell receptor gene rearrangement study. She was also consulted by a paediatric haematologist. Further detailed clinical and radiological evaluation revealed no abnormality. The patient was treated with local corticosteroids with substantial improvement.

Lichen aureus and unilesional mycosis fungoides were the main differential diagnoses in our patient. Because of considerable overlap, it is sometimes difficult to differentiate between pigmented purpuric dermatosis (PPD) and PPD-like mycosis fungoides clinically and histologically. It is well recognized that both disorders are much less common in children. Considering the progression of the lesion in a short time, a biopsy was performed on our patient. The presence of atypical lymphocytic infiltrates, microscopic evidence of diminished CD7 expression and clonal rearrangement in T-cell receptor gene arrangement study pointed to the probability of mycosis fungoides.

For many years the linkage between pigmented purpuric dermatosis and mycosis fungoides has been examined in three aspects.¹First, histologically pigmented purpuric dermatosis can mimic mycosis fungoides.² Among its subtypes, lichen aureus is likely to be the strongest mimicker.³ Currently, pigmented purpuric dermatosis is phenotypically categorized into two types as polyclonal and monoclonal. Besides monoclonality, CD4+ mature T-cell dominance and loss of CD7 expression in pigmented purpuric dermatoses have been reported in the phenotypic and molecular studies.¹,⁴,⁵ The presence of large cerebriform lymphocytes and Pautrier microabscesses, elevated CD4:CD8 (≥6) ratio and CD4 predominance is generally considered indicators of malignancy. Even so the

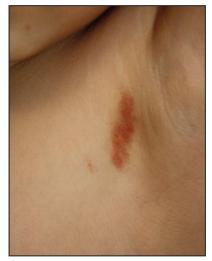

Figure 1: The plaque in left axilla

How to cite this article: Uysal PI, Ayva ES, Tepeoglu M, Uysal AC. Solitary purpuric plaque in a four-year-old girl: Histopathological diagnostic challenge. Indian J Dermatol Venereol Leprol 2022;88:541-3.

Received: October, 2021 Accepted: January, 2022 EPub Ahead of Print: April, 2022 Published: June, 2022

DOI: 10.25259/IJDVL\_1039\_2021 PMID: 35593288

This is an open-access article distributed under the terms of the Creative Commons Attribution-Non Commercial-Share Alike 4.0 License, which allows others to remix, transform, and build upon the work non-commercially, as long as the author is credited and the new creations are licensed under the identical terms.

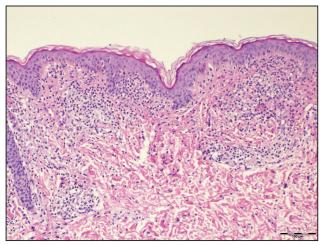

Figure 2a: Band-like dermal lymphoid infiltration (hematoxylin and eosin,  $\times 40$ )

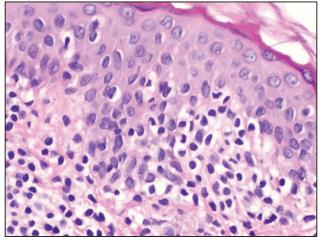

Figure 2c: Intraepidermal lymphocytes showing variable nuclear pleomorphism with perinuclear haloes (hematoxylin and eosin,  $\times 200$ )

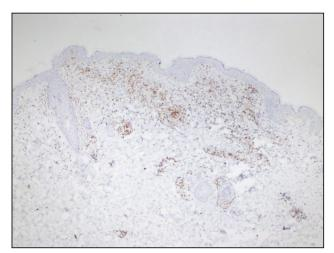

Figure 3b: Focal loss of CD7 expression (Diaminobenzidine, ×40)

absence of these findings does not exclude the diagnosis of mycosis fungoides. In our patient CD8 dominance was noted with CD7 loss. Fifteen per cent of mycosis fungoides

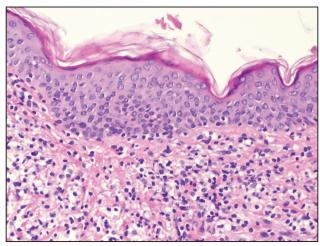

**Figure 2b:** Intraepidermal lymphocytes tagging at the dermo-epidermal junction (hematoxylin and eosin, ×100)

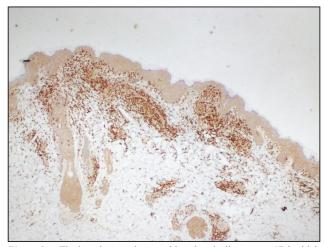

**Figure 3a:** The lymphocytes immunohistochemically express CD3 which is pan T marker (Diaminobenzidine, ×40)

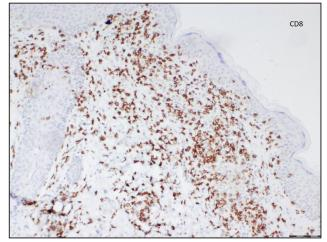

Figure 3c: The lymphocytes more profoundly express CD8 expression than CD4 expression (Diaminobenzidine, ×100)

show a reverse pattern characterized by CD8 dominance on microscopic examination.<sup>6</sup> The lesion of our patient was very similar to the patient recently reported by Zubkov *et al.*<sup>7</sup>

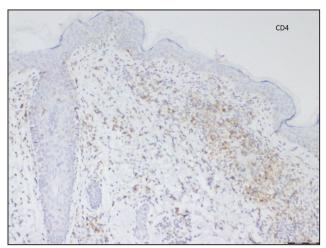

Figure 3d: The lymphocytes more profoundly express CD8 expression than CD4 expression (Diaminobenzidine, ×100)

Secondly, mycosis fungoides can present as PPD-like lesions.<sup>8</sup> Autoimmune pathways are likely to be causative in mycosis fungoides related purpura.<sup>9</sup> In a large series of patients in whom initial diagnosis was pigmented purpuric dermatosis, mycosis fungoides and suspected mycosis fungoides were detected in 8% (7/87) of patients.<sup>10</sup> Notably, among six paediatric patients presenting with PPD-like lesions, one of them was diagnosed as mycosis fungoides. Magro *et al.* suggest performing T-cell rearrangement analyses in these patients with involvement of large surface areas who are more likely to exhibit monoclonality and loss of CD7 expression.<sup>4</sup> Because of presence of CD7 loss, we performed T-cell receptor gene rearrangement study in our patient.

Lastly, mycosis fungoides may develop on preceding pigmented purpuric dermatosis. <sup>11,12</sup> According to the literature lichen aureus should be regarded as 'cutaneous T cell lymphoid dyscrasia' with potential for progression to cutaneous T-cell lymphoma. <sup>4</sup> In the study of Caytemel *et al.* 2 (1.5%) patients were evolved into mycosis fungoides. <sup>10</sup> It is well documented that, only pigmented purpuric dermatosis with T-cell clonotype may progress to mycosis fungoides. <sup>4</sup> On the contrary, some authors have proposed that classic lesions of lichen aureus do not progress to cutaneous T-cell lymphoma. <sup>13</sup>

In conclusion, our patient extraordinarily reflects the fact that the histopathological distinction of lichen aureus and mycosis fungoides can be blurred. Clinically solitary purpuric plaque with partial progression exhibiting exocytosis and nuclear atypia accompanied by CD7 loss, clonal proliferation and lack of characteristic microscopic findings of lichen aureus were strong arguments against the lichen aureus. However, as some authors, we believe that monoclonal lichen aureus belongs to the intermediate stage in the cutaneous T-cell dyscrasia spectrum. A long-term follow-up and serial biopsies are recommended. The question regarding categorizing these patients needs still to be addressed.

### Declaration of patient consent

Patient's consent not required as patient's identity is not disclosed or compromised.

# Financial support and sponsorship Nil.

#### Conflict of interest

There are no conflicts of interest.

## Pinar Incel Uysal, Ebru Sebnem Ayvali<sup>1</sup>, Merih Tepeoglu<sup>1</sup>, Ahmet Cagri Uysal<sup>2</sup>

Department of Dermatology, TOBB ETU Faculty of Medicine, Yasam cad. No. 5, <sup>1</sup>Department of Pathology, <sup>2</sup>Department of Plastic, Reconstructive and Aesthetic Surgery, Baskent University Faculty of Medicine, Baskent University, Ankara, Turkey

#### Corresponding author:

Associate Professor, Pinar Incel Uysal, Department of Dermatology, TOBB ETU Faculty of Medicine, Yasam cad. No. 5, Ankara 06560, Turkey. pinarincel@hotmail.com

#### References

- Toro JR, Sander CA, LeBoit PE. Persistent pigmented purpuric dermatitis and mycosis fungoides: simulant, precursor, or both? A study by light microscopy and molecular methods. Am J Dermatopathol 1997;19:108–18.
- Sarantopoulos GP, Palla B, Said J, Kinney MC, Swerdlow SM, Willemze R, et al. Mimics of cutaneous lymphoma: report of the 2011 Society for Haematopathology/European Association for Haematopathology workshop. Am J Clin Pathol 2013;139:536–51.
- Kolm I, Buset C, Flury U, Nosek D, Kazakov DV, Kempf W. Lichen aureus with pseudolymphomatous infiltrate. J Cutan Pathol 2021;48:669–73.
- Magro CM, Schaefer JT, Crowson AN, Li J, Morrison C. Pigmented purpuric dermatosis: classification by phenotypic and molecular profiles. Am J Clin Pathol 2007;128:218–29.
- Riyaz N, Sasidharanpillai S, Abdul Latheef EN, Davul H, Ashraf F. Pigmented purpuric dermatosis or mycosis fungoides: A diagnostic dilemma. Indian Dermatol Online J 2016;7:183–5.
- Fatima S, Siddiqui S, Tariq MU, Ishtiaque H, Idrees R, Ahmed Z, et al. Mycosis fungoides: A clinicopathological study of 60 cases from a Tertiary Care Center. Indian J Dermatol 2020;65:123–9.
- Zubkov MR, LaRosa CL, Makkar HS, Murphy MJ. Unilesional granulomatous pigmented purpuric dermatosis in a 7-year-old boy. Pediatr Dermatol 2021;38:506–7.
- Hanna S, Walsh N, D'Intino Y, Langley RG. Mycosis fungoides presenting as pigmented purpuric dermatitis. Pediatr Dermatol 2006;23:350–4.
- Puddu P, Ferranti G, Frezzolini A, Colonna L, Cianchini G. Pigmented purpura-like eruption as cutaneous sign of mycosis fungoides with autoimmune purpura. J Am Acad Dermatol 1999;40:298–9.
- Caytemel C, Baykut B, Agirgol S, Caf N, Demir FT, Turkoglu Z, et al. Pigmented purpuric dermatosis: Ten years of experience in a tertiary hospital and awareness of mycosis fungoides in differential diagnosis. J Cutan Pathol 2021;48:611–6.
- Georgala S, Katoulis AC, Symeonidou S, Georgala C, Vayopoulos G. Persistent pigmented purpuric eruption associated with mycosis fungoides: A case report and review of the literature. J Eur Acad Dermatol Venereol 2001;15:62–4.
- Barnhill RL, Braverman IM. Progression of pigmented purpura-like eruptions to mycosis fungoides: Report of three cases. J Am Acad Dermatol 1988:19:25–31.
- Fink-Puches R, Wolf P, Kerl H, Cerroni L. Lichen aureus: clinicopathologic features, natural history, and relationship to mycosis fungoides. Arch Dermatol 2008;144:1169–73.