

# Foamy histiocytes in sarcoidosis! Puzzle resolved with the aid of tattoo

Sir,

A 35-year-old immunocompetent, healthy woman from Bihar, presented with multiple asymptomatic papules over her neck, which gradually progressed to involve her chest, back and extremities over last six months. She also reported multiple hypopigmented macules on her back and extremities for same duration. She revealed a history of tattooing over right forearm in her childhood. On examination, two different types of lesions were noted-multiple, discrete, shiny, juicy red-brown papules with generalised distribution [Figure 1a] and multiple, hypopigmented, non-scaly discrete macules with preserved sensation, over bilateral extremities and back [Figures 1b and c]. There was no evidence of nerve thickening,

sensory loss, ear lobule infiltration or lymphadenopathy, induration over tattoo area, respiratory or ocular symptoms, history of fever, malaise or arthralgia.

We considered clinical differentials of sarcoidosis, lepromatous leprosy, post-kala-azar dermal leishmaniasis, generalised granuloma annulare and histoplasmosis. Biopsy from brown papule and hypopigmented macule demonstrated multiple well-defined granulomas, composed of foamy histiocytes, lymphocytes and Langhan's giant cells in periadnexal distribution, suggestive of borderline tuberculoid Hansen disease [Figure 2]. However, staining for acid-fast bacilli, periodic acid Schiff (PAS) and Giemsa were negative.

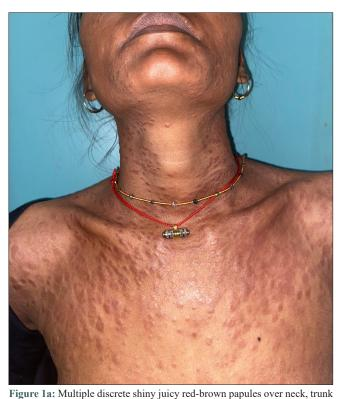

and extremities

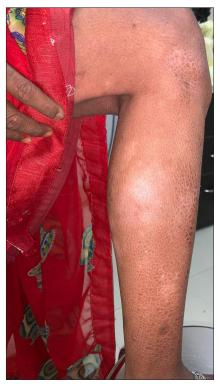

Figure 1b: Multiple hypopigmented non-scaly discrete macules with preserved sensation over bilateral lower extremities

**How to cite this article:** Shreya K, Rout AN, Asati DP, Panwar H. Foamy histiocytes in sarcoidosis! Puzzle resolved with the aid of tattoo. Indian J Dermatol Venereol Leprol 2023;89:84-7.

Received: January, 2022 Accepted: June, 2022 EPub Ahead of Print: September, 2022 Published: January, 2023

**DOI**: 10.25259/IJDVL\_89\_2022 **PMID**: 36331865

This is an open-access article distributed under the terms of the Creative Commons Attribution-Non Commercial-Share Alike 4.0 License, which allows others to remix, transform, and build upon the work non-commercially, as long as the author is credited and the new creations are licensed under the identical terms.

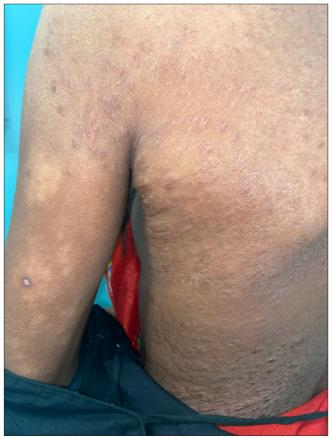

Figure 1c: Multiple hypopigmented non-scaly macules with intact sensation over back

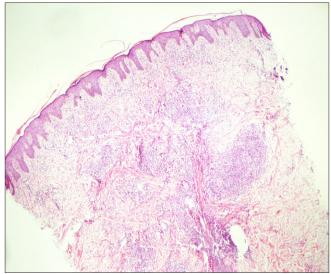

Figure 2: Perivascular and periadnexal well-defined granuloma composed of lymphocytes, foamy histiocytes and giant cells (haematoxylin and eosin, 4×)

Slit skin smear from papule and ear lobule was negative. Routine investigations like complete hemogram, liver function, fasting sugar and renal function were non-contributory. Thus, although clinically suspected as lepromatous leprosy, histology favored borderline tuberculoid Hansen. Despite discrepancy, we administered MB-MDT for three months, without any appreciable improvement. On her next visit, examination revealed induration and tiny studded papules on amateur tattoo over the right forearm [Figure 3a], and linearly arranged papules over abdomen, suggestive of Koebnerization. Dermoscopy (Dermlite DL3 Polarized mode) of papules over tattoo revealed orange-yellow structureless area corresponding to granuloma, orange-yellow hue and haziness in blue tattoo suggestive of tattoo granuloma [Figures 3b and c]. Repeat biopsy from a papule showed multiple well-defined granulomas composed of foamy histiocytes, lymphocytes and Schaumann bodies within Langhan's giant cells [Figures 4a and b]. Reticulin stain was also done to find intact reticulin fibres, consistent with diagnosis of sarcoidosis over borderline tuberculoid Hansen disease. [Figure 4c]. Chest X-ray demonstrated subtle bilateral reticulonodular opacities without lymphadenopathy, while elevated erythrocyte sedimentation rate (60 mm/hour), serum calcium level (15 mg/dL) and serum Angiotensin Converting Enzyme level (400 nmol/mL/min) were noted on biochemistry. Ophthalmological evaluation was normal. We started oral prednisolone at 1 mg/kg/day, with significant resolution of skin lesions after three months of therapy [Figures 5a and b]. Pulmonary reference was sought for lung involvement.

Various lesional morphologies (like hypopigmented macule, juicy papule and tattoo granuloma), development of tattoo sarcoid reaction late in the disease course, single colour (blue pigment amateur tattoo) tattoo granuloma, foamy histiocytic infiltrate in histopathology makes our case an unusual presentation. Thus, a keen clinical acumen and clinicopathological correlation are necessary for diagnosing granulomatous disorders.

Sarcoidosis is a multisystem granulomatous disorder, of idiopathic origin. Lungs, lymph nodes, eyes and skin are involved in decreasing the order of frequency, skin involvement being reported in 9–37% cases. Cutaneous sarcoidosis manifests as maculopapular, nodular, subcutaneous sarcoidosis, hypopigmented, vegetating, lichenoid, ichthyosiform, erythrodermic, livedo–like and scar sarcoidosis.<sup>1</sup>

Tattooing is an ancient art which can be amateur or professional. It can cause several reaction patterns such as lichenoid, granulomatous and foreign body. Photoallergic reaction due to cadmium in the yellow tattoo, foreign body reaction following red tattoo due to mercury, and sarcoidal reaction in red and yellow tattoos have been described.<sup>2</sup> Systemic sarcoidosis manifests as sarcoid tattoo granuloma in 10% cases. The first case of tattoo sarcoid granuloma was described by Lubeck and Epstein. Sole manifestation as sarcoid tattoo reaction has also been reported by Madden without any evidence of lung involvement.<sup>3</sup> Various theories have been proposed concerning pathogenesis of tattoo sarcoidal reaction [Table 1].

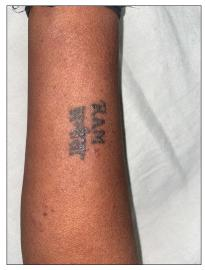

Figure 3a: Increase in induration of amateur tattoo over the right forearm



Figure 3c: Dermoscopy using dermlite DL3 polarized mode show brown to slight orange hue from papule over chest

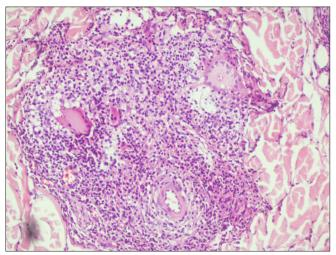

Figure 4b: Perivascular and periadnexal well-defined granuloma composed of foamy histiocytes and Schaumann bodies within Langhans giant cells (Haematoxylin and eosin, 40×)

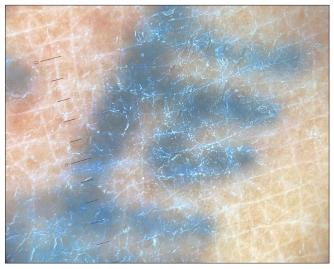

Figure 3b: Dermlite DL3 polarized mode shows haziness in blue tattoo

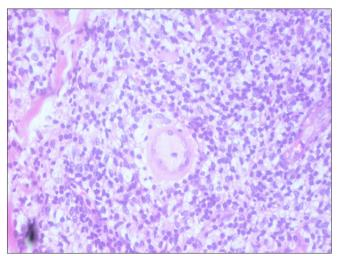

Figure 4a: Well-defined granuloma composed of foamy histiocytes and Schaumann bodies within Langhans giant cells with no fungal elements (periodic acid-Schiff, 40×)

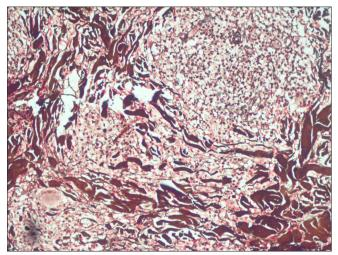

Figure 4c: Reticulin stain positivity

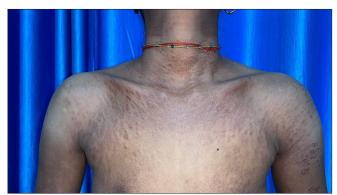

Figure 5a: Decrease in thickness and number of papules over neck and chest

Table 1: Various theories proposed in the development of tattoo sarcoidal reaction

SI no	Proposed mechanism		References
1	Koebnerization	Sarcoidosis develops many years after the application of the tattoo site.	4
2	Specific tattoo pigments induce scar formation	Parallel to the development of sarcoidosis within scars.	7
3	Immunologic reaction directed at one or more specific tattoo pigments.	Pigments within the tattoos act as a nidus for granuloma formation in systemic sarcoidosis. Specific antigen in the tattoo pigment may induce a cell-mediated immune response.	8

Biopsy of sarcoidosis classically shows naked sarcoid granuloma. Interstitial and tuberculoid granulomas are rarely seen. Perineural and peri adnexal granulomas have also been reported, along with fibrinoid and caseous necrosis. Sarcoidosis is a diagnosis of exclusion. In our case, periadnexal granuloma with foamy histiocytes was seen, which is rarely described in the literature. The patient is usually counselled regarding the risk of scar site sarcoid reaction prior to biopsy. There is no US FDA approved drug for cutaneous sarcoid reaction. The first-line therapy includes topical, oral and intralesional steroids. Immunosuppressants like methotrexate are added as adjuvants when systemic involvement is present. Other treatment options include thalidomide and tumor necrosis factor alfa inhibitor. Recently, Janus kinase inhibitors are being tried with a promising response.

### **Declaration of patient consent**

The authors certify that they have obtained all appropriate patient consent.

# Financial support and sponsorship Nil.

#### **Conflict of interest**

There are no conflicts of interest.

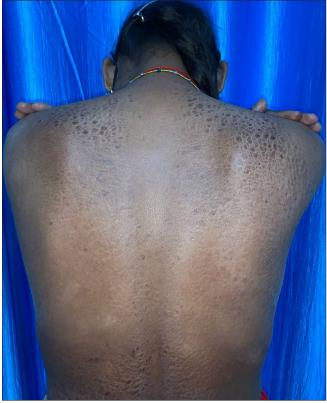

Figure 5b: Resolution of papules over back

## Shreya K, Arpita N Rout, Dinesh P Asati, Hemlata Panwar<sup>1</sup>

Departments of Dermatology, STD & Leprosy, 'Pathology and Lab Medicine, AIIMS, Bhopal, Madhya Pradesh, India.

# Corresponding author:

Dr. Shreva K

Junior Resident, Department of Dermatology and Venereology AIIMS, Habibganj, Saketnagar, Bhopal. shreyakgowda@gmail.com

#### References

- Haimovic A, Sanchez M, Judson MA, Prystowsky S. Sarcoidosis: A comprehensive review and update for the dermatologist: Part I. Cutaneous disease. J Am Acad Dermatol 2012;66:699.e1–e18.
- Morales-Callaghan Jr AM, Aguilar-Bernier Jr M, Martínez-García G, Miranda-Romero A. Sarcoid granuloma on black tattoo. J Am Acad Dermatol 2006;55: S71–3.
- Papageorgiou PP, Hongcharu W, Chu AC. Systemic sarcoidosis presenting with multiple tattoo granulomas and an extra-tattoo cutaneous granuloma. J Eur Acad Dermatol Venereol 1999;12:51–3.
- Payne CM, Thomas RH, Black MM. From silica granuloma to scar sarcoidosis. Clin Exp Dermatol 1983;8:171–5.
- Weedon D. Weedon's Skin Pathology E-Book: Expert Consult-Online and Print. Elsevier Health Sciences 2009.
- Gautam M, Patil S, Munde P. Skin as a marker of internal disease: A case of sarcoidosis. Indian J Dermatol 2011;56:439–41.
- 7. James DG. Pathobiology of sarcoidosis. Pathobiol Annu 1977;7:31–61.
- Werchniak AE, Cheng SX, Dhar AD, Klaus SN. Sarcoidosis presenting as tattoo changes in a patient undergoing treatment with interferon-alpha and ribavirin. Clin Exp Dermatol 2004;29:547–8. Observation Letters