# The strawberry tongue: What, how and where?

Keshavmurthy A. Adya, Arun C. Inamadar, Aparna Palit

# Introduction

Morphological alteration of the dorsum of the tongue is seen in many disorders. These include alteration in color such as pallor and redness and surface alterations, giving rise to "balding," "geographic tongue," and the "strawberry tongue." Iron deficiency anemia and vitamin B12/folic acid deficiency are the causes of balding/pallor and hyperemia (beefy red glossitis), respectively. Geographic tongue refers to a "map-like" appearance of the tongue seen in a host of disorders such as psoriasis and Reiter's disease. Strawberry tongue refers to the characteristic appearance of the tongue seen in certain disorders where it resembles the skin of a strawberry.

# Anatomy of the Dorsum of the Tongue

The dorsal surface of the tongue is divided into anterior two-third and posterior one-third by the sulcus terminalis (a V-shaped groove). The anterior part of the dorsal surface of the tongue is covered by the filiform papillae which have a keratinizing epithelium that confer an abrasive texture. Interspersed between the filiform papillae are the red, mushroom-shaped fungiform papillae covered by nonkeratinizing epithelium and possessing taste buds on their surface. Eight to twelve large circumvallate papillae are situated anterior to the sulcus terminalis, each surrounded by a groove into which the ducts of minor salivary glands open. Taste buds are present on the walls of these grooves. The foliate papillae are seen as parallel ridges alternating with deep groves situated on the lateral surface of the tongue. The walls of these papillae have taste buds.<sup>1</sup>

# What is Strawberry Tongue?

Strawberry tongue (or raspberry tongue) is a distinctive enanthem of the dorsum of the tongue characterized by the prominence

Department of Dermatology, Venereology and Leprosy, Shri B M Patil Medical College, Hospital and Research Center, BLDE University, Bijapur, Karnataka, India

# Correspondence: Dr. Arun C. Inamadar,

Department of Dermatology, Venereology and Leprosy, Shri B M Pati Medical College, Hospital and Research Center, BLDE University, Bijapur - 586 103, Karnataka, India. E-mail: aruninamadar@gmail.com

Access this article online	
Quick Response Code:	Website:
	www.ijdvl.com
	DOI: 10.4103/ijdvl.IJDVL_57_17

of inflamed and hypertrophic fungiform papillae together with hyperemia. While it is a diagnostic feature of disorders such as Kawasaki disease and scarlet fever (see below), it can also be seen in various other conditions [Table 1] when it serves as a useful diagnostic indicator.<sup>2</sup>

# How does a Strawberry Tongue Develop?

The topographic alteration leading to strawberry appearance of the tongue is possibly the desquamation of the keratinized epithelium of the filiform papillae. This gives a red denuded appearance to the surface that is interspersed with persistent, inflamed and hypertrophic fungiform papillae (seeds of strawberry). In certain conditions such as scarlet fever, the prominent papillae are initially covered by a white coating giving a "white strawberry" appearance to the tongue [Figure 1]. This coating desquamates in a few days giving rise to the typical "red strawberry" tongue.<sup>3</sup> The term "strawberry tongue" used further in this article implies a red strawberry tongue.

# Where all do we see the Strawberry Tongue?

Most disorders exhibiting strawberry tongue are bacterial toxin-mediated disorders. The bacterial toxins act as superantigens and provoke a nonspecific polyclonal immune cell activation and massive release of inflammatory mediators. Consequently, most of these are multisystem disorders. However, certain other conditions are also associated with this unique morphological alteration [Table 1].

## Bacterial Toxin/Superantigen Mediated Disorders Scarlet fever and Group A streptococcal pharyngitis

Scarlet fever is an acute febrile exanthematous illness associated with group A streptococcal pharyngitis mediated by an erythrogenic toxin that produces cutaneous vasodilatation. The initial manifestations include an exudative tonsillitis accompanied by a white strawberry tongue which loses its coating in the next 1–2 days giving rise to the red strawberry tongue [Figure 2]. The pharyngeal symptoms are followed in a couple of days by a papular exanthem that spreads cephalocaudally. The exanthem confers a typical rough and abrasive texture to the skin [Figure 3] and is accentuated at the flexures. The rash resolves with desquamation along with

This is an open access journal, and articles are distributed under the terms of the Creative Commons Attribution-NonCommercial-ShareAlike 4.0 License, which allows others to remix, tweak, and build upon the work non-commercially, as long as appropriate credit is given and the new creations are licensed under the identical terms.

For reprints contact: reprints@medknow.com

**How to cite this article:** Adya KA, Inamadar AC, Palit A. The strawberry tongue: What, how and where?. Indian J Dermatol Venereol Leprol 2018;84:500-5.

Received: January, 2017. Accepted: August, 2017.

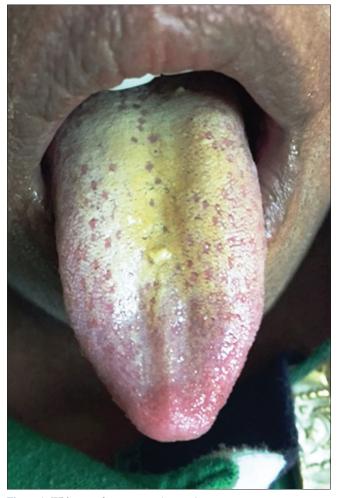

Figure 1: White strawberry tongue (see text)

and the second
COMPANY CONSTRUCTION OF THE OWNER OF THE OWNER OF
ALL AND STREET AND
A CONTRACTOR OF

Figure 2: Red strawberry tongue in scarlet fever

Table 1: Disorders demonstrating a strawberry tongue	
cterial infections	
Scarlet fever	
Group A streptococcal pharyngitis	
Toxic shock syndrome	
Recurrent toxin-mediated perianal erythema	
Recalcitrant erythematous desquamating disorder	
Versinia pseudotuberculosis	
ral infections	
Zellow fever	
ninfectious disorders	
Kawasaki disease	

palmoplantar peeling in approximately 2 weeks. The various mucocutaneous manifestations of scarlet fever have characteristic eponymous descriptions, as outlined in Table 2.<sup>[4-10]</sup> The disease, although usually uncomplicated, may develop toxin-mediated complications such as myocarditis, complications such as arthritis, osteomyelitis, hepatitis and/or meningitis caused by direct invasion of the tissues by the bacteria, as well as immunological complications such as rheumatic fever and/or glomerulonephritis. A raised antistreptolysin O titre is common and treatment mainly involves administration of penicillins.<sup>4,5</sup>

Table 2: Mucocutaneous manifestations of scarlet fever			
Eponyms/signs	Description		
White strawberry tongue	Hypertrophic fungiform papillae are seen protruding though a white membranous coating		
Red strawberry tongue	Desquamation of the coating reveals a red denuded dorsal tongue with persistent prominent fungiform papillae		
Forchheimer's spots	Punctate erythematous macules over the soft palate and uvula		
Circumoral pallor	Diffusely flushed face with relative sparing of the perioral region		
"Sandpaper" rash, "sunburn with goose pimples" rash, or "boiled-lobster"	Diffuse erythema with 1-2 mm erythematous papules imparting a rough texture to the skin [Figure 3]		
appearance			
Pastia's lines/ sign (Thompson's sign)	Linear petechiae due to capillary fragility in the flexures		
Branny desquamation with lamellar palmoplantar peeling	Characteristic resolution of the rash with a fine scaling of the body, and large plate-like peeling of the palms and soles		

Group A streptococcal pharyngitis may also demonstrate a strawberry tongue which is accompanied by membranous tonsillitis

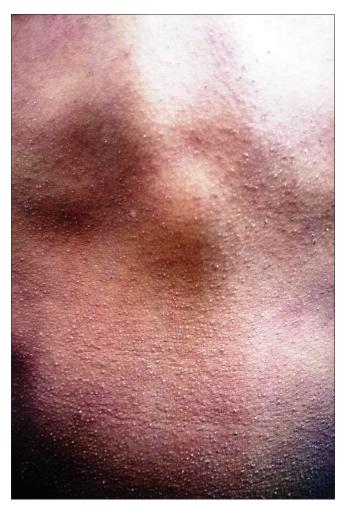

Figure 3: 'Sand paper' rash in scarlet fever

with anterior cervical lymphadenitis and petechial lesions on the soft palate, posterior pharynx and uvula.<sup>6</sup>

#### Toxic shock syndrome

Toxic shock syndrome is an acute, febrile multisystem disorder commonly affecting young adults. It is caused predominantly by *Staphylococcus aureus* and occasionally by *Streptococcus pyogenes*. However, isolation of the causative organism is more frequent in streptococcal than in staphylococcal toxic shock syndrome. The staphylococcal toxic shock syndrome is mediated by toxic shock syndrome toxin 1 that exerts its action either by directly causing toxic effect on the organs, diminishing the clearance of endogenous endotoxins of the gut flora, or acting as a superantigen. Streptococcal toxic shock syndrome is commonly mediated by direct tissue invasion by the bacteria and release of pyrogenic exotoxin A that evokes inflammation and shock.<sup>10,11</sup>

Clinical manifestations begin with a sudden-onset high fever accompanied by headache, myalgia, vomiting and diarrhea. The exanthem, which is typically a diffuse macular erythema, begins on the trunk and spreads centrifugally. It is accompanied by erythema and edema of hands and feet, hyperemia of the conjunctiva and oral cavity and strawberry tongue. A characteristic desquamation ensues in approximately 2–3 weeks from the onset of the rash which may be generalized or localized to palms and soles or finger tips.<sup>5</sup> In general, the dermatologic manifestations are more pronounced in staphylococcal toxic shock syndrome than in streptococcal toxic shock syndrome, and the latter is more rapidly progressive than the former with a higher mortality rate which may exceed 50%.<sup>4,10</sup> Diagnostic criteria for staphylococcal and streptococcal toxic shock syndrome are outlined in Tables 3 and 4, respectively.<sup>12,13</sup> Classically, the staphylococcal toxic shock syndrome was described in association with tampons used by menstruating women. However, currently staphylococcal toxic shock syndrome is believed to develop in any form of infection by the organism affecting either sex of any age.<sup>5</sup> The "nonmenstrual" cases apparently carry higher mortality rates than the "menstrual" cases.<sup>4</sup> Streptococcal toxic shock syndrome usually follows an initial localized soft tissue infection such as cellulitis. Clinical signs indicative of necrotizing fasciitis or myositis at presentation are associated with a worse prognosis.<sup>10</sup>

#### Recurrent toxin-mediated perianal erythema

Recurrent toxin-mediated perianal erythema is a benign self-limiting disorder affecting the mucocutaneous structures. It is caused by superantigenic toxins of Staphyloccccus and/or Streptococcus, commonly affecting young adults. Initial manifestations include mild fever, strawberry tongue and erythema of the hands with desquamation. This is followed in a couple of days by perianal erysipelas-like erythema that resolves with desquamation. In a series of 11 cases, strawberry tongue was evident in 7 cases and group A β-hemolytic Streptococcus was isolated in all the cases (from the throat in 10 cases, and from the perianal lesion in 1 case). Though the course of the disease is usually self-limiting, recurrences are not uncommon. Perianal erythema and desquamation are also observed in other toxin-mediated bacterial diseases, such as toxic shock syndrome and scarlet fever, and is also a typical feature of Kawasaki disease (see below). However, these are multisystem disorders and differ significantly from recurrent toxin-mediated perianal erythema in terms of prognosis.4,14

#### Recalcitrant erythematous desquamating disorder

Recalcitrant erythematous desquamating disorder is another staphylococcal toxin-mediated disorder mediated by toxic shock syndrome toxin 1 or enterotoxins A or B. Clinically, recalcitrant erythematous desquamating disorder is characterized by fever, hypotension and a macular erythema with desquamation. Other manifestations include ocular and oral hyperemia and strawberry tongue. The disorder is similar to toxic shock syndrome but fulfils only a few of the diagnostic criteria. However, it differs from toxic shock syndrome in having a prolonged but less fulminant course, being recurrent and being frequently associated with HIV/AIDS when the mortality associated with the disease may be higher. Cases unassociated with HIV/AIDS have also been described. Treatment includes supportive measures and specific anti-staphylococcal antibiotics.<sup>11,15,16</sup>

#### Yersinia pseudotuberculosis infection

*Yersinia pseudotuberculosis* is primarily a zoonosis that may be acquired by humans as a food-borne infection. The most common clinical manifestations include fever with leucocytosis and lower quadrant abdominal pain (pseudoappendicitis) with mesenteric lymphadenitis. The infection is usually localized and self-limiting although a septicemic form is seen in the presence of predisposing factors such as diabetes mellitus, chronic liver disease and hemochromatosis. The Far-Eastern scarlatinoid fever associated with strains in eastern Russia presents as a scarlet fever-like illness in children, mediated by a superantigenic toxin (*Y. pseudotuberculosis* mitogen). It is characterized

Table 3: Diagnostic criteria for staphylococcal toxic shock syndrome		
Clinical parameters		Laboratory parameters
Fever (temperature $\geq$ 38.9°C) Rash (diffuse macular erythroderma) Desquamation (1-2 weeks after the onset of rash) Hypotension (systolic blood pressure $\leq$ 90 mmHg for adults, or $<$ 5 <sup>th</sup> percentile by age for children below 16 years)	<ul> <li>Systemic manifestations (involvement of ≥3 systems) GI involvement (vomiting and diarrhea at the onset of illness)</li> <li>Muscular (severe myalgia or CPK level at least twice the upper limit of normal)</li> <li>Mucous membrane (vaginal, oropharyngeal, or conjunctival hyperemia)</li> <li>Renal (BUN or creatinine at least twice the upper limit of normal for laboratory or urinary sediment with pyuria [≥5 leukocytes/HPF] in the absence of UTI)</li> <li>Hepatic (total bilirubin, ALT, or AST levels at least twice the upper limit of normal for laboratory)</li> <li>Hematologic (platelets &lt;100,000/mm<sup>3</sup>)</li> <li>CNS (disorientation or alterations in consciousness without focal neurologic signs when fever and hypotension are absent)</li> </ul>	Negative results on the following tests, if obtained Blood or CSF cultures (blood culture may be positive for <i>Staphylococcus aureus</i> ) Negative serologies for RMSF, leptospirosis, or measles

Diagnosis

Confirmed: Cases meeting the laboratory criteria and in which all the 5 clinical criteria described above are present, including desquamation, unless the patient dies before desquamation occurs

Probable: Case meeting the laboratory criteria and in which 4 of the 5 clinical criteria described above are present

CDC case definition 2011, available from: https://wwwn.cdc.gov/nndss/conditions/toxic-shock-syndrome-other-than-streptococcal/case-definition/2011/. GI: Gastrointestinal, CPK: Creatine phosphokinase, BUN: Blood urea nitrogen, HPF: High power field, UTI: Urinary tract infection, CSF: Cerebrospinal fluid, RMSF: Rocky Mountain spotted fever, ALT: Alanine aminotransferase, AST: Aspartate aminotransferase, CNS: Central nervous system

	Clinical parameters	Laboratory parameters
Hypotension defined by a systolic blood pressure ≤90 mmHg for adults or less than the 5 <sup>th</sup> percentile by age for children below 16 years	<ul> <li>Systemic manifestations (involvement of ≥2 systems)</li> <li>Renal impairment (creatinine ≥2 mg/dL or 177 µmol/L for adults, or greater than or equal to twice the upper limit of normal for age. In patients with preexisting renal disease, a greater than twofold elevation over the baseline level)</li> <li>Coagulopathy (platelets ≤100,000/mm³ or 100×10<sup>6</sup>/L or)</li> <li>disseminated intravascular coagulation, defined by prolonged clotting times, low fibrinogen level, and the presence of fibrin degradation products</li> <li>Liver involvement (ALT, AST, or total bilirubin levels ≥ twice the upper limit of normal for the patient's age. In patients with preexisting liver disease, a greater than twofold increase over the baseline level)</li> <li>ARDS (defined by acute onset of diffuse pulmonary infiltrates and hypoxemia in the absence of cardiac failure or by evidence of diffuse capillary leak manifested by acute onset of generalized edema, or pleural or peritoneal effusions with hypoalbuminemia)</li> <li>A generalized erythematous macular rash that may desquamate Soft-tissue necrosis, including necrotizing fasciitis or myositis, or gangrene</li> </ul>	Isolation of Group A Streptococcu

Diagnosis

Confirmed: A case that meets the clinical case definition and with isolation of Group A *Streptococcus* from a normally sterile site (e.g., blood or CSF or, less commonly, joint, pleural, or pericardial fluid)

Probable: A case that meets the clinical case definition in the absence of another identified etiology for the illness and with isolation of Group A *Streptococcus* from a nonsterile site

CDC case definition 2010, available from: https://wwwn.cdc.gov/nndss/conditions/streptococcal-toxic-shock-syndrome/case-definition/2010/. ALT: Alanine aminotransferase, AST: Aspartate aminotransferase, ARDS: Acute respiratory distress syndrome, CSF: Cerebrospinal fluid system

by an erythematous rash involving the head and neck region and the extremities associated with mucous membrane enanthem and strawberry tongue. A clinical form resembling Kawasaki disease (see below) with fever of 1–2 days duration, strawberry tongue, pharyngeal hyperaemia, a scarlatiniform rash, inflamed and fissured tongue, conjunctival injection, sterile pyuria, periungual desquamation and thrombocytosis has also been described.<sup>17-19</sup>

# **Other Disorders**

#### Yellow fever

Yellow fever is an arthropod-borne viral hemorrhagic fever caused by the yellow fever virus of the genus *Flavivirus*. The disease has a characteristic triphasic course with an initial prodrome lasting for 1-2 days characterized by a nonspecific febrile illness with headache, malaise, lassitude and lumbosacral pain. This phase mimics a host

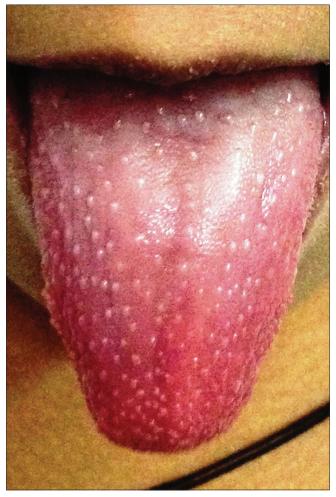

Figure 4: Strawberry tongue in Kawasaki disease

of other febrile illnesses but certain signs such as hyperemia of the head and neck, conjunctival injection, a strawberry tongue and a high fever accompanied by marked bradycardia (Faget's sign) may point towards the disease, especially in the endemic regions.<sup>20</sup> The redness affecting the tongue may be limited to the tip and sides alone.<sup>21</sup> This phase is followed by a brief period of remission before the third phase ensues which is characterized by hepatic, renal and hemorrhagic manifestations.<sup>22</sup>

# Kawasaki disease (mucocutaneous lymph node syndrome, infantile polyarteritis nodosa)

Kawasaki disease is an acute febrile multisystem idiopathic systemic vasculitis of childhood, commonly affecting the age group between 3 months and 8 years. The exact etiology of the disease is unknown although a viral infectious and a bacterial superantigenic roles have been implicated based on certain characteristics of the disease such as focal outbreaks, seasonal peaks in winter and spring and clinical features of exanthem, enanthem, conjunctival congestion and lymphadenopathy. Profound immunological activation involving both T and B lymphocytes and elevated proinflammatory cytokines mediate the disorder.<sup>3,23,24</sup> The clinical course of Kawasaki disease can be divided into three successive phases. The initial acute febrile phase (lasting for up to 2 weeks) is characterized by prolonged unremitting fever unresponsive to antibiotics, bilateral bulbar conjunctival injection that is typically nonexudative and sparing the

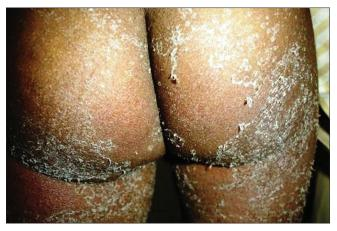

Figure 5: Perianal desquamation in Kawasaki disease

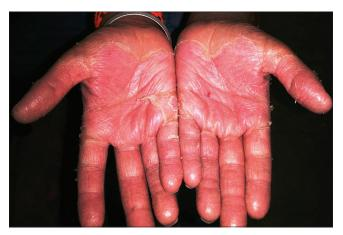

Figure 6: Desquamation of hands in Kawasaki disease

limbal region, dry fissured lips, hyperemia of the pharynx, strawberry tongue [Figure 4], unilateral (usually single) nonsuppurative cervical lymphadenopathy, edema of the hands and feet and an exanthem which may be macular, maculopapular, scarlatiniform, or erythema multiforme-like. Perianal erythema and desquamation [Figure 5] is also seen in the acute phase. Cardiac involvement in the form of myocarditis and pericarditis with effusion can also occur in the acute phase. The second (subacute) phase lasts for approximately 3 weeks and is characterized by periungual desquamation which may extend to involve the entire hands [Figure 6] and feet, thrombocytosis and coronary artery aneurysm (developing in 25% of untreated cases). The third (convalescence) phase is characterized by remission of all the clinical signs with persistently elevated erythrocyte sedimentation rate which takes approximately 6-8 weeks to normalize.25 Diagnosis of Kawasaki disease is based on the criteria laid down by the American Heart Association as there is no specific investigation for the diagnosis.26 Treatment involves administration of high-dose aspirin with intravenous immunoglobulin (2 g/kg single infusion over 10 hours).5

#### Other conditions where "strawberry" is used eponymously

Although unrelated to this article, we would like to conclude with a list of other dermatological disorders wherein the characteristic clinical manifestations are described using the eponym "strawberry" [Table 5].<sup>27.33</sup>

eponymously		
Eponymous description	Conditions associated	
Strawberry gingival	Wegener's granulomatosis	
hyperplasia	Sarcoidosis	
	Pregnancy gingivitis	
Strawberry nevus*	Infantile hemangiomas	
Strawberry cervix	Trichomonas vaginitis (colpitis macularis)	
Strawberry papillomatosis	Acral lesions of CHILD syndrome	
Strawberry-like nasal growth	Rhinosporidiosis	

Table 5: Other conditions where "strawberry" is used

This description of infantile hemangiomas is currently avoided. CHILD: Congenital hemidysplasia, ichthyosis, limb defects

# Declaration of patient consent The authors certify that they have obtained all appropriate patient consent forms. In the form, the legal guardian has given his consent for images and other clinical information to be reported in the journal. The guardian understands that name and initial will not be published and due efforts will be made to conceal patient identity,

# Financial support and sponsorship

but anonymity cannot be guaranteed.

Nil.

#### Conflicts of interest

There are no conflicts of interest.

#### References

- Scully C. Dermatoses of the oral cavity and lips. In: Griffiths CE, 1 Barker J, Bleiker T, Chalmers R, Creamer D, editors. Rook's Textbook of Dermatology. 9th ed. Oxford: Wiley-Blackwell; 2016. p. 110.1-110.94.
- 2 Strawberry Tongue, Available from: http://www.medical-dictionary. thefreedictionary.com/strawberry+tongue. [Last accessed on 2017 Jan 02].
- Simonsen K. Kawasaki disease. In: Cohen J, Powderly WG, Opal SM, 3 editors. Infectious Diseases. 3rd ed. Philadelphia: Mosby Elsevier; 2010. p. 780-2.
- James WD, Berger TG, Elston DM, Neuhaus IM, editors. Bacterial 4. infections. In: Andrews' Diseases of the Skin Clinical Dermatology. 12th ed. Philadelphia: Elsevier Saunders; 2016. p. 245-84.
- Hay RJ, Morris-Jones R. Bacterial infections. In: Griffiths CE, 5. Barker J, Bleiker T, Chalmers R, Creamer D, editors. Rook's Textbook of Dermatology. 9th ed. Oxford: Wiley-Blackwell; 2016. p. 26.1-26.87.
- Tanz RR. Acute pharyngitis. In: Kliegman RM, Stanton BF, 6 St Geme GW 3rd, Schor NF, editors, Nelson Textbook of Pediatrics, 20th ed. Philadelphia: Elsevier; 2016. p. 2017-21.
- 7. Aboud KA, Aboud AA. Names of "Lines" in dermatology literature. Our Dermatol Online 2013;4:251-3.
- Pastia's Lines. Available from: https://www.en.wikipedia.org/wiki/ 8. Pastia's lines. [Last accessed 2017 Jan 03].
- Sotoodian B, Rao J. Scarlet Fever Clinical Presentation. Available from: 9. http://www.emedicine.medscape.com/article/1053253-clinical#b2. [Last accessed on 2017 Jan 03].
- 10. Traverse JB, Mousdicas N. Gram-positive infections associated with toxin production. In: Goldsmith LA, Katz SI, Gilchrest BA, Paller AS, Leffell DJ, Wolff K, editors. Fitzpatrick's Dermatology in General Medicine. 8th ed. New York. The McGraw-Hill Companies; 2012. p. 2148-60.
- 11. Halpern AV, Heymann WR. Bacterial diseases. In: Bolognia JL, Jorizzo JL, Rapini RP, editors. Dermatology. 2nd ed. London: Elsevier; 2008. p. 1075-106.
- 12. Toxic Shock Syndrome (Other Than Streptococcal) (TSS) 2011 Case Definition. Available from: https://wwwn.cdc.gov/ nndss/conditions/toxic-shock-syndrome-other-than-streptococcal/

case-definition/2011/. [Last accessed on 2017 Jan 07].

- 13. Streptococcal Toxic Shock Syndrome (STSS) (Streptococcus pyogenes) 2010 Case Definition. Available from: https://wwwn. cdc.gov/nndss/conditions/streptococcal-toxic-shock-syndrome/ case-definition/2010/. [Last accessed on 2017 Jan 07].
- 14. Patrizi A, Raone B, Savoia F, Ricci G, Neri I. Recurrent toxin-mediated perineal erythema: eleven pediatric cases. Arch Dermatol 2008;144:239-43.
- 15. Verbon A, Fisher CJ Jr. Severe recalcitrant erythematous desquamating disorder associated with fatal recurrent toxic shock syndrome in a patient without AIDS. Clin Infect Dis 1997;24:1274-5.
- Cone LA, Woodard DR, Byrd RG, Schulz K, Kopp SM, Schlievert PM. 16 A recalcitrant, erythematous, desquamating disorder associated with toxin-producing staphylococci in patients with AIDS. J Infect Dis 1992;165:638-43.
- 17. Jani AA, Chen P. Pseudotuberculosis (Yersinia) Clinical Presentation. Available from: http://www.emedicine.medscape.com/ article/226871-clinical. [Last accessed on 2017 Jan 09].
- 18. Zakhour R, Heresi P, Murphy JR. Yersinia pseudotuberculosis. In: Kliegman RM, Stanton BF, St Geme GW 3rd, Schor NF, editors. Nelson Textbook of Pediatrics. 20th ed. Philadelphia: Elsevier; 2016. p. 1408.e2.
- 19 Prentice MB. Plague and other Yersinia infections. In: Longo DL, Fauci AS, Kasper DL, Hauser SL, Jameson JL, Loscalzo J, editors. Harrison's Principles of Internal Medicine. 18th ed. New York: The McGraw Hill Companies; 2012. p. 1305-13.
- 20 Schoub BD, Venter M. Flaviviruses. In: Zuckerman AJ, Banatvala JE, Schoub BD, Griffiths PD, Mortimer P, editors. Principles and Practice of Clinical Virology. 6th ed. West Sussex: Wiley-Blackwell; 2009. p. 669-97.
- 21. Halstead SB. Yellow fever. In: Kliegman RM, Stanton BF, St Geme GW 3rd, Schor NF, editors. Nelson Textbook of Pediatrics. 20th ed. Philadelphia: Elsevier; 2016. p. 1632-3.
- 22. Brown D, Lloyd G. Zoonotic viruses. In: Cohen J, Powderly WG, Opal SM, editors. Infectious Diseases. 3rd ed. Philadelphia: Mosby Elsevier; 2010. p. 1617-31.
- 23 James WD, Berger TG, Elston DM, Neuhaus IM, editors. Cutaneous vascular diseases. In: Andrews' Diseases of the Skin Clinical Dermatology. 12th ed. Philadelphia: Elsevier Saunders; 2016. p. 807-55.
- 24. Mancini AJ, Shani-Adir A. Other viral diseases. In: Bolognia JL, Jorizzo JL, Rapini RP. editors. Dermatology. 2nd ed. London: Elsevier; 2008. p. 1219-37.
- 25. Son MB, Newburger JW. Kawasaki disease. In: Kliegman RM, Stanton BF, St Geme GW 3rd, Schor NF, editors. Nelson Textbook of Pediatrics. 20th ed. Philadelphia: Elsevier; 2016. p. 1209-14.e1.
- 26 Council on Cardiovascular Disease in the Young; Committee on Rheumatic Fever, Endocarditis, and Kawasaki Disease; American Heart Association. Diagnostic guidelines for Kawasaki disease. Circulation 2001;103:335-6.
- 27. Manchanda Y, Tejasvi T, Handa R, Ramam M. Strawberry gingiva: A distinctive sign in Wegener's granulomatosis. J Am Acad Dermatol 2003;49:335-7.
- 28. Kowalczyk JP, Ricotti CA, de Araujo T, Drosou A, Nousari CH. "Strawberry gums" in sarcoidosis. J Am Acad Dermatol 2008;59 5 Suppl: S118-20.
- 29 Scully C, Hegarty A. The oral cavity and lips. In: Burns T, Breathnach S, Cox N, Griffiths C, editors. Rook's Textbook of Dermatology. 8th ed. Oxford: Wiley-Blackwell; 2010. p. 69.1-69.129.
- Leonardi-Bee J, Batta K, O'Brien C, Bath-Hextall FJ. Interventions for 30. infantile haemangiomas (strawberry birthmarks) of the skin. Cochrane Database Syst Rev 2011;(5):CD006545.
- 31. Casey PM, Long ME, Marnach ML. Abnormal cervical appearance: what to do, when to worry? Mayo Clin Proc 2011;86:147-50.
- 32. James WD, Berger TG, Elston DM, Neuhaus IM, editors. Genodermatoses and congenital anomalies. In: Andrews' Diseases of the Skin Clinical Dermatology. 12th ed. Philadelphia: Elsevier Saunders; 2016. p. 542-78.
- Pierini AM, Bujan MM, Lanoël A. Deep mycoses and opportunistic 33 infections. In: Irvine A, Hoeger P, Yan A, editors. Harper's Textbook of Pediatric Dermatology. 3rd ed. Oxford: Wiley-Blackwell; 2011. p. 63.1-63.28.